

## Clinical Study

# Comparison of $^{99m}\text{Tc-N-DBODC5}$ and $^{99m}\text{Tc-MIBI}$ of Myocardial Perfusion Imaging for Diagnosis of Coronary Artery Disease

Haiyan Ma, Sijin Li, Zhifang Wu, Jianzhong Liu, Haiyan Liu, and Xiaoshan Guo

Department of Nuclear Medicine, First Affiliated Hospital of Shanxi Medical University, 85 Jiefang South Road, Taiyuan, Shanxi 030001, China

Correspondence should be addressed to Sijin Li; [lisj-nm@hotmail.com](mailto:lisj-nm@hotmail.com)

Received 20 April 2013; Accepted 20 May 2013

Academic Editor: Hong Zhang

Copyright © 2013 Haiyan Ma et al. This is an open access article distributed under the Creative Commons Attribution License, which permits unrestricted use, distribution, and reproduction in any medium, provided the original work is properly cited.

Despite recent advances in therapeutic and diagnostic approaches, coronary artery disease (CAD) and its related cardiac disorders represent the most common cause of death in the United States. Nuclear myocardial perfusion imaging (MPI) technologies play a pivotal role in the diagnosis and treatment design for CAD. Recently, in order to develop improved MPI agents for diagnosis of CAD,  $^{99m}\text{Tc}$ -[bis(dimethoxypropylphosphinoethyl)-ethoxyethyl-amine(PNP5)]-[bis(N-ethoxyethyl)dithiocarbamate(DBODC)]nitride(N-DBODC5)( $^{99m}\text{Tc-N-DBODC5}$ ) with a faster liver clearance than conventional single-photon emission computed tomography (SPECT) imaging agents (technetium 99m sestamibi ( $^{99m}\text{Tc-MIBI}$ ) or technetium 99m tetrofosmin) has been introduced. In preclinical and phase I studies,  $^{99m}\text{Tc-N-DBODC5}$  has shown characteristics of an essentially ideal MPI tracer. Importantly, however, there is no data to support the use of  $^{99m}\text{Tc-N-DBODC5}$  to evaluate myocardial ischemia in patients with suspected CAD. The present study was designed to assess the clinical value of this agent; the findings of stress and rest MPI after the administration of this agent were compared to those of stress and rest  $^{99m}\text{Tc-MIBI}$ , as well as those of coronary angiography, with respect to the detection of CAD. Our findings indicated the usefulness of  $^{99m}\text{Tc-N-DBODC5}$  as a promising MPI agent.

## 1. Introduction

Coronary artery disease (CAD) remains the single greatest cause of death in men and women in the USA, despite a declining total death rate. Using 2005 data, over 445,000 (or 1 in every 5) deaths in the USA were due to CAD, and it ranked highest among all disease categories in hospital discharges [1]. CAD also remains the third leading cause of death of the Chinese population, creating a significant socioeconomic burden [2]. Therefore, the reduction of the morbidity and mortality due to CAD is of primary importance to physicians and patients.

Nuclear cardiology, cardiovascular magnetic resonance, cardiac computed tomography, position emission computed tomography, and coronary angiography (CA) are imaging modalities that have been used to measure myocardial perfusion, left ventricular function, and coronary anatomy for clinical management and research [3]. Based on current guidelines, invasive CA is a suitable diagnostic procedure

for patients with a high pretest likelihood of significant coronary artery disease either with or without troublesome symptoms or clinical findings [4, 5]. In this population, the reported diagnostic yield of invasive CA is 44–48% [6–8]. However, in reality, invasive CA has an even lower diagnostic yield of obstructive CAD of approximately 38% [9]. Noninvasive testing could be of value to defer from invasive diagnostic procedures. Stress myocardial perfusion imaging (MPI) has emerged as an important noninvasive mean of evaluating patients with suspected CAD, with over 8.5 million evaluations performed annually in the USA [10].

The most commonly used imaging modality for this purpose is single-photon emission computed tomography (SPECT) [11]. The advantages of nuclear MPI for the detection of CAD are as follows: first, it enables the simple, safe, and noninvasive assessment of myocardial ischemia and reduction of coronary flow reserve using exercise or pharmacological stress. In addition, it provides left ventricular functional information on coronary arteries, which

is different from the morphological information provided by CA [12]. Furthermore, CA is the standard technique for assessing epicardial coronary anatomy, and MPI is the standard technique for assessing myocardial perfusion and is appropriate for the quantitative evaluation of myocardial perfusion conditions [13].

Thallium-201 ( $^{201}\text{Tl}$ ), technetium 99m sestamibi ( $^{99\text{m}}\text{Tc}$ -MIBI), and technetium 99m tetrofosmin ( $^{99\text{m}}\text{Tc}$ -tetrofosmin) are three traditional, routinely used, MPI tracers and are clinical-validated tracers for evaluation of SPECT MPI [14–16]. Because  $^{201}\text{Tl}$  is a cyclotron-produced isotope, it is expensive, and it is not easily available for routine clinical use in many developing countries. Therefore, from a practical standpoint,  $^{99\text{m}}\text{Tc}$ -MIBI or  $^{99\text{m}}\text{Tc}$ -tetrofosmin is the preferred agent for a gated SPECT study. However, tracer activity below the diaphragm is commonly seen with  $^{99\text{m}}\text{Tc}$ -MIBI and  $^{99\text{m}}\text{Tc}$ -tetrofosmin, and this can reduce accuracy in some studies [17, 18].

Recently,  $^{99\text{m}}\text{Tc}$ -N-DBODC5 with a faster liver clearance than conventional SPECT imaging agents has been introduced. It is a new lipophilic, monocationic  $^{99\text{m}}\text{Tc}$ -labeled compound that is currently under clinical investigation as a MPI agent [19–24]. Basic research and phase I studies have shown the safety, excellent biodistribution, and high image quality of this radiopharmaceutical [22, 25, 26]. Like  $^{99\text{m}}\text{Tc}$ -MIBI and  $^{99\text{m}}\text{Tc}$ -tetrofosmin,  $^{99\text{m}}\text{Tc}$ -N-DBODC5, also a monocationic lipophilic complex, is possibly localized in the mitochondrial fraction. Marmion et al. [27] and Bolzati et al. [28] reported that the lipophilic characteristics and electronic charge of the tracer were thought to be important. Importantly, however, the clinical value of diagnosis of CAD has not been fully explored.

In order to evaluate the clinical value of this agent, the findings of stress and rest MPI after the administration of this agent were compared to those of stress and rest  $^{99\text{m}}\text{Tc}$ -MIBI MPI, as well as those of CA, with respect to the detection of CAD.

## 2. Methods

**2.1. Patient Population.** Of 120 patients admitted to the hospital because of chest pain from March 2010 to December 2011, 46 (31 males; mean age,  $60.08 \pm 8.58$  years (Table 1)) who underwent stress-rest  $^{99\text{m}}\text{Tc}$ -N-DBODC5 SPECT,  $^{99\text{m}}\text{Tc}$ -MIBI SPECT, and coronary arteriography were included in this study. If the creatine kinase concentration was more than twice the upper normal limit or there was positive troponin T, or if there was evidence of previous myocardial infarction, coronary angioplasty, or a coronary artery bypass graft surgery, the patients were excluded.

**2.2. Preparation of  $^{99\text{m}}\text{Tc}$ -N-DBODC5.**  $^{99\text{m}}\text{Tc}$ -N-DBODC5 was prepared using a lyophilized kit formulation purchased from Beijing Shihong Pharmaceutical Center. The saline solution of sodium pertechnetate (1.0 mL, 1110 MBq) was added to an SDH vial (Vail A: 5.0 mg of succinate dehydrogenase, 5.0 mg of 1,2-diaminopropane-N,N,N',N'-tetraacetic acid, and 0.05 mg of  $\text{SnCl}_2 \cdot 2\text{H}_2\text{O}$ ). Then, the solution was

TABLE 1: Study group.

Parameter	Value
<i>n</i>	46
M/F	31/15
Age (yr)	$60.08 \pm 8.58$ (39–74)
Hypertension	31
Hyperlipidemia	19
Diabetes mellitus	14
Smoking	26
Trigger of chest pain	
Effort	22
Rest	13
Not specific	11
ECG abnormality	11
ST-T elevation	3
ST-T depression	8
$\geq 50\%$ of luminal narrowing	29
One-vessel disease	14
Two-vessel disease	11
Three-vessel disease	4

Data are presented as mean  $\pm$  SD or number (%) as appropriate.

kept at room temperature for 15 min to form a  $[\text{}^{99\text{m}}\text{TcN}]^{2+}$  intermediate. The other two lyophilized vials (Vail B: 2.0 mg of PNP5, Vail C: 2.0 mg of DBODC) were dissolved with 1.0 mL of saline solution, respectively. And then the saline solutions of Vails B and C were added to the vial of  $[\text{}^{99\text{m}}\text{TcN}]^{2+}$  intermediate (Vail A). The resulting solution was heated at  $100^\circ\text{C}$  for 15 min. Before injection, the solution was filtrated through a  $0.22\text{-}\mu\text{m}$  membrane. The  $^{99\text{m}}\text{Tc}$ -MIBI was obtained using a lyophilized kit formulation (Beijing Shihong Pharmaceutical Center) in the First Affiliated Hospital of Shanxi Medical University.

Radiochemical purity (RCP) was determined by thin-layer chromatography (TLC). TLC was conducted on polyamide film as the station phase and saline/acetone (v/v = 6:1) as the mobile phase. Retention factor (Rf) for  $^{99\text{m}}\text{Tc}$ -N-DBODC5 is 0.3–0.6. The RCP was more than 95% in each experimental study, and the purity was still greater than 95% at least 6 h.

**2.3. Exercise Protocol.** Figure 1 shows that a two-day protocol was used for both  $^{99\text{m}}\text{Tc}$ -MIBI and  $^{99\text{m}}\text{Tc}$ -N-DBODC5 MPI. Image acquisition procedures conformed to the ASNC imaging guidelines [29, 30], and the aged-adjusted maximal heart rate was the endpoint on an ergometer, but other endpoints included physical exhaustion, uncommon arrhythmia, severe angina, or significant hypotension. At the endpoint of the symptom-limited bicycle ergometer exercise, 740 MBq of  $^{99\text{m}}\text{Tc}$ -N-DBODC5 (mean injected activity,  $740.8 \pm 11.1$  MBq) was injected; exercise was continued for a further 2 min.

Each patient underwent an exercise  $^{99\text{m}}\text{Tc}$ -MIBI study within 7 days of the  $^{99\text{m}}\text{Tc}$ -N-DBODC5 study. For the  $^{99\text{m}}\text{Tc}$ -MIBI ( $741.5 \pm 12.3$  MBq) SPECT study, the exercise protocol

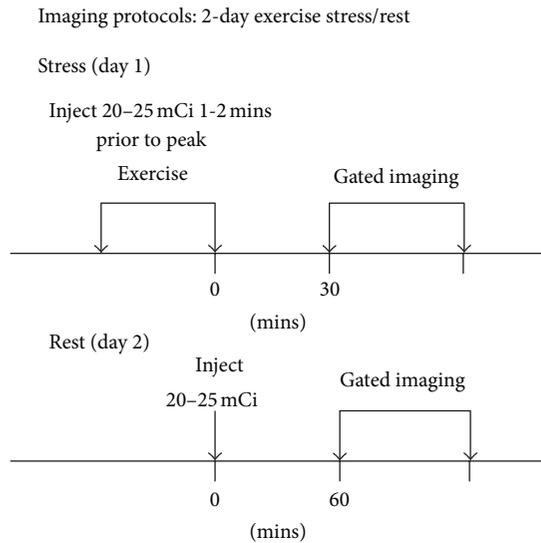

FIGURE 1:  $^{99m}\text{Tc-N-DBODC5}$  and  $^{99m}\text{Tc-MIBI}$  imaging protocols: two-day exercise stress/rest.

of patients was identical to that for the  $^{99m}\text{Tc-N-DBODC5}$  study.  $^{99m}\text{Tc-N-DBODC5}$  and  $^{99m}\text{Tc-MIBI}$  were used as myocardial perfusion agents in a random sequence.

**2.4. Gated SPECT Acquisition and Image Reconstruction.** Patients were imaged in the supine position with their arms raised. SPECT images were acquired with a fixed  $90^\circ$  two-headed gamma camera (Infinia VC Hawkeye, General Electric, USA), using a low-energy, high-resolution, parallel-hole collimator, from the  $45^\circ$  right anterior oblique to the  $45^\circ$  left posterior position. Acquisition parameters were as follows: detectors at  $90^\circ$ ,  $180^\circ$  rotation at  $3^\circ$  steps with automatic body contouring, 35 s acquisition per step,  $64 \times 64$  matrix, zoom  $\times 1.28$ , and energy window  $140 \text{ keV} \pm 10\%$ . The total acquisition time was approximately 20 min. The same filters were used for both tracers. The raw projection datasets were filtered with a Butterworth filter (cut off frequency 0.50 cycles/pixel and power 6.0 for rest images, cut off frequency 0.50 cycles/pixel and power 5.0 for stress images). No scatter or attenuation correction was performed.

**2.5. Heart-to-Organ Analysis.**  $^{99m}\text{Tc-N-DBODC5}$  and  $^{99m}\text{Tc-MIBI}$  heart-to-organ count ratios were calculated from the anterior projection of each tomographic acquisition. Regions of interests (ROIs) were drawn around the entire left ventricular myocardium, over the hepatic margin adjacent to the inferoapical wall of the left ventricle, excluding the biliary tree, and over the inferior left ventricular wall adjacent large intestine activity. The mean counts per pixel in the three ROIs were normalized to the injected tracer activity after decay correction and to a standard acquisition time of 1 min. Heart-to-liver and heart-to-intestine ratios were then computed [31].

**2.6. Image Quality Assessing.** For MPI analyses, at first, two experienced observers judged which image sets from  $^{99m}\text{Tc-MIBI}$  and  $^{99m}\text{Tc-N-DBODC5}$  were superior in image quality on the basis of patient motion, statistical noise, tracer activity below the diaphragm, heart-to-organ count ratio, and sharpness, without knowledge of the radiopharmaceutical or patient identity [32].

**2.7. MPI Image Interpretation.** Both overall qualitative diagnosis and semiquantitative 17 segment with 5-point [33] (0 = normal, 4 = absent tracer uptake) scorings were employed in the independent, blinded read by two expert readers who were experienced in SPECT MPI interpretation. In this model, the left anterior descending artery (LAD) distribution territory comprises seven segments (segments 1-2, 7-8, 13-14, and 17), the left circumflex artery (LCX) comprises five segments (segments 3-4, 9-10, and 15), and the right coronary artery (RCA) comprises five segments (segments 5-6, 11-12, and 16). SPECT stress/rest studies were classified for each myocardial region in the following manner: normal if all the segments were normal after stress; ischemic if at least one segments improved at rest; and scar if no segments improved at rest. In addition, the summed stress (SSS), summed rest (SRS), and summed difference scores (SDS) were calculated, and ischemia was defined as  $\text{SDS} \geq 2$  [34]. The  $^{99m}\text{Tc-MIBI}$  and  $^{99m}\text{Tc-N-DBODC5}$  images were separately interpreted without knowing the clinical histories, results of coronary angiography, or other radionuclide findings.

**2.8. Coronary Angiography Interpretation.** All coronary angiograms were interpreted with quantitative CA in a coronary angiography core laboratory blinded to the clinical or imaging results. A coronary stenosis was considered present when there was a stenosis  $\geq 50\%$  in diameter in any epicardial coronary artery. The presence of one or more coronary stenoses defined the presence of significant CAD.

**2.9. Statistical Analysis.** All statistical analyses were performed using the statistical package SPSS 16.0 (Chicago, IL, USA). The results were expressed as the mean value  $\pm$  SD. The difference in left ventricular function parameters and perfusion scores were compared using a paired Student's *t*-test. Comparison of the proportion was made with the McNemar test. CA results were used as the "gold standard." Agreements between CA and SPECT results were defined as the kappa ( $\kappa$ ) value.  $P < 0.05$  was considered significant.

### 3. Results

**3.1. Coronary Angiography.** Of the 46 patients studied, 29 had  $\geq 50\%$  luminal diameter stenosis in at least one major coronary vessel. Fourteen had single-vessel disease, 11 had two-vessel disease, and four had three-vessel disease; 15 patients showed significant stenosis in the RCA, 19 in the LAD, and 14 in the LCX. The remaining 17 patients had normal or nonsignificantly stenosed coronary arteries.

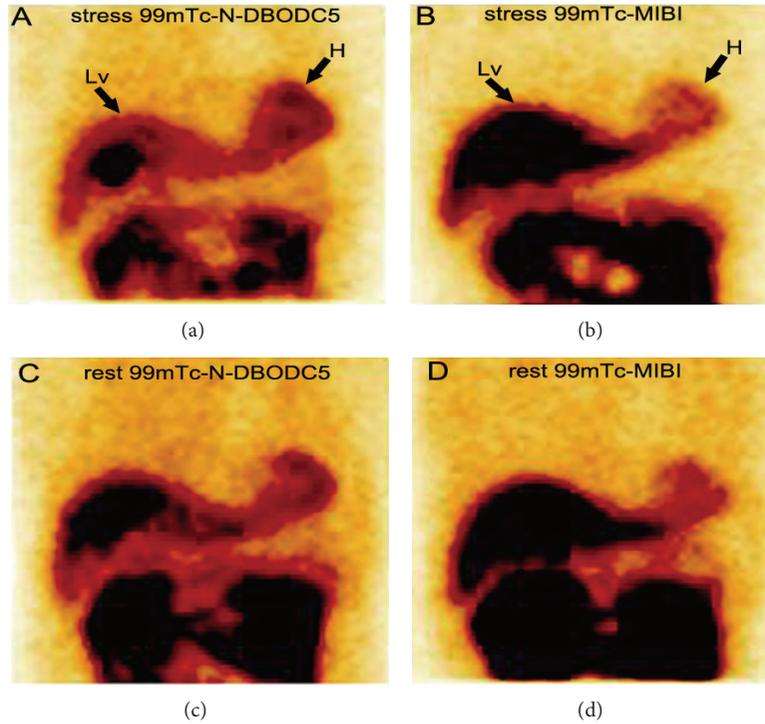

FIGURE 2: Comparison of liver clearance of the two tracers in anterior tomographic planar images of a patient (as shown in the black arrow; H, heart; Lv, liver). (a) Exercise stress <sup>99m</sup>Tc-N-DBODC5, (b) Exercise stress <sup>99m</sup>Tc-MIBI, (c) rest <sup>99m</sup>Tc-N-DBODC5 and (d) rest <sup>99m</sup>Tc-MIBI.

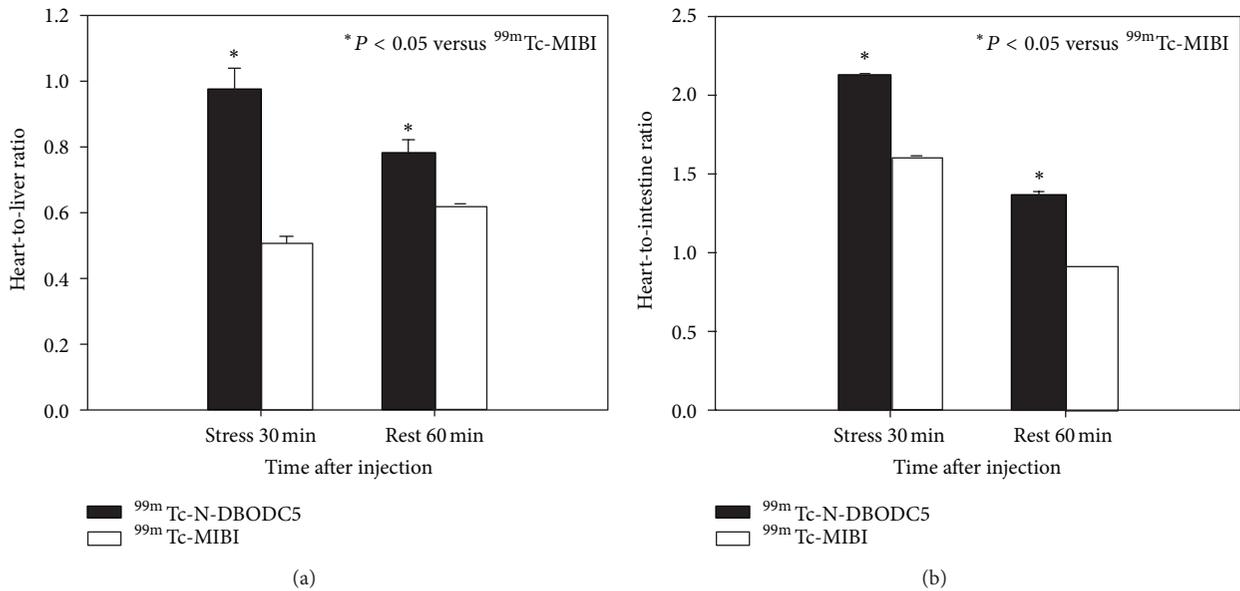

FIGURE 3: Heart-to-liver ratio and heart-to-intestine ratio measured with an anterior projection images at stress for 30 min and rest for 60 min for <sup>99m</sup>Tc-N-DBODC5 and <sup>99m</sup>Tc-MIBI in 46 patients.

3.2. *Heart-to-Organ Count Ratio.* Qualitative analyses of images acquired of <sup>99m</sup>Tc-N-DBODC5 both at rest and during stress revealed no significant overlap between tracer accumulation in the inferior wall of the ventricle and in the subdiaphragmatic region (Figure 2).

Figure 3 depicts the heart-to-liver count ratios (a) and heart-to-intestine count ratios (b) of <sup>99m</sup>Tc-N-DBODC5 and

<sup>99m</sup>Tc-MIBI in 46 patients. The myocardium-to-liver ratios of <sup>99m</sup>Tc-N-DBODC5 and <sup>99m</sup>Tc-MIBI studies were  $0.97 \pm 0.07$  and  $0.51 \pm 0.02$ , respectively, at stress. The myocardium-to-liver ratios of <sup>99m</sup>Tc-N-DBODC5 and <sup>99m</sup>Tc-MIBI MPI were  $0.78 \pm 0.04$  and  $0.62 \pm 0.01$ , respectively, at rest. On the other hand, the mean heart-to-intestine ratios of <sup>99m</sup>Tc-N-DBODC5 were  $2.12 \pm 0.01$  and  $1.36 \pm 0.02$  for stress and

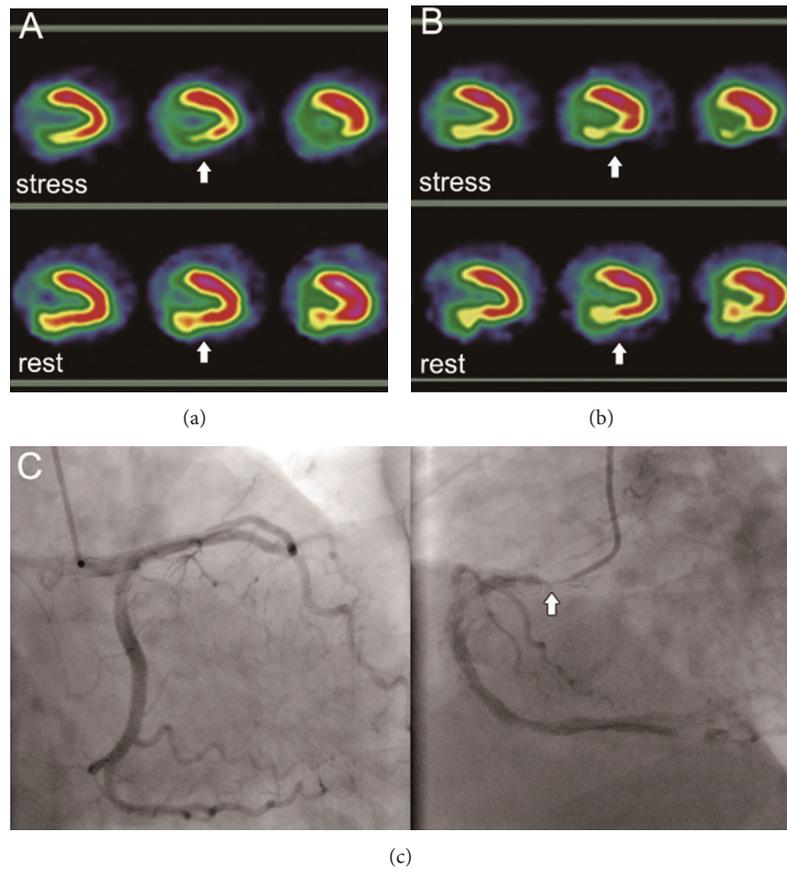

FIGURE 4: Abnormal MPI in the vertical long-axis slices of a representative patient. Both  $^{99m}\text{Tc-N-DBODC5}$  (a) and  $^{99m}\text{Tc-MIBI}$  (b) images demonstrate an inferoposterior defect (white arrows). The defect is well visualized on two tracer images corresponding to the CA result. This coronary angiography (c) detected a stenosis of 90% in the RCA. The concordance for diagnosis of myocardial ischemia was seen on  $^{99m}\text{Tc-N-DBODC5}$  and  $^{99m}\text{Tc-MIBI}$  studies.

rest images, respectively. The average heart-to-intestine ratios of  $^{99m}\text{Tc-MIBI}$  were  $1.62 \pm 0.01$  and  $0.91 \pm 0.00$  for stress and rest images, respectively.  $^{99m}\text{Tc-N-DBODC5}$  studies had a significantly higher heart-to-organ count ratio compared with  $^{99m}\text{Tc-MIBI}$  studies ( $P < 0.05$ ).

**3.3. Image Quality.** In the stress perfusion imaging,  $^{99m}\text{Tc-N-DBODC5}$  MPI was superior in quality to  $^{99m}\text{Tc-MIBI}$  MPI in 37 of the 46 patients studied. In the remaining nine patients, the MPI was judged to be of equal quality. In the resting perfusion imaging,  $^{99m}\text{Tc-N-DBODC5}$  images were superior in all the patients studied. In general, the  $^{99m}\text{Tc-N-DBODC5}$  MPI had more counts with less statistical noise, less tracer activity below the diaphragm, and desirable heart-to-organ count ratio compared with  $^{99m}\text{Tc-MIBI}$  MPI.

**3.4. Gated SPECT Findings.** Table 2 shows the results of scan segments between the  $^{99m}\text{Tc-N-DBODC5}$  and  $^{99m}\text{Tc-MIBI}$  MPI. Of the 782 segments that could be interpreted by both techniques, 302 were concordantly normal, 119 were concordantly reversible, and 136 were concordantly nonreversible.  $^{99m}\text{Tc-N-DBODC5}$  SPECT detected more reversible defects than did  $^{99m}\text{Tc-MIBI}$  SPECT (240 versus 140,  $P < 0.05$ , McNemar test).  $^{99m}\text{Tc-MIBI}$  SPECT identified more

nonreversible defects than did  $^{99m}\text{Tc-N-DBODC5}$  SPECT (312 versus 152,  $P < 0.001$ , McNemar test). Seventy-one segments interpreted as normal on  $^{99m}\text{Tc-N-DBODC5}$  corresponded to nonreversible defects on  $^{99m}\text{Tc-MIBI}$  SPECT images. In contrast, 12 normal  $^{99m}\text{Tc-MIBI}$  segments corresponded to nonreversible defects on  $^{99m}\text{Tc-N-DBODC5}$  images. When the patterns of uptake (normal, reversible defect, and nonreversible defect) of  $^{99m}\text{Tc-N-DBODC5}$  and  $^{99m}\text{Tc-MIBI}$  were compared, there was concordance in 71% (557/782) of segments.

Table 3 shows the results of left ventricular function parameters in the two techniques used. In this study, the end-diastolic volume (EDV), end-systolic volume (ESV), left ventricular ejection fraction (LVEF), and transient ventricular dysfunction (TID) were assessed by MPI using two tracers. No statistically significant differences in MPI parameters were observed between the  $^{99m}\text{Tc-MIBI}$  and  $^{99m}\text{Tc-N-DBODC5}$  studies. However, the scores of myocardial perfusion defects for the detection of CAD were higher with  $^{99m}\text{Tc-MIBI}$  than with  $^{99m}\text{Tc-N-DBODC5}$  ( $P = 0.012$ , for SSS;  $P = 0.020$ , for SDS, resp.).

**3.5. Detection of CAD.** Table 4 shows the sensitivity and specificity of two tracers in diagnosing CAD. Based on CA,

TABLE 2: The comparison of myocardial perfusion in a total of 782 segments with  $^{99m}\text{Tc-N-DBODC5}$  and  $^{99m}\text{Tc-MIBI}$  SPECT exercise imaging.

$^{99m}\text{Tc-N-DBODC5}$	$^{99m}\text{Tc-MIBI}$			Total
	Normal	Reversible defect	Nonreversible defect*	
Normal	302 (39%)	17 (2%)	71 (9%)	390
Reversible defect*	16 (2%)	119 (15%)	105 (13%)	240
Nonreversible defect	12 (2%)	4 (1%)	136 (17%)	152
Total	330	140	312	782

Data are presented as number; \*  $P < 0.001$ ,  $^{99m}\text{Tc-MIBI}$  versus  $^{99m}\text{Tc-N-DBODC5}$  for nonreversible defect segments; \*  $P < 0.05$ ,  $^{99m}\text{Tc-N-DBODC5}$  versus  $^{99m}\text{Tc-MIBI}$  for reversible defect segments; McNemar test was used.

TABLE 3: MPI findings of two tracers on left ventricular function parameters and ischemia scores in 46 patients.

Parameter	$^{99m}\text{Tc-MIBI}$	$^{99m}\text{Tc-N-DBODC5}$
LVEF (%)		
Exercise	54.2 ± 11.3	56.7 ± 9.2
Rest	63.1 ± 8.5	64.8 ± 7.9
EDV (mL)		
Exercise	81.5 ± 18.6	83.2 ± 16.3
Rest	97.3 ± 16.4	99.1 ± 13.7
ESV (mL)		
Exercise	43.2 ± 9.7	41.4 ± 12.3
Rest	59.4 ± 13.6	60.2 ± 9.8
SSS	12.1 ± 1.4*	9.6 ± 1.6
SRS	7.2 ± 0.8	7.9 ± 0.9
SDS	4.2 ± 0.5*	3.6 ± 0.4
TID	0.96 ± 0.06	0.94 ± 0.02

Data are presented as mean ± SD or number (%) as appropriate; \* statistically significant  $^{99m}\text{Tc-MIBI}$  versus  $^{99m}\text{Tc-N-DBODC5}$  ( $P < 0.05$ ); paired Student's  $t$ -test was used; LVEF: left ventricular ejection fraction; EDV: end-diastolic volume; ESV: end-systolic volume; SSS: summed stress scores; SRS: summed rest scores; SDS: summed difference scores; TID: transient ventricular dysfunction.

overall figures for sensitivity and specificity in identification of CAD were 86% (25/29) and 65% (11/17) for  $^{99m}\text{Tc-MIBI}$  imaging. On the other hand, the overall sensitivity and specificity for the detection of CAD were 86% (25/29) and 88% (15/17) for  $^{99m}\text{Tc-N-DBODC5}$  SPECT studies. The concordance of ischemia diagnosis sensitivity of a representative patient for the two tracers is shown in Figure 4. The accuracy was 0.78 for  $^{99m}\text{Tc-MIBI}$  and 0.87 for  $^{99m}\text{Tc-N-DBODC5}$ . Angiography agreement was very good for  $^{99m}\text{Tc-N-DBODC5}$  ( $\kappa = 0.73$ ) and moderate for  $^{99m}\text{Tc-MIBI}$  ( $\kappa = 0.52$ ). Specificity and accuracy were not significantly different but better for the  $^{99m}\text{Tc-N-DBODC5}$  group when compared to  $^{99m}\text{Tc-MIBI}$  SPECT (specificity, 88-65%; accuracy, 87-78%).

3.6. *Detection of Disease in Individual Coronary Vessels.* Table 4 also shows the sensitivity and specificity of the two tracers in detecting individual-stenosed vessels. Of a total of 138 arteries in 46 patients, 48 arteries had significant stenoses, and 90 had insignificant lesions or were normal. Overall

figures for sensitivity and specificity in identifying individual-stenosed vessels were 67% (32/48) and 86% (77/90) for  $^{99m}\text{Tc-MIBI}$  imaging; overall sensitivity and specificity to diagnose individual significantly stenosed vessels were 69% (33/48) and 92% (83/90) for  $^{99m}\text{Tc-N-DBODC5}$  SPECT studies.

On the other hand, sensitivity and specificity for RCA stenosis vessel lesion detection using  $^{99m}\text{Tc-MIBI}$  MPI were 87% and 68% compared to 87% and 87% for  $^{99m}\text{Tc-N-DBODC5}$  MPI, LAD stenosis (53% sensitivity and 96% specificity for  $^{99m}\text{Tc-MIBI}$ , 63% sensitivity and 96% specificity for  $^{99m}\text{Tc-N-DBODC5}$ , resp.), and left circumflex (LCX) (64% sensitivity and 94% specificity for  $^{99m}\text{Tc-MIBI}$ , 57% sensitivity and 94% specificity for  $^{99m}\text{Tc-N-DBODC5}$ , resp.). Angiography agreement was very good for  $^{99m}\text{Tc-N-DBODC5}$  ( $\kappa = 0.63$  for LAD;  $\kappa = 0.71$  for RCA, resp.) and moderate for  $^{99m}\text{Tc-MIBI}$  ( $\kappa = 0.52$  for LAD;  $\kappa = 0.48$  for RCA, resp.). In contrast, the angiography agreement was very good for  $^{99m}\text{Tc-MIBI}$  ( $\kappa = 0.62$  for LCX) and moderate for  $^{99m}\text{Tc-N-DBODC5}$  ( $\kappa = 0.55$  for LCX) (Table 4). Overall, the specificity of  $^{99m}\text{Tc-N-DBODC5}$  SPECT to detect individual RCA stenosis was better (27/31, 87%) than that of  $^{99m}\text{Tc-MIBI}$  SPECT (21/31, 68%), despite having no statistical significance.

## 4. Discussion

These preliminary results demonstrate that stress-rest myocardial perfusion SPECT with  $^{99m}\text{Tc-N-DBODC5}$  is a sensitive method for detecting CAD and identifying stenosed coronary arteries. For the detection of CAD, more importantly,  $^{99m}\text{Tc-N-DBODC5}$  MPI reached good agreement compared with CA ( $\kappa = 0.73$ ).

4.1. *Advantages of  $^{99m}\text{Tc-N-DBODC5}$ .*  $^{99m}\text{Tc-N-DBODC5}$  is a new lipophilic, monocationic, and nitride  $^{99m}\text{Tc}$ -labeled tracer that is rapidly cleared from the liver after intravenous injection. It possesses good stability under physiological conditions. Importantly,  $^{99m}\text{Tc-N-DBODC5}$  exhibits more rapid liver washout than either  $^{99m}\text{Tc-MIBI}$  or  $^{99m}\text{Tc-tetrofosmin}$ . For example, at 60 min after injection in rats, the heart/liver ratio of  $^{99m}\text{Tc-N-DBODC5}$  is approximately ten times higher than that of  $^{99m}\text{Tc-MIBI}$  or  $^{99m}\text{Tc-tetrofosmin}$ . Preclinical studies have shown that  $^{99m}\text{Tc-N-DBODC5}$  SPECT can identify previous ischemia as areas of reduced tracer uptake [25, 26]. Furthermore, the rapid liver clearance and high uptake in the myocardium of  $^{99m}\text{Tc-N-DBODC5}$  will allow

TABLE 4: Sensitivity, specificity, and diagnostic accuracy of scintigraphic perfusion studies and agreement with coronary angiography.

	Overall		LAD		LCX		RCA	
	MIBI	DBODC	MIBI	DBODC	MIBI	DBODC	MIBI	DBODC
No. of disease	25	25	10	12	9	8	13	13
Sensitivity (%)	86	86	53	63	64	57	87	87
Specificity (%)	65	88	96	96	94	94	68	87
Accuracy (%)	78	87	78	83	85	83	74	87
$\kappa$	0.53	0.73	0.52	0.63	0.62	0.55	0.48	0.71

Data are presented as number (%); MIBI =  $^{99m}\text{Tc}$ -MIBI, DBODC =  $^{99m}\text{Tc}$ -N-DBODC5; LAD: left anterior descending coronary artery; LCX: left circumflex coronary artery; RCA: right coronary artery.  $\kappa$  was used as the "gold standard" for the calculation of the  $\kappa$ , which is determine between SPECT MPI and CA. If there is no agreement,  $\kappa = 0.20$ – $0.39$ ; moderate agreement,  $\kappa = 0.40$ – $0.59$ ; very good agreement,  $\kappa = 0.60$ – $0.79$ ; excellent agreement,  $\kappa = 0.80$ – $1.00$ .

SPECT images of the left ventricle to be acquired early and with excellent quality [22]. The ratios of heart-to-liver were consistent with the previous report study [22]. These characteristics are suitable, particularly for patients with suspected acute coronary syndromes and without diagnostic electrocardiogram, because early diagnosis is needed in such patients for timely therapeutic decision making.  $^{99m}\text{Tc}$ -MIBI, on the other hand, may require a wait time of up to 1 h for imaging.

In the present study, the heart-to-organ count ratio of  $^{99m}\text{Tc}$ -N-DBODC5 MPI was superior to that of  $^{99m}\text{Tc}$ -MIBI in 46 patients. Compared with  $^{99m}\text{Tc}$ -MIBI MPI,  $^{99m}\text{Tc}$ -N-DBODC5 MPI had better image quality in most patients. Furthermore, in this study, exercise stress myocardial images were performed 30 min after  $^{99m}\text{Tc}$ -N-DBODC5 injection, and excellent MPI with high contrast was possible.

**4.2. Clinical Value of  $^{99m}\text{Tc}$ -N-DBODC5 for the Detection of CAD.** This clinical trial assesses the diagnostic value of this agent to detect CAD comparing it with stress  $^{99m}\text{Tc}$ -MIBI MPI and CA.

In this study, compared with  $^{99m}\text{Tc}$ -MIBI MPI,  $^{99m}\text{Tc}$ -N-DBODC5 MPI indicates the same sensitivity and better specificity and accuracy to detect coronary disease in patients, although none of the differences were significant. On the other hand, more importantly, angiography agreement was very good for  $^{99m}\text{Tc}$ -N-DBODC5 ( $\kappa = 0.73$ ) and moderate for  $^{99m}\text{Tc}$ -MIBI ( $\kappa = 0.52$ ); thus, compared with  $^{99m}\text{Tc}$ -MIBI MPI, it provides a high degree of concordance for the evaluation of CAD, specifically in excluding perfusion abnormalities in patients with suspected CAD. Possible reasons for this difference may be fast liver clearance, favorable heart-to-organ ratio, and high image quality.  $^{99m}\text{Tc}$ -N-DBODC5 with rapid liver clearance may significantly reduce the photon scatter from the liver into the inferoposterior walls. This reduces the artifactual decreased myocardial perfusion and improves the diagnostic accuracy for the detection of CAD compared with other  $^{99m}\text{Tc}$ -labeled perfusion agents [24].

Unsurprisingly, Braat et al. [35] and Germano et al. [36] noted that technetium-labeled MPI agents with a fast liver clearance can significantly reduce the photon scatter from the liver into the inferior walls, but the radioactivity may be transferred to the gastrointestinal area, and increased bowel

and gastric activity were seen as a problem associated with high liver uptake in the visual and quantitative interpretation of the inferoposterior myocardial walls. In this study, bowel uptake was frequently seen on the  $^{99m}\text{Tc}$ -N-DBODC5 images, but did not result in any nondiagnostic scans.

For the detection of coronary disease in patients,  $^{99m}\text{Tc}$ -MIBI produced abnormal results for MPI in four patients who had no angiographically detected stenosis. Some of these false-positive results may be due, in part, to the liver-to-heart artifacts. In this study, we could classify fixed perfusion defects as soft-tissue attenuation artifacts or infarcts by using gated SPECT. Because an artifactual defect would show normal contraction (wall motion or thickening) on a gated image, artifacts can be differentiated from a true infarct [37].

For the detection of individual vessel stenosis, on the other hand, angiography agreement was very good for  $^{99m}\text{Tc}$ -N-DBODC5 ( $\kappa = 0.71$  for RCA) and moderate for  $^{99m}\text{Tc}$ -MIBI ( $\kappa = 0.48$  for RCA). For LAD and LCX arteries stenosis, the diagnosis of myocardial ischemia on  $^{99m}\text{Tc}$ -N-DBODC5 and  $^{99m}\text{Tc}$ -MIBI study had the same specificity; and it was similar to that of two tracers to diagnose sensitivity and accuracy of myocardial ischemia. Abnormal results of myocardial images in individual RCA vessel stenosis (six arteries-stenosed vessels for RCA) were obtained in the  $^{99m}\text{Tc}$ -MIBI studies, while CA and  $^{99m}\text{Tc}$ -N-DBODC5 studies showed normal findings in the same individual RCA vessel territories. Some of these false-positive results may be due to photon scatter from the liver and intestine into the inferoposterior walls.  $^{99m}\text{Tc}$ -MIBI concentration located below the left diaphragm (i.e. liver and bowel) may cause an artifactual perfusion defect in the adjacent myocardial, a phenomenon known as the "liver-heart artifact" [36, 38]. Moreover, the inferior and inferoposterior regions were dominated mainly by RCA territories corresponding to the myocardial short axis and vertical long axis; while arteries regions which LAD and LCX dominated were less interfered from "liver-heart artifact." Finally, for clinical applications,  $^{99m}\text{Tc}$ -N-DBODC5 offers better determination of detects, particularly in the inferoposterior wall on myocardial images. A typical example of a false-positive perfusion defect in the inferior wall is shown in Figure 5.

On a segment-to-segment basis, complete agreement between the two imaging agents occurred in 71% of segments.

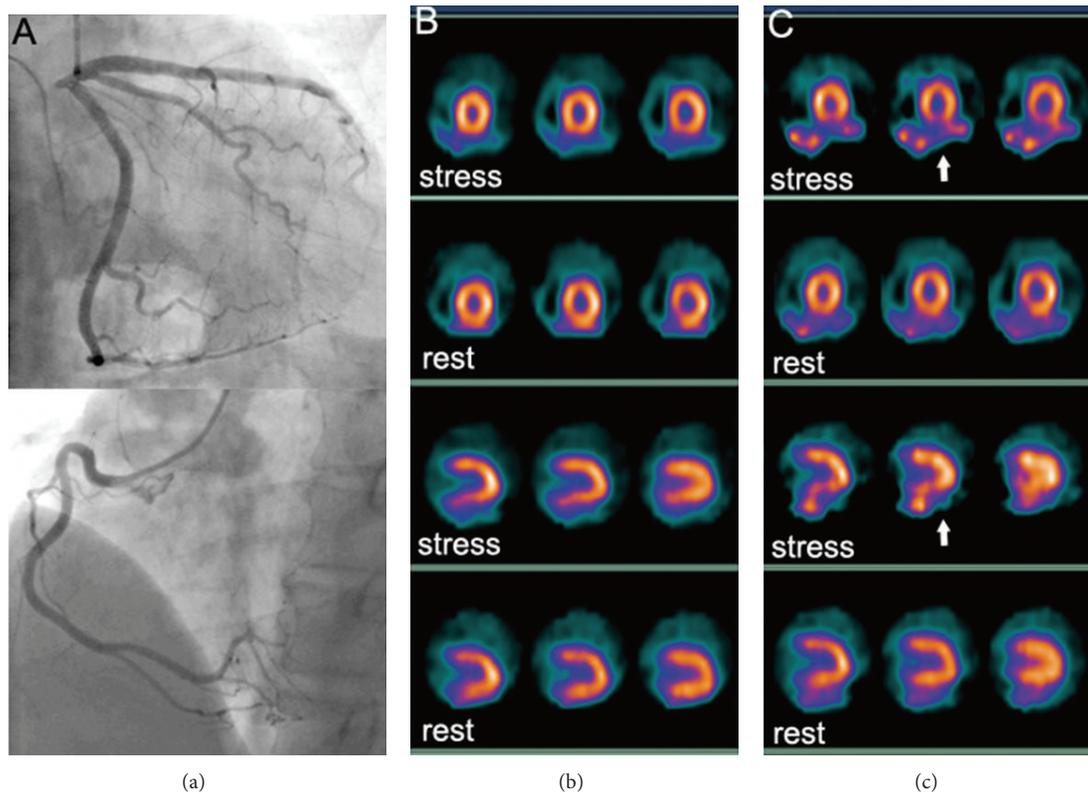

FIGURE 5: Serial short-axis and vertical long-axis slices of stress-rest  $^{99m}\text{Tc-N-DBODC5}$  images (b) and stress-rest  $^{99m}\text{Tc-MIBI}$  images (c) of a representative patient with normal CA (a). Because of intense uptake of technetium  $^{99m}\text{Tc-MIBI}$  in the liver, high liver background activity can be observed. Furthermore, a false-positive myocardial perfusion defect was also seen in the inferoposterior wall segments supplied by the RCA territory (white arrows). Importantly, however, at stress and rest, the inferoposterior wall segments of  $^{99m}\text{Tc-N-DBODC5}$  images are clearly separated from the subdiaphragmatic activity.

However, more myocardial segments were nonreversible on  $^{99m}\text{Tc-MIBI}$  images than on  $^{99m}\text{Tc-N-DBODC5}$  images. On the contrary,  $^{99m}\text{Tc-N-DBODC5}$  MPI had a higher reversible defect than that of  $^{99m}\text{Tc-MIBI}$ . A possible reason for this difference may be due, in part, to the “liver-heart artifact.” The presence of high liver activity adjacent to the inferior wall results from oversubtraction of activity from the inferior wall. Therefore, the more “liver-heart artifact” in the inferoposterior wall on myocardial images, the more false nonreversible defects in the inferoposterior wall on myocardial perfusion segmental analysis. In other words, the less reversible defects in the inferoposterior wall were deduced on  $^{99m}\text{Tc-MIBI}$  MPI segmental analysis.

More importantly, however, the main advantage and clinical value of  $^{99m}\text{Tc-N-DBODC5}$  can improve diagnostic specificity and reduce the false-positive diagnosis of patients and associated treatment fees.

## 5. Limitations

In this study, we did not attempt to assess the absolute diagnostic accuracy of  $^{99m}\text{Tc-N-DBODC5}$ , because definitive

conclusions in this regard can only be drawn by studying larger patient cohort. In addition, although  $^{99m}\text{Tc-N-DBODC5}$  did not track flow as well as  $^{201}\text{Tl}$ , the magnitudes of the pharmacologic stress-induced perfusion defects were comparable to those previously reported for  $^{99m}\text{Tc-tetrofosmin}$ . Thus, direct comparison between  $^{99m}\text{Tc-N-DBODC5}$  and  $^{99m}\text{Tc-tetrofosmin}$  should be further proved in the same patient population. Overall,  $^{99m}\text{Tc-N-DBODC5}$  MPI will become an important diagnostic tool in the evaluation of myocardial perfusion.

## 6. Conclusion

This preliminary clinical study showed that  $^{99m}\text{Tc-N-DBODC5}$  and  $^{99m}\text{Tc-MIBI}$  MPI provide comparable diagnostic information for patients undergoing exercise rest for detection of CAD. In addition,  $^{99m}\text{Tc-N-DBODC5}$  does not exhibit the disadvantages of  $^{99m}\text{Tc-MIBI}$  in this study. By contrast, because of its high heart-organ count ratio in comparison to  $^{99m}\text{Tc-MIBI}$ , it improves high degree of diagnostic concordance in defining or excluding perfusion abnormalities in patients with CAD. Therefore, it can become

the agent of choice for the evaluation of myocardial perfusion and ventricular function in patients with CAD.

## Abbreviations

CAD:	Coronary artery disease
MPI:	Myocardial perfusion imaging
CA:	Coronary angiography
SPECT:	Single-photon emission computed tomography
PET:	Positron emission computed tomography
<sup>99m</sup> Tc-MIBI:	Technetium-99m sestamibi
<sup>99m</sup> Tc-N-DBODC5:	<sup>99m</sup> Tc(N)(DBODC)(PNP5)
<sup>201</sup> Tl:	Thallium-201
<sup>99m</sup> Tc-tetrofosmin:	Technetium-99m-tetrofosmin
ROI:	Regions of interest
LAD:	Left anterior descending artery
LCX:	Left circumflex artery
RCA:	Right coronary artery
SSS:	Summed stress score
SRS:	Summed rest score
SDS:	Summed difference score
EDV:	End-diastolic volume
ESV:	End-systolic volume
LVEF:	Left ventricular ejection fraction.

## Ethics Statement

This study was conducted in accordance with the Helsinki Declaration. All subjects provided written informed consent before MPI, acknowledging that they understood their rights and obligations. This study was approved by the Research Ethics Committee of Shanxi Medical University.

## Conflict of Interests

The authors declare that they have no conflict of interest.

## Acknowledgments

This research is partly supported by Grants from the Youth Science and Technology Research Foundation of Shanxi Province (no. 2009021043-3). The authors acknowledge the members of the participating staff for their contribution to this clinical study.

## References

- [1] National Hospital Discharge Survey, National Health Statistics Report, no. 5, 2006.
- [2] J. He, D. Gu, X. Wu et al., "Major causes of death among men and women in China," *The New England Journal of Medicine*, vol. 353, no. 11, pp. 1124–1134, 2005.
- [3] M. D. Cerqueira, N. J. Weissman, V. Dilsizian et al., "Standardized myocardial scintigraphy and nomenclature for tomographic imaging of the heart: a statement for healthcare professionals from the Cardiac Imaging Committee of the Council on Clinical Cardiology of the American Heart Association," *Circulation*, vol. 105, no. 4, pp. 539–542, 2002.
- [4] R. J. Gibbons, J. Abrams, K. Chatterjee et al., "ACC/AHA 2002 guideline update for the management of patients with chronic stable angina—summary article: a report of the American College of Cardiology/American Heart Association Task Force on Practice Guidelines (Committee on the Management of Patients With Chronic Stable Angina)," *Journal of the American College of Cardiology*, vol. 41, no. 1, pp. 159–168, 2003.
- [5] W. Wijns, P. Kolh, N. Danchin et al., "Guidelines on myocardial revascularization," *European Heart Journal*, vol. 31, pp. 2501–2555, 2010.
- [6] J. M. Jensen, K. A. Øvrehus, L. H. Nielsen, J. K. Jensen, H. M. Larsen, and B. L. Nørgaard, "Paradigm of pretest risk stratification before coronary computed tomography," *Journal of Cardiovascular Computed Tomography*, vol. 3, no. 6, pp. 386–391, 2009.
- [7] N. R. Mollet, F. Cademartiri, C. Van Mieghem et al., "Adjunctive value of CT coronary angiography in the diagnostic work-up of patients with typical angina pectoris," *European Heart Journal*, vol. 28, no. 15, pp. 1872–1878, 2007.
- [8] R. G. E. J. Groutars, J. F. Verzijlbergen, M. M. C. Tiel-Van Buul et al., "The accuracy of 1-day dual-isotope myocardial SPECT in a population with high prevalence of coronary artery disease," *International Journal of Cardiovascular Imaging*, vol. 19, no. 3, pp. 229–238, 2003.
- [9] M. R. Patel, E. D. Peterson, D. Dai et al., "Low diagnostic yield of elective coronary angiography," *The New England Journal of Medicine*, vol. 362, no. 10, pp. 886–895, 2010.
- [10] "Pharmacologic stress testing," in *Nuclear Cardiac Imaging Principles and Applications*, A. E. Iskandrian and E. V. Garcia, Eds., pp. 293–315, Oxford University Press, New York, NY, USA, 4th edition, 2008.
- [11] R. R. Russell III and B. L. Zaret, "Nuclear cardiology: present and future," *Current Problems in Cardiology*, vol. 31, no. 9, pp. 557–629, 2006.
- [12] G. Germano, H. Kiat, P. B. Kavanagh et al., "Automatic quantification of ejection fraction from gated myocardial perfusion SPECT," *Journal of Nuclear Medicine*, vol. 36, no. 11, pp. 2138–2147, 1995.
- [13] S. R. Underwood, C. Anagnostopoulos, M. Cerqueira et al., "Myocardial perfusion scintigraphy: the evidence," *European Journal of Nuclear Medicine and Molecular Imaging*, vol. 31, pp. 261–291, 2004.
- [14] J. Heo and A. S. Iskandrian, "Technetium-labeled myocardial perfusion agents," *Cardiology Clinics*, vol. 12, no. 2, pp. 187–198, 1994.
- [15] B. L. Zaret, P. Rigo, F. J. T. Wackers et al., "Myocardial perfusion imaging with <sup>99m</sup>Tc tetrofosmin: comparison to <sup>201</sup>Tl imaging and coronary angiography in a phase III multicenter trial," *Circulation*, vol. 91, no. 2, pp. 313–319, 1995.
- [16] J. J. Mahmarian and M. S. Verani, "Exercise thallium-201 perfusion scintigraphy in the assessment of coronary artery disease," *American Journal of Cardiology*, vol. 67, no. 14, pp. 2D–11D, 1991.
- [17] D. D. Miller, L. T. Younis, B. R. Chaitman, and H. Stratmann, "Diagnostic accuracy of dipyridamole technetium <sup>99m</sup>-labeled sestamibi myocardial tomography for detection of coronary artery disease," *Journal of Nuclear Cardiology*, vol. 4, no. 1, pp. 18–24, 1997.

- [18] Z. He, A. S. Iskandrian, N. C. Gupta, and M. S. Verani, "Assessing coronary artery disease with dipyridamole technetium-99m-tetrofosmin SPECT: a multicenter trial," *Journal of Nuclear Medicine*, vol. 38, no. 1, pp. 44–48, 1997.
- [19] A. Boschi, C. Bolzati, L. Uccelli et al., "A class of asymmetrical nitrido 99mTc heterocomplexes as heart imaging agents with improved biological properties," *Nuclear Medicine Communications*, vol. 23, no. 7, pp. 689–693, 2002.
- [20] A. Boschi, L. Uccelli, C. Bolzati et al., "Synthesis and biologic evaluation of monocationic asymmetric 99mTc-nitride heterocomplexes showing high heart uptake and improved imaging properties," *Journal of Nuclear Medicine*, vol. 44, no. 5, pp. 806–814, 2003.
- [21] C. Bolzati, M. Cavazza-Ceccato, S. Agostini, S. Tokunaga, D. Casara, and G. Bandoli, "Subcellular distribution and metabolism studies of the potential myocardial imaging agent [99mTc(N)(DBODC)(PNP5)]<sup>+</sup>," *Journal of Nuclear Medicine*, vol. 49, no. 8, pp. 1336–1344, 2008.
- [22] C. Cittanti, L. Uccelli, M. Pasquali et al., "Whole-body biodistribution and radiation dosimetry of the new cardiac tracer 99mTc-N-DBODC," *Journal of Nuclear Medicine*, vol. 49, no. 8, pp. 1299–1304, 2008.
- [23] K. Hatada, L. M. Riou, M. Ruiz et al., "99mTc-N-DBODC5, a new myocardial perfusion imaging agent with rapid liver clearance: comparison with 99mTc-sestamibi and 99mTc-tetrofosmin in rats," *Journal of Nuclear Medicine*, vol. 45, no. 12, pp. 2095–2101, 2004.
- [24] T. Takeda, J. Wu, and T. T. Lwin, "99mTc-N-DBODC5: a novel myocardial perfusion imaging agent for diagnosis of coronary artery disease, a review," *Recent Patents on Cardiovascular Drug Discovery*, vol. 1, no. 2, pp. 161–166, 2006.
- [25] K. Hatada, M. Ruiz, L. M. Riou et al., "Organ biodistribution and myocardial uptake, washout, and redistribution kinetics of Tc-99m N-DBODC5 when injected during vasodilator stress in canine models of coronary stenoses," *Journal of Nuclear Cardiology*, vol. 13, no. 6, pp. 779–790, 2006.
- [26] W. Zhang, W. Fang, B. Li, X. Wang, and Z. He, "Experimental study of [99mTc(PNP5)(DBODC)]<sup>+</sup> as a new myocardial perfusion imaging agent," *Cardiology*, vol. 112, no. 2, pp. 89–97, 2009.
- [27] M. E. Marmion, S. R. Woulfe, W. L. Neumann, D. L. Nosco, and E. Deutsch, "Preparation and characterization of technetium complexes with Schiff base and phosphine coordination. 1. Complexes of technetium-99g and -99m with substituted acac2en and trialkyl phosphines (where acac2en = N,N'-ethylenebis[acetylacetonate iminato])," *Nuclear Medicine and Biology*, vol. 26, no. 7, pp. 755–770, 1999.
- [28] C. Bolzati, L. Uccelli, A. Boschi et al., "Synthesis of a novel class of nitrido Tc-99m radiopharmaceuticals with phosphino-thiol ligands showing transient heart uptake," *Journal of Inorganic Biochemistry*, vol. 78, no. 3, pp. 369–374, 2000.
- [29] M. J. Henzlova, M. D. Cerqueira, J. J. Mahmarian, and S. Yao, "Stress protocols and tracers," *Journal of Nuclear Cardiology*, vol. 13, no. 6, pp. e80–e90, 2006.
- [30] C. L. Hansen, R. A. Goldstein, D. S. Berman et al., "Myocardial perfusion and function single photon emission computed tomography," *Journal of Nuclear Cardiology*, vol. 13, no. 6, pp. e97–e120, 2006.
- [31] P. Flamen, A. Bossuyt, and P. R. Franken, "Technetium-99m-tetrofosmin in dipyridamole-stress myocardial SPECT imaging: intraindividual comparison with technetium-99m-sestamibi," *Journal of Nuclear Medicine*, vol. 36, no. 11, pp. 2009–2015, 1995.
- [32] N. Tamaki, N. Takahashi, M. Kawamoto et al., "Myocardial tomography using technetium-99m-tetrofosmin to evaluate coronary artery disease," *Journal of Nuclear Medicine*, vol. 35, no. 4, pp. 594–600, 1994.
- [33] M. D. Cerqueira, N. J. Weissman, V. Dilsizian et al., "Standardized myocardial segmentation and nomenclature for tomographic imaging of the heart: a statement for healthcare professionals from the Cardiac Imaging Committee of the Council on Clinical Cardiology of the American Heart Association," *Journal of Nuclear Cardiology*, vol. 9, no. 2, pp. 240–245, 2002.
- [34] T. Sharir, G. Germano, X. Kang et al., "Prediction of myocardial infarction versus cardiac death by gated myocardial perfusion SPECT: risk stratification by the amount of stress-induced ischemia and the poststress ejection fraction," *Journal of Nuclear Medicine*, vol. 42, no. 6, pp. 831–837, 2001.
- [35] S. H. Braat, B. Leclercq, R. Itti, A. Lahiri, B. Sridhara, and P. Rigo, "Myocardial imaging with technetium-99m-tetrofosmin: comparison of one-day and two-day protocols," *Journal of Nuclear Medicine*, vol. 35, no. 10, pp. 1581–1585, 1994.
- [36] G. Germano, T. Chua, H. Kiat, J. S. Areeda, and D. S. Berman, "A quantitative phantom analysis of artifacts due to hepatic activity in technetium-99m myocardial perfusion SPECT studies," *Journal of Nuclear Medicine*, vol. 35, no. 2, pp. 356–359, 1994.
- [37] A. K. Paul and H. A. Nabi, "Gated myocardial perfusion SPECT: basic principles, technical aspects, and clinical applications," *Journal of Nuclear Medicine Technology*, vol. 32, no. 4, pp. 179–187, 2004.
- [38] J. Nuyts, P. Dupont, V. Van den Maegdenbergh, S. Vleugels, P. Suetens, and L. Mortelmans, "A study of the liver-heart artifact in emission tomography," *Journal of Nuclear Medicine*, vol. 36, no. 1, pp. 133–139, 1995.



**Hindawi**  
Submit your manuscripts at  
<http://www.hindawi.com>

