

Clinical Study

Topical 100% Serum Eye Drops for Treating Corneal Epithelial Defect after Ocular Surgery

**Kaevalin Lekhanont,¹ Passara Jongkhajornpong,¹
Lulin Choubtum,² and Varintorn Chuckpaiwong¹**

¹ Department of Ophthalmology, Ramathibodi Hospital, Mahidol University, Rama VI Road, Rajathevi, Bangkok 10400, Thailand

² Ramathibodi Research Center, Ramathibodi Hospital, Mahidol University, Rama VI Road, Rajathevi, Bangkok 10400, Thailand

Correspondence should be addressed to Kaevalin Lekhanont; lekhanont@yahoo.com

Received 22 April 2013; Revised 5 July 2013; Accepted 9 July 2013

Academic Editor: Nick Di Girolamo

Copyright © 2013 Kaevalin Lekhanont et al. This is an open access article distributed under the Creative Commons Attribution License, which permits unrestricted use, distribution, and reproduction in any medium, provided the original work is properly cited.

The purpose of this study was to investigate the efficacy and safety of topical 100% serum eye drops for corneal epithelial defect after ocular surgery. A total of 181 patients who received topical 100% serum therapy for the treatment of corneal epithelial defect following several different types of ocular surgery were recruited into this study. Each patient already failed conventional medical therapy before being prescribed 100% serum eye drops. Slit-lamp biomicroscopic examination with fluorescein staining was performed at baseline and all follow-up visits. The main outcome measures were the rate of complete healing of the corneal epithelial defect and incidence of adverse events. One hundred and seventy-eight eyes (98.34%) received autologous serum eye drops, and 3 (1.66%) received allogeneic serum eye drops. The overall success rate of treating persistent postoperative epithelial defect using 100% serum eye drops was 93.92% (95% CI 0.88–0.98). The median time to complete corneal epithelialization was 4 days (95% CI 4–5). Adverse reactions were observed in 3 patients (1.66%), including sticky sensation with minimal eye discomfort and asymptomatic trace corneal subepithelial infiltration. No serious complications were reported. In conclusion, 100% serum eye drops are effective, safe, and tolerable for treating postoperative corneal epithelial defect following ocular surgeries.

1. Introduction

Autologous serum application for the treatment of ocular surface disease has been dated back at least to 1975 when it was used via a mobile perfusion pump to treat ocular alkali injuries [1]. Later, in 1984, Fox et al. first described a successful use of autologous serum as an eye drop in patients with dry eye [2]. However, it was not until the late 1990s that scientific interest in the use of autologous serum eye drops emerged due to the research of Tsubota et al. [3, 4]. Initial works were subsequently continued by many pioneers over the following years. Today, this treatment modality has become popular and gained widespread acceptance as an adjuvant therapy for various ocular surface disorders, including dry eye, persistent epithelial defect, neurotrophic keratopathy, recurrent erosion syndrome, and superior limbic keratoconjunctivitis. Topical autologous serum has also been found to be beneficial in promoting graft reepithelialization following penetrating

keratoplasty [5–7]. Additionally, serum eye drops appeared to allow corneal epithelial wounds after vitreoretinal surgery to heal effectively and faster than artificial tears [8, 9].

The concept of using serum as natural tear substitutes is based on the finding that serum contains essential ocular surface nutrients, such as epidermal growth factor (EGF), transforming growth factor- $(\text{TGF-}\beta)$, platelet-derived growth factors (PDGF), neurotrophic factors, fibronectin, vitamin A, vitamin E, cytokines, and bacteriostatic components, which are not present in artificial tears but exist in normal tears. The pH, osmolality, and biomechanical characteristics of serum also resemble those of natural tears. In addition, serum is generally free of preservatives, stabilizers, or additives [10]. However, the concentrations of the epitheliotropic factors in serum and tear fluids are dissimilar. Since $\text{TGF-}\beta$ is known to have antiproliferative properties in a dose-dependent manner and its level in serum is approximately 5 times higher than that in tears, autologous serum eye drops are

usually prepared as a 20% dilution to prevent this potentially harmful effect [11–13]. Nonetheless, dilution may reduce the concentration of other beneficial factors at the same time, particularly EGF and fibronectin, which are proven to support proliferation and migration of corneal epithelial cells [14]. Although most published studies have reported the use of 20% autologous serum eye drops for treating a number of ocular surface conditions, some demonstrated good results in terms of both efficacy and safety at higher concentrations of 50–100% as well [6, 15–17]. The undiluted autologous serum has previously been shown to be more effective than 20% serum in the epithelial healing process of mechanical corneal ulcers in animal study [18]. Additionally, undiluted serum resulted in better human epithelial cell migration than diluted one, probably because of the higher concentration of fibronectin [19]. Therefore, we conducted a prospective study to investigate the therapeutic effects of topical 100% serum eye drops for corneal epithelial defect after ocular surgery.

2. Methods

2.1. Study Design. This was a single-center, prospective, and interventional study, assessing the ability of topical 100% serum eye drops in the management of corneal epithelial defect following various ocular surgeries.

2.2. Participants. This trial was conducted between March 2008 and December 2012, at Ramathibodi Hospital, Bangkok, Thailand. The study protocol adhered to the tenets of the *Declaration of Helsinki* and was approved by the ethics committee of Mahidol University School of Medicine. A total of 181 consecutive patients who received topical 100% serum therapy for the treatment of corneal epithelial defect after several different types of ocular surgery were recruited into this study. The eligibility criteria included

- (1) having uneventful ocular surgery;
- (2) having total corneal epithelial defect on 1 day following surgery;
- (3) persistent postoperative epithelial defect longer than 1 week;
- (4) receiving standard postoperative drug regimen tailored to the individual, taking into account the type of surgery and indication for surgery;
- (5) no history of allergy to the medications used in this study;
- (6) good compliance with the study regimen and availability for the duration of the entire study period;
- (7) nonpregnant or lactating women.

Each patient already failed conventional medical treatments, for example, preservative-free artificial tears, lubricating gel/ointment, anti-inflammatory agents, punctal plugs, and bandage contact lenses, before being prescribed 100% serum eye drops. All patients were informed regarding the advantages, disadvantages, and potential side effects of this modality such as sticky sensation or ocular discomfort

and the possible risks of the procedure. Written informed consent was obtained prior to enrollment. Except for nonpreserved artificial tears (0.18% sodium hyaluronate) which were replaced with serum eye drops, concurrent therapy consisted of needed preexisting medications in similar or decreased dosages, including topical corticosteroids, antibiotics and/or antifungals, or antiglaucoma drugs.

Persistent or delayed healing epithelial defect has been defined as an epithelial defect that does not heal within the expected time course [20]. It has been suggested that the length of time required for healing directly correlated with the length of time a persistent epithelial defect has been present [19]. Some studies applied the serum earlier in the disease course rather than as a last resort since the patients might derive as much benefits as those who were recalcitrant to standard treatments [9, 21]. Furthermore, corneal graft re-epithelialization after corneal transplantation usually takes no longer than 1 week [22]. Therefore, in this study, the serum eye drops were used if the postoperative corneal epithelial defect persisted longer than 1 week to minimize the risks of infection, subepithelial haze, corneal melting, and perforation which could occur with prolonged duration of epithelial defects.

2.3. Interventions. Autologous serum eye drops were prepared according to the standardized protocol of Geerling et al. and Liu et al. [14, 19]. Briefly, confirmation of the absence of human immunodeficiency virus, syphilis, and hepatitis B and C infections in every patient must be carried out. Venipuncture was performed at the antecubital fossa under aseptic conditions, and 50–100 mL of whole blood was collected into sterile tubes without clot activator or anticoagulant. The tubes were left standing for 2 hours at room temperature (18–25°C) in an upright position for complete clotting, followed by centrifugation at 3000 g for 15 minutes. The supernatant serum was transferred aseptically into sterile plastic tubes in a laminar air flow hood. The volume retrieved was determined and filter sterilized (0.2 µm) with no dilution. Portions of 1–2 mL were aliquoted into individual colored eyedropper bottles. The bottles were sealed and labeled with the name, hospital number of the patient, the date of production, and identification as serum for topical use in the eye and dosage frequency. All preparations were performed by only one well-trained medical staff, in a semisterile environment, using single-use sterile supplies and a biologic safety cabinet, optimally equipped with ultraviolet light protection to avoid microbial contamination and vitamin A degradation. No more than one blood sample from one person was manipulated at the same time. Following this protocol, 50 mL of whole blood yielded approximately 20–25 mL of serum. Allogeneic serum donated from a family member was used when a patient's own serum was unsuitable or unavailable for processing into autologous serum eye drops, including patients with positive viral or syphilis serology, septicemia, significant cardiovascular diseases, and severe anemia and infants or the extremely elderly.

Patients were instructed to store all bottles of serum in their freezer ideally at –20°C and thaw one bottle for use at a time in the refrigerator at +4°C. A shelf life for the thawed

bottle was set at 24 hours; it was kept in the refrigerator (+4°C) after each use and discarded at the end of the day. The serum eye drops must be used within 3 months after date of production. Even though some growth factor peptides such as EGF, TGF- β , and insulin-like growth factor 1 (IGF₁) were relatively temperature and time resistant, substance P (SubP) and calcitonin gene-related peptide (CGRP) significantly degraded at -15°C in 6 weeks, +4°C in 24 hours, and +25°C in 6 hours [23]. However, endotoxin levels did not significantly increase at +25°C in 24 hours [23]. Consequently, if the domestic freezer and refrigerator had no thermometer or the temperatures seemed to be greater than the optimum, patients were asked to place the bottles inside and finish the eye drops within a shorter storage time which was 12 hours rather than 24 hours for an active bottle and 1.5 months instead of 3 months for frozen bottles to ensure stability and sterility of the serum tear. The frequency of instillation was every 2 hours while awake until the defect was healed. After epithelial healing achieved, the serum eye drops were gradually tapered to 4 times daily for an additional week or until the serum ran out.

During administration of serum eye drops, the patients were evaluated every day for admitted patients and every 1-2 days for outpatients until there was a total corneal epithelialization. Slit-lamp biomicroscopic examination with fluorescein staining was performed at baseline and all follow-up visits. The size of the epithelial defect was measured in two linear dimensions, the longest linear diameter and the largest one perpendicular to it, within the confines of the epithelial defect with the help of fluorescein staining and a standard slit lamp under 10x magnification [24].

2.4. Outcome Measures. Primary outcome measures were complete healing of the corneal epithelial defect and incidence of adverse events. Secondary outcomes were time to complete corneal epithelialization, probability of healing at certain time points during followup, and the relationship between subject characteristics and outcomes. Success was defined as the complete closure of corneal epithelial lesions. Treatment failure was defined if (a) there was no objective improvement in corneal epithelial healing within 1 month of serum therapy, (b) the lesion was enlarging or worsening, or (c) surgical intervention was necessary.

2.5. Statistical Analyses. Statistical analyses were performed with the statistical software package STATA version 11.1 (Stata Corp, College Station, TX, USA). Mean and standard deviation (SD) or median and range were used to describe continuous data. Frequency and percentage were used for categorical data. For prevalence estimates, the 95% confidence intervals (CIs) are provided. Kaplan-Meier survival analysis was used to estimate the success rate and overall probability of the event (complete corneal epithelialization) occurring at different time points. Related factors for corneal reepithelialization were first examined in univariate analyses by the log-rank test and simultaneously in a Cox proportional hazards regression analysis. Variables with $P < 0.05$ in univariate analysis were selected for Cox regression multivariate analysis. A $P < 0.05$ was considered to be statistically significant.

TABLE 1: Participant baseline characteristics.

Characteristics	Number (%)
Total patient numbers	181 (100)
Age (years)	
Mean \pm SD	62.39 \pm 14.28
Range	34–89
Sex	
Male	89 (49.17)
Female	92 (50.83)
Laterality	
Right eye	85 (46.96)
Left eye	96 (53.04)
Operations	
(i) Penetrating keratoplasty	99 (25.78)
(ii) Anterior lamellar keratoplasty	40 (10.42)
(iii) Pars plana vitrectomy with corneal epithelial debridement	16 (4.17)
(iv) Combined PK and cataract surgery	12 (3.13)
(v) Phototherapeutic keratectomy	6 (1.56)
(vi) Trabeculectomy with mitomycin C	3 (0.78)
(vii) Boston keratoprosthesis	3 (0.78)
(viii) Excision of ocular surface squamous neoplasia	2 (0.52)
Diabetes mellitus	45 (24.86)

3. Results

Of the 181 eyes, 178 eyes (98.34%) received autologous serum eye drops, and 3 (1.66%) received allogeneic serum eye drops. The reasons for using allogeneic serum eye drops in some cases included human immunodeficiency virus (HIV) infection (1) and elderly with multiple systemic diseases (2). Allogeneic serum was taken from the patient's spouse (1) and offspring (2). The donors were tested for blood-borne diseases such as HIV, hepatitis B and C viruses and syphilis using standard blood bank screening tests to ensure that their serum was suitable for processing into serum eye drops. All patients were followed up for a minimum of 3 months. Patient baseline characteristics are summarized in Table 1. The majority of patients underwent corneal transplantation surgery either penetrating or lamellar keratoplasty (151 eyes, 83.43%), followed by vitreoretinal surgery (16 eyes, 8.84%), and laser corneal surgery (6 eyes, 3.31%), respectively. A history of DM was found in 45 patients (24.86%). Most patients had blood draws only once (160 patient, 88.40%). The remaining required multiple blood draws secondary to delayed response or treatment failure.

The overall success rate (complete corneal epithelialization) of treating persistent postoperative epithelial defect using 100% serum eye drops was 93.92% (170/181 eyes; 95% CI 0.88–0.98). The median time to complete corneal epithelialization was 4 days (95% CI 4–5) (Figure 1). The probability of achieving complete corneal epithelial healing during the followup is shown in Table 2. The presence of DM and type of operation did not have significant

TABLE 2: Probability of achieving complete corneal epithelialization during followup.

Time (day)	Probability of the events (%)	SE	95% CI
7	80.68	0.04	71.86–88.14
14	93.18	0.03	86.66–97.21
21	94.55	0.02	88.27–98.07
28	96.36	0.02	90.08–99.14
35	—	—	—
42	—	—	—
49	—	—	—
56	—	—	—
61	—	—	—

SE: standard error; CI: confidence interval.

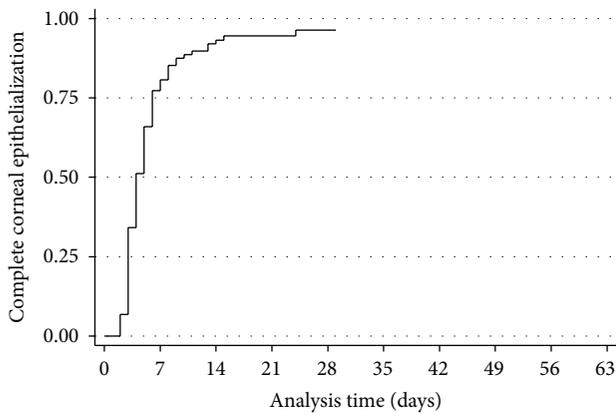

FIGURE 1: Kaplan-Meier survival analysis shows the time to complete corneal epithelialization in patients receiving autologous/allogeneic serum eye drops.

impacts on corneal re-epithelialization time ($P = 0.34$ and 0.21 , resp.). Three patients undergoing PK for herpetic neurotrophic corneal scar (1), graft failure after resolution of acanthamoeba keratitis (1), and multiple graft failure with secondary Sjögren's syndrome caused by rheumatoid arthritis (1) developed new corneal epithelial defect after initially complete epithelialization and weaning of serum eye drops. The serum eye drops were reintroduced, and the condition improved significantly 1 week later. The summary of the clinical details of 11 patients (6.08%) who did not respond to serum eye drops is presented in Table 3. These patients had signs of worsening including enlarged epithelial defect and stromal thinning 2 weeks after treatment. The dosage of serum tear was increased to every hour, but the lesion was not ameliorated and finally required surgical intervention.

Adverse reactions were observed in 3 patients (1.66%) receiving autologous serum eye drops. Two patients had sticky sensation with minimal eye discomfort, and 1 patient developed asymptomatic trace corneal subepithelial infiltration, but none of these patients discontinued treatment. The infiltrates disappeared after the epithelium healed, leaving no haze or scar. No side effects were seen in patients receiving allogeneic serum eye drops. Also, no serious complications

such as infectious keratitis were reported during the entire study period.

4. Discussion

Over the years, there has been reliable evidence in the literature regarding the success in the treatment of ocular surface disease with the use of serum eye drops [25–36]. However, most of these studies are retrospective and run different protocols for the production of the serum. The concentration of serum eye drops in these studies also varied (from 20% to 100%). A variety of steps of serum production, including clotting time, centrifugation time and force, dilution, and diluents, might yield various concentrations of the epitheliotropic factors in the resulting serum, and these differing levels can have different effects on the ocular surface healing process [37]. The most preferred concentration applied in previous studies is 20%. The rationale for diluting the serum 1:5 is used to decrease the concentration of TGF- β in serum to a level equivalent to that in natural tears because the very first study, using low centrifugation speed, revealed a fivefold greater concentration of TGF- β in serum than in tears, possibly retarding epithelial wound healing [3]. Nonetheless, a high centrifugation force was used for serum preparation in the later study, and they found a much lower concentration of TGF- β than was seen in the early report [14]. In this study, undiluted serum eye drops were used instead of diluted ones since we believed that 100% serum eye drops would provide higher concentration of growth factors as well as reduce the risk of dropper bottle contamination due to less manipulation of the serum. With the optimized manufacturing protocol [14], the serum and tear concentration of TGF- β are supposed to be similar, and dilution may not be necessitated.

Our study demonstrated overall high success rates with 100% serum eye drops in the management of corneal epithelial defect following various ocular surgeries. These favorable results from this large-scale study resemble those found in small pilot studies using higher concentration eye drops (50–100%) [6–8, 17]. Previous study evaluating the effect of routine use of postoperative 20% topical autologous serum in accelerating graft re-epithelialization revealed that 91.5% of patients had complete corneal epithelial healing within 2 weeks [5]. In this study, we started 100% serum eye drops when the corneal epithelial defect persisted for more than 1 week, not immediately following the surgery like previous study, and found that 93.2% achieved complete epithelial closure within 2 weeks after treatment. The similar high percentage of rapid healing even though the serum drops were applied later in this current study is possibly due to the use of higher serum concentration. Earlier therapy of greater serum concentration might be able to induce faster recovery.

Despite the fact that most postoperative epithelial defects could finally heal in an acceptable time frame without the use of serum drops, shortening the healing time would help to minimize recovery time, decrease the risk of chronic epithelial defect-related complications, and reduce the length of stay and hospitalization costs, especially in patients with low socioeconomic status.

TABLE 3: Summary of 11 patients unresponsive to serum eye drops treatment.

Diagnosis	Indication	Number (%)	Increased dosage	Further treatment
Alkali injuries	Tectonic PK	1 (0.55)	100% ASE q 1 hr	AMT with tarsorrhaphy
Ocular cicatricial pemphigoid	Therapeutic PK	1 (0.55)	100% AlloSE q 1 hr	AMT with tarsorrhaphy
Severe fungal keratitis	Therapeutic PK	2 (1.10)	100% ASE q 1 hr	AMT (2), Gunderson conjunctival flap (1)
Stevens-Johnson syndrome				
(i) Corneal ulcer failed medical therapy	Therapeutic PK	2 (1.10)	100% ASE q 1 hr	AMT with tarsorrhaphy (2)
(ii) Corneal melting and perforation	Therapeutic PK	2 (1.10)	100% ASE q 1 hr	AMT with tarsorrhaphy (1), evisceration (1)
(iii) Post-Boston keratoprosthesis surgery	Optical	3 (1.66)	100% ASE q 1 hr	Regraft, glue adhesion, and tarsorrhaphy (2), evisceration (1)

ASE: autologous serum eye drops; AlloSE: allogeneic serum eye drops; PK: penetrating keratoplasty; AMT: amniotic membrane transplantation.

From this observation, although we could not assert the superiority of undiluted serum over diluted serum eye drops, it implies that 100% serum clinically provides at least as effective as lower concentration drops in enhancing corneal epithelial wound closure and does not seem to have detrimental effects on the healing process. Another advantage of undiluted serum is the lower risk of contamination, particularly if the serum is prepared in unit dose for daily use. The addition of diluents or antibiotics to the compound to prevent microbial growth is unnecessary, thus reducing the costs of production of serum eye drops. Furthermore, the possible toxicity of diluents on corneal epithelial cells is totally avoided.

However, the major drawbacks of using undiluted serum eye drops are the inconvenience of repeated blood draws, large volume of blood collection, and potential ocular irritation associated with extra viscosity of the eye drops. In this study, although high concentrations of serum proteins in 100% serum can alter the osmolarity and pH of the preparation [17], very few patients had ocular discomfort which was tolerable. Subclinical corneal infiltration was found in only 1 patient, probably caused by immune complex deposition similar to previous studies [6, 38]. Additionally, most patients healed quickly within 2 weeks, and 88.40% had a single venipuncture. Nonetheless, few patients took weeks to heal or developed new corneal epithelial defect after initially complete closure and stopping using serum eye drops. This means that some patients required serum eye drops for an extended period of time to prevent a recurrent epithelial breakdown after initial epithelialization. A continuation of diluted serum eye drops after withdrawal of undiluted serum might be a good choice to avoid any inconvenience and cost of repeated phlebotomy. Allogeneic serum is another viable option especially when a large quantity of blood is needed, and patients are medically unable to give blood samples. Nevertheless, it must be used extremely carefully because the serum includes not only beneficial factors for the ocular surface but also harmful and unknown infectious factors. Prior to starting allogeneic serum drops to our 3 patients, all methods of treatment for corneal re-epithelialization have been performed; however, the total corneal epithelial defect in graft still persisted 1 week after PK. One patient had HIV infection which was considered as

a contraindication of autologous serum eye drops because of the risk of viral transmission to third parties [14]. The other 2 patients had multiple systemic diseases and believed that large amount venesection would result in further weakness. Hence, allogeneic serum eye drops from related donors had to be used as an alternative treatment.

Unsurprisingly, 11 cases with preexisting definite diseases including total LSCD due to alkali injuries, ocular cicatricial pemphigoid, Stevens-Johnson syndrome, and postlimbus to limbus therapeutic keratoplasty for severe fungal infection were unresponsive to serum treatment. This approach improves the ocular surface environment but does not directly address the basic pathologic conditions of these diseases. Correcting and controlling the underlying illness is crucial.

There are some limitations of this study. First, our study population predominantly consisted of patients with PK, and the sample size in other types of operations was relatively small. This may affect the statistical significance of the results. Second, no "washout period" was used, since we were trying to identify whether serum would have an additional effect on epithelial healing over conventional therapy, not comparing the efficacy of serum against standard treatments. Also, giving serum alone without continuing the other treatments may have caused harm to some patients. Third, the follow-up time was short, and information on disease recurrence was not gathered because most of our patients were referred from a long distance, and thus they were eventually returned to their local ophthalmologists for followup.

In conclusion, the results of this study indicate that 100% serum eye drops are effective, safe, and tolerable for treating postoperative corneal epithelial defect following various ocular surgeries. Future research is needed to fully understand the short- and long-term effects of human serum on each stage of corneal healing and to determine the optimum concentration of serum for specific diseases. Prospective, randomized, masked, and controlled clinical trial to test the safety and efficacy of serum therapy at varying concentrations, with different preparations, and for various indications would guide the acquisition of the knowledge and strength to properly implement serum eye drops as a standard treatment modality.

Acknowledgment

This study was funded in part by a Cornea Research Grant from the Department of Ophthalmology, Faculty of Medicine, Ramathibodi Hospital, Mahidol University, Bangkok, Thailand. All authors have no financial or proprietary interests in any products mentioned herein.

References

- [1] R. A. Ralph, M. G. Doane, and C. H. Dohlman, "Clinical experience with a mobile ocular perfusion pump," *Archives of Ophthalmology*, vol. 93, no. 10, pp. 1039–1043, 1975.
- [2] R. I. Fox, R. Chan, and J. B. Michelson, "Beneficial effect of artificial tears made with autologous serum in patients with keratoconjunctivitis sicca," *Arthritis and Rheumatism*, vol. 27, no. 4, pp. 459–461, 1984.
- [3] K. Tsubota, E. Goto, S. Shimmura, and J. Shimazaki, "Treatment of persistent corneal epithelial defect by autologous serum application," *Ophthalmology*, vol. 106, no. 10, pp. 1984–1989, 1999.
- [4] K. Tsubota, E. Goto, H. Fujita et al., "Treatment of dry eye by autologous serum application in Sjogren's syndrome," *British Journal of Ophthalmology*, vol. 83, no. 4, pp. 390–395, 1999.
- [5] Y. Chen, F. Hu, J. Huang, E. P. Shen, T. Tsai, and W. Chen, "The effect of topical autologous serum on graft re-epithelialization after penetrating keratoplasty," *American Journal of Ophthalmology*, vol. 150, no. 3, pp. 352.e2–359.e2, 2010.
- [6] A. C. Poon, G. Geerling, J. K. G. Dart, G. E. Fraenkel, and J. T. Daniels, "Autologous serum eyedrops for dry eyes and epithelial defects: clinical and in vitro toxicity studies," *British Journal of Ophthalmology*, vol. 85, no. 10, pp. 1188–1197, 2001.
- [7] A. I. Fernando, B. J. L. Burton, G. T. Smith, and M. C. Corbett, "Autologous serum drop-dependent re-epithelialisation following penetrating keratoplasty in chronic graft vs host disease," *Eye*, vol. 19, no. 7, pp. 823–825, 2005.
- [8] S. D. Schulze, W. Sekundo, and P. Kroll, "Autologous serum for the treatment of corneal epithelial abrasions in diabetic patients undergoing vitrectomy," *American Journal of Ophthalmology*, vol. 142, no. 2, pp. 207–211, 2006.
- [9] W. Huang, C. Chiang, and Y. Tsai, "Autologous serum eye drops for treating persistent corneal epithelial defect after vitreoretinal surgery," *Cornea*, vol. 27, no. 9, p. 1097, 2008.
- [10] L. Liu, D. Hartwig, S. Harloff et al., "Corneal epitheliotropic capacity of three different blood-derived preparations," *Investigative Ophthalmology and Visual Science*, vol. 47, no. 6, pp. 2438–2444, 2006.
- [11] J. Imanishi, K. Kamiyama, I. Iguchi, M. Kita, C. Sotozono, and S. Kinoshita, "Growth factors: Importance in wound healing and maintenance of transparency of the cornea," *Progress in Retinal and Eye Research*, vol. 19, no. 1, pp. 113–129, 2000.
- [12] T. Kojima, A. Higuchi, E. Goto, Y. Matsumoto, M. Dogru, and K. Tsubota, "Autologous serum eye drops for the treatment of dry eye diseases," *Cornea*, vol. 27, no. 1, pp. S25–S30, 2008.
- [13] C. Yamada, K. E. King, and P. M. Ness, "Autologous serum eyedrops: literature review and implications for transfusion medicine specialists," *Transfusion*, vol. 48, no. 6, pp. 1245–1255, 2008.
- [14] G. Geerling, S. MacLennan, and D. Hartwig, "Autologous serum eye drops for ocular surface disorders," *British Journal of Ophthalmology*, vol. 88, no. 11, pp. 1467–1474, 2004.
- [15] A. Jover Botella, J. F. Márquez Peiró, K. Márques, N. Monts Cambero, and J. Selva Otaolauruchi, "Effectiveness of 100% autologous serum drops in ocular surface disorders," *Farmacia Hospitalaria*, vol. 35, no. 1, pp. 8–13, 2011.
- [16] B. A. Noble, R. S. K. Loh, S. MacLennan et al., "Comparison of autologous serum eye drops with conventional therapy in a randomised controlled crossover trial for ocular surface disease," *British Journal of Ophthalmology*, vol. 88, no. 5, pp. 647–652, 2004.
- [17] B. H. Jeng and W. J. Dupps Jr., "Autologous serum 50% eyedrops in the treatment of persistent corneal epithelial defects," *Cornea*, vol. 28, no. 10, pp. 1104–1108, 2009.
- [18] I. Akyol-Salman, "Effects of autologous serum eye drops on corneal wound healing after superficial keratectomy in rabbits," *Cornea*, vol. 25, no. 10, pp. 1178–1181, 2006.
- [19] L. Liu, D. Hartwig, S. Harloff, P. Herminghaus, T. Wedel, and G. Geerling, "An optimised protocol for the production of autologous serum eyedrops," *Graefes Archive for Clinical and Experimental Ophthalmology*, vol. 243, no. 7, pp. 706–714, 2005.
- [20] A. Watkins and D. C. Macaluso, "Pathogenesis of sterile corneal erosions and ulcerations," in *Cornea*, J. Krachmer, M. Mannis, E. Holland, and S. T. Feldman, Eds., pp. 151–164, Mosby, St. Louis, Mo, USA, 2005.
- [21] C. A. Dalmon, N. S. Chandra, and B. H. Jeng, "Use of autologous serum eyedrops for the treatment of ocular surface disease: first US experience in a large population as an insurance-covered benefit," *Archives of Ophthalmology*, vol. 130, no. 12, pp. 1612–1613, 2012.
- [22] J. Hori and J. W. Streilein, "Dynamics of donor cell persistence and recipient cell replacement in orthotopic corneal allografts in mice," *Investigative Ophthalmology and Visual Science*, vol. 42, no. 8, pp. 1820–1828, 2001.
- [23] J. C. Bradley, J. Simoni, R. H. Bradley, D. L. McCartney, and S. M. Brown, "Time- and temperature-dependent stability of growth factor peptides in human autologous serum eye drops," *Cornea*, vol. 28, no. 2, pp. 200–205, 2009.
- [24] N. Mukerji, R. B. Vajpayee, and N. Sharma, "Technique of area measurement of epithelial defects," *Cornea*, vol. 22, no. 6, pp. 549–551, 2003.
- [25] R. Lagnado, A. J. King, F. Donald, and H. S. Dua, "A protocol for low contamination risk of autologous serum drops in the management of ocular surface disorders," *British Journal of Ophthalmology*, vol. 88, no. 4, pp. 464–465, 2004.
- [26] N. Tananuvat, M. Daniell, L. J. Sullivan et al., "Controlled study of the use of autologous serum in dry eye patients," *Cornea*, vol. 20, no. 8, pp. 802–806, 2001.
- [27] T. Kojima, R. Ishida, M. Dogru et al., "The effect of autologous serum eyedrops in the treatment of severe dry eye disease: a prospective randomized case-control study," *American Journal of Ophthalmology*, vol. 139, no. 2, pp. 242–246, 2005.
- [28] A. L. Young, A. C. O. Cheng, H. K. Ng, L. L. Cheng, G. Y. S. Leung, and D. S. C. Lam, "The use of autologous serum tears in persistent corneal epithelial defects," *Eye*, vol. 18, no. 6, pp. 609–614, 2004.
- [29] S. Schrader, T. Wedel, R. Moll, and G. Geerling, "Combination of serum eye drops with hydrogel bandage contact lenses in the treatment of persistent epithelial defects," *Graefes Archive for Clinical and Experimental Ophthalmology*, vol. 244, no. 10, pp. 1345–1349, 2006.
- [30] Y. Ogawa, S. Okamoto, T. Mori et al., "Autologous serum eye drops for the treatment of severe dry eye in patients with

- chronic graft-versus-host disease," *Bone Marrow Transplantation*, vol. 31, no. 7, pp. 579–583, 2003.
- [31] T. Noda-Tsuruya, N. Asano-Kato, I. Toda, and K. Tsubota, "Autologous serum eye drops for dry eye after LASIK," *Journal of Refractive Surgery*, vol. 22, no. 1, pp. 61–66, 2006.
- [32] Y. Matsumoto, M. Dogru, E. Goto et al., "Autologous serum application in the treatment of neurotrophic keratopathy," *Ophthalmology*, vol. 111, no. 6, pp. 1115–1120, 2004.
- [33] K. S. Na and M. S. Kim, "Allogeneic serum eye drops for the treatment of dry eye patients with chronic graft-versus-host disease," *Journal of Ocular Pharmacology and Therapeutics*, vol. 28, no. 5, pp. 479–483, 2012.
- [34] C. A. Urzua, D. H. Vasquez, A. Huidobro et al., "Randomized double-blind clinical trial of autologous serum versus artificial tears in dry eye syndrome," *Current Eye Research*, vol. 37, no. 8, pp. 684–688, 2012.
- [35] J. A. Choi and S. Chung, "Combined application of autologous serum eye drops and silicone hydrogel lenses for the treatment of persistent epithelial defects," *Eye and Contact Lens*, vol. 37, no. 6, pp. 370–373, 2011.
- [36] N. G. Ziakas, K. G. Boboridis, C. Terzidou et al., "Long-term follow up of autologous serum treatment for recurrent corneal erosions," *Clinical and Experimental Ophthalmology*, vol. 38, no. 7, pp. 683–687, 2010.
- [37] B. H. Jeng, "Use of autologous serum in the treatment of ocular surface disorders," *Archives of Ophthalmology*, vol. 129, no. 12, pp. 1610–1612, 2011.
- [38] P. J. McDonnell, D. J. Schanzlin, and N. A. Rao, "Immunoglobulin deposition in the cornea after application of autologous serum," *Archives of Ophthalmology*, vol. 106, no. 10, pp. 1423–1425, 1988.



Hindawi

Submit your manuscripts at
<http://www.hindawi.com>

