

Research Article

HIPK2 Overexpression and Its Prognostic Role in Human Papillomavirus-Positive Tonsillar Squamous Cell Carcinoma

Mi Jung Kwon,¹ So Young Kang,² Eun Sook Nam,³ Seong Jin Cho,³ and Young-Soo Rho⁴

¹Department of Pathology, Hallym University Sacred Heart Hospital, Hallym University College of Medicine, Anyang, Gyeonggi-do 431-070, Republic of Korea

²Department of Pathology, Samsung Medical Center, Sungkyunkwan University College of Medicine, Seoul 135-710, Republic of Korea

³Department of Pathology, Kangdong Sacred Heart Hospital, Hallym University College of Medicine, Seoul 134-701, Republic of Korea

⁴Department of Otorhinolaryngology-Head and Neck Surgery, Ilsong Memorial Institute Head and Neck Cancer Center, Kangdong Sacred Heart Hospital, Hallym University College of Medicine, Seoul, Republic of Korea

Correspondence should be addressed to Mi Jung Kwon; mulank99@hallym.or.kr

Received 6 March 2017; Accepted 11 April 2017; Published 21 May 2017

Academic Editor: Claude Prigent

Copyright © 2017 Mi Jung Kwon et al. This is an open access article distributed under the Creative Commons Attribution License, which permits unrestricted use, distribution, and reproduction in any medium, provided the original work is properly cited.

Tonsillar squamous cell carcinomas (TSCCs) are the most common human papillomavirus- (HPV-) associated oropharyngeal cancers with poor prognosis. Homeodomain-interacting protein kinase 2 (HIPK2) is a central regulator of p53, which participates in apoptosis during the DNA damage response. HIPK2 is involved in HPV-associated uterine cervical and cutaneous carcinogenesis through its binding of HPV E6, thereby preventing apoptosis and contributing to tumor progression. However, its clinical and prognostic significance in TSCC remains unclear. *HIPK2* mRNA levels were analyzed in 20 normal tonsils and 20 TSCC specimens using real-time reverse transcription polymerase chain reaction. Immunohistochemistry of HIPK2 was performed in 79 resected specimens. HIPK2 was expressed in 57% of the TSCCs, and HIPK2 protein expression and *HIPK2* mRNA levels were higher in TSCCs than in normal tonsils. HIPK2 overexpression was associated with poorly differentiated carcinoma and low alcohol consumption and was an independent prognostic factor for overall survival and disease-free survival (DFS) in TSCC and a negative independent prognostic factor for DFS in patients receiving postoperative radiotherapy. HIPK2 overexpression had a significant association with poorer DFS in HPV-positive TSCCs, but not in HPV-negative tumors. HIPK2 overexpression may be a potential prognostic marker for predicting prognoses and a high risk of recurrence, particularly in patients with HPV-positive TSCC.

1. Introduction

Tonsillar squamous cell carcinoma (TSCC) is the most common type of oropharyngeal cancer, accounting for approximately 70–80% of all cancers of this anatomical region, representing a highly aggressive malignancy with early lymphatic dissemination [1, 2]. The incidence rate of TSCC has significantly increased from 0.35 to 1.5 cases per 100,000 individuals in the last three decades worldwide, especially amongst men and those aged 40–59 years [3]. In Korea, more than 2,500 new oropharyngeal cancer cases are annually diagnosed with an incidence rate of 5.7/100,000 and mortality rate of 2.0/100,000 individuals [4, 5]. Recently, human

papillomavirus- (HPV-) related oropharyngeal squamous cell carcinomas (SCCs) have become an important subgroup of head and neck SCCs, and the tonsillar region is the most common location for HPV-associated head and neck SCCs. HPV-associated oropharyngeal SCCs are associated with an improved response to radiochemotherapy and have a better prognosis than HPV-negative tumors [6–8]. Molecular differences between HPV-positive and HPV-negative oropharyngeal SCCs have been identified and the two subgroups are considered to have differing pathogeneses and, consequently, altered therapeutic targets [8]. Several studies have shown that homeodomain-interacting protein kinase 2 (HIPK2) is an important tumor suppressor involved in

HPV-associated uterine cervical and cutaneous carcinogenesis [9–11]. Therefore, we focused on aberrant HIPK2 overexpression in tonsil cancer and whether any identified correlations may explain the differences in prognosis or treatment outcome between HPV-positive and HPV-negative TSCC cases. HIPK2 is a nuclear serine/threonine kinase that acts as a corepressor for transcription factors and is one of the four multifunctional kinases of the HIPK family that are sensors for various extracellular stimuli. These kinases control key cellular functions such as signal transduction to downstream effectors that regulate apoptosis, embryonic development, DNA damage response, and cellular proliferation [12–14]; therefore, HIPK2 is involved in carcinogenesis.

The inactivation of the oncosuppressor protein p53 by the HPV E6 protein and the retinoblastoma protein (pRb) by the HPV E7 protein has been recognized as a pathogenic mechanism of HPV-associated tumor formation [15, 16]. HIPK2 is involved in apoptosis and is a central regulator of p53 [17]. Upon severe DNA damage, activated HIPK2 affects the upregulation of the proapoptotic function of p53 by specifically phosphorylating p53 at serine 46 (Ser46) and repressing its inhibitors, leading to apoptosis [12, 13, 18]. However, in HPV-infected cells, the binding of E6 to HIPK2 inhibits HIPK2-mediated p53 Ser46 phosphorylation by enforcing dissociation of the HIPK2/p53 complex [16], which prevents apoptosis and thus contributes to carcinogenesis [16]. The most notable properties of HIPK2 in tumors are that its inhibition or dysfunction leads to impairment of p53 function and the activation of oncogenic pathways that are important for tumor progression, angiogenesis, and resistance to chemotherapy or radiation therapy [17, 18], because HIPK2 is activated by several types of genotoxic damaging factors such as UV radiation, ionizing radiation, and antitumor drugs including cisplatin, adriamycin, and roscovitine [18–21]. Conversely, restoration of HIPK2 activity in tumor cells is effective for tumor regression. Because of its close relationship with HPV-associated oncogenic pathways and chemoradiation resistance, HIPK2 has recently attracted attention as a potential therapeutic target [17, 18].

As the efficacy of HIPK2 expression as a prognostic and predictive factor for HPV-positive head and neck cancers is yet to be demonstrated, the present study was performed to address this clinically relevant question in tonsil cancers, stratified by HPV status and postoperative radiation therapy.

2. Materials and Methods

2.1. Patients and Tissues. The present study was conducted using formalin-fixed, paraffin-embedded (FFPE) tissues obtained from 79 patients with primary TSCC who underwent surgery at the Ilsong Memorial Institute of Head and Neck Cancer, Kangdong Sacred Heart Hospital, between 1997 and 2010 [8]. The inclusion criteria included the following patients: (1) those who underwent primary resection, (2) those who received no prior treatment, and (3) those with available complete medical records, including pathologic slides and paraffin blocks of resected specimens. Normal tonsil samples ($n = 20$) as a control group were obtained

from patients who underwent tonsillectomy owing to chronic follicular tonsillitis. Tonsil cancer cohorts in the present study had been enrolled in previously published studies [8, 22, 23]. The previous two studies included 47 patients of the present study cohort [22, 23]. The another previous study also included a total of 79 patients, which is the same patient cohort as the present study [24]. Normal tonsil specimens were not included in the previous studies. This retrospective study was undertaken after obtaining approval from the institutional review board of Kangdong Sacred Heart Hospital (IRB number 14-2-57).

Clinical information was analyzed using medical records and radiological study results. Smoking history was measured in pack-years, and patients were classified into 2 categories using 20 pack-years as the cut-off value, with heavy smoking defined as >20 pack-years [8, 23]. Similarly, alcohol consumption was divided into 2 categories using 14 drinks/week as the cut-off value, and heavy alcohol consumption was defined as >14 drinks/week [8, 23]. Surgical resection was followed by postoperative radiotherapy in 16 patients and chemotherapy or radiotherapy in 34 patients. Twenty-nine patients were treated with surgery alone. All patients underwent neck dissection on at least one side. Radiation doses ranged from 5040 cGy to 7200 cGy/36 fractions over a period of 8 weeks.

Histopathological characteristics were independently reviewed by two pathologists. Diagnosis and histological differentiation were evaluated according to the World Health Organization classification [25]. Staging was based on the American Joint Committee on Cancer staging system [24]. The tumor growth pattern at the invasive front was categorized as either pushing or infiltrative, with the former being a well-defined pushing margin with large tumor islands and the latter consisting of scattered small irregular cords or single tumor cells with a poorly defined infiltrating margin [8, 23].

2.2. Preparation of Tissue Microarray Blocks. For tissue microarray (TMA) construction, all H&E-stained slides were reviewed and representative areas were carefully selected. Each paraffin-embedded block relevant to hematoxylin and eosin slides was punched out by using a TMA manufacture tool (Quick-Ray™; Unitma, Seoul, South Korea). Three tissue cores (3 mm in diameter) were obtained separately from each tumor specimen. Tissue cores were arrayed in a recipient paraffin block according to the manufacturer's instructions. The 1 mm core of palatine tonsil next to the first tumor core was embedded to recognize the first case of this TMA block.

2.3. Immunohistochemistry. TMA tissue sections measuring 4 μ m in thickness were mounted on positively charged slides. These sections were deparaffinized with xylene and rehydrated through a gradient alcohol series. Staining was carried out according to the manufacturer's protocol on the BenchMark XT automated immunohistochemistry stainer (Ventana Medical Systems, Inc., Tucson, AZ, USA) using the *ultraView* DAB Kit (Ventana Medical Systems). The primary antibodies were HIPK2 (1 : 100; Abcam, Cambridge, UK) and p53 (1 : 500; Novocastra, Newcastle, UK) and were incubated as previously described [18].

Both the intensity of immunohistochemical staining and the proportion of stained tumor cells were evaluated and modified as previously described [10, 18]. The intensity of staining was divided into groups as follows: negative, weak, moderate, and strong. Only moderate or strong intensity staining was considered positive and counted in the percentage of positive cells. The staining proportion was rated according to the percentage of positive cells and expressed on a 5-point scale as follows: 0 for no stained cells; 1+ for staining of less than 10% of cells; 2+ for staining of 10 to 50% of cells; 3+ for staining of more than 50% of cells. Two pathologists (MJK and ESN) independently interpreted all the immunostained slides, and cases with discrepant scores were reevaluated to achieve a consensus score.

2.4. RNA Extraction and Quantitative Real-Time Reverse Transcription Polymerase Chain Reaction (RT-PCR). *HIPK2* mRNA expression levels were measured using quantitative real-time RT-PCR by using TaqMan® Gene Expression Assays (Applied Biosystems Inc., Foster City, CA, USA; assay ID: HS00179759_m1 for *HIPK2*), as previously described [18]. The *GAPDH* gene (Applied Biosystems Inc.; assay ID: HS99999905_m1) was used as an endogenous control. Total RNA was isolated from 2 slices (10 μ m thickness) of FFPE tumor samples using the RNeasy Mini Kit (Qiagen, Hilden, Germany) according to the manufacturer's instructions [18]. Tumor cells were manually microdissected from paraffin sections of 10 μ m thickness under an inverted microscope to obtain a tumor cell population of >90%. RT-PCR was conducted using the High Capacity cDNA Reverse Transcription Kit (Applied Biosystems, cat. number 4368814) according to the manufacturer's instructions [18]. A total of 5 μ L of each cDNA sample was analyzed in triplicate using the ABI PRISM 7500HT Fast Real-Time PCR System (Applied Biosystems). C_T , the fractional cycle number at which the amount of amplified target reached a fixed threshold, was determined, and the mRNA expression levels of each gene were measured using the $2^{-\Delta C_t}$ ($\Delta C_t = \Delta C_{\text{target gene}} - \Delta C_{\text{GAPDH}}$) equation [18].

2.5. Peptide Nucleic Acid-Based Assay for HPV Detection. Genomic DNA was extracted from 10 μ m thick sections of 10% neutral FFPE tumor tissue blocks using the QIAamp DNA Mini Kit (Qiagen). The PANArray™ HPV chip test (PANAGENE, Daejeon, South Korea), a chip-based assay for detecting amplified HPV DNA of 32 genotypes (19 high- and 13 low-risk HPV types), was used for determination of HPV status according to the manufacturer's instructions [8, 26]. Detectable genotypes include HPV 16, HPV 18, HPV 26, HPV 31, HPV 33, HPV 35, HPV 39, HPV 45, HPV 51, HPV 52, HPV 53, HPV 56, HPV 58, HPV 59, HPV 66, HPV 68, HPV 69, HPV 70, and HPV 73 in the high-risk group and HPV 6, HPV 11, HPV 32, HPV 34, HPV 40, HPV 42, HPV 43, HPV 44, HPV 54, HPV 55, HPV 62, HPV 81, and HPV 83 in the low-risk group [8].

2.6. Statistical Analysis. Analyses of the correlations between the protein expression of *HIPK2* and p53 and clinicopathological variables were carried out using the χ^2 test or Fisher's

TABLE 1: Correlation of *HIPK2* expression between normal tonsillar mucosa and tonsillar squamous cell carcinoma (TSCC).

Variable	HIPK2		P
	Positive	Negative	
Normal mucosa (n = 18) (%)	5 (27.8)	13 (72.2)	0.036*
TSCC (n = 79) (%)	45 (57.0)	34 (43.0)	

*Statistically significant, P value < 0.05.

exact test. Overall survival (OS) was defined as the interval from the first day of surgery until death or the end of follow-up. Disease-free survival (DFS) was defined as the interval from the first day of surgery until tumor progression, death, or the end of follow-up. Survival differences between individual groups were calculated using the Kaplan-Meier method with the log-rank test. We used the Cox proportional hazards model for the multivariate analysis of OS and DFS. OS and DFS rates were analyzed until January 2011. SPSS version 18 (SPSS Inc., Chicago, IL, USA) was used for all statistical analyses. A P value of <0.05 was considered statistically significant.

3. Results

3.1. Increased *HIPK2* Protein Expression and *HIPK2* mRNA Expression Were Detected in Tonsil Cancers Compared to Normal Tonsillar Mucosa. *HIPK2* protein was weakly expressed in the nucleus and cytoplasm of the basal layer and was absent in the upper epithelial layers of normal tonsillar surface or crypt mucosa, whereas *HIPK2* was diffusely expressed, mainly in the nuclei of tumor cells. Two cases showed both cytoplasmic and nuclear *HIPK2* expression in the minority of well-differentiated, dyskeratotic tumor cells. Of the 79 TSCC tissue samples, *HIPK2* overexpression was scored as 0 in 9 (11.4%), 1+ in 25 (31.6%), 2+ in 6 (7.6%), and 3+ in 39 (49.4%) cases (Figures 1(a)–1(d)). Thus, 45 cases (57.0%) with a score of 2+ or 3+ were considered *HIPK2*-positive. *HIPK2* showed significantly different expression patterns between normal tonsillar mucosa and TSCC tissue ($P = 0.036$) (Table 1). While *HIPK2* overexpression was observed in 57% of TSCC cases, its expression was significantly decreased in the normal tonsillar mucosa (27.8%, 5/18).

To elucidate the involvement of *HIPK2* in tonsil cancer, we analyzed *HIPK2* mRNA expression levels in 20 normal tonsil and 20 tonsil cancer FFPE samples. The *HIPK2* mRNA expression levels detected in TSCCs were significantly higher than those in the normal tonsil samples ($P < 0.001$; Figure 1(e)). The median values of *HIPK2* mRNA levels were 0.60 (0.02–3.56) in the normal tonsil and 18.47 (6.47–86.58) in TSCC tissue.

3.2. Clinicopathological Correlations with *HIPK2* Expression. Patient characteristics and correlations with *HIPK2* overexpression are summarized in Table 2. High alcohol consumption was more frequent in the *HIPK2*-negative group compared with the *HIPK2*-positive group ($P = 0.002$).

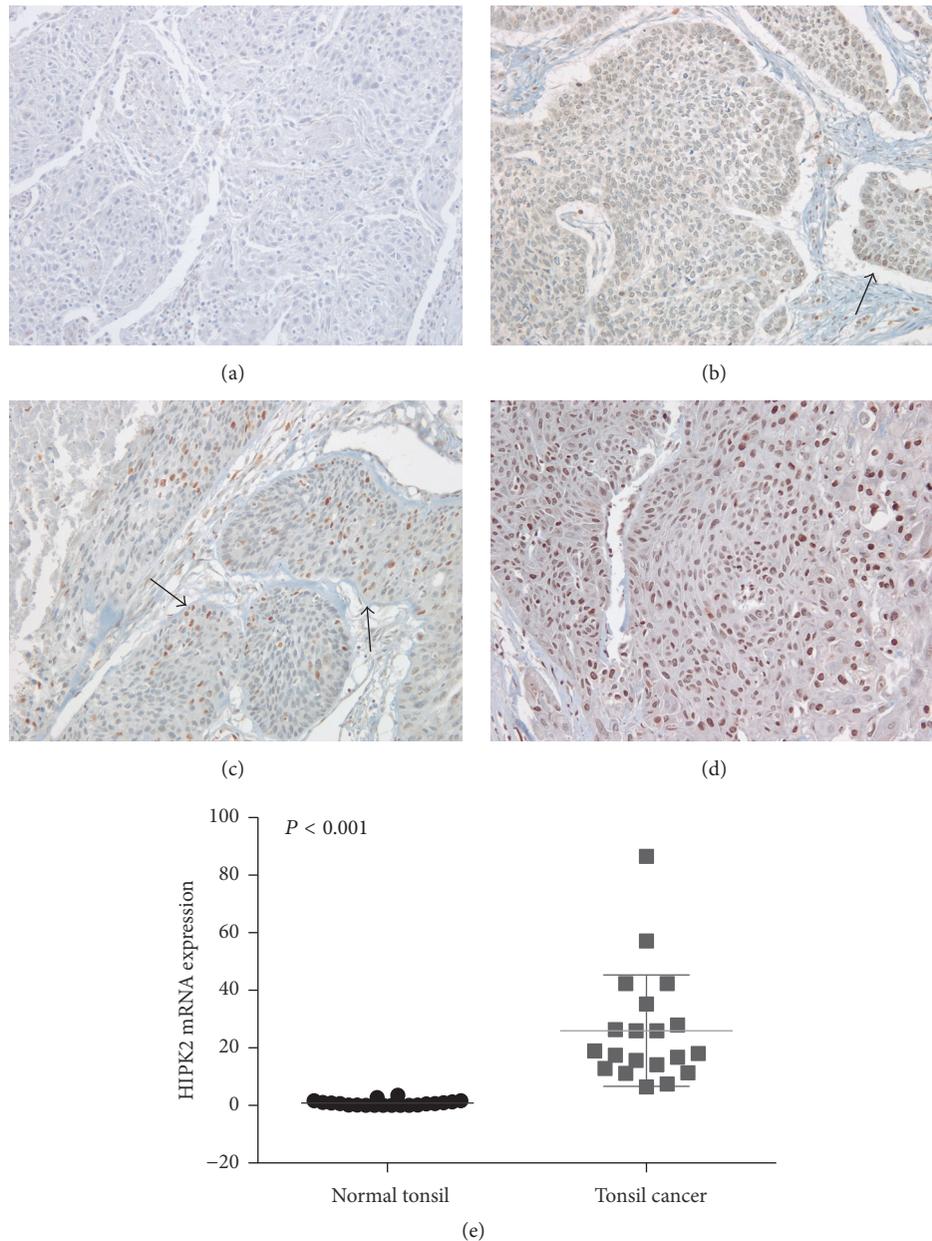

FIGURE 1: Representative photomicrographs of HIPK2 expression interpreted as 0 (a), 1+ (b), 2+ (c), and 3+ (d) in immunohistochemistry (arrow, positive nuclear staining). (e) *HIPK2* mRNA expression level in tonsillar squamous cell carcinoma is significantly increased compared to that of normal tonsil.

HIPK2 overexpression was associated with poorly differentiated tumors ($P = 0.043$). HPV was detected in 28 (35.4%) of the 79 patients, where all cases were of the high-risk genotype 16. A total of 26.6% (21/79) of these HPV-positive samples were also p53-positive. However, HIPK2 expression was not associated with HPV positivity, smoking, or p53 expression ($P = 1.000$, $P = 0.960$, and $P = 0.133$, resp.).

3.3. Prognostic Significance of HIPK2 Overexpression. Kaplan-Meier survival analysis showed that HIPK2-positive patients had shorter OS and DFS than HIPK2-negative

patients (OS, mean 47 months versus 80 months, $P = 0.044$; DFS, 37 months versus 79 months, $P = 0.007$, resp.; Figures 2(a) and 2(b)). Following multivariate analysis with variables including HPV status, age, smoking, pT category, histologic differentiation, contralateral cervical nodal status, and HIPK2 expression status, HIPK2 overexpression was identified as an independent prognostic factor for patient OS and DFS ($P = 0.007$, hazard ratio [HR] = 2.958, 95% confidence interval [95% CI]: 1.353–6.465; $P = 0.004$, HR = 3.004, 95% CI: 1.415–6.377, resp.; Table 3).

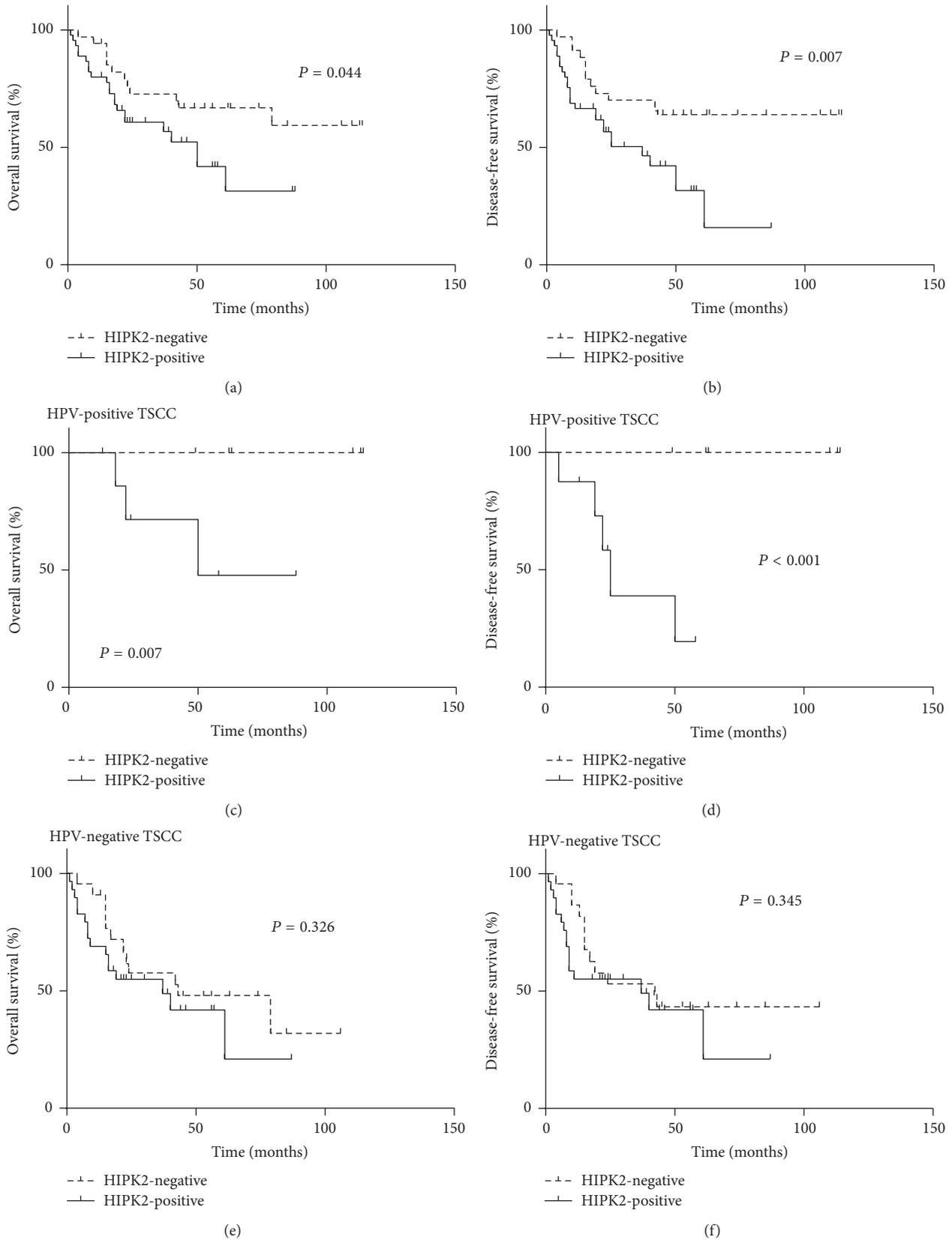

FIGURE 2: HIPK2 overexpression is associated with worse overall survival (a) and disease-free survival (b) in overall 79 patients with tonsillar squamous cell carcinoma. HIPK2 overexpression is associated with shorter overall survival (c) and disease-free survival (d) of the patients with HPV-positive tumors, respectively. However, HIPK2 overexpression has no prognostic impact on overall survival (e) or disease-free survival (f) of HPV-negative tumor patients.

TABLE 2: Association between HIPK2 expression and tonsil cancer patient characteristics.

Variable	Total N = 79 (%)	HIPK2		P
		Positive n = 45 (%)	Negative n = 34 (%)	
Gender				0.406
Male	68 (86.1)	40 (88.9)	28 (82.4)	
Female	11 (13.9)	5 (11.1)	6 (17.6)	
Age (y)				0.079
≤60	56 (70.9)	28 (62.2)	28 (82.4)	
>60	23 (29.1)	17 (37.8)	6 (17.6)	
Smoking (pack-years)				0.960
<20	23 (29.1)	13 (28.9)	10 (29.4)	
≥20	56 (70.9)	32 (71.1)	24 (70.6)	
Alcohol (drinks/week)				0.002*
<14	32 (40.5)	25 (55.6)	7 (20.6)	
≥14	47 (59.5)	20 (44.4)	27 (79.4)	
T classification				0.570
pT1-pT2	47 (59.5)	28 (62.2)	19 (55.9)	
pT3-pT4	32 (40.5)	17 (37.8)	15 (44.1)	
AJCC stage				0.861
I-II	11 (13.9)	6 (13.3)	5 (14.7)	
III-IV	68 (86.1)	39 (86.7)	29 (85.3)	
Depth of invasion				0.105
<2 cm	61 (77.2)	38 (84.4)	23 (67.6)	
≥2 cm	18 (22.8)	7 (15.6)	11 (32.4)	
Tumor differentiation				0.043*
W/M	53 (67.1)	26 (57.8)	27 (79.4)	
Poorly	26 (32.9)	19 (42.2)	7 (20.6)	
Tumor-stromal border				0.495
Pushing	42 (53.2)	22 (48.9)	20 (58.8)	
Infiltrative	37 (46.8)	23 (51.1)	14 (41.2)	
Lymphatic invasion				0.095
Present	63 (79.7)	39 (86.7)	24 (70.6)	
Absent	16 (20.3)	6 (13.3)	10 (29.4)	
ILN status				0.375
Metastasis	66 (83.5)	36 (80.0)	30 (88.2)	
No metastasis	13 (16.5)	9 (20.0)	4 (11.8)	
CLN status				0.254
Metastasis	14 (17.7)	6 (13.3)	8 (23.5)	
No metastasis	65 (82.3)	39 (86.7)	26 (76.5)	
HPV status				1.000
Positive	28 (35.4)	16 (35.6)	12 (35.3)	
Negative	51 (64.6)	29 (64.4)	22 (64.7)	
p53				0.133
Positive	21 (26.6)	15 (33.3)	6 (17.6)	
Negative	58 (73.4)	30 (66.7)	28 (82.4)	

AJCC: American Joint Committee on Cancer; W: well differentiated; M: moderately differentiated; ILN: ipsilateral cervical lymph node; CLN: contralateral cervical lymph node metastasis; HPV: human papillomavirus. *Statistically significant, P value < 0.05.

3.4. *Prognostic Associations of HIPK2 Overexpression with HPV Infection and Postoperative Radiation Therapy.* We further analyzed the prognostic value of HIPK2 expression for OS and DFS according to HPV status. HIPK2 overexpression

was strongly correlated with poorer OS and DFS in HPV-positive TSCC cases ($P = 0.007$ and $P < 0.001$, resp.; Figures 2(c) and 2(d)). However, the correlations between HIPK2 overexpression and OS or DFS in patients with HPV-negative

TABLE 3: Multivariate analysis of overall survival and disease-free survival in TSCC patients.

	Overall survival Hazard ratio (95% CI)	<i>P</i>	Disease-free survival Hazard ratio (95% CI)	<i>P</i>
HIPK2 expression		0.007*		0.004*
Negative versus positive	2.958 (1.353–6.465)		3.004 (1.415–6.377)	
HPV		0.013*		0.026*
Negative versus positive	0.324 (0.133–0.787)		0.358 (0.145–0.884)	
Age (years)		0.034*		0.047*
≤60 versus >60	2.383 (1.068–5.314)		2.295 (1.011–5.206)	
Smoking (pack-years)		—		0.331
<20 versus ≥20	—		1.573 (0.631–3.923)	
pT category		0.003*		0.007*
pT1 and pT2 versus pT3 and pT4	3.214 (1.478–6.989)		2.987 (1.349–6.613)	
Differentiation		0.894		—
W/M versus poorly	1.049 (0.521–2.110)		—	
CLN		0.021*		0.023*
No versus yes	2.689 (1.164–6.214)		2.571 (1.136–5.820)	

TSCC: tonsillar squamous cell carcinoma; CI: confidence interval; HPV: human papillomavirus; W: well differentiated; M: moderately differentiated; CLN: contralateral cervical lymph node metastasis. *Statistically significant, *P* value < 0.05.

tonsil cancer were not statistically significant ($P = 0.326$ and $P = 0.345$, resp.; Figures 2(e) and 2(f)).

We also investigated the prognostic differences associated with HIPK2 overexpression according to HPV status in patients with TSCC who received postoperative radiation therapy. The HIPK2 overexpression in HPV-positive tumors was strongly correlated with decreased OS and DFS in the patients who received postoperative radiation therapy ($P = 0.021$ and $P = 0.001$, resp.; Figures 3(a) and 3(b)). In patients with HPV-positive tumors, those with HIPK2 overexpression had significantly shorter OS and DFS than those with no HIPK2 expression (OS, median 24 months versus 110 months; DFS, median 18 months versus 110 months, resp.).

Multivariate analyses including HIPK2 overexpression, HPV infection, age, pT category, and contralateral nodal metastasis revealed that HIPK2 overexpression was an independent prognostic factor for DFS ($P = 0.027$, HR = 3.049, 95% CI: 1.133–8.206) in the radiation therapy group. On the other hand, HPV was an independent prognostic factor for the OS of the patients receiving radiation therapy ($P = 0.010$, HR = 0.220, 95% CI: 0.069–0.694). However, there was no statistically significant difference between OS or DFS and HIPK2 overexpression in the patients with HPV-negative tumors who received radiation therapy ($P = 0.277$ and $P = 0.152$, resp.; Table 4).

4. Discussion

In recent years, there has been a growing interest in increasing the risk-benefit ratio in the clinical outcome of HPV-positive locally advanced oropharyngeal cancers. In the present study, we first investigated HIPK2 overexpression in patients with TSCC as a predictor of clinical outcomes related to HPV. HIPK2 overexpression was associated with poorly differentiated tonsil cancer, which is an unfavorable histological factor in patients with TSCC. HIPK2 overexpression was

identified as an independent negative prognostic factor and was associated with decreased OS and DFS in patients with tonsil cancer, specifically in those with HPV-positive TSCC. However, these prognostic correlations associated with HIPK2 overexpression were not identified in patients with HPV-negative tonsil cancer. We also found that HIPK2 overexpression was associated with low alcohol consumption in patients with TSCC. This result appears to be partially comparable with those of previous studies referring to smoking and alcohol consumption as risk factors for the development of HPV-negative TSCC [27]. As the tonsillar region is the most common location for HPV-associated head and neck SCCs, HIPK2 overexpression in HPV-positive tonsil cancers may be a poor prognostic indicator in a subset of TSCCs, which may develop in individuals who do not consume alcohol.

HIPK2 was highly expressed in 57% of TSCCs, and HIPK2 protein expression and *HIPK2* mRNA levels were significantly higher in TSCCs than in normal tonsil tissues. These findings may suggest that HIPK2 overexpression is relatively common in TSCC and may be involved in the tumor development of tonsil cancers. Concordantly, D'Orazi et al. [28] reported that *HIPK2* mRNA levels in colorectal cancers are higher than those in normal colon cells [18]. HIPK2 is overexpressed in TSCCs, which differs from previously reported results for other human malignancies [18, 28, 29], with the exception of uterine cervical cancers where HPV infection is prevalent [11]. HIPK2 protein expression in cervical cancer gradually increases along with disease progression in intraepithelial cervical neoplasia, carcinoma in situ, and invasive cervical cancer [11, 18], implicating the contribution of HIPK2 to the tumor development and progression of uterine cervical neoplasms. HIPK2 is more highly expressed in HPV-associated cervical SCCs (72.7%) than in cutaneous SCCs (14.3%) without HPV infection [10, 18]. In contrast, the loss of HIPK2 protein expression has

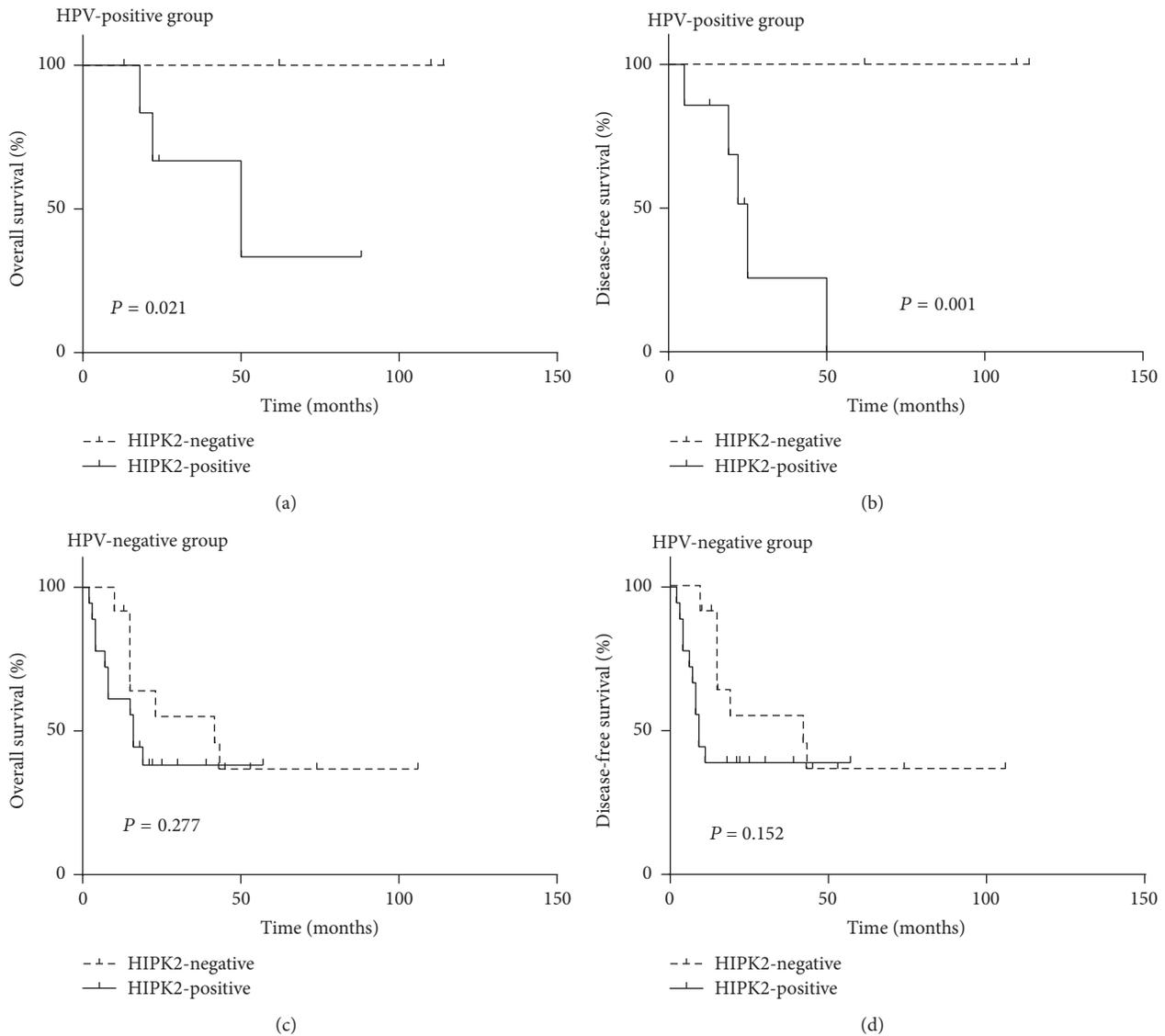

FIGURE 3: Overall survival (a, c) and disease-free survival (b, d) by HIPK2 expression status in the resection group receiving postoperative radiation therapy according to HPV status. HIPK2 overexpression is strongly correlated with decreased overall survival (a) and disease-free survival (b) in the patients with HPV-positive tonsil cancers. However, HIPK2 expression was not associated with overall survival (c) or disease-free survival (d) in the patients with HPV-negative tumors.

been initially described with aggressive behavior and tumor progression in colorectal and thyroid cancers [28, 29]. HIPK2 is undetectable in 91.7% of papillary thyroid carcinomas and in 60.0% of follicular thyroid carcinomas, compared with its overexpression in benign nodular hyperplasia [18, 29]. Soubeyran et al. [30] have shown that the increased expression of the HIPK2 protein in colorectal tumor cells compared with paired normal tissue cells has a strong impact on improved survival of patients with colorectal cancer. The paradoxical biological behaviors of HIPK2 overexpression in HPV-associated carcinomas are closely linked with the oncogene E6, encoded by high-risk HPV, and HIPK2 [16]. E6 interacts with HIPK2, inhibiting HIPK2-mediated p53 Ser46 phosphorylation by enforcing dissociation of the HIPK2/p53

complex [16]. Thus, HPV interferes with the cellular apoptosis response and contributes to the development of SCCs [16].

HIPK2 may be an attractive biomarker and a therapeutic target [31], particularly in patients with cancer and HPV infection. The maintenance of intact HIPK2 function is important in anticancer therapy, and its functional inhibition appears to be associated with chemoresistance and radioresistance [17, 18, 32]. Aberrant overexpression of HIPK2 protein may occur owing to an underlying abnormal *HIPK2* gene, leading to the expression of mutated protein [11]. Here, we demonstrated that HIPK2 overexpression was a negative independent prognostic factor for DFS in the postoperative radiotherapy group. HIPK2 expression can

TABLE 4: Univariate and multivariate analyses in the patients with postoperative radiation therapy affecting the overall and disease-free survival rates.

	Overall survival			Disease-free survival		
	Univariate <i>P</i>	Multivariate HR (95% CI)	<i>P</i>	Univariate <i>P</i>	Multivariate HR (95% CI)	<i>P</i>
HPV	0.008*		0.010*	0.148		0.227
Negative versus positive		0.220 (0.069–0.694)			0.560 (0.218–1.436)	
HIPK2 expression	0.103		0.062	0.007*		0.027*
Negative versus positive		2.775 (0.951–8.095)			3.049 (1.133–8.206)	
Age (years)	0.003*		0.009*	0.006*		0.004*
≤60 versus >60		4.362 (1.438–13.234)			4.698 (1.646–13.411)	
pT category	0.023*		0.008*	0.045*		0.026*
pT1 and pT2 versus pT3 and pT4		3.925 (1.422–10.832)			2.883 (1.135–7.327)	
CLN	0.001*		0.005*	0.018*		0.118
No versus yes		3.645 (1.469–9.044)			1.961 (0.843–4.563)	

HR: hazard ratio; CI: confidence interval; HPV: human papillomavirus; CLN: contralateral cervical lymph node metastasis. *Statistically significant, *P* value < 0.05.

be readily assessed using immunohistochemistry in routinely processed tissue samples. As the majority of patients with tonsillar cancer undergo radiation therapy with or without chemotherapy as a primary treatment, HIPK2 expression could represent a promising tissue marker for the prognosis of patients with TSCC who receive postoperative treatment.

The retrospective procurement of archival samples and the limited number of patients may be limitations of the current study. Nevertheless, certain trends emerged from the results. HIPK2 overexpression may predict a poor prognosis and a high risk of recurrence in patients with TSCC, especially those with HPV-positive tonsil cancers and those receiving postoperative radiation therapy, implying that HIPK2 could be a potential prognostic and predictive biomarker for tonsil cancer.

Conflicts of Interest

The authors declare that there are no conflicts of interest regarding the publication of this paper.

Acknowledgments

This research was supported by the Kangdong Sacred Heart Hospital Fund (Grant no. 2014-07), Hallym University Research Fund (HURF-2016-40), and the Basic Science Research Program through the National Research Foundation of Korea (NRF) funded by the Ministry of Education (NRF-2016RID1A1B03935447).

References

- [1] D. M. Cohan, S. Popat, S. E. Kaplan, N. Rigual, T. Loree, and W. L. Hicks Jr., "Oropharyngeal cancer: current understanding and management," *Current Opinion in Otolaryngology and Head and Neck Surgery*, vol. 17, no. 2, pp. 88–94, 2009.
- [2] Y. C. Lim, B. S. Koo, J. S. Lee, J.-Y. Lim, and E. C. Choi, "Distributions of cervical lymph node metastases in oropharyngeal carcinoma: therapeutic implications for the N0 neck," *Laryngoscope*, vol. 116, no. 7, pp. 1148–1152, 2006.
- [3] O. Olaleye, R. Moorthy, O. Lyne, M. Black, D. Mitchell, and J. Wiseberg, "A 20-year retrospective study of tonsil cancer incidence and survival trends in South East England: 1987–2006," *Clinical Otolaryngology*, vol. 36, no. 4, pp. 325–335, 2011.
- [4] K.-W. Jung, S.-H. Yim, H.-J. Kong et al., "Cancer survival in Korea 1993–2002: A Population-Based Study," *Journal of Korean Medical Science*, vol. 22, pp. S5–S10, 2007.
- [5] K.-W. Jung, Y.-J. Won, H.-J. Kong, C.-M. Oh, H. G. Seo, and J.-S. Lee, "Prediction of cancer incidence and mortality in Korea, 2013," *Cancer Research and Treatment*, vol. 45, no. 1, pp. 15–21, 2013.
- [6] E. B. Stelow, V. Y. Jo, M. H. Stoler, and S. E. Mills, "Human papillomavirus-associated squamous cell carcinoma of the upper aerodigestive tract," *American Journal of Surgical Pathology*, vol. 34, no. 7, pp. e15–e24, 2010.
- [7] J. Betiol, L. Villa, and L. Sicheo, "Impact of HPV infection on the development of head and neck cancer," *Brazilian Journal of Medical and Biological Research*, vol. 46, no. 3, pp. 217–226, 2013.
- [8] M. J. Kwon, D. H. Kim, H.-R. Park et al., "Frequent hepatocyte growth factor overexpression and low frequency of c-Met gene amplification in human papillomavirus-negative tonsillar squamous cell carcinoma and their prognostic significances," *Human Pathology*, vol. 45, no. 7, pp. 1327–1338, 2014.

- [9] G. Wei, S. Ku, G. K. Ma et al., "HIPK2 represses β -catenin-mediated transcription, epidermal stem cell expansion, and skin tumorigenesis," *Proceedings of the National Academy of Sciences of the United States of America*, vol. 104, no. 32, pp. 13040–13045, 2007.
- [10] M. A. Al-Beiti, X. Lu, and X. S. Liu, "Correlation of HIPK2 expression with HPV infection and apoptosis in cervical cancer," *Zhonghua Zhong Liu Za Zhi*, vol. 31, no. 6, pp. 434–437, 2009.
- [11] M. A. Al-Beiti and X. Lu, "Expression of HIPK2 in cervical cancer: correlation with clinicopathology and prognosis," *Australian and New Zealand Journal of Obstetrics and Gynaecology*, vol. 48, no. 3, pp. 329–336, 2008.
- [12] C. Rinaldo, A. Prodosmo, F. Siepi, and S. Soddu, "HIPK2: a multitasked partner for transcription factors in DNA damage response and development," *Biochemistry and Cell Biology*, vol. 85, no. 4, pp. 411–418, 2007.
- [13] M. A. Calzado, F. Renner, A. Roscic, and M. L. Schmitz, "HIPK2: a versatile switchboard regulating the transcription machinery and cell death," *Cell Cycle*, vol. 6, no. 2, pp. 139–143, 2007.
- [14] S. Iacovelli, L. Ciuffini, C. Lazzari et al., "HIPK2 is involved in cell proliferation and its suppression promotes growth arrest independently of DNA damage," *Cell Proliferation*, vol. 42, no. 3, pp. 373–384, 2009.
- [15] H. zur Hausen, "Papillomaviruses and cancer: from basic studies to clinical application," *Nature Reviews Cancer*, vol. 2, no. 5, pp. 342–350, 2002.
- [16] D. Muschik, I. Braspenning-Wesch, E. Stockfleth, F. Rösl, T. G. Hofmann, and I. Nindl, "Cutaneous HPV23 E6 prevents p53 phosphorylation through interaction with HIPK2," *PLoS ONE*, vol. 6, no. 11, Article ID e27655, 2011.
- [17] G. Dorazi, C. Rinaldo, and S. Soddu, "Updates on HIPK2: a resourceful oncosuppressor for clearing cancer," *Journal of Experimental and Clinical Cancer Research*, vol. 31, no. 1, article 63, 2012.
- [18] M. J. Kwon, S. K. Min, J. Seo et al., "HIPK2 expression in progression of cutaneous epithelial neoplasm," *International Journal of Dermatology*, vol. 54, no. 3, pp. 347–354, 2015.
- [19] G. D'Orazi, B. Cecchinelli, T. Bruno et al., "Homeodomain-interacting protein kinase-2 phosphorylates p53 at Ser 46 and mediates apoptosis," *Nature Cell Biology*, vol. 4, no. 1, pp. 11–20, 2002.
- [20] V. Di Stefano, C. Rinaldo, A. Sacchi, S. Soddu, and G. D'Orazi, "Homeodomain-interacting protein kinase-2 activity and p53 phosphorylation are critical events for cisplatin-mediated apoptosis," *Experimental Cell Research*, vol. 293, no. 2, pp. 311–320, 2004.
- [21] J. Węsierska-Gądek, M. L. Schmitz, and C. Ranftler, "Roscovitine-activated HIP2 kinase induces phosphorylation of wt p53 at Ser-46 in human MCF-7 breast cancer cells," *Journal of Cellular Biochemistry*, vol. 100, no. 4, pp. 865–874, 2007.
- [22] M. J. Kwon, J. H. Kwon, E. S. Nam et al., "TWIST1 promoter methylation is associated with prognosis in tonsillar squamous cell carcinoma," *Human Pathology*, vol. 44, no. 9, pp. 1722–1729, 2013.
- [23] D. J. Lee, M. J. Kwon, E. S. Nam et al., "Histopathologic predictors of lymph node metastasis and prognosis in tonsillar squamous cell carcinoma," *Korean Journal of Pathology*, vol. 47, no. 3, pp. 203–210, 2013.
- [24] S. B. Edge, D. R. Byrd, C. C. Compton, A. G. Fritz, F. L. Greene, and A. I. Trotti, "Pharynx," in *AJCC Cancer Staging Manual*, S. B. Edge, D. R. Byrd, C. C. Compton, A. G. Fritz, F. L. Greene, and A. I. Trotti, Eds., pp. 41–56, Springer, Chicago, Ill, USA, 2010.
- [25] P. J. Slootweg and J. W. Eveson, "Tumours of the oral cavity and oropharynx," in *World Health Organization Classification of Tumours Pathology & Genetics Head and Neck Tumours*, L. Barnes, J. W. Eveson, P. Reichart and, and D. Sidransky, Eds., pp. 166–175, IARC Press, Lyon, France, 2005.
- [26] J.-J. Choi, C. Kim, and H. Park, "Peptide nucleic acid-based array for detecting and genotyping human papillomaviruses," *Journal of Clinical Microbiology*, vol. 47, no. 6, pp. 1785–1790, 2009.
- [27] H. C. Hafkamp, J. J. Manni, A. Haesevoets et al., "Marked differences in survival rate between smokers and nonsmokers with HPV 16-associated tonsillar carcinomas," *International Journal of Cancer*, vol. 122, no. 12, pp. 2656–2664, 2008.
- [28] G. D'Orazi, M. G. Sciulli, V. Di Stefano et al., "Homeodomain-interacting protein kinase-2 restrains cytosolic phospholipase A2-dependent prostaglandin E2 generation in human colorectal cancer cells," *Clinical Cancer Research*, vol. 12, no. 3, part 1, pp. 735–741, 2006.
- [29] L. Lavra, C. Rinaldo, A. Ulivieri et al., "The loss of the p53 activator HIPK2 is responsible for galectin-3 overexpression in well differentiated thyroid carcinomas," *PLoS ONE*, vol. 6, no. 6, Article ID e20665, 2011.
- [30] I. Soubeyran, I. Mahouche, A. Grigoletto et al., "Tissue microarray cytometry reveals positive impact of homeodomain interacting protein kinase 2 in colon cancer survival irrespective of p53 function," *American Journal of Pathology*, vol. 178, no. 5, pp. 1986–1998, 2011.
- [31] L. Nardinocchi, R. Puca, D. Givol, and G. D'Orazi, "HIPK2—a therapeutic target to be (re)activated for tumor suppression: Role in p53 activation and HIF-1 α inhibition," *Cell Cycle*, vol. 9, no. 7, pp. 1270–1275, 2010.
- [32] Q. Zhang, Y. Yoshimatsu, J. Hildebrand, S. M. Frisch, and R. H. Goodman, "Homeodomain interacting protein kinase 2 promotes apoptosis by downregulating the transcriptional corepressor CtBP," *Cell*, vol. 115, no. 2, pp. 177–186, 2003.



Hindawi
Submit your manuscripts at
<https://www.hindawi.com>

