

## A review of amoebic liver abscess for clinicians in a nonendemic setting

Terry Wuerz MD<sup>1\*</sup>, Jennifer B Kane MD<sup>2\*</sup>, Andrea K Boggild MD<sup>3</sup>, Sigmund Krajden MD<sup>4</sup>, Jay S Keystone MD<sup>3</sup>, Milan Fuksa DSc<sup>4</sup>, Kevin C Kain MD<sup>3,5</sup>, Ralph Warren MD<sup>6</sup>, John Kempston MD<sup>4</sup>, Joe Anderson MD<sup>4</sup>

**T Wuerz, JB Kane, AK Boggild, et al.** A review of amoebic liver abscess for clinicians in a nonendemic setting. *Can J Gastroenterol* 2012;26(10):729-734.

Amoebic liver abscess (ALA) is an uncommon but potentially life-threatening complication of infection with the protozoan parasite *Entamoeba histolytica*. *E histolytica* is widely distributed throughout the tropics and subtropics, causing up to 40 million infections annually. The parasite is transmitted via the fecal-oral route, and once it establishes itself in the colon, it has the propensity to invade the mucosa, leading to ulceration and colitis, and to disseminate to distant extraintestinal sites, the most common of which is the liver. The authors provide a topical review of ALA and summarize clinical data from a series of 29 patients with ALA presenting to seven hospitals in Toronto, Ontario, a nonendemic setting, over 30 years.

**Key Words:** Amoebiasis; *Entamoeba histolytica*; Liver abscess

The MEDLINE database and the Cochrane Database of Systematic Reviews were searched for articles published between 1983 and 2010. The Cochrane search yielded one relevant article. In the MEDLINE search, the following medical subject headings terms were used: "parasitic liver disease", "amoebiasis", "amoebic liver abscess" and "liver abscess". Case reports were not included in the data synthesis. The search was limited to systematic reviews and the most recent randomized trials conducted in English. All of the abstracts of identified articles were examined for relevance. Retrieved studies were screened for duplication, and additional studies were identified using a manual search of the reference lists of the relevant included articles. Additional references (n=2) were included by contacting clinical experts. Few randomized controlled trials have been conducted; therefore, most recommendations are based on data from retrospective cohorts, case series and expert opinion, unless otherwise stated.

To add local Canadian experience to the published data, we have included a review of retrospective demographic and clinical data from 29 patients who presented to seven Toronto (Ontario) hospitals between 1980 and 2005.

### EPIDEMIOLOGY AND PATHOGENESIS

Amoebiasis is a parasitic infection caused by the intestinal protozoan *Entamoeba histolytica*. Globally, it is estimated that 40 million people are infected annually (1,2), although these estimates are confounded by inclusion of the morphologically identical but nonpathogenic species *Entamoeba dispar* (3). *E dispar*, also transmitted via the fecal-oral route, is 10 times more likely to cause asymptomatic carriage than *E histolytica*. *E histolytica* disease results in 40,000 to 100,000 deaths each year from amoebic colitis and extraintestinal infection (4,5). Amoebic liver abscesses (ALA) are the most common extraintestinal site of infection, and occur in fewer than 1% of *E histolytica* infections (5,6).

\*Authors who contributed equally. <sup>1</sup>Department of Medicine, University of Manitoba, Winnipeg, Manitoba; <sup>2</sup>Department of Family Medicine, University of Toronto; <sup>3</sup>Tropical Disease Unit, Division of Infectious Diseases, Toronto General Hospital-University Health Network; <sup>4</sup>St Joseph's Health Centre; <sup>5</sup>Sandra A Rotman Laboratories, McLaughlin-Rotman Centre for Global Health, Toronto General Hospital-University Health Network; <sup>6</sup>St Michael's Hospital, Toronto, Ontario

Correspondence: Dr Sigmund Krajden, St Joseph's Health Centre, 30 The Queensway, Toronto, Ontario M6R 1B5. Telephone 204-977-5681, fax 416-530-6590, e-mail krajds@stjoe.on.ca

Received for publication June 14, 2011. Accepted April 18, 2012

### Une analyse de l'abcès amibien du foie à l'intention des cliniciens dans un milieu non endémique

L'abcès amibien du foie (AAF) est une complication peu courante de l'infection au parasite protozoaire *Entamoeba histolytica* qui peut mettre en jeu le pronostic vital. Le *E histolytica* est largement répandu dans les tropiques et les subtropiques et peut causer jusqu'à 40 millions d'infections chaque année. Le parasite est transmis par voie orofécale et, une fois établi dans le côlon, il a la propension d'envahir la muqueuse, entraînant une ulcération et une colite, et de se disséminer dans des foyers extra-intestinaux éloignés, dont le plus courant est le foie. Les auteurs proposent une analyse actuelle de l'AAF et résument les données cliniques d'une série de 29 patients ayant un AAF qui ont consulté dans sept hôpitaux de Toronto, en Ontario, un milieu non endémique, sur une période de 30 ans.

*E histolytica* infection occurs when mature cysts are ingested, typically through fecally contaminated water or food, most frequently in the developing world. When the parasite reaches the small intestine, excystation occurs, releasing trophozoites (the 'feeding stage' of the parasite [Figure 1]), which then penetrate the colonic mucosa. There they can cause flask-shaped colonic ulcerations and gain access to the portal venous system to infect the liver, brain, lungs, pericardium and other metastatic sites. In the liver, the amoebae generate an inflammatory reaction and cause necrosis of hepatocytes, producing an abscess. Interestingly, there is a relative paucity of inflammatory cells from biopsy specimens, which is believed to be due to lysis of cells by *E histolytica* (7).

Most cases of invasive amoebiasis in developed countries, such as Canada, occur in immigrants from *E histolytica*-endemic countries, but infection in short-term travellers is also possible. Knoblock and Manweiler (6) found that 35% of travellers spent fewer than six weeks in an endemic area before developing ALA. Mexico, Central and South America, India and Africa are the most highly endemic regions (5). In addition to travel to an endemic region, other risk factors for acquisition include men who have sex with men and institutionalization. Heterosexual transmission of ALA has also recently been described (8). Suppression of cell-mediated immunity increases the risk of invasive disease, such as through corticosteroids, malignancy, extremes of age and pregnancy (9).

Previously unpublished epidemiological data from our 29 patients reflect the typical clinical presentation of ALA in returning travellers that is reported in the literature. In our cohort, the median age was 33 years; 83% were male (Box 1). Nineteen patients were foreign born, and 86% had travelled to the tropics before presentation. The median time between travel and presentation was 28 weeks, with a broad range of one day to 14 years. Forty per cent had travelled to Southeast Asia and the remainder had travelled to various locations in the tropics.



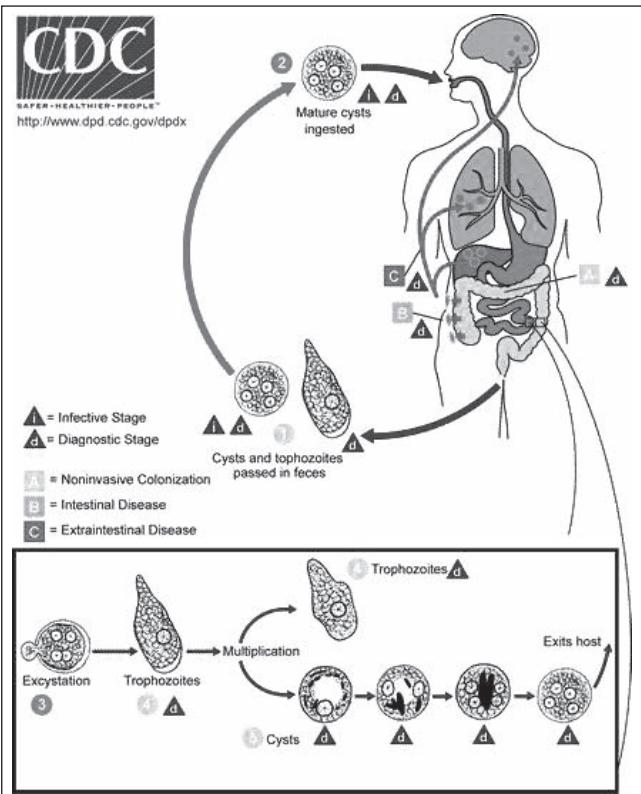

**Figure 1** Life cycle of *Entamoeba histolytica*. Cysts and trophozoites are passed in feces (1). Cysts are typically found in formed stool, whereas trophozoites are typically found in diarrheal stool. Infection by *E histolytica* occurs by ingestion of mature cysts (2) in fecally contaminated food, water or hands. Excystation (3) occurs in the small intestine and trophozoites (4) are released, which migrate to the large intestine. The trophozoites multiply by binary fission and produce cysts (5), and both stages are passed in the feces (1). Because of the protection conferred by their walls, the cysts can survive days to weeks in the external environment and are responsible for transmission. Trophozoites passed in the stool are rapidly destroyed once outside the body, and if ingested would not survive exposure to the gastric environment. In many cases, the trophozoites remain confined to the intestinal lumen (A noninvasive infection) of individuals who are asymptomatic carriers, passing cysts in their stool. In some patients the trophozoites invade the intestinal mucosa (B intestinal disease), or, through the bloodstream, extraintestinal sites such as the liver, brain and lungs (C extraintestinal disease), with resultant pathological manifestations. Transmission can also occur through exposure to fecal matter during sexual contact (in which case not only cysts, but also trophozoites could prove infective). Content source: Centers for Disease Control and Prevention (CDC) ([www.cdc.gov/parasites/amebiasis/biology.html](http://www.cdc.gov/parasites/amebiasis/biology.html)), accessed October 31, 2010

ALA is 10 times more common in adult males than females (10). The distribution of colonic infection (symptomatic and asymptomatic) is nearly identical between males and females, suggesting a male-related susceptibility for invasive disease. Proposed factors contributing to this sex disparity include alcoholic hepatocellular damage in males, and the protective effect of relative iron deficient anemia or protective hormonal factors in women of child-bearing age (11,12). However, the definitive explanation as to why adult males are more susceptible to invasive disease remains elusive. Other risk factors for invasive amoebiasis, including ALA, are summarized in Box 2.

### CLINICAL PRESENTATION

ALA commonly presents with an acute or subacute history of fever and right upper quadrant pain, although in 20% to 50% of cases, a more chronic presentation occurs with a protracted history of diarrhea,

### BOX 1 Characteristics of 29 patients presenting to seven hospitals in Toronto, Ontario, between 1980 and 2005

Age, years, median (range)	33 (22–54)
Male sex	24 (83)
History of travel to the tropics	25 (86)
Time between travel and symptom onset, median (range)	28 weeks (1 day to 14 years)
Duration of symptoms before diagnosis, days, median (range)	14 (2–271)
Region of travel	
South Asia	10 (40)
North Africa or Middle East	3 (12)
South America	3 (12)
Central America or Caribbean	3 (12)
Sub-Saharan Africa	3 (12)
Southeast Asia	1 (4)
Pacific Islands	1 (4)
Symptoms at presentation	
Fever	26 (90)
Anorexia	19 (66)
Abdominal pain	16 (55)
Weight loss	14 (48)
Right chest pain	12 (41)
Diarrhea or dysentery	11 (38)
Signs at presentation	
Fever	23 (79)
Right upper quadrant tenderness	22 (76)
Epigastric tenderness	15 (52)
Right basilar lung signs	8 (28)
Icterus	7 (24)
Diagnostics	
Stool trophozoite seen	7 (24)
Serology positive	27 (93)

Data presented as n (%) unless otherwise indicated

### BOX 2 Risk factors for invasive amoebiasis

Host	Agent	Environment
Malnutrition	Pathogenic strains of <i>Entamoeba histolytica</i> with greater capacity for contact-dependent cytolysis, phagocytosis, proteolysis	Overcrowding
Vitamin deficiencies		Poor sanitation
Alcoholism		Low socioeconomic status
Immune suppression due to HIV/AIDS, malignancy, corticosteroid use, neonate status, pregnancy		Institutional living
		Travel to an endemic region

weight loss and abdominal pain (3). The median duration of symptoms before presentation was 14 days in our series of patients (clinical presentations are summarized in Box 1). Of note, a history of diarrhea or dysentery was present in 38% of patients; again, consistent with previously reported literature (13). Nevertheless, 50% of patients have been found to exhibit colonic ulceration on colonoscopy with presentation, suggesting a possible portal of entry. Jaundice or icterus is uncommon, occurring in 24% of patients; when present, it may suggest more severe disease such as multiple abscesses (11).

Complications of ALA involve rupture of the abscess causing spread into the peritoneum, pleural space or pericardium. Rupture into the pleuropulmonary system occurs in up to 40% of patients with ALA, while peritoneal rupture occurs in only 7% of patients (14). In our patient population, extension of the abscess into the chest cavity



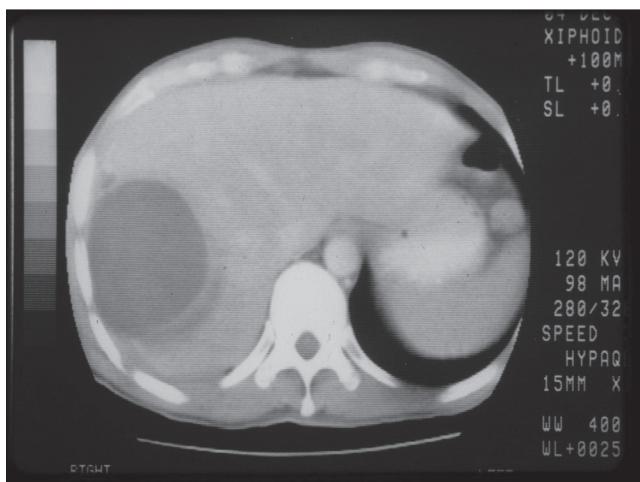

**Figure 2)** Noncontrast computed tomography image demonstrating right-sided amoebic liver abscess in a patient presenting to care in Toronto, Ontario, after international travel. The abscess is homogenous and single, which is a typical finding

occurred in six individuals. Obstructive jaundice, inferior vena cava obstruction and bacterial superinfection have also been described (15). Rarely, extraintestinal abscesses can also occur via hematogenous spread to the brain, lung, spleen, vagina, uterus and skin.

#### DIAGNOSIS

Supportive diagnostic features of ALA include an elevated white blood cell count occurring in 75% of patients; eosinophilia is not a feature (16). Liver transaminase levels may be elevated in up to two-thirds of patients, whereas alkaline phosphatase levels are more likely to be elevated, especially in patients with more indolent disease. Anemia is present in more than one-half of cases and hyperbilirubinemia in one-third. Compared with pyogenic abscess, hypoalbuminemia is more common in ALA (17), occurring in up to two-thirds of ALA patients in our reviewed cases. Other compatible features include elevation of the right hemidiaphragm on chest x-ray, which occurs in one-third of cases at presentation.

Ultrasonography has previously been reported to have a sensitivity of more than 90% for imaging ALAs (18) and, if available, is a reasonable initial test. A recent retrospective case series (19) found a much lower sensitivity (58%); however, because the accuracy of ultrasonography is operator dependent, this may have accounted for the low sensitivity in this study. Nevertheless, if clinical suspicion is high and the initial ultrasound is reported to be negative, a computed tomography scan is recommended. Compared with pyogenic abscesses, ALAs are more commonly solitary and more likely to involve the right lobe of the liver (Figure 2). However, the presence of multiple abscesses in the liver does not rule out ALA (17). ALAs can vary in size; we found a median diameter of 8 cm, with a range of 4 cm to 12 cm.

In the appropriate clinical setting, a reliable diagnosis can often be made serologically. Strong serum antibody response will develop with infection due to *E histolytica* but not usually with *E dispar* infection of the bowel, which, if present, usually elicits a weak response (20). The absence of antibody to *E histolytica* after one week of symptoms argues strongly against the diagnosis of ALA or invasive bowel disease: serum antibodies are detected in 85% to 95% of patients with ALA after one or more week(s) of symptoms. These antibodies may persist after the acute infection, although this issue is less likely to be a confounding factor in a nonendemic area such as Canada (21).

*E histolytica* cysts or trophozoites in the stool are neither sensitive nor specific but were present in 24% of our series. Furthermore, their presence in the stool may be confused with asymptomatic carriage, particularly of *E dispar* (3). The two cannot be distinguished by stool microscopy (Figure 3) unless red blood cell inclusions are visualized.



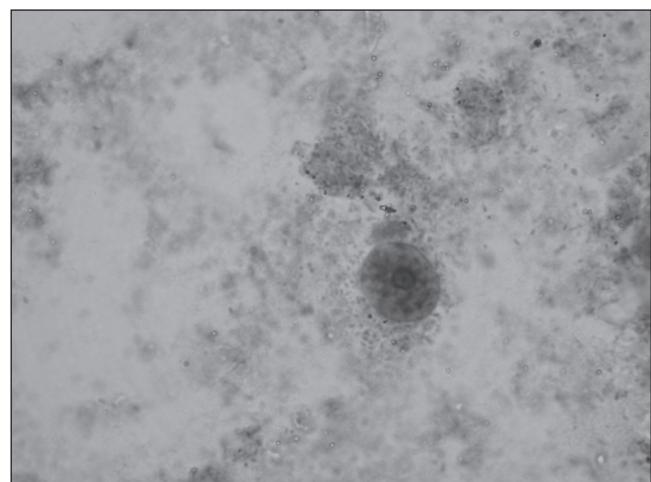

**Figure 3)** *Entamoeba histolytica* cyst (trichrome stain, original magnification  $\times 1000$ ) found in the stool of a patient with amoebic liver abscess. The cysts show a small, centrally located karyosome and regular peripheral chromatin within their nuclei. The cysts are not distinguishable morphologically from *Entamoeba dispar*

#### BOX 3 Comparison of epidemiological and clinical features of pyogenic and amoebic liver abscesses

Feature	Pyogenic abscess	Amoebic liver abscess
Sex bias	No	Males
Typical age at presentation	Fifth to seventh decade of life	Third decade of life
History of tropical travel	Uncommon	Almost universal
Underlying hepatobiliary comorbidities	Very common	Uncommon
Number of abscesses	Often small and multiple	Usually single; right lobe
Hypoalbuminemia	Uncommon	Common
Positive blood or aspirate bacterial cultures	Common	Rare
Elevation of the right hemidiaphragm on chest x-ray	Uncommon	Common
Amoebic serology	Negative	Positive in 90% within 2 weeks of symptom onset

The two species can be differentiated by fresh stool antigen testing, which detects the *E histolytica* Gal/GalNAc adherence lectin, and by serology (3,22,23). Finally, isolation and microscopic demonstration from aspirates of ALAs is possible (24) if the diagnosis is uncertain. If an ALA is aspirated, the classic description of the thick fluid yielded is one of ‘anchovy paste’; however, other colours are also common.

The main differential diagnosis to consider is pyogenic liver abscess, which is more common overall than ALA in nonendemic settings (25). Pyogenic abscesses, unlike ALAs, have no sex bias, are more likely to be multiple, occur in older individuals with underlying hepatobiliary comorbidities, and are generally associated with positive blood or aspirate bacterial cultures (see Box 3 for further comparison). However, *Klebsiella pneumoniae*, the number one cause of pyogenic liver abscesses in recent reviews, are most commonly not loculated (25). Furthermore, a syndrome of pyogenic liver abscess caused by hypermucoviscous *K pneumoniae* (most often due to capsular serotype K1) has recently emerged; it is often associated with metastatic ocular

**TABLE 1**  
**Current treatment recommendations for amoebic liver abscess (ALA)**

Treatment phase*	Drug	Dose	
		Adult	Pediatric
Initial treatment of ALA	Metronidazole	750 mg PO TID × 7–10 days	35–50 mg/kg/day DIVIDED TID × 7–10 days
	Tinidazole (not available in Canada)	2 g once PO daily × 3 days	>3 years: 50 mg/kg/day (max 2 g) PO in 1 dose × 3 days
Clearance of luminal cysts	Iodoquinol	650 mg PO TID × 20 days	30–40 mg/kg/day DIVIDED TID × 20 days (max 2 g/day)
	Paromomycin	500 mg PO TID × 7 days OR 25–35 mg/kg/day DIVIDED TID × 7 days	25–35 mg/kg/day DIVIDED TID × 7 days

\*Select one drug for the initial phase of treatment, which should then be followed by a second drug for clearance of cysts. max Maximum; PO Per oral; TID Three times daily

or cerebral infection, and is most commonly seen in patients of Asian descent (26). Other diagnoses to consider include hepatocellular carcinoma and cystic echinococcosis (hydatid). Initial misdiagnosis was common in our patient review, with admission diagnoses of subphrenic abscess (10%), hepatitis (10%), cholecystitis (7%) and abdominal pain not yet diagnosed (7%) the most well represented alternative diagnoses among inpatients with ALA.

## TREATMENT

Nitroimidazoles, mainly metronidazole, have been the standard of treatment for ALA for more than 40 years and remain the treatment of choice. Metronidazole is given in an oral dose of 750 mg three times daily for seven to 10 days (Table 1) although case series have demonstrated the potential efficacy of a single dose of 2.5 g (27). Side effects including gastrointestinal upset and metallic taste are common, and patients must be cautioned against the disulfiram-like reaction with alcohol use. Following treatment of invasive amoebiasis, 40% to 60% of patients will continue to harbour intracolonic cysts. Thus, it is essential to follow treatment of invasive disease with a lumen-active agent, such as iodoquinol, with an oral dose of 650 mg three times daily for 20 days or paromomycin in an oral dose of 25 mg/kg/day to 35 mg/kg/day in three divided doses for seven days (28).

A Cochrane Review from 2009 concluded that there has been no demonstrable advantage of percutaneous drainage of an uncomplicated abscess due to *E histolytica* compared with treatment with metronidazole alone (11,29). Cure rates of more than 90% have been reported with medical therapy, with resolution of fever, pain and anorexia within 72 h to 96 h (30,31). Diagnostic uncertainty with a pyogenic abscess, such as absence of clinical response or worsening pain, tenderness and jaundice, or abscesses judged to have a high risk for peritoneal or pericardial rupture (located in left liver lobe or >10 cm), should be considered indications for drainage (3,32).

## PREVENTION

Because *E histolytica* has a fecal-oral route of transmission, similar to many pathogens encountered in developing-world settings, travellers can reduce the risk of acquiring *E histolytica* by adherence to safe food, water and hand hygiene practices while abroad. While an oral vaccine that stimulates cellular and mucosal immunity has the potential to contribute to the global control of amoebiasis and ALA, presently, putative vaccine candidates are only being tested in animal models.

Additional reading and resource material on ALA can be found at <[www.cdc.gov/ncidod/dpd/parasites/amebiasis/default.htm](http://www.cdc.gov/ncidod/dpd/parasites/amebiasis/default.htm)>.

## REFERENCES

- Ellen L, Stanley SL. Amebiasis. *Gastroenterol Clin North Am* 1996;25:417–92.
- WHO 1997. WHO/PAHO/UNESCO. Consultation of experts on amoebiasis. *Wkly Epidemiol Rec* 72:97–100.
- Aucott JN, Ravdin JI. Amebiasis and “nonpathogenic” intestinal protozoa. *Infect Dis Clin North Am* 1993;7:467–85.
- Kain KC, Boggild AK. Amebiasis. In: Rakel RE, Boppe ET, eds. *Conn’s Current Therapy*, 56th edn. Philadelphia: WB Saunders Co, 2004:60–3.
- Haque R, Huston C, Hughes M, Houpt E, Petri W. Amebiasis. *N Eng J Med* 2003;348:1565–73.
- Knobloch J, Manweiler E. Development and persistence of antibodies to *Entamoeba histolytica* in patients with amebic liver abscess: Analysis of 216 cases. *Am J Trop Med Hyg* 1983;32:727–32.
- Espinosa-Cantellano M, Martínez-Palom A. Pathogenesis of intestinal amebiasis: From molecules to disease. *Clin Microbiol Rev* 2000;13:318–31.
- Salit IE, Khairnar K, Gough K, Pillai DR. A possible cluster of sexually transmitted *Entamoeba histolytica*: Genetic analysis of a highly virulent strain. *Clin Infect Dis* 2009;49:346–53.
- Salanta RA, Martinez-Palom A, Murray HW, et al. Patients treated for amebic liver abscess develop cell mediated immune responses effective in vitro against *Entamoeba histolytica*. *J Immunol* 1986;136:2633–9.
- Maltz G, Knauer CM. Amebic liver abscess: A 15 year experience. *Am J Gastroenterol* 1991;86:704.
- Stanley SL Jr. Amebiasis. *Lancet* 2003;361:1025.
- Scragg JN. Hepatic amebiasis. *Semin Liver Dis* 1984;4:277–92.
- Misra SP, Misra V, Dwivedi M. Factors influencing colonic involvement in patients with amebic liver abscess. *Gastrointest Endosc* 2004;59:512–6.
- Li E, Stanley SL Jr. Parasitic diseases of the liver and intestines. *Gastroenterol Clin North Am* 1996;25:471–92.
- Rao S, Solaymani-Mohammadi S, Petri W. Hepatic amebiasis: A reminder of the complications. *Curr Opin Pediatr* 2009;21:145–9.
- Reed SL. Amebiasis: An update. *Clin Inf Dis* 1992;14:385–91.
- Lodhi S, Sarwari AR, Muzammil M, Salam A, Smego RA. Features distinguishing amoebic from pyogenic liver abscess: A review of 577 adult cases. *Trop Med Int Health* 2004;9:718–23.
- Kimura K, Stoenen M, Reeder MM, Moncada R. Amebiasis: Modern diagnostic imaging with pathological and clinical correlation. *Semin Roent* 1997;4:250–75.
- Elzi L, Laifer G, Sendi P, Ledermann HP, Fluckiger U, Bassetti S. Low sensitivity of ultrasonography for the early diagnosis of amebic liver abscess. *Am J Med* 2004;117:519–22.
- Jackson TF. *Entamoeba histolytica* and *Entamoeba dispar* are distinct species; clinical, epidemiological and serological evidence. *Int J Parasitol* 1998;28:181–6.
- Sharma MP, Ahuja V. Amebic liver abscess. *J Indian Acad Clin Med* 2003;4:107–11.
- Chang SY, Sun HY, Ji DD, et al. Cost-effectiveness of detection of intestinal amebiasis by using serology and specific-amebic-antigen assays among persons with or without human immunodeficiency virus infection. *J Clin Micro* 2008;46:3077–9.
- Pillai DR, Keystone JS, Sheppard DC, MacLean JD, MacPherson DW, Kain KC. *Entamoeba histolytica* and *Entamoeba dispar*: Epidemiology and comparison of diagnostic methods in a setting of nonendemicity. *Clin Infect Diseases* 1999;29:1315–8.
- Bhamhani S, Kashyap V. Amebiasis: Diagnosis by aspiration and exfoliative cytology. *Cytopath* 2001;12:329–33.
- Lederman ER, Crum NF. Pyogenic liver abscess with a focus on *Klebsiella pneumoniae* as a primary pathogen: An emerging disease with unique clinical characteristics. *Am J Gastroenterol* 2005;100:322–31.
- Fang C, Lai S, Yi W, Hsueh P, Liu K, Chang S. *Klebsiella pneumoniae* Genotype K1: An emerging pathogen that causes septic ocular or central nervous system complications from pyogenic liver abscess. *Clin Infect Dis* 2007;45:284–93.
- Irusen EM, Jackson TF, Simjee AE. Asymptomatic intestinal colonization by pathogenic *Entamoeba histolytica* in amebic liver abscess: Prevalence, response to therapy, and pathogenic potential. *Clin Infect Dis* 1992;14:889–93.
- Hughes MA, Petri WA. Amebic liver abscess. *Infect Dis Clin North Am* 2000;14:565–82.

29. Chavez-Tapia NC, Hernandez-Calleros J, Tellez-Avila FI, Torre A, Uribe M. Image-guided percutaneous procedure plus metronidazole versus metronidazole alone for uncomplicated amoebic liver abscess. The Cochrane Library 2009; Issue 1.
  30. Petri WA Jr, Singh U. Diagnosis and management of amebiasis. Clin Inf Dis 1999;29:1117-25.
  31. Ravdin JI. Amoebiasis. Clin Inf Dis 1995;20:1453-66.
  32. van Sonnenberg E, Mueller PR, Schiffman HR. Intraluminal amoebic abscesses: Indications for and results of percutaneous catheter drainage. Radiology 1985;156:631-5.
-



The Hindawi logo consists of two interlocking circles, one blue and one green, forming a stylized infinity or double helix symbol.

**Hindawi**

Submit your manuscripts at  
<http://www.hindawi.com>

