

## Review Article

# Ocular Manifestations of Alzheimer's Disease in Animal Models

Miles Parnell,<sup>1,2</sup> Li Guo,<sup>1</sup> Mohamed Abdi,<sup>3</sup> and M. Francesca Cordeiro<sup>1,4</sup>

<sup>1</sup> *Glaucoma & Retinal Neurodegeneration Research Group, Visual Neuroscience, UCL Institute of Ophthalmology, London EC1V 9EL, UK*

<sup>2</sup> *Sutton Eye Unit, Epsom and St. Helier NHS Trust, Cotswold Road, Sutton, Surrey, London, UK*

<sup>3</sup> *St. Georges Healthcare NHS Trust, Blackshaw Road, Tooting, London, UK*

<sup>4</sup> *Western Eye Hospital, Imperial College Healthcare Trust, London, UK*

Correspondence should be addressed to M. Francesca Cordeiro, m.cordeiro@ucl.ac.uk

Received 28 January 2012; Accepted 11 March 2012

Academic Editor: Ashley I. Bush

Copyright © 2012 Miles Parnell et al. This is an open access article distributed under the Creative Commons Attribution License, which permits unrestricted use, distribution, and reproduction in any medium, provided the original work is properly cited.

Alzheimer's disease (AD) is the most common form of dementia, and the pathological changes of senile plaques (SPs) and neurofibrillary tangles (NFTs) in AD brains are well described. Clinically, a diagnosis remains a postmortem one, hampering both accurate and early diagnosis as well as research into potential new treatments. Visual deficits have long been noted in AD patients, and it is becoming increasingly apparent that histopathological changes already noted in the brain also occur in an extension of the brain; the retina. Due to the optically transparent nature of the eye, it is possible to image the retina at a cellular level noninvasively and thus potentially allow an earlier diagnosis as well as a way of monitoring progression and treatment effects. Transgenic animal models expressing amyloid precursor protein (APP) presenilin (PS) and tau mutations have been used successfully to recapitulate the pathological findings of AD in the brain. This paper will cover the ocular abnormalities that have been detected in these transgenic AD animal models.

## 1. Introduction

Alzheimer's disease (AD) is a form of dementia affecting 26.6 million people worldwide as of 2006; a figure predicted to quadruple by 2050 [1]. It manifests clinically with progressive cognitive impairment that can be divided into a prodementia phase and mild, moderate, and severe dementia phases which are increasingly accompanied by noncognitive and neurological disturbances [2].

There has been much work investigating the pathogenesis of AD which has resulted in several key findings allowing formation of several hypotheses.

The most well-regarded theories as to the pathology underlying the degeneration of neurons in the brain are the formation of extracellular senile plaques (SPs) via amyloid-beta ( $A\beta$ ) deposition [3] and formation of intracellular neurofibrillary tangles (NFTs) via hyperphosphorylation of tau protein [4]. Indeed the presence of SPs and NFTs remain the mandatory pathological findings to make a definitive diagnosis [5], a stipulation that has not changed since they were first described in 1906 by Alois Alzheimer [6].

The exact mechanisms as to how  $A\beta$  deposition and NFT formation cause neurotoxicity and neuronal loss remain unclear although several factors have been postulated. These include increased oxidative stress by production of reactive oxygen species by  $A\beta$  [7, 8], increased oxidative stress mediated by metal ions within  $A\beta$  [9], and interaction of  $A\beta$  peptides with the N-methyl-D-aspartate (NMDA) receptor resulting in neurotoxicity [10]. Additional theories of AD pathogenesis include chronic inflammation [11] and reduced synthesis of acetylcholine [12]. The different hypotheses proposed are summarised in Table 1.

In fact, to go back a step in the pathogenesis of AD, it is also not clear what causes the aggregation of  $A\beta$  as amyloid plaques; however, there is much evidence that it involves the dyshomeostasis of metal ions.  $A\beta$  is known to precipitate out in the presence of primarily zinc but also copper and iron ions [20] due to a high-affinity metal-binding site [21], and occupation of this binding site has been shown to prevent the formation of  $A\beta$  from APP by inhibiting the initial cleavage of APP by  $\alpha$ -secretase [22]. The relevance to AD is clear in that pathology only seems to occur when  $A\beta$  precipitates out

TABLE 1: Hypotheses implicated in the development of Alzheimer's disease.

Mechanisms implicated in AD	Pathophysiology	References
Amyloid hypothesis	Aggregation of $A\beta$ peptides produces oligomers resulting in neurotoxicity and neuronal loss	[13–16]
Tau hypothesis	Hyperphosphorylation of tau proteins causes misfolding of microtubules, which leads to formation of NFT and disruption of the neuronal cytoskeleton	[17, 18]
Cholinergic hypothesis	Loss of cholinergic neurotransmission in the cerebral cortex. Oldest hypothesis on which current available treatments are based on	[12]
Glutamatergic hypothesis	This hypothesis links AD to neuronal damage caused by overactivation of N-methyl-d-aspartate (NMDA) receptors by glutamate. It is suggested that low activation of NMDA receptor is essential for learning and memory	[10]
Oxidative Stress hypothesis	In AD brains, $A\beta$ generates reactive oxygen and nitrogen species which react with other molecules to form free radicals causing molecular and cellular damage. Oxidative damage is thought to be early in AD progression because of its link with plaques and NFT. Oxidative stress by $A\beta$ has been shown to be mediated by metal ions	[7, 9, 19]
Chronic Inflammation hypothesis	During AD, cytokines, reactive oxygen species, complement proteins, and prostaglandins are produced to cause chronic inflammation	[11]

and forms plaques. Many studies have demonstrated that  $A\beta$  plaques contain high levels of zinc and copper [23, 24]. The potential significance of zinc in the aetiology of  $A\beta$  formation and therefore AD is underscored by the fact that the  $A\beta$  plaque load experienced by APP transgenic mice is attenuated by crossing with mice that lack a zinc transporter and are thus unable to transport zinc into synaptic vesicles [25]. In the same vein, it is also worth noting that  $A\beta$  plaques are concentrated in the most zinc-rich area of the brain, the hippocampus [26], and levels of hippocampal zinc have been shown to be higher in AD brains than age-matched controls [27]. A comprehensive review of AD and metal dyshomeostasis is provided by Barnham and Bush [28].

Much of the insight we have gained with regards  $A\beta$  and tau pathology has been obtained from specific genetic mutations that account for a subset of AD (approximately 1% of the disease as a whole) which is inherited in an autosomal dominant manner [29]. There are three genes that have been identified that cause familial AD (FAD). The first FAD mutation was found in the APP gene located on chromosome 21 [30]. So far, twenty different mutations affecting the APP gene causing FAD have been defined [31]. The two other locations of FAD mutations are presenilin 1 (PS1) on chromosome 14 [32, 33] and presenilin 2 (PS2) on chromosome 1 [34, 35].

Although much progress has been made in our understanding of AD, this has not as yet been translated into either effective treatments or, crucially, an earlier or more accurate diagnosis.

Currently, a firm diagnosis of AD requires histological analysis of central nervous system (CNS) tissue to find the pathological changes described above and is thus a postmortem one. Making a clinical, premortem diagnosis relies on assessment of cognitive impairment and memory loss and has been reported to be inaccurate in 10–15% of cases [36], presumably due in part to the similarity of symptoms to

other diseases such as depression and other forms of dementia. In addition, a clinical diagnosis is less than ideal because, firstly, it is difficult in the early stages to distinguish AD from normal ageing effects and, secondly, the ability to detect cognitive impairment implies a significant amount of damage has occurred already, making possible treatments less likely to be effective.

These problems have led to significant efforts in identifying biomarkers that could be used to diagnose and monitor AD. There has been some promise in using magnetic resonance imaging (MRI) to determine differential patterns of brain atrophy [37] as well as using positron emission tomography (PET) scanning to detect labelled  $A\beta$  plaques [36]. Other studies have shown that AD patients have higher levels of tau protein and lower levels of  $A\beta_{42}$  in their cerebrospinal fluid (CSF) [38–41]. As worthy as these efforts are, they are not yet accurate enough to be useful for diagnosis with, for example, the use of MRI to detect atrophy only able to differentiate from normal subjects in 85% of cases [37, 42, 43], which is not an improvement on clinical diagnosis. There is also the not inconsiderable cost of these techniques to consider, especially in the context of the prevalent nature of AD, as well as the difficulties of compliance in this group of patients.

A particularly promising strategy is the eye. Although reluctant to quote a cliché that has been adapted by the scientific community from an even more hackneyed phrase, it is true that the eye can be considered a window to the brain. The retina exists as an extension of the CNS, and, thanks to its purpose of receiving light and translating into vision, it is optically transparent. Changes that occur in the retina can be visualised noninvasively and directly with increasingly sophisticated imaging techniques. As impressive as noninvasively detecting labelled  $A\beta$  plaques with PET imaging is [36], it is a far cry from the ability to detect changes in single neurons as is now possible in the eye [44–47].

TABLE 2: Abnormalities detected in the visual pathway of AD patients.

Visual changes	Manifestations	References
Visual acuity	Visual acuity changes reported in AD patients	[50, 51]
Contrast sensitivity	Several studies have reported changes in contrast sensitivity in Alzheimer's patients compared to controls	[48, 52, 53]
Colour vision	Although controversial, many studies have demonstrated colour vision deficiencies in AD patients, others reporting prevalence to be high	[54–56]
Visual field	There are reports to suggest that AD patients exhibit visual field defects	[57, 58]
Pupillary function	AD patients have exhibited atypical pupil response to cholinergic agonists and antagonists	[59, 60]
Lens	AD patients appear to be predisposed to a particular type of cataract (equatorial supranuclear)	[61]
Retina	AD patients have been shown to have a specific pattern of RNFL thinning, perhaps related to the severity of AD. Also shown to have decreased retinal blood flow Changes in retinal function using electrophysiological tests (PERGs and VEPs) have been shown $A\beta$ plaques have been demonstrated in the retinas of AD patients	[62–70]

Historically, the visual symptoms that have long been reported in AD patients (see later) have been attributed to neuronal damage to the visual pathways in the brain rather than the retina [48, 49]; however, there is increasing evidence that the specific pathological findings in the brain occur in the retina also, both in AD patients and transgenic AD animal models.

## 2. Ocular Manifestation in Alzheimer's Patients (Table 2)

**2.1. Visual Deficits in AD.** Various different aspects of vision have been reported to be affected in AD since Cogan's findings in 1985 [71]. These include abnormalities in visual acuity, [50, 51], contrast sensitivity [52, 72], colour vision [54, 55], and motion perception [73, 74].

**2.2. Retinal Abnormalities.** As would be expected, the majority of the changes that have been observed in AD eyes are in the retina.

Cross-sectional imaging of the retina using optical coherence tomography (OCT) has demonstrated in various studies that AD is associated with thinning of the peripapillary retinal nerve fibre layer (RNFL) [62–64] with the loss occurring superiorly initially [65]. These *in vivo* findings correspond with the predominantly inferior visual field loss experienced by AD patients [57] and are corroborated by histopathological findings of reduced number of RGCs and axonal degeneration in postmortem AD retinas [75–77]. *In vivo* imaging has also suggested a correlation of AD severity and reduced thickness of the RNFL (presumably due to loss of RGCs and axonal degeneration) at the macula [63] as well as a decrease in RNFL thickness and neuroretinal rim of the optic nerve head [78].

*In vivo* Doppler imaging techniques have demonstrated a decrease in retinal blood flow [65] analogous to cerebral blood abnormalities demonstrated in AD [79], although whether this is a primary phenomenon or simply a consequence of a thinned retina is hard to say.

Another noninvasive technique which evaluates retinal function is electrophysiology. Changes in pattern electroretinograms (PERG) and visual evoked potentials (VEPs) have been noted in AD patients [66–68] with specific changes being correlated with RNFL thickness [69].

APP and  $A\beta$  immunoreactivity has been detected in an age-dependent manner [80] in the retinas of AD patients, and, even more excitingly (in terms of finding a retinal biomarker for AD),  $A\beta$  plaques have been demonstrated as a postmortem finding in the retinas of AD patients [70]. A comprehensive review has been published on this topic elsewhere [81].

**2.3. Other Ocular Abnormalities.** AD patients have been noted to suffer from a particular type of cataract, namely, equatorial supranuclear, with  $A\beta$  deposition localised to the opacities [61]. Similar cataracts have been noted in Down's syndrome subjects, further supporting deposition of  $A\beta$  in the lens as the cause [82]. This raises the intriguing possibility that one could detect  $A\beta$  in the lens as a screening tool for AD although clearly this would require the changes in the lens preceding the symptoms of AD which has not as yet been proven. It would be interesting indeed if an ocular biomarker was found for AD that is not connected to the CNS.

A summary of these visual pathway signs and symptoms that have been described in AD patients is presented in Table 2.

These findings make a compelling case to investigate ocular manifestations of AD further, and, for the remainder of

this paper, we shall look at what has been discovered using animal models of AD.

### 3. Animal Models of Alzheimer's Disease

FAD accounts for less than 1% of AD cases [83, 84] and has been shown to be due to the three genes mentioned above (APP, PS1, and PS2) inherited in an autosomal dominant manner. Their relatively small contribution to the AD burden as a whole is inversely proportional to the amount of information we have gleaned from them, both in terms of forming and confirming hypotheses about the pathogenesis, and providing animal models.

The use of animal models in investigating any disease process is important as they provide a way of standardising the disease among subjects and can be experimented on in ways that are simply not possible in human subjects.

Most of the animal models of AD are mice as, firstly, they are mammals and therefore have a similar CNS structure to humans, and, secondly, it is *relatively* easy and inexpensive to produce transgenic strains expressing one or more of the elucidated genes.

Currently, transgenic mice come in three varieties: single, double, or triple transgenic simply referring to the number of genes they express. The earliest mice models were single transgenic which increased A $\beta$  by increasing APP via a mutant APP gene. Early examples include the PDAPP mice which express an FAD mutation containing a valine residue substitution at position 717 using a platelet-derived growth factor- $\beta$  promoter [85] and the Tg2576 mice which express a different FAD mutation characterised from a Swedish family of FAD sufferers (K670N/M671L) using a hamster prion promoter [86]. Both these lines expressing different FAD-associated mutations and various others that have been designed since [87–89] have shown amyloid deposition and glial activation that increases with age [86, 90] and overall have been successful in mimicking these neuropathological aspects of AD as well as cognitive deficits [88].

Although these different models do show significant similarities across different studies, there are differences such as timing of onset of the amyloid plaques [91] which is presumably explained by the different host strains, different promoters, and different specific mutations of each model.

APP mutations account for only a small proportion of FAD [31], and mice expressing FAD mutations of PS1 and PS2 have also been created. Transgenic mice containing either FAD PS1 or PS2 mutations show elevated levels of the relatively amyloidogenic A $\beta$ 42; however, these lines do not go on to develop plaques [92, 93], a finding that can be explained by the fact that mice and rats lack two histidines that make up the A $\beta$  metal binding site [20, 94, 95] and highlight further the potential importance of zinc dyshomeostasis mentioned earlier.

A natural follow on from this is to create double transgenic mice containing both APP and PS1 or PS2 mutations. Various combinations have been created and investigated, and, in general, the addition of a PS1 or PS2 mutant gene

to the APP mutant gene accelerates the rate of amyloid deposition and plaque formation [96–99].

A triple transgenic mouse model was created in 2003 containing APP, PS1, as well as tau transgenes [100] which successfully recapitulated the amyloidogenic as well as the NFT features of AD with the mice developing amyloid plaques as well as NFTs.

More recently, rat models using the same principles have been established that show similar rates of amyloid deposition [101–103] and have the theoretical advantage that behavioural studies will be more achievable than in mice.

Other avenues explored in rodent models are over expressing endogenous APP, knockout mice, mutations in beta, gamma, and alpha secretase, ApoE, however, it is beyond the remit of this paper to describe all these in detail and the reader is directed toward a database of AD animal models kept by the Alzheimer research forum at <http://www.alz-forum.org/res/com/tra> and two comprehensive reviews on AD animal models from Spire and Hyman and from Duyckaerts et al. [31, 104].

Worth briefly mentioning are nonrodent models of AD which, while having the obvious disadvantage of being so phylogenetically distinct from humans, have the advantages that they are easier, cheaper, and quicker to perform experiments on. The *Drosophila* fruit fly contains a homolog of APP [105] and presenilin [106] as does the nematode *Caenorhabditis elegans* [107, 108]. Overexpression of these endogenous proteins as well as transgenic expression of human mutant APP, PS, and tau genes in these species has certainly contributed to this field however not to the same extent as their rodent counterparts.

The remainder of this paper will focus on what we have learnt specifically from the eyes of these animal models.

## 4. Ocular Manifestations of Alzheimer's Disease in Animal Disease Models

### 4.1. Retinal Changes (Table 3)

**4.1.1. Amyloid  $\beta$  Deposition.** Several studies using transgenic AD mouse models have demonstrated the presence of A $\beta$  in the retina. One study by Liu and colleagues [109] used the previously described single transgenic Tg2576 mouse model which contains the APP double Swedish mutation and shows an age-dependent deposition of extracellular A $\beta$  and amyloid plaques in the cerebellum, hippocampus, and cortex as well as displaying cognitive deficits [86]. In this study, they demonstrated extracellular A $\beta$  immunoreactivity and plaque like formation using four different monoclonal antibodies as well as Congo red staining in Tg2576 retinas. The A $\beta$  deposition occurred predominantly from the ganglion cell layer to the outer nuclear level with plaques even found in the photoreceptor layer and optic nerve head. Another study that utilised the Tg2576 mouse model was less successful however in detecting A $\beta$  deposition [111]. Here, A $\beta$  immunoreactivity was tested using the A $\beta$  monoclonal mouse antibody 1E8 and was only found in the retinal periphery with no plaque like structures detected. Of relevance is the fact that,

TABLE 3: Retinal changes documented in AD transgenic animal models.

Type	Mutations	Age	Aβ in retina	Aβ plaques	Aβ in retinal vasculature	APP immunoreactivity	Tau deposits	Neuroinflammation	Neuronal cell loss	References
Single	APP <sub>swe</sub> double K595N/M596L	14 months	GCL, IPL, INL, OPL, ONL	Yes	Retinal capillaries	GCL, INL	GCL, IPL, INL, OPL, ONL	Detected in all layers of retina	Yes	[105]
Single	APP <sub>swe</sub> double K595N/M596L	14 months	GCL	No	n/a	GCL, INL	n/a	n/a	n/a	[106]
Single	APP <sub>swe</sub> double K595N/M596L	24 months	GCL, INL, ONL	No	n/a	Yes—layers not specified	n/a	n/a	n/a	[109]
Single	PS1 knock-in	12, 15 and 30 months	Not detected	No	n/a	Not detected	n/a	n/a	n/a	[109]
Single	Human P301S tau	2–5 months	n/a	Yes	n/a	n/a	RNFL, GCL	n/a	No	[110]
Double	APP <sub>swe</sub> /PS1 <sub>M146L</sub>	7.8 months	Virtually absent	Yes	Not detected	GCL, INL	n/a	GCL (less than at 27 months)	GCL (less than at 27 months)	[107]
Double	APP <sub>swe</sub> /PS1 <sub>M146L</sub>	27 months	RNFL, GCL	Yes	Retinal and choroidal	GCL, IPL, INL, OPL, OS, RPE	n/a	GCL, IPL, OPL	GCL	[107]
Double	APP <sub>swe</sub> /PS1 <sub>ΔE9</sub>	10.5 months	RNFL	Yes	Choroidal only	GCL	n/a	GCL, IPL	GCL	[107]
Double	APP <sub>swe</sub> /PS1 <sub>ΔE9</sub>	9 months	GCL, IPL, INL, OPL	No	n/a	IPL, OPL	n/a	n/a	n/a	[106]
Double	APP <sub>swe</sub> /PS1 <sub>ΔE9</sub>	12–21 months	IPL, OPL	IPL, OPL	n/a	n/a	n/a	n/a	No	[108]
Double	APP <sub>swe</sub> /PS1 <sub>ΔE9</sub>	24 months	GCL, INL, ONL	No	n/a	Yes—layers not specified	n/a	n/a	n/a	[109]
Double	APP <sub>swe</sub> /PS1 <sub>ΔE9</sub>	2.5–17 months	GCL, IPL, INL, OPL, OS	RNFL, GCL, IPL, INL, OPL, OS	n/a	n/a	n/a	n/a	n/a	[69]
Triple	APP <sub>swe</sub> /PS1/P301L	18 months	n/a	n/a	n/a	n/a	n/a	n/a	Yes	[45]
Triple	APP <sub>swe</sub> /PS1/P301L	18 months	GCL, OS	GCL, OS	n/a	n/a	GCL, IPL, INL, OPL, ONL, OS	n/a	n/a	[111]

RNFL: retinal nerve fibre layer, GCL: ganglion cell layer, IPL: inner plexiform layer, INL: inner nuclear layer, ONL: outer nuclear layer, OS: photoreceptor outer segments.

in the same study, plaque-like structures were found in the cerebral cortex of the same animals using the same antibody. Also interesting to note is that the differences in the studies cannot be explained by a disparity in age of the animals as Liu et al. mice were aged 14 months as were the animals used by Dutescu et al. suggesting, perhaps, a differential sensitivity of the A $\beta$  antibodies used.

Retinal A $\beta$  deposition has also been found in double and triple transgenic mouse models expressing APP and PS mutations. One study used two different strains of APP/PS mice [112]. In the first strain which contained mutant human APP and PS1 genes (Tg2576  $\times$  Tg1), they found that extracellular A $\beta$  deposition, as determined by immunoreactivity to a monoclonal mouse A $\beta$  antibody, was present predominantly in the nerve fibre layer and ganglion cell layer in animals aged 27 months but not at the younger age of 7.8 months. In the second strain containing the same APP mutant gene but with a different PS1 gene (APP<sub>swe</sub>/PS1 $\Delta$ E9), there was a similar pattern of A $\beta$  immunoreactivity predominantly in the nerve fibre and ganglion cell layer although these animals were at an intermediate age of 10.5 months. This second strain (APP<sub>swe</sub>/PS1 $\Delta$ E9) has been used in two subsequent studies facilitating a comparison of sorts. In one of these studies by Perez and colleagues [113], A $\beta$  plaques, as determined by thioflavin-S and confirmed with immunostaining, were found from 12 months old but predominantly in the inner and outer plexiform layers with far fewer plaques present in the GCL, INL, and ONL. This fits in with the temporal findings of Ning et al.'s study but not with the localisation. Another study utilising the same mouse model is from Dutescu and colleagues [111]. In this study, moderate A $\beta$  deposition was detected in the GCL, IPL, INL and OPL in 9-month-old mice. Overall these results seem rather inconclusive; however, the lack of A $\beta$  plaques found in Ning and Dutescu's work is potentially explained by the fact that they were looking at an earlier time point than the earliest point at which plaques were detected (12 months) in Perez' study.

One study has further characterised that the relatively amyloidogenic form of A $\beta$ , A $\beta$ 42, is deposited in the GCL, INL, and ONL of APP single transgenic and APP/PS1 double transgenic mice [114].

Recent studies using a triple transgenic mouse model expressing APP, PS1, and tau mutations have also demonstrated increased A $\beta$  deposition across the retina, particularly in the GCL and the inner segments of photoreceptor [47, 115].

A particularly exciting finding is that, in double transgenic mice (APP<sub>swe</sub>/PS1 $\Delta$ E9), retinal A $\beta$  plaques can be stained with curcumin and imaged safely in vivo [70]. In the same study, they demonstrated that the retinal plaques detected ex vivo occurred prior to plaques in the brain. This is hugely relevant as it suggests that retinal changes could potentially be used to make a diagnosis of AD, noninvasively, prior to even the current gold standard of postmortem histological analysis.

A $\beta$  has also been detected in the retinal and choroidal vasculature of animal models in keeping with the corollary in the brain; cerebral amyloid angiopathy [110, 116, 117]. In

27-month-old double transgenic mice (Tg2576  $\times$  Tg1), A $\beta$  immunoreactivity was detected in both retinal and choroidal microvasculature which was not present in younger (7.8 months) animals. At an intermediate age (10.5 months) A $\beta$  immunoreactivity was present in the choroidal vasculature only [112]. It should be noted that the intermediate aged animals, although double transgenic for APP and PS1 as with the 7.8- and 27-month old animals, contained different mutations. Another study using Tg2576 single transgenic mice [109] detected A $\beta$  deposition in retinal capillaries of 14-month-old mice. Interestingly, administration of amyloid peptide vaccinations increased this vascular deposition despite decreasing the extracellular plaques which mirrors what occurs in brains of mice models [118] and supports the theory that immunotherapy solubilises A $\beta$  allowing it to drain via the vascular system [119].

**4.1.2. APP Immunoreactivity.** As one would expect APP has been detected in the retina of the same animals that exhibit A $\beta$  deposition.

In single transgenic Tg2576 mice which overexpress APP, Liu et al. [109] detected immunoreaction of APP in the GCL and INL of 14-month-old animals. This was corroborated in a separate study using the same animals of a similar age [111].

In double transgenic mice (Tg2576  $\times$  Tg1), APP was likewise detected in the GCL and INL of 27-month-old animals although was not present in younger, 7.8-month-old, mice. Unlike the Tg2576 single transgenic mice, APP was detected to a small degree in the RPE and photoreceptors [112]. In the same study, a different double transgenic strain (APP<sub>swe</sub>/PS1 $\Delta$ E9) exhibited APP immunoreactivity only in the GCL at an intermediate age of 10.5 months. The same animal model in a different study [111] showed moderate APP staining in the IPL and OPL in 9-month-old animals.

APP immunoreactivity has also been detected in the retina of a double transgenic mouse model containing the Swedish APP mutation and a PS1 knock in, although this study did not clarify in which layers this was confined to [114].

**4.1.3. Tau Protein.** The hyperphosphorylation of the microtubule-associated protein tau and subsequent deposition as neurofibrillary tangles is associated with various neurodegenerative disorders (collectively called tauopathies) such as progressive supranuclear palsy, frontotemporal dementia, and parkinsonism linked to chromosome 17 and AD [120, 121]. Tau inclusions have been observed in the brains of AD transgenic mice [100, 122, 123] and appear to be a feature of the AD retina as well. In single transgenic Tg2576 mice overexpressing APP, hyperphosphorylated tau was detected using the AT8 antibody adjacent to the A $\beta$  deposition from the GCL through to the ONL [109]. A different mouse model that expresses the human P301S tau transgene and develops tau inclusions throughout the central nervous system [124] is used as a model for tauopathies rather than specifically AD. In this transgenic line, hyperphosphorylated tau was found

in the RNFL which progressed to tau inclusions in the GCL with associated deleterious effects on axonal growth [120].

**4.1.4. Neuroinflammation.** Activated microglia and astrocytes are thought to initiate neuroinflammation in AD and have been shown to be upregulated in the brains of mouse models of AD [125, 126]. Microglial activation in the retina has been shown in mouse models of retinal degeneration [127]. It is then relatively unsurprising that significant upregulation of inflammation has been detected in the retinas of AD mouse models.

In Tg2576 single transgenic mice, there was increased activation of astrocytes and microglia in all layers of the retina compared to wild-type controls as detected using cell-specific markers GFAP for astrocytes and IBA1 for microglia [109]. Immunisation with amyloid peptide vaccinations in the same study led to increased neuroinflammation in the retina in accordance with similar findings in the brains of AD mouse models [128].

In double transgenic mice (APP<sub>swe</sub>/PS1 $\Delta$ E9), microglial activation was significantly higher than in age-matched controls as detected using a macrophage marker F4/80 [113]. The same study used GFAP to look for astrocytic activation and found that there was no measurable upregulation.

In the same double transgenic model aged 10.5 months, another study found that monocyte chemoattractant protein (MCP) 1, a relatively nonspecific marker of inflammation was increased in the GCL (the same area as A $\beta$  deposition was occurring) compared with wild-type controls although F4/80 immunoreactivity was not significantly different [112]. A different double transgenic model (Tg2576  $\times$  Tg1) in the same study found that, at a younger age, F4/80 and MCP-1 immunoreactivity was significantly less than at a higher age of 27 months leading them to conclude that this was due to progression of AD and that the MCP-1 but not F4/80 immunoreactivity in the intermediate aged mice represented a relatively early stage of inflammation prior to microglial activation. While this may well be true, the lack of a wild-type control at the young and old ages makes it hard to be sure that this is not merely an ageing effect independent of AD.

Another finding that suggests an important role of neuroinflammation in the propagation of AD and indeed other neurodegenerative disorders is a consistent downregulation of complement factor H (CFH) in AD brain [129]. CFH is a cofactor that acts to suppress the alternative complement pathway; hence, low levels of CFH have a proinflammatory effect. One paper evaluated the presence of CFH and A $\beta$ 40 and A $\beta$ 42 peptides in the brains and retinas of several different transgenic AD mouse models (Tg2576, PSAPP, 3  $\times$  Tg-AD, and 5  $\times$  FAD) and found that there was a consistent inverse correlation between levels of A $\beta$  and CFH in the retinas of these transgenics [130] suggesting that an environment promoting complement activation is a feature of AD retinas. Interestingly, CFH has also been implicated in the pathogenesis of AMD [131], another neurodegenerative disease affecting the retina suggesting, perhaps, a similar contribution of neuroinflammation to these diseases.

Research into AMD has suggested a link between CFH and zinc. Zinc has been shown to cause aggregation of CFH monomers [132] which, combined with the high levels of CFH and zinc [133] that are found in the sub-RPE deposits (drusen) that characterise this disease, suggest a critical role for zinc analogous to the one it is postulated to play in AD.

Unfortunately, to the best of our knowledge, there is no research that has looked at levels of zinc in the retina of AD animal models.

**4.1.5. Neuronal Cell Loss.** In common with other neurodegenerative diseases, cell death and loss of neurons is an end stage of AD.

In double transgenic mice (Tg2576  $\times$  Tg1), a significant increase in apoptosing cells in the GCL of 27-month-old animals compared with 7.8 month old animals was detected using terminal deoxynucleotidyl transferase mediated dUTP nick end labeling assay (TUNEL) [112]. The same study also found an increase in TUNEL-positive cells in the GCL of a different double transgenic model (APP<sub>swe</sub>/PS1 $\Delta$ E9) compared with age-matched controls.

In single transgenic Tg2576 mice, using retinal thickness as a measure of neuronal loss, a reduced thickness was detected compared with wild-type controls [109]. In addition, administration of amyloid peptide vaccinations attenuated the reduction of retinal thickness in conjunction with a reduction of A $\beta$  deposition in these animals.

Using TUNEL to look at NMDA-induced apoptosis in APP and PS1 single transgenic mice and APP/PS1 double transgenic mice has yielded potential insight into how A $\beta$  may cause retinal degeneration [114]. In this study, APP and APP/PS1 transgenic mice displayed fewer TUNEL-positive cells in the GCL following injection of NMDA than wild-type controls suggesting that deposition of A $\beta$  may prevent activation of NMDA-receptor pathways and mediate retinal dysfunction in AD in this way. In the same study, however, there was no detected difference in RGC number or INL thickness (obviously a relatively crude measure of neuronal loss) between the APP overexpressing single transgenic mice, APP/PS1 double transgenic, and PS1 knockin mice and their wild-type controls. This is clearly at odds with other studies and may represent a difference in the strains used as well as less sensitive methods of counting cells.

A relatively recent development now allows direct visualisation of apoptosing ganglion cells in the retina. Using a fluorophore labelled annexin V protein as a marker of apoptosis and confocal laser scanning ophthalmoscopy to detect the fluorescence, it is possible to image single apoptosing ganglion cells in real time and in vivo [44, 46]. This technique has been refined and used to visualise apoptosing (labelled with annexin V) and necrosing (labelled with propidium iodide (PI)) cells in a triple transgenic mouse model of AD [47]. In this study, the triple transgenic mice displayed increased RGC apoptosis and decreased RGC necrosis compared with wild-type controls.

**4.2. Other Ocular Changes.** For obvious and very sensible reasons, the retina has been the target of most of the research

looking at AD in the eye. It has though been established that the lenses of AD patients, as mentioned earlier, contain A $\beta$  aggregates that colocalise with a specific type (equatorial supranuclear) of cataract [61]. This appears to be similarly manifested in AD mouse models with the epithelial cells of the corneas and lenses of single transgenic Tg2576 mice and double transgenic APP/PS1 mice, being immunopositive for APP and A $\beta$  [111].

## 5. Conclusion

The idea of using the retina as a means of diagnosing or measuring progression of AD or any other neurodegenerative disease is an inherently attractive one for the reasons outlined above, and the studies discussed here provide much to be optimistic about. Perhaps one of the main advantages of using the retina is the ability to noninvasively look directly at the nervous system. Much of the evidence discussed above shows that changes in the retina occur later than in the brain. The single transgenic Tg2576 mouse model has been shown to develop A $\beta$  plaques in the brain at 9 months [86], while similar changes occur in the retina at 14 months [109, 111]. There is a similar pattern when looking at double transgenic mouse models with the Tg2576  $\times$  Tg1 model showing increased levels of A $\beta$ 40 and A $\beta$ 42 in the brain by 3-4 months [99] while not being raised in the retina of 7.8-month-old animals [112].

However, a recent study looking at double transgenic mice has shown very clearly that A $\beta$  plaques appear earlier in the retina than in the brain by examining the same animals over time [70] and, further, that they can be imaged noninvasively at this early stage. This finding raises the profile of the retina as a potential source of an earlier diagnosis in AD although it remains to be seen whether this finding is replicated in other studies and in human subjects. As discussed earlier, the role of zinc in the formation of A $\beta$  plaques appears to be significant and the fact that the retina is a particularly zinc-rich tissue [134] bodes well for any plaque pathology being detectable relatively early in the disease.

The rationale for investigating the retina is that, as an extension of the CNS, it is reasonable to expect to find similar changes as occur in the brain. A side effect of this research, however, has been the finding that A $\beta$  deposition occurs in the lenses of AD subjects [61] and has been found in lenses and corneas of single and double transgenic animal models [111]. A $\beta$  deposition and hyperphosphorylated tau have also been detected in the lenses and corneas of triple transgenic mice [81] raising the slightly unexpected but equally welcome possibility that an ocular biomarker for AD may exist that is not connected with the CNS.

Although great progress has been made in this area, there remain significant questions. Firstly, A $\beta$  plaques have only been detected in human AD subjects in one study [70], and it is this same study that provides the only evidence that retinal pathology precedes brain pathology; both findings that need to be corroborated. Secondly, there appears to be significant crossover of AD with other causes of neurodegeneration. Glaucoma, for example, is a neurodegenerative disease that

results in loss of RGCs and manifests with RNFL thinning and visual field defects (i.e., similar findings as those described for AD patients), that have been reported as having a higher incidence in AD [56]. It is possible that the changes thus far reported in the eyes of AD patients and animal models are not as specific for AD as we might hope.

Thirdly, putting aside the question as to whether changes in the eye precede those of the brain, it is suggested that cognitive deficits of AD may come before detectable amyloid pathology in the brain [99] meaning that a holy grail of detecting AD before its symptoms manifest (implying significant loss of neurons) by detecting amyloid plaques may not be possible.

Nevertheless, as an absolute minimum, the ability to image the retina (and rest of the eye) noninvasively and relatively cheaply and quickly cannot but massively aid in assessing possible treatment effects of anti-AD, therapies as well as improve our knowledge of the underlying mechanisms of this and other forms of neurodegeneration. In common with AD there is much evidence linking zinc dyshomeostasis with the onset of AMD, the leading cause of blindness in the developed world, with large amounts of zinc found in drusen [133]. An apparent contradiction is that zinc supplements (presumably in their antioxidant role) have been shown to be beneficial in the nonneovascular type of AMD (so called dry AMD) [135]. This is putatively explained in a review by Nan et al. [136] by the fact that, as mentioned above, zinc causes aggregation of CFH. The high concentration of zinc found in drusen leads to a localised aggregation of CFH causing the sustained inflammatory response necessary for initiation of the disease. Later in the disease, the tissue surrounding the zinc-rich drusen is relatively zinc depleted and hence supplementation is beneficial. This is a typical example of the commonalities between different neurodegenerative diseases and highlights how research into one area is likely to benefit in others.

Overall, the research looking at manifestations of AD in the eyes of animal models is notable by its paucity and it is difficult at this early stage to draw any firm conclusions other than that this is an extremely promising area of investigation and certainly warrants further research.

## References

- [1] R. Brookmeyer, E. Johnson, K. Ziegler-Graham, and H. M. Arrighi, "Forecasting the global burden of Alzheimer's disease," *Alzheimer's and Dementia*, vol. 3, no. 3, pp. 186–191, 2007.
- [2] H. Förstl and A. Kurz, "Clinical features of Alzheimer's disease," *European Archives of Psychiatry and Clinical Neuroscience*, vol. 249, no. 6, pp. 288–290, 1999.
- [3] M. J. Rowan, I. Klyubin, Q. Wang, N. W. Hu, and R. Anwyl, "Synaptic memory mechanisms: Alzheimer's disease amyloid  $\beta$ -peptide-induced dysfunction," *Biochemical Society Transactions*, vol. 35, no. 5, pp. 1219–1223, 2007.
- [4] G. Sorrentino and V. Bonavita, "Neurodegeneration and Alzheimer's disease: the lesson from tauopathies," *Neurological Sciences*, vol. 28, no. 2, pp. 63–71, 2007.
- [5] "Consensus recommendations for the postmortem diagnosis of Alzheimer disease from the National Institute on Aging

- and the Reagan Institute Working Group on diagnostic criteria for the neuropathological assessment of Alzheimer disease," *Neurobiology of Aging*, vol. 18, supplement 4, pp. S1–S2, 1997.
- [6] M. I. Khairallah and L. A. A. Kassem, "Alzheimer's disease: current status of etiopathogenesis and therapeutic strategies," *Pakistan Journal of Biological Sciences*, vol. 14, no. 4, pp. 257–272, 2011.
  - [7] D. A. Butterfield, S. Griffin, G. Munch, and G. M. Pasinetti, "Amyloid  $\beta$ -peptide and amyloid pathology are central to the oxidative stress and inflammatory cascades under which Alzheimer's disease brain exists," *Journal of Alzheimer's Disease*, vol. 4, no. 3, pp. 193–201, 2002.
  - [8] A. Y. Abramov, L. Canevari, and M. R. Duchon, " $\beta$ -amyloid peptides induce mitochondrial dysfunction and oxidative stress in astrocytes and death of neurons through activation of NADPH oxidase," *Journal of Neuroscience*, vol. 24, no. 2, pp. 565–575, 2004.
  - [9] P. A. Adlard and A. I. Bush, "Metals and Alzheimer's disease," *Journal of Alzheimer's Disease*, vol. 10, no. 2-3, pp. 145–163, 2006.
  - [10] N.-W. Hu, T. Ondrejcek, and M. J. Rowan, "Glutamate receptors in preclinical research on Alzheimer's disease: update on recent advances," *Pharmacology Biochemistry and Behavior*, vol. 100, no. 4, pp. 855–862, 2012.
  - [11] H. Akiyama, S. Barger, S. Barnum et al., "Inflammation and Alzheimer's disease," *Neurobiology of Aging*, vol. 21, no. 3, pp. 383–421, 2000.
  - [12] P. T. Francis, A. M. Palmer, M. Snape, and G. K. Wilcock, "The cholinergic hypothesis of Alzheimer's disease: a review of progress," *Journal of Neurology, Neurosurgery & Psychiatry*, vol. 66, no. 2, pp. 137–147, 1999.
  - [13] G. G. Glenner and C. W. Wong, "Alzheimer's disease: initial report of the purification and characterization of a novel cerebrovascular amyloid protein," *Biochemical and Biophysical Research Communications*, vol. 120, no. 3, pp. 885–890, 1984.
  - [14] G. Thinakaran and E. H. Koo, "Amyloid precursor protein trafficking, processing, and function," *Journal of Biological Chemistry*, vol. 283, no. 44, pp. 29615–29619, 2008.
  - [15] R. Vassar, B. D. Bennett, S. Babu-Khan et al., "Beta-secretase cleavage of Alzheimer's amyloid precursor protein by the transmembrane aspartic protease BACE," *Science*, vol. 286, no. 5440, pp. 735–741, 1999.
  - [16] P. Tiraboschi, L. A. Hansen, L. J. Thal, and J. Corey-Bloom, "The importance of neuritic plaques and tangles to the development and evolution of AD," *Neurology*, vol. 62, no. 11, pp. 1984–1989, 2004.
  - [17] I. Grundke-Iqbal, K. Iqbal, Y. C. Tung, M. Quinlan, H. M. Wisniewski, and L. I. Binder, "Abnormal phosphorylation of the microtubule-associated protein tau ( $\tau$ ) in Alzheimer cytoskeletal pathology," *Proceedings of the National Academy of Sciences of the United States of America*, vol. 83, no. 13, pp. 4913–4917, 1986.
  - [18] W. H. Stoothoff and G. V. W. Johnson, "Tau phosphorylation: physiological and pathological consequences," *Biochimica et Biophysica Acta*, vol. 1739, no. 2-3, pp. 280–297, 2005.
  - [19] X. Zhu, H.-G. Lee, G. Casadesus et al., "Oxidative imbalance in Alzheimer's disease," *Molecular Neurobiology*, vol. 31, no. 1–3, pp. 205–217, 2005.
  - [20] A. I. Bush, W. H. Pettingell, G. Multhaup et al., "Rapid induction of Alzheimer  $A\beta$  amyloid formation by zinc," *Science*, vol. 265, no. 5177, pp. 1464–1467, 1994.
  - [21] A. I. Bush, W. H. Pettingell, M. D. Paradis, and R. E. Tanzi, "Modulation of  $A\beta$  adhesiveness and secretase site cleavage by zinc," *Journal of Biological Chemistry*, vol. 269, no. 16, pp. 12152–12158, 1994.
  - [22] F. S. Esch, P. S. Keim, E. C. Beattie et al., "Cleavage of amyloid  $\beta$  peptide during constitutive processing of its precursor," *Science*, vol. 248, no. 4959, pp. 1122–1124, 1990.
  - [23] M. Stoltenberg, M. Bruhn, C. Søndergaard et al., "Immersion autometallographic tracing of zinc ions in Alzheimer beta-amyloid plaques," *Histochemistry and Cell Biology*, vol. 123, no. 6, pp. 605–611, 2005.
  - [24] L. M. Miller, Q. Wang, T. P. Telivala, R. J. Smith, A. Lanzirotti, and J. Miklossy, "Synchrotron-based infrared and X-ray imaging shows focalized accumulation of Cu and Zn co-localized with beta-amyloid deposits in Alzheimer's disease," *Journal of Structural Biology*, vol. 155, no. 1, pp. 30–37, 2006.
  - [25] J. Y. Lee, T. B. Cole, R. D. Palmiter, S. W. Suh, and J. Y. Koh, "Contribution by synaptic zinc to the gender-disparate plaque formation in human Swedish mutant APP transgenic mice," *Proceedings of the National Academy of Sciences of the United States of America*, vol. 99, no. 11, pp. 7705–7710, 2002.
  - [26] C. J. Frederickson and G. Danscher, "Zinc-containing neurons in hippocampus and related CNS structures," *Progress in Brain Research*, vol. 83, pp. 71–84, 1990.
  - [27] G. Danscher, K. B. Jensen, C. J. Frederickson et al., "Increased amount of zinc in the hippocampus and amygdala of Alzheimer's diseased brains: a proton-induced X-ray emission spectroscopic analysis of cryostat sections from autopsy material," *Journal of Neuroscience Methods*, vol. 76, no. 1, pp. 53–59, 1997.
  - [28] K. J. Barnham and A. I. Bush, "Metals in Alzheimer's and Parkinson's Diseases," *Current Opinion in Chemical Biology*, vol. 12, no. 2, pp. 222–228, 2008.
  - [29] D. L. Price, R. E. Tanzi, D. R. Borchelt, and S. S. Sisodia, "Alzheimer's disease: genetic studies and transgenic models," *Annual Review of Genetics*, vol. 32, pp. 461–493, 1998.
  - [30] A. Goate, M. C. Chartier-Harlin, M. Mullan et al., "Segregation of a missense mutation in the amyloid precursor protein gene with familial Alzheimer's disease," *Nature*, vol. 349, no. 6311, pp. 704–706, 1991.
  - [31] T. L. Spires and B. T. Hyman, "Transgenic models of Alzheimer's disease: learning from animals," *NeuroRx*, vol. 2, no. 3, pp. 423–437, 2005.
  - [32] R. Sherrington, E. I. Rogaev, Y. Liang et al., "Cloning of a gene bearing missense mutations in early-onset familial Alzheimer's disease," *Nature*, vol. 375, no. 6534, pp. 754–760, 1995.
  - [33] P. St George-Hyslop, J. Haines, E. Rogaev et al., "Genetic evidence for a novel familial Alzheimer's disease locus on chromosome 14," *Nature Genetics*, vol. 2, no. 4, pp. 330–334, 1992.
  - [34] E. Levy-Lahad, E. M. Wijsman, E. Nemens et al., "A familial Alzheimer's disease locus on chromosome 1," *Science*, vol. 269, no. 5226, pp. 970–973, 1995.
  - [35] E. I. Rogaev, R. Sherrington, E. A. Rogaeva et al., "Familial Alzheimer's disease in kindreds with missense mutations in a gene on chromosome 1 related to the Alzheimer's disease type 3 gene," *Nature*, vol. 376, no. 6543, pp. 775–778, 1995.
  - [36] L. J. Thal, K. Kantarci, E. M. Reiman et al., "The role of biomarkers in clinical trials for Alzheimer disease," *Alzheimer Disease & Associated Disorders*, vol. 20, no. 1, pp. 6–15, 2006.
  - [37] C. Davatzikos, S. M. Resnick, X. Wu, P. Parmpi, and C. M. Clark, "Individual patient diagnosis of AD and FTD via high-dimensional pattern classification of MRI," *NeuroImage*, vol. 41, no. 4, pp. 1220–1227, 2008.

- [38] T. Sunderland, G. Linker, N. Mirza et al., "Decreased  $\beta$ -amyloid1-42 and increased tau levels in cerebrospinal fluid of patients with Alzheimer disease," *Journal of the American Medical Association*, vol. 289, no. 16, pp. 2094–2103, 2003.
- [39] K. Ishiguro, H. Ohno, H. Arai et al., "Phosphorylated tau in human cerebrospinal fluid is a diagnostic marker for Alzheimer's disease," *Neuroscience Letters*, vol. 270, no. 2, pp. 91–94, 1999.
- [40] D. Galasko, L. Chang, R. Motter et al., "High cerebrospinal fluid tau and low amyloid beta42 levels in the clinical diagnosis of Alzheimer disease and relation to apolipoprotein E genotype," *Archives of Neurology*, vol. 55, no. 7, pp. 937–945, 1998.
- [41] R. Motter, C. Vigo-Pelfrey, D. Kholodenko et al., "Reduction of beta-amyloid peptide42 in the cerebrospinal fluid of patients with Alzheimer's disease," *Annals of Neurology*, vol. 38, no. 4, pp. 643–648, 1995.
- [42] P. Vemuri and C. R. Jack, "Role of structural MRI in Alzheimer's disease," *Alzheimer's Research and Therapy*, vol. 2, no. 4, article no. 23, 2010.
- [43] D. Heister, J. B. Brewer, S. Magda, K. Blennow, and L. K. McEvoy, "Predicting MCI outcome with clinically available MRI and CSF biomarkers," *Neurology*, vol. 77, no. 17, pp. 1619–1628, 2011.
- [44] M. F. Cordeiro, L. Guo, V. Luong et al., "Real-time imaging of single nerve cell apoptosis in retinal neurodegeneration," *Proceedings of the National Academy of Sciences of the United States of America*, vol. 101, no. 36, pp. 13352–13356, 2004.
- [45] L. Guo, T. E. Salt, V. Luong et al., "Targeting amyloid- $\beta$  in glaucoma treatment," *Proceedings of the National Academy of Sciences of the United States of America*, vol. 104, no. 33, pp. 13444–13449, 2007.
- [46] L. Guo and M. F. Cordeiro, "Assessment of neuroprotection in the retina with DARC," *Progress in Brain Research*, vol. 173, pp. 437–450, 2008.
- [47] M. F. Cordeiro, L. Guo, K. M. Coxon et al., "Imaging multiple phases of neurodegeneration: a novel approach to assessing cell death in vivo," *Cell Death and Disease*, vol. 1, no. 1, article no. e3, 2010.
- [48] G. Leuba and K. Saini, "Pathology of subcortical visual centres in relation to cortical degeneration in Alzheimer's disease. Neuropathol," *Applied Neurobiology*, vol. 21, no. 5, pp. 410–422, 1995.
- [49] A. C. McKee, R. Au, H. J. Cabral et al., "Visual association pathology in preclinical Alzheimer disease," *Journal of Neuropathology & Experimental Neurology*, vol. 65, no. 6, pp. 621–630, 2006.
- [50] V. Lakshminarayanan, J. Lagrave, M. L. Kean, M. Dick, and R. Shankle, "Vision in dementia: contrast effects," *Neurological Research*, vol. 18, no. 1, pp. 9–15, 1996.
- [51] R. F. Uhlmann, E. B. Larson, T. D. Koepsell, T. S. Rees, and L. G. Duckert, "Visual impairment and cognitive dysfunction in Alzheimer's disease," *Journal of General Internal Medicine*, vol. 6, no. 2, pp. 126–132, 1991.
- [52] C. J. Bassi, K. Solomon, and D. Young, "Vision in aging and dementia," *Optometry and Vision Science*, vol. 70, no. 10, pp. 809–813, 1993.
- [53] J. T. Hutton, J. L. Morris, J. W. Elias, and J. N. Poston, "Contrast sensitivity dysfunction in Alzheimer's disease," *Neurology*, vol. 43, no. 11, pp. 2328–2330, 1993.
- [54] M. F. Mendez, R. L. Tomsak, and B. Remler, "Disorders of the visual system in Alzheimer's disease," *Journal of Clinical Neuro-Ophthalmology*, vol. 10, no. 1, pp. 62–69, 1990.
- [55] M. Pache, C. H. W. Smeets, P. F. Gasio et al., "Colour vision deficiencies in Alzheimer's disease," *Age and Ageing*, vol. 32, no. 4, pp. 422–426, 2003.
- [56] D. G. Cogan, "Alzheimer syndromes," *American Journal of Ophthalmology*, vol. 104, no. 2, pp. 183–184, 1987.
- [57] G. L. Trick, L. R. Trick, P. Morris, and M. Wolf, "Visual field loss in senile dementia of the Alzheimer's type," *Neurology*, vol. 45, no. 1, pp. 68–74, 1995.
- [58] K. W. Whittaker, M. A. Burdon, and P. Shah, "Visual field loss and Alzheimer's disease," *Eye*, vol. 16, no. 2, pp. 206–208, 2002.
- [59] E. Gómez-Tortosa, A. del Barrio, and I. Jiménez-Alfaro, "Pupil response to tropicamide in Alzheimer's disease and other neurodegenerative disorders," *Acta Neurologica Scandinavica*, vol. 94, no. 2, pp. 104–109, 1996.
- [60] L. F. M. Scinto, K. R. Daffner, D. Dressler et al., "A potential noninvasive neurobiological test for Alzheimer's disease," *Science*, vol. 266, no. 5187, pp. 1051–1054, 1994.
- [61] L. E. Goldstein, J. A. Muffat, R. A. Cherny et al., "Cytosolic  $\beta$ -amyloid deposition and supranuclear cataracts in lenses from people with Alzheimer's disease," *Lancet*, vol. 361, no. 9365, pp. 1258–1265, 2003.
- [62] C. Paquet, M. Boissonnot, F. Roger, P. Dighiero, R. Gil, and J. Hugon, "Abnormal retinal thickness in patients with mild cognitive impairment and Alzheimer's disease," *Neuroscience Letters*, vol. 420, no. 2, pp. 97–99, 2007.
- [63] P. K. Iseri, O. Altınış, T. Tokay, and N. Yüksel, "Relationship between cognitive impairment and retinal morphological and visual functional abnormalities in Alzheimer disease," *Journal of Neuro-Ophthalmology*, vol. 26, no. 1, pp. 18–24, 2006.
- [64] V. Parisi, "Correlation between morphological and functional retinal impairment in patients affected by ocular hypertension, glaucoma, demyelinating optic neuritis and Alzheimer's disease," *Seminars in Ophthalmology*, vol. 18, no. 2, pp. 50–57, 2003.
- [65] F. Berisha, G. T. Feke, C. L. Trempe, J. W. McMeel, and C. L. Schepens, "Retinal abnormalities in early Alzheimer's disease," *Investigative Ophthalmology & Visual Science*, vol. 48, no. 5, pp. 2285–2289, 2007.
- [66] B. Katz, S. Rimmer, V. Iragui, and R. Katzman, "Abnormal pattern electroretinogram in Alzheimer's disease: evidence for retinal ganglion cell degeneration?" *Annals of Neurology*, vol. 26, no. 2, pp. 221–225, 1989.
- [67] G. L. Trick, M. C. Barris, and M. Bickler-Bluth, "Abnormal pattern electroretinograms in patients with senile dementia of the Alzheimer type," *Annals of Neurology*, vol. 26, no. 2, pp. 226–231, 1989.
- [68] J. Partanen, P. Hartikainen, M. Kononen, V. Jousmaki, H. Soininen, and P. Riekkinen, "Prolonged latencies of pattern reversal visual evoked early potentials in Alzheimer disease," *Alzheimer Disease and Associated Disorders*, vol. 8, no. 4, pp. 250–258, 1994.
- [69] V. Parisi, R. Restuccia, F. Fattapposta, C. Mina, M. G. Bucci, and F. Pierelli, "Morphological and functional retinal impairment in Alzheimer's disease patients," *Clinical Neurophysiology*, vol. 112, no. 10, pp. 1860–1867, 2001.
- [70] M. Koronyo-Hamaoui, Y. Koronyo, A. V. Ljubimov et al., "Identification of amyloid plaques in retinas from Alzheimer's patients and noninvasive in vivo optical imaging of retinal plaques in a mouse model," *NeuroImage*, vol. 54, no. 1, pp. S204–S217, 2011.

- [71] D. G. Cogan, "Visual disturbances with focal progressive dementing disease," *American Journal of Ophthalmology*, vol. 100, no. 1, pp. 68–72, 1985.
- [72] A. Cronin-Golomb, S. Corkin, J. F. Rizzo, J. Cohen, J. H. Growdon, and K. S. Banks, "Visual dysfunction in Alzheimer's disease: relation to normal aging," *Annals of Neurology*, vol. 29, no. 1, pp. 41–52, 1991.
- [73] G. C. Gilmore, H. E. Wenk, L. A. Naylor, and E. Koss, "Motion perception and Alzheimer's disease," *Journals of Gerontology*, vol. 49, no. 2, pp. P52–P57, 1994.
- [74] R. Mielke, L. Kessler, G. Fink, K. Herholz, and W. D. Heiss, "Dysfunction of visual cortex contributes to disturbed processing of visual information in Alzheimer's disease," *International Journal of Neuroscience*, vol. 82, no. 1–2, pp. 1–9, 1995.
- [75] D. R. Hinton, A. A. Sadun, J. C. Blanks, and C. A. Miller, "Optic-nerve degeneration in Alzheimer's disease," *New England Journal of Medicine*, vol. 315, no. 8, pp. 485–487, 1986.
- [76] A. A. Sadun and C. J. Bassi, "Optic nerve damage in Alzheimer's disease," *Ophthalmology*, vol. 97, no. 1, pp. 9–17, 1990.
- [77] J. C. Blanks, D. R. Hinton, A. A. Sadun, and C. A. Miller, "Retinal ganglion cell degeneration in Alzheimer's disease," *Brain Research*, vol. 501, no. 2, pp. 364–372, 1989.
- [78] H. V. Danesh-Meyer, H. Birch, J. Y. F. Ku, S. Carroll, and G. Gamble, "Reduction of optic nerve fibers in patients with Alzheimer disease identified by laser imaging," *Neurology*, vol. 67, no. 10, pp. 1852–1854, 2006.
- [79] A. Ruitenbergh, T. Den Heijer, S. L. M. Bakker et al., "Cerebral hypoperfusion and clinical onset of dementia: the Rotterdam Study," *Annals of Neurology*, vol. 57, no. 6, pp. 789–794, 2005.
- [80] K. U. Löffler, D. P. Edward, and M. O. Tso, "Immunoreactivity against tau, amyloid precursor protein, and beta-amyloid in the human retina," *Investigative Ophthalmology & Visual Science*, vol. 36, no. 1, pp. 24–31, 1995.
- [81] L. Guo, J. Duggan, and M. F. Cordeiro, "Alzheimer's disease and retinal neurodegeneration," *Current Alzheimer Research*, vol. 7, no. 1, pp. 3–14, 2010.
- [82] J. A. Moncaster, R. Pineda, R. D. Moir et al., "Alzheimer's disease amyloid- $\beta$  links lens and brain pathology in down syndrome," *PLoS One*, vol. 5, no. 5, Article ID e10659, 2010.
- [83] R. E. Tanzi and L. Bertram, "New frontiers in Alzheimer's disease genetics," *Neuron*, vol. 32, no. 2, pp. 181–184, 2001.
- [84] P. H. St George-Hyslop, "Genetic factors in the genesis of Alzheimer's disease," *Annals of the New York Academy of Sciences*, vol. 924, pp. 1–7, 2000.
- [85] D. Games, D. Adams, R. Alessandrini et al., "Alzheimer-type neuropathology in transgenic mice overexpressing V717F  $\beta$ -amyloid precursor protein," *Nature*, vol. 373, no. 6514, pp. 523–527, 1995.
- [86] K. Hsiao, P. Chapman, S. Nilsen et al., "Correlative memory deficits, A $\beta$  elevation, and amyloid plaques in transgenic mice," *Science*, vol. 274, no. 5284, pp. 99–102, 1996.
- [87] A. Codita, B. Winblad, and A. H. Mohammed, "Of mice and men: more neurobiology in dementia," *Current Opinion in Psychiatry*, vol. 19, no. 6, pp. 555–563, 2006.
- [88] D. Games, M. Buttini, D. Kobayashi, D. Schenk, and P. Seubert, "Mice as models: transgenic approaches and Alzheimer's disease," *Journal of Alzheimer's Disease*, vol. 9, no. 3, pp. 133–149, 2006.
- [89] E. McGowan, J. Eriksen, and M. Hutton, "A decade of modeling Alzheimer's disease in transgenic mice," *Trends in Genetics*, vol. 22, no. 5, pp. 281–289, 2006.
- [90] J. F. Reilly, D. Games, R. E. Rydel et al., "Amyloid deposition in the hippocampus and entorhinal cortex: quantitative analysis of a transgenic mouse model," *Proceedings of the National Academy of Sciences of the United States of America*, vol. 100, no. 8, pp. 4837–4842, 2003.
- [91] G. A. Elder, M. A. Gama Sosa, and R. De Gasperi, "Transgenic mouse models of Alzheimer's disease," *Mount Sinai Journal of Medicine*, vol. 77, no. 1, pp. 69–81, 2010.
- [92] N. Sawamura, M. Morishima-Kawashima, H. Waki et al., "Mutant presenilin 2 transgenic mice: a large increase in the levels of A $\beta$ 342 is presumably associated with the low density membrane domain that contains decreased levels of glycerophospholipids and sphingomyelin," *Journal of Biological Chemistry*, vol. 275, no. 36, pp. 27901–27908, 2000.
- [93] F. Oyama, N. Sawamura, K. Kobayashi et al., "Mutant presenilin 2 transgenic mouse: effect on an age-dependent increase of amyloid beta-protein 42 in the brain," *Journal of Neurochemistry*, vol. 71, no. 1, pp. 313–322, 1998.
- [94] D. S. Yang, J. McLaurin, K. Qin, D. Westaway, and P. E. Fraser, "Examining the zinc binding site of the amyloid- $\beta$  peptide," *European Journal of Biochemistry*, vol. 267, no. 22, pp. 6692–6698, 2000.
- [95] S. T. Liu, G. Howlett, and C. J. Barrow, "Histidine-13 is a crucial residue in the zinc ion-induced aggregation of the A $\beta$  peptide of Alzheimer's disease," *Biochemistry*, vol. 38, no. 29, pp. 9373–9378, 1999.
- [96] D. R. Borchelt, G. Thinakaran, C. B. Eckman et al., "Familial Alzheimer's disease-linked presenilin I variants elevate A $\beta$ 1–42/1–40 ratio in vitro and in vivo," *Neuron*, vol. 17, no. 5, pp. 1005–1013, 1996.
- [97] D. R. Borchelt, T. Ratovitski, J. Van Lare et al., "Accelerated amyloid deposition in the brains of transgenic mice coexpressing mutant presenilin 1 and amyloid precursor proteins," *Neuron*, vol. 19, no. 4, pp. 939–945, 1997.
- [98] M. A. Chishti, D. S. Yang, C. Janus et al., "Early-onset amyloid deposition and cognitive deficits in transgenic mice expressing a double mutant form of amyloid precursor protein 695," *Journal of Biological Chemistry*, vol. 276, no. 24, pp. 21562–21570, 2001.
- [99] L. Holcomb, M. N. Gordon, E. McGowan et al., "Accelerated Alzheimer-type phenotype in transgenic mice carrying both mutant amyloid precursor protein and presenilin 1 transgenes," *Nature Medicine*, vol. 4, no. 1, pp. 97–100, 1998.
- [100] S. Oddo, A. Caccamo, J. D. Shepherd et al., "Triple-transgenic model of Alzheimer's Disease with plaques and tangles: intracellular A $\beta$  and synaptic dysfunction," *Neuron*, vol. 39, no. 3, pp. 409–421, 2003.
- [101] D. G. Flood, Y.-G. Lin, D. M. Lang et al., "A transgenic rat model of Alzheimer's disease with extracellular Abeta deposition," *Neurobiology of Aging*, vol. 30, no. 7, pp. 1078–1090, 2009.
- [102] V. Echeverria, A. Ducatzenzeiler, L. Alhonen et al., "Rat transgenic models with a phenotype of intracellular A $\beta$  accumulation in hippocampus and cortex," *Journal of Alzheimer's Disease*, vol. 6, no. 3, pp. 209–219, 2004.
- [103] E. M. Lopez, K. F. S. Bell, A. Ribeiro-Da-Silva, and A. C. Cuellar, "Early changes in neurons of the hippocampus and neocortex in transgenic rats expressing intracellular human a- $\beta$ ," *Journal of Alzheimer's Disease*, vol. 6, no. 4, pp. 421–431, 2004.
- [104] C. Duyckaerts, M. C. Potier, and B. Delatour, "Alzheimer disease models and human neuropathology: similarities and differences," *Acta Neuropathologica*, vol. 115, no. 1, pp. 5–38, 2008.

- [105] D. R. Rosen, L. Martin-Morris, L. Luo, and K. White, "A *Drosophila* gene encoding a protein resembling the human  $\beta$ -amyloid protein precursor," *Proceedings of the National Academy of Sciences of the United States of America*, vol. 86, no. 7, pp. 2478–2482, 1989.
- [106] C. S. Hong and E. H. Koo, "Isolation and characterization of *Drosophila* presenilin homolog," *NeuroReport*, vol. 8, no. 3, pp. 665–668, 1997.
- [107] I. Daigle and C. Li, "apl-1, a *Caenorhabditis elegans* gene encoding a protein related to the human  $\beta$ -amyloid protein precursor," *Proceedings of the National Academy of Sciences of the United States of America*, vol. 90, no. 24, pp. 12045–12049, 1993.
- [108] X. Li and I. Greenwald, "HOP-1, a *Caenorhabditis elegans* presenilin, appears to be functionally redundant with SEL-12 presenilin and to facilitate LIN-12 and GLP-1 signaling," *Proceedings of the National Academy of Sciences of the United States of America*, vol. 94, no. 22, pp. 12204–12209, 1997.
- [109] B. Liu, S. Rasool, Z. Yang et al., "Amyloid-peptide vaccinations reduce beta-amyloid plaques but exacerbate vascular deposition and inflammation in the retina of Alzheimer's transgenic mice," *The American Journal of Pathology*, vol. 175, no. 5, pp. 2099–2110, 2009.
- [110] R. J. Castellani, M. A. Smith, G. Perry, and R. P. Friedland, "Cerebral amyloid angiopathy: major contributor or decorative response to Alzheimer's disease pathogenesis," *Neurobiology of Aging*, vol. 25, no. 5, pp. 599–602, 2004.
- [111] R. M. Dutescu, Q. X. Li, J. Crowston, C. L. Masters, P. N. Baird, and J. G. Culvenor, "Amyloid precursor protein processing and retinal pathology in mouse models of Alzheimer's disease," *Graefes's Archive for Clinical and Experimental Ophthalmology*, vol. 247, no. 9, pp. 1213–1221, 2009.
- [112] A. Ning, J. Cui, E. To, K. H. Ashe, and J. Matsubara, "Amyloid-beta deposits lead to retinal degeneration in a mouse model of Alzheimer disease," *Investigative Ophthalmology & Visual Science*, vol. 49, no. 11, pp. 5136–5143, 2008.
- [113] S. E. Perez, S. Lumayag, B. Kovacs, E. J. Mufson, and S. Xu, "Beta-amyloid deposition and functional impairment in the retina of the APPsw/PS1DeltaE9 transgenic mouse model of Alzheimer's disease," *Investigative Ophthalmology & Visual Science*, vol. 50, no. 2, pp. 793–800, 2009.
- [114] M. Shimazawa, Y. Inokuchi, T. Okuno et al., "Reduced retinal function in amyloid precursor protein-over-expressing transgenic mice via attenuating glutamate-N-methyl-d-aspartate receptor signaling," *Journal of Neurochemistry*, vol. 107, no. 1, pp. 279–290, 2008.
- [115] L. Guo, S. Nizari, E. M. Normando, S. Sensi, and M. F. Cordeiro, *Amyloid- $\beta$  and Tau Pathology in the Retina of a Triple-Transgenic Model of Alzheimer's Disease (3xTg-AD)*, ARVO, Fort Lauderdale, Fla, USA, 2010.
- [116] H. M. Wisniewski, A. W. Vorbrodtt, and J. Wegiel, "Amyloid angiopathy and blood-brain barrier changes in Alzheimer's disease," *Annals of the New York Academy of Sciences*, vol. 826, pp. 161–172, 1997.
- [117] S. X. Zhang-Nunes, M. L. C. Maat-Schieman, S. G. van Duinen, R. A. C. Roos, M. P. Frosch, and S. M. Greenberg, "The cerebral beta-amyloid angiopathies: hereditary and sporadic," *Brain Pathology*, vol. 16, no. 1, pp. 30–39, 2006.
- [118] D. M. Wilcock, P. T. Jantzen, Q. Li, D. Morgan, and M. N. Gordon, "Amyloid- $\beta$  vaccination, but not nitro-nonsteroidal anti-inflammatory drug treatment, increases vascular amyloid and microhemorrhage while both reduce parenchymal amyloid," *Neuroscience*, vol. 144, no. 3, pp. 950–960, 2007.
- [119] D. Boche, E. Zotova, R. O. Weller et al., "Consequence of Abeta immunization on the vasculature of human Alzheimer's disease brain," *Brain*, vol. 131, pp. 3299–3310, 2008.
- [120] L. Gasparini, B. Terni, and M. G. Spillantini, "Frontotemporal dementia with tau pathology," *Neurodegenerative Diseases*, vol. 4, no. 2-3, pp. 236–253, 2007.
- [121] C. Conrad, A. Andreadis, J. Q. Trojanowski et al., "Genetic evidence for the involvement of tau in progressive supranuclear palsy," *Annals of Neurology*, vol. 41, no. 2, pp. 277–281, 1997.
- [122] C. Otth, I. I. Concha, T. Arendt et al., "AbetaPP induces cdk5-dependent tau hyperphosphorylation in transgenic mice Tg2576," *Journal of Alzheimer's Disease*, vol. 4, no. 5, pp. 417–430, 2002.
- [123] Y. Tomidokoro, Y. Harigaya, E. Matsubara et al., "Brain Abeta amyloidosis in APPsw mice induces accumulation of presenilin-1 and tau," *The Journal of Pathology*, vol. 194, no. 4, pp. 500–506, 2001.
- [124] B. Allen, E. Ingram, M. Takao et al., "Abundant tau filaments and nonapoptotic neurodegeneration in transgenic mice expressing human P301s tau protein," *Journal of Neuroscience*, vol. 22, no. 21, pp. 9340–9351, 2002.
- [125] J. J. M. Hoozemans, R. Veerhuis, J. M. Rozemuller, and P. Eikelenboom, "Neuroinflammation and regeneration in the early stages of Alzheimer's disease pathology," *International Journal of Developmental Neuroscience*, vol. 24, no. 2-3, pp. 157–165, 2006.
- [126] S. Itagaki, P. L. McGeer, H. Akiyama, S. Zhu, and D. Selkoe, "Relationship of microglia and astrocytes to amyloid deposits of Alzheimer disease," *Journal of Neuroimmunology*, vol. 24, no. 3, pp. 173–182, 1989.
- [127] C. Zhang, J. K. Shen, T. T. Lam et al., "Activation of microglia and chemokines in light-induced retinal degeneration," *Molecular Vision*, vol. 11, pp. 887–895, 2005.
- [128] A. Monsonogo and H. L. Weiner, "Immunotherapeutic Approaches to Alzheimer's Disease," *Science*, vol. 302, no. 5646, pp. 834–838, 2003.
- [129] R. Veerhuis, "Histological and direct evidence for the role of complement in the neuroinflammation of AD," *Current Alzheimer Research*, vol. 8, no. 1, pp. 34–58, 2011.
- [130] P. N. Alexandrov, A. Pogue, S. Bhattacharjee, and W. J. Lukiw, "Retinal amyloid peptides and complement factor H in transgenic models of Alzheimer's disease," *NeuroReport*, vol. 22, no. 12, pp. 623–627, 2011.
- [131] E. L. Fletcher, A. I. Jobling, K. A. Vessey, C. Luu, R. H. Guymer, and P. N. Baird, "Animal models of retinal disease," *Progress in Molecular Biology and Translational Science*, vol. 100, pp. 211–286, 2011.
- [132] S. J. Perkins, A. S. Nealis, and R. B. Sim, "Oligomeric domain structure of human complement factor H by X-ray and neutron solution scattering," *Biochemistry*, vol. 30, no. 11, pp. 2847–2857, 1991.
- [133] I. Lengyel, J. M. Flinn, T. Peto et al., "High concentration of zinc in sub-retinal pigment epithelial deposits," *Experimental Eye Research*, vol. 84, no. 4, pp. 772–780, 2007.
- [134] M. Ugarte and N. N. Osborne, "Zinc in the retina," *Progress in Neurobiology*, vol. 64, no. 3, pp. 219–249, 2001.
- [135] "A randomized, placebo-controlled, clinical trial of high-dose supplementation with vitamins C and E, beta carotene, and zinc for age-related macular degeneration and vision loss: AREDS report no. 8," *Archives of Ophthalmology*, vol. 119, no. 10, pp. 1417–1436, 2001.

- [136] R. Nan, J. Gor, I. Lengyel, and S. J. Perkins, "Uncontrolled zinc- and copper-induced oligomerisation of the human complement regulator factor H and its possible implications for function and disease," *Journal of Molecular Biology*, vol. 384, no. 5, pp. 1341–1352, 2008.



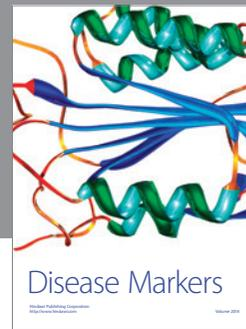

**Hindawi**  
Submit your manuscripts at  
<http://www.hindawi.com>

