

## Research Article

# Flavocoxid, a Natural Antioxidant, Protects Mouse Kidney from Cadmium-Induced Toxicity

Antonio Micali  <sup>1</sup>, Giovanni Pallio  <sup>2</sup>, Natasha Irrera  <sup>2</sup>, Herbert Marini  <sup>2</sup>,  
Vincenzo Trichilo  <sup>2</sup>, Domenico Puzzolo  <sup>1</sup>, Antonina Pisani  <sup>1</sup>, Consuelo Malta  <sup>1</sup>,  
Giuseppe Santoro  <sup>1</sup>, Rosalba Laurà  <sup>3</sup>, Domenico Santoro  <sup>2</sup>, Francesco Squadrito  <sup>2</sup>,  
Domenica Altavilla  <sup>1</sup>, Antonino Germanà  <sup>3</sup>, and Letteria Minutoli  <sup>2</sup>

<sup>1</sup>Department of Biomedical and Dental Sciences and Morphofunctional Imaging, University of Messina, Messina, Italy

<sup>2</sup>Department of Clinical and Experimental Medicine, University of Messina, Messina, Italy

<sup>3</sup>Department of Veterinary Sciences, University of Messina, Messina, Italy

Correspondence should be addressed to Domenico Puzzolo; [puzzolo@unime.it](mailto:puzzolo@unime.it)

Received 28 December 2017; Revised 15 February 2018; Accepted 25 February 2018; Published 18 April 2018

Academic Editor: Sharad S. Singhal

Copyright © 2018 Antonio Micali et al. This is an open access article distributed under the Creative Commons Attribution License, which permits unrestricted use, distribution, and reproduction in any medium, provided the original work is properly cited.

**Background.** Cadmium (Cd), a diffused environmental pollutant, has adverse effects on urinary apparatus. The role of flavocoxid, a natural flavonoid with antioxidant activity, on the morphological and biochemical changes induced *in vivo* by Cd in mice kidney was evaluated. **Methods.** C57 BL/6J mice received 0.9% NaCl alone, flavocoxid (20 mg/kg/day i.p.) alone, Cd chloride (CdCl<sub>2</sub>) (2 mg/kg/day i.p.) alone, or CdCl<sub>2</sub> plus flavocoxid (2 mg/kg/day i.p. plus 20 mg/kg/day i.p.) for 14 days. The kidneys were processed for biochemical, structural, ultrastructural, and morphometric evaluation. **Results.** Cd treatment alone significantly increased urea nitrogen and creatinine, iNOS, MMP-9, and pERK 1/2 expression and protein carbonyl; reduced GSH, GR, and GPx; and induced structural and ultrastructural changes in the glomeruli and in the tubular epithelium. After 14 days of treatment, flavocoxid administration reduced urea nitrogen and creatinine, iNOS, MMP-9, and pERK 1/2 expression and protein carbonyl; increased GSH, GR, and GPx; and showed an evident preservation of the glomerular and tubular structure and ultrastructure. **Conclusions.** A protective role of flavocoxid against Cd-induced oxidative damages in mouse kidney was demonstrated for the first time. Flavocoxid may have a promising antioxidant role against environmental Cd harmful effects on glomerular and tubular lesions.

## 1. Introduction

Cadmium (Cd) is an environmental and industrial pollutant with high toxicity and carcinogenic activity [1]. The exposure to Cd is progressively increasing, owing to the wide use of Cd-containing goods in industrialized countries and to its long biological half-life (10–30 years) [2]. Environmental Cd may accumulate in many organs, such as liver [3], lungs, particularly in smokers [4], testes [5], and bones [6], harmfully interfering with their functions.

However, the main target of Cd is considered the kidney [7, 8], where it accumulates, owing to the absence of a specific mechanism for elimination [9]. In fact, damaged liver cells release a Cd-metallothionein (MT) complex which is filtered

from the glomerulus and then endocytosed by the cells of the proximal tubule, where it is degraded by lysosomes: in this way, free Cd is released in the tubules [10], where 99% of the filtered Cd is reabsorbed [11], resulting in accumulation and consequent nephrotoxicity. In particular, it was demonstrated that the target sites of Cd are the proximal tubules [12]; in these structures, lesions of the brush border and fragmentation of the epithelial cells with the granular cytoplasm were observed [13–17]. However, Cd-induced structural damages of the glomeruli [18], consisting in increased mesangial matrix, glomerular swelling, and increased urinary space, were also demonstrated [19].

The mechanisms of Cd renal toxicity seem to be correlated mainly to its oxidative property, depleting major

cellular antioxidants, such as thiol-containing antioxidants, and different enzymes involved in the protection against oxidative stress. However, Cd, differently from other heavy metals, is unable to produce directly reactive oxygen species (ROS). In fact, Cd replaces iron and copper from many cellular proteins, thus increasing the concentration of these unbound ions. The latter induce oxidative stress via Fenton reactions [20]. As a consequence, ROS might trigger the production of signaling molecules and proinflammatory cytokines leading to renal tissue damage [9, 21, 22]. Further mechanisms of Cd renal toxicity have been also described: among them, mitochondrial damage [23], cellular death, in particular apoptosis, induction [24], disruption of cadherin-mediated cell-cell adhesion in the proximal tubule cells [25], and stimulation of the inflammation pathways [9] were observed.

In particular, current evidence suggests that in CdCl<sub>2</sub>-treated mice, an increased expression of inducible nitric oxide synthase (iNOS) occurred in renal tissue, which could be related to the structural lesions of tubular epithelial cells [26]. Similarly, the overproduction of ROS might activate many signaling protein kinases [27], among which an important role is played by extracellular signal-related kinases (ERKs) 1 and 2. Furthermore, in patients with resistant albuminuria [28], oxidative stress increased the activity of matrix metalloproteinase- (MMP-) 9, which has a great specificity for substrates such as different types of collagen, proteoglycans, and elastin, particularly in basement membranes [29].

Several therapeutic approaches were proposed to prevent structural and functional damages following environmental or experimental Cd exposure, with particular attention to the protective functions of natural antioxidants [30–34].

Among them, flavonoids, polyphenolic compounds widely distributed in dietary fruits, vegetables, and wine, were evaluated in the treatment of different diseases [35, 36]. In particular, flavocoxid, a flavonoid containing both baicalin, extracted from *Scutellaria baicalensis* (Chinese skullcap), and catechin, extracted from *Acacia catechu* (Black catechu), showed a strong and tough antioxidant activity [37] and demonstrated a protective role against Cd-induced damages of the blood-testis barrier, reducing testicular damage and germ cell impairment in mice [38].

Therefore, we performed a biochemical, morphological, and morphometric study in mice exposed to Cd with and without flavocoxid coadministration, in order to evaluate the role of this flavonoid on mouse kidney and to propose it as an antioxidant tool in the therapy of human nephrotoxicity induced by the exposition to environmental Cd.

## 2. Materials and Methods

**2.1. Experimental Protocol.** All procedures complied with the standards stated in the Guide for the Care and Use of Laboratory Animals (Institute of Laboratory Animal Resources, National Academy of Sciences, Bethesda, Maryland). Forty-eight male C57 BL/6J mice (25–30 g) were purchased from Charles River Laboratories Italia srl (Calco, LC, Italy). The animals were provided a standard diet ad libitum with free access to tap water and were maintained on a 12-hour

light/dark cycle. The animals were divided into four groups to receive vehicle (0.9% NaCl) alone, flavocoxid alone (20 mg/kg/day i.p.), cadmium chloride (CdCl<sub>2</sub>, 2 mg/kg/day i.p.) alone [38], or CdCl<sub>2</sub> (2 mg/kg/day i.p.) plus flavocoxid (20 mg/kg/day i.p.), respectively. CdCl<sub>2</sub> was dissolved in 0.9% NaCl. Seven animals/group were processed for biochemical and structural analysis; five animals/group were used for ultrastructural analysis. All mice were sacrificed after 14 days of treatment with an i.p. overdose of ketamine and xylazine, and bilateral nephrectomies were performed.

**2.2. Serum Analysis.** Blood samples were collected, left for 60 minutes to clot, and centrifuged for 15 minutes at 6000 rpm. Urea nitrogen was measured with a colorimetric kit strictly following the manufacturer's recommendations (Roche Diagnostics GmbH, Germany). Creatinine levels were measured with an enzymatic assay method using an automatic analyzer (Modular Roche Diagnostics GmbH, Germany).

**2.3. Determination of Protein Content.** Total cellular proteins were extracted in a lysis buffer composed of 25 mM Tris-HCl pH 7.4, 1.0 mM ethylene glycol tetraacetic acid (EGTA), 1.0 mM ethylenediaminetetraacetic acid (EDTA), and 0.5 mM phenylmethylsulphonyl fluoride, added with protease and phosphatase inhibitors [100 mM Na<sub>3</sub>VO<sub>4</sub>, aprotinin, leupeptin, and pepstatin (10 µg/ml each)]. The cell lysate was centrifuged at 13000 rpm for 15 minutes, and the supernatant was used for protein concentration determination by Bio-Rad protein assay (Bio-Rad, Richmond, CA, USA).

**2.4. Determination of Protein Carbonyls and Glutathione (GSH) Content.** Total protein carbonyl content was determined in the kidney of all experimental groups with the DNPH assay, as described in detail by Gong et al. [39], and expressed in µmol/mg protein. GSH content (nonprotein sulphhydryl content) was also determined in the kidneys of all experimental groups according to the method of Ellman [40], as proposed by Gong [39].

**2.5. Determination of Antioxidant Enzyme Content.** Glutathione reductase (GR) activity was evaluated following the method of Smith et al. [41], while glutathione peroxidase (GPx) was determined according to Flohe and Gunzler [42], both described in detail by Manna et al. [43].

**2.6. Determination of iNOS, pERK 1/2, and MMP-9 by Western Blot Analysis.** The supernatant was diluted with Laemmli buffer (Sigma-Aldrich Srl, Milan, Italy). Protein samples were denatured in reducing buffer (62 mM Tris, pH 6.8, 10% glycerol, 2% SDS, 5% β-mercaptoethanol, and 0.003% bromophenol blue) and separated by electrophoresis on SDS polyacrylamide gel (6% or 10%), approximately for 1 h. The separated proteins were transferred to a PVDF membrane in a transfer buffer [39 mM glycine, 48 mM Tris-HCl (pH 8.3), and 20% methanol] at 200 mA for 1 h. The membranes were then blocked with 5% nonfat dry milk in TBS-0.1% Tween-20 for 1 h at room temperature. Membranes were washed three times for 10 min each in

TBS-0.1% Tween-20 and incubated with a primary antibody for iNOS, pERK 1/2, and MMP-9 (Cell Signaling, Beverly, MA, USA) diluted in TBS-0.1% Tween-20 overnight at 4°C. The day after, the membranes were washed three times for 10 min in TBS-0.1% Tween-20 and were incubated with a specific peroxidase-conjugated secondary antibody (KPL, USA) for 1 h at room temperature. Following other washings, the membranes were analyzed by enhanced chemiluminescence (KPL, USA). Protein signals were quantified by scanning densitometry using a bioimage analysis system (C-DiGit Blot Scanner with Image Studio 4.0 software, LI-COR, Lincoln, Nebraska, USA), and the results were expressed as relative integrated intensity compared to controls.  $\beta$ -Actin (Cell Signaling Technology, Beverly, MA, USA) was used to confirm equal protein loading and blotting.

**2.7. Histological Evaluation.** The kidneys were fixed in 4% paraformaldehyde in 0.2 M phosphate-buffered saline (PBS), dehydrated in graded ethanol, cleared in xylene, and embedded in paraffin (Paraplast, SPI Supplies, West Chester, PA, USA). 5  $\mu$ m sections were stained with hematoxylin and eosin (HE), periodic acid-Schiff (PAS), and Sirius Red (SR). The slides were photographed with a Nikon Ci-L (Nikon Instruments, Tokyo, Japan) light microscope; the images were taken with a digital camera Nikon DS-Ri2.

**2.8. Morphometric Evaluation.** All quantitative evaluations were performed independently by two blind investigators (DP and AM). Images of twenty glomeruli from the cortical region obtained from ten HE-stained nonserial sections of each group were analyzed using the ImageJ software (National Institutes of Health, Bethesda, MD, USA) to determine the mean total glomerular area (TGA) [44].

Tubular damage was evaluated from twenty microscopic fields (800x) obtained from PAS-stained nonserial sections of each group according to the following arbitrary score: 0 = no damage; 0.5 = thinning of the brush border with or without interstitial edema; 1 = thinning of the tubular epithelia with or without interstitial edema; 2 = partial absence of the tubular epithelium with or without interstitial edema; and 3 = tubular necrosis with or without interstitial edema [45, 46].

For the assessment of the renal fibrosis, a quantitative evaluation of micrographs taken from twenty microscopic fields (800x) obtained from SR-stained nonserial sections of each group was performed by the Adobe Photoshop CS5 12.1 software, recording the pink/red color of collagen fibers. Positive areas were automatically estimated on the basis of their pixel number. Data were expressed as pixel number of positive-stained area/unit area (UA), considered as the entire micrograph area.

**2.9. Transmission Electron Microscopy (TEM).** The kidneys of five mice from each group were fixed by immersion in 2.5% glutaraldehyde in 0.1 M phosphate buffer (pH 7.4) at +4°C, washed with 0.1 M phosphate buffer (pH 7.4), and postfixed in 1% OsO<sub>4</sub> in 0.2 M phosphate buffer (pH 7.4) at +4°C for 1 h. The specimens were then dehydrated in graded ethanol, immersed in propylene oxide, and embedded in Durcupan (Sigma-Aldrich/Fluka, St. Louis, MO). After control with

TABLE 1: Urea nitrogen and creatinine levels in mice exposed to cadmium chloride (CdCl<sub>2</sub>; 2 mg/kg i.p.) plus vehicle, as compared to mice exposed to CdCl<sub>2</sub> (2 mg/kg i.p.) plus flavocoxid (20 mg/kg/day i.p.) or to control mice treated with vehicle or flavocoxid alone.

	Urea nitrogen (mg/dl)	Creatinine (mg/dl)
Control + vehicle	13.6 ± 1.3	0.58 ± 0.04
Control + flavocoxid	13.9 ± 1.4	0.61 ± 0.08
CdCl <sub>2</sub> + vehicle	39.3 ± 4.4 <sup>a</sup>	1.48 ± 0.18 <sup>a</sup>
CdCl <sub>2</sub> + flavocoxid	17.5 ± 2.2 <sup>b</sup>	0.71 ± 0.09 <sup>b</sup>

All the values are expressed as mean ± SE,  $n = 7$  animals for each group. <sup>a</sup> $p < 0.05$  versus both controls and <sup>b</sup> $p < 0.05$  versus CdCl<sub>2</sub> + vehicle.

semithin sections, ultrathin sections were cut with a diamond knife on a Reichert-Jung Ultracut E, collected on uncoated 200 mesh copper grids, contrasted with methanolic uranyl acetate and lead citrate [47], and photographed with a JEOL-JEM-100 SX transmission electron microscope at 80 kV.

**2.10. Drugs and Chemicals.** CdCl<sub>2</sub> was purchased from Sigma-Aldrich Srl (Milan, Italy). Flavocoxid (Limbrel®) was a kind gift of Primus Pharmaceuticals, Inc. (Scottsdale, Arizona, USA). All chemicals not otherwise mentioned were commercially available reagent grade.

**2.11. Statistical Analysis.** Values are provided as mean ± standard error (SE). The statistical significance of differences between group mean values was established using the Student's *t*-test. The statistical evaluation of differences among groups was performed with ANOVA comparison tests. Mann-Whitney *U* tests with Bonferroni correction were used for the statistical analysis of histological scores. A  $p$  value ≤ 0.05 was considered statistically significant.

### 3. Results

**3.1. Flavocoxid Effects on Urea Nitrogen and Creatinine.** Mice challenged with CdCl<sub>2</sub> showed significant increases in urea nitrogen and creatinine levels when compared to both control groups. On the contrary, a significant reduction in urea nitrogen and creatinine was observed in CdCl<sub>2</sub>-challenged animals cotreated with flavocoxid (Table 1).

**3.2. Flavocoxid Effects on Protein Carbonyls and GSH Content.** The levels of protein carbonyl contents were significantly increased in Cd-challenged mice. The coadministration of CdCl<sub>2</sub> and flavocoxid significantly decreased the levels of protein carbonyls in kidney (Table 2). On the contrary, a significant decrease in the activity of GSH was observed in Cd-challenged mice. The treatment with flavocoxid significantly increased GSH levels in kidneys of Cd-treated mice (Table 2).

**3.3. Flavocoxid Effects on Antioxidant Enzyme Content.** As a consequence of oxidative stress, a significant decrease in GR and GPx levels was observed in CdCl<sub>2</sub>-challenged mice. The coadministration with flavocoxid significantly

TABLE 2: Protein carbonyl levels and GSH content in mice exposed to cadmium chloride ( $\text{CdCl}_2$ ; 2 mg/kg i.p.) plus vehicle, as compared to mice exposed to  $\text{CdCl}_2$  (2 mg/kg i.p.) plus flavocoxid (20 mg/kg/day i.p.) or to control mice treated with vehicle or flavocoxid alone.

	Protein carbonyls ( $\mu\text{mol}/\text{mg}$ protein)	GSH ( $\mu\text{mol}/\text{g}$ tissue)
Control + vehicle	$0.004 \pm 0.001$	$70 \pm 3$
Control + flavocoxid	$0.005 \pm 0.001$	$72 \pm 4$
$\text{CdCl}_2$ + vehicle	$0.009 \pm 0.002^a$	$52 \pm 6^a$
$\text{CdCl}_2$ + flavocoxid	$0.006 \pm 0.001^b$	$66 \pm 5^b$

All the values are expressed as mean  $\pm$  SE,  $n=7$  animals for each group. <sup>a</sup> $p < 0.05$  versus both controls; <sup>b</sup> $p < 0.05$  versus  $\text{CdCl}_2$  + vehicle.

increased the levels of antioxidant enzymes in the kidneys of Cd-treated mice (Table 3).

**3.4. Flavocoxid Effects on iNOS, pERK 1/2, and MMP-9 Expression.** A low and not statistically significant different expression of iNOS was detected in the kidneys of all control animals treated for 14 days with vehicle alone or flavocoxid alone (20 mg/kg/day i.p.).  $\text{CdCl}_2$  challenge induced a significant increase in iNOS expression after 14 days of administration. In  $\text{CdCl}_2$ -challenged animals cotreated with flavocoxid, iNOS expression was significantly reduced (Figure 1(a)).

In all control animals treated for 14 days with vehicle alone or flavocoxid alone (20 mg/kg/day i.p.), pERK 1/2 expression was not statistically different. Conversely, pERK 1/2 expression was significantly increased after 14 days of  $\text{CdCl}_2$  administration. The coadministration of  $\text{CdCl}_2$  and flavocoxid significantly reduced pERK 1/2 expression (Figure 1(b)).

In the kidneys of all control animals treated for 14 days with vehicle alone or flavocoxid alone (20 mg/kg/day i.p.), MMP-9 expression was low and not statistically significantly different. MMP-9 expression was significantly increased after 14 days of  $\text{CdCl}_2$  administration, while it was significantly reduced after treatment with flavocoxid (Figure 1(c)).

**3.5. Histological and Morphometric Evaluations.** For histological evaluation, kidney sections stained with HE, PAS, and Sirius red were examined. In kidney sections stained with HE of both control groups of mice, glomeruli and tubules had a normal histological structure (Figures 2(a) and 2(b)). In  $\text{CdCl}_2$ -challenged mice, glomeruli showed enlarged Bowman's space, proximal tubules evidenced epithelial damages, and a mild interstitial edema was present (Figure 2(c)). In  $\text{CdCl}_2$ -challenged mice administered with flavocoxid, glomerular and tubular morphology was normal (Figure 2(d)). The glomerular area morphometry demonstrated a significantly higher score in  $\text{CdCl}_2$ -challenged mice, while in the  $\text{CdCl}_2$  plus flavocoxid group, the score was similar to controls and statistically significantly lower versus the  $\text{CdCl}_2$  group (Figure 2(e)).

In kidney sections stained with PAS, proximal tubules of both control groups of mice showed a regular and well-stained brush border (Figures 3(a) and 3(b)). On the contrary, in  $\text{CdCl}_2$ -challenged mice, the thinning of the

TABLE 3: Glutathione reductase (GR) and glutathione peroxidase (GPx) levels in mice exposed to cadmium chloride ( $\text{CdCl}_2$ ; 2 mg/kg i.p.) plus vehicle, as compared to mice exposed to  $\text{CdCl}_2$  (2 mg/kg i.p.) plus flavocoxid (20 mg/kg/day i.p.) or to control mice treated with vehicle or flavocoxid alone.

	GR (nmol/min per mg protein)	GPx (nmol/min per mg protein)
Control + vehicle	$20.03 \pm 1.12$	$33.42 \pm 1.78$
Control + flavocoxid	$19.83 \pm 1.04$	$31.64 \pm 1.83$
$\text{CdCl}_2$ + vehicle	$12.64 \pm 0.63^a$	$18.72 \pm 0.87^a$
$\text{CdCl}_2$ + flavocoxid	$18.35 \pm 1.01^b$	$28.69 \pm 1.53^b$

All the values are expressed as mean  $\pm$  SE,  $n=7$  animals for each group. <sup>a</sup> $p < 0.05$  versus both controls and <sup>b</sup> $p < 0.05$  versus  $\text{CdCl}_2$  + vehicle.

brush border with partial or total absence of the tubular epithelium was observed (Figure 3(c)). In  $\text{CdCl}_2$ -challenged mice administered with flavocoxid, the brush border was normal (Figure 3(d)). The tubular damage evaluation demonstrated a statistically significant higher score in  $\text{CdCl}_2$ -challenged mice and a normal score in  $\text{CdCl}_2$  challenged mice administered with flavocoxid (Figure 3(e)).

In kidney sections stained with SR of both control groups of mice, glomeruli and tubules revealed a normal architecture of the collagen, which appeared formed by well-defined, red-stained fibrillary elements, standing out from the bluish-stained noncollagen components (Figures 4(a) and 4(b)). Differently, in  $\text{CdCl}_2$ -challenged mice, SR stain was less evident around both the glomerular capsule and the tubules (Figure 4(c)). In  $\text{CdCl}_2$ -challenged mice administered with flavocoxid, no apparent difference with normal specimens was observed (Figure 4(d)). The quantitative evaluation of the SR-positive areas showed a statistically significant decrease of the pink/red-colored collagen fibers in  $\text{CdCl}_2$ -challenged mice, while both controls and  $\text{CdCl}_2$ -challenged mice administered with flavocoxid demonstrated similarly not significant values (Figure 4(e)).

**3.6. Flavocoxid Effects on Kidney Ultrastructure.** When observed with TEM, kidneys from both groups of control animals showed glomeruli with normal morphology of either the podocytes or the endothelial cells (Figures 5(a) and 5(b)). By contrast, in  $\text{CdCl}_2$ -challenged mice, podocytes were elongated and fewer, so that their contacts with the capillaries were sometimes lacking (Figure 5(c)). In  $\text{CdCl}_2$ -challenged mice coadministered with flavocoxid, glomerular morphology was superimposable to controls (Figure 5(d)).

The proximal tubules of both groups of control animals showed well-preserved microvilli of the brush border, normal intercellular junctions, and elongated mitochondria (Figures 6(a) and 6(b)). In  $\text{CdCl}_2$ -challenged mice, the apical microvilli were shorter, fewer, or sometimes absent, the intercellular spaces were wider, and the tubular cells showed round or swollen mitochondria and cytoplasmic vacuoles (Figure 6(c)). In  $\text{CdCl}_2$ -challenged mice administered with flavocoxid, no apparent tubular lesion was observed (Figure 6(d)).

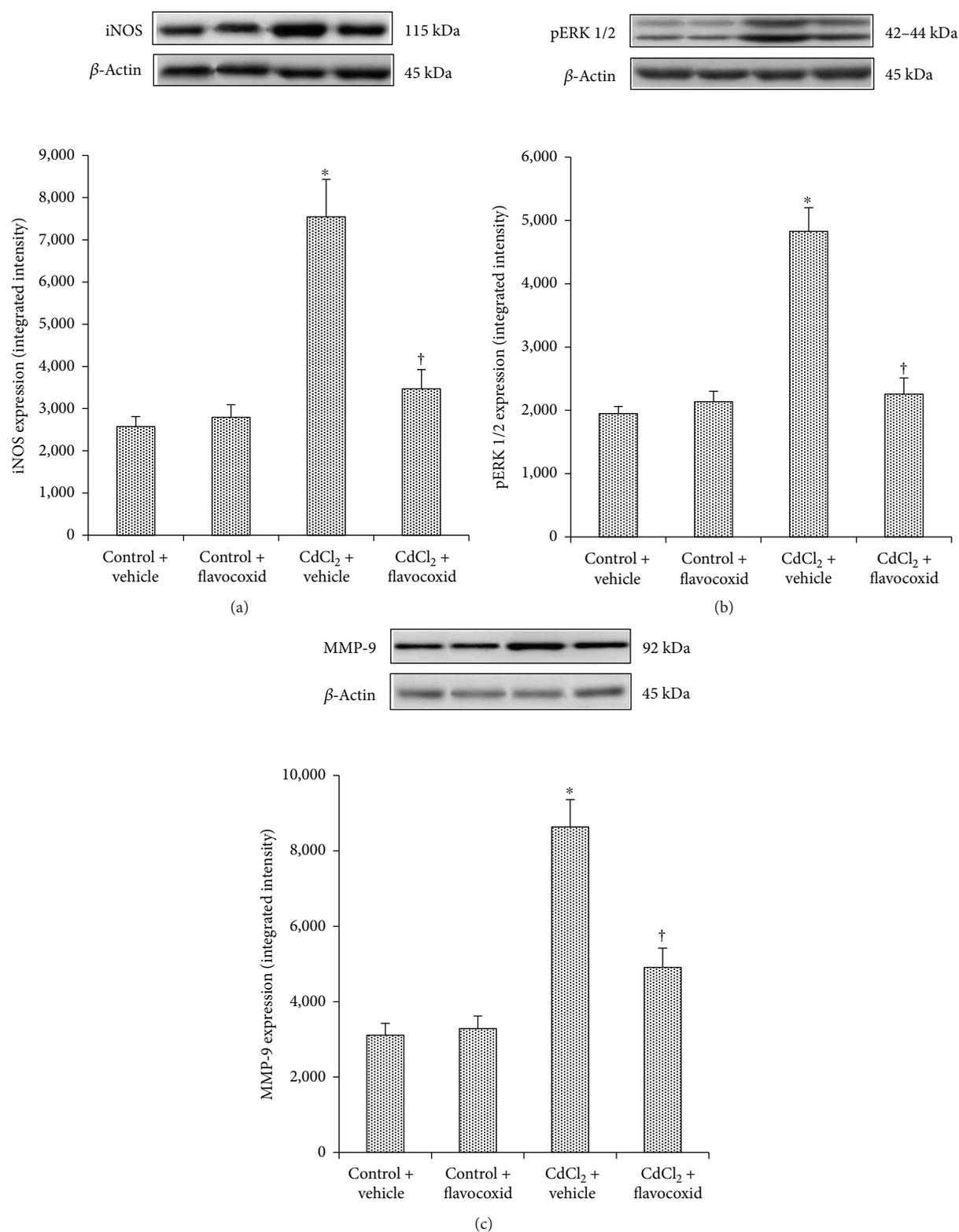

FIGURE 1: Representative Western blot analysis of iNOS (a), pERK 1/2 (b), and MMP-9 (c) of kidneys from mice of control plus vehicle (0.9% NaCl), control plus flavocoxid (20 mg/kg/day i.p.), CdCl<sub>2</sub> (2 mg/kg/day i.p.) plus vehicle, and CdCl<sub>2</sub> plus flavocoxid groups. \* $p < 0.05$  versus both controls and † $p < 0.05$  versus CdCl<sub>2</sub> plus vehicle. Bars represent the mean  $\pm$  SE of seven experiments.

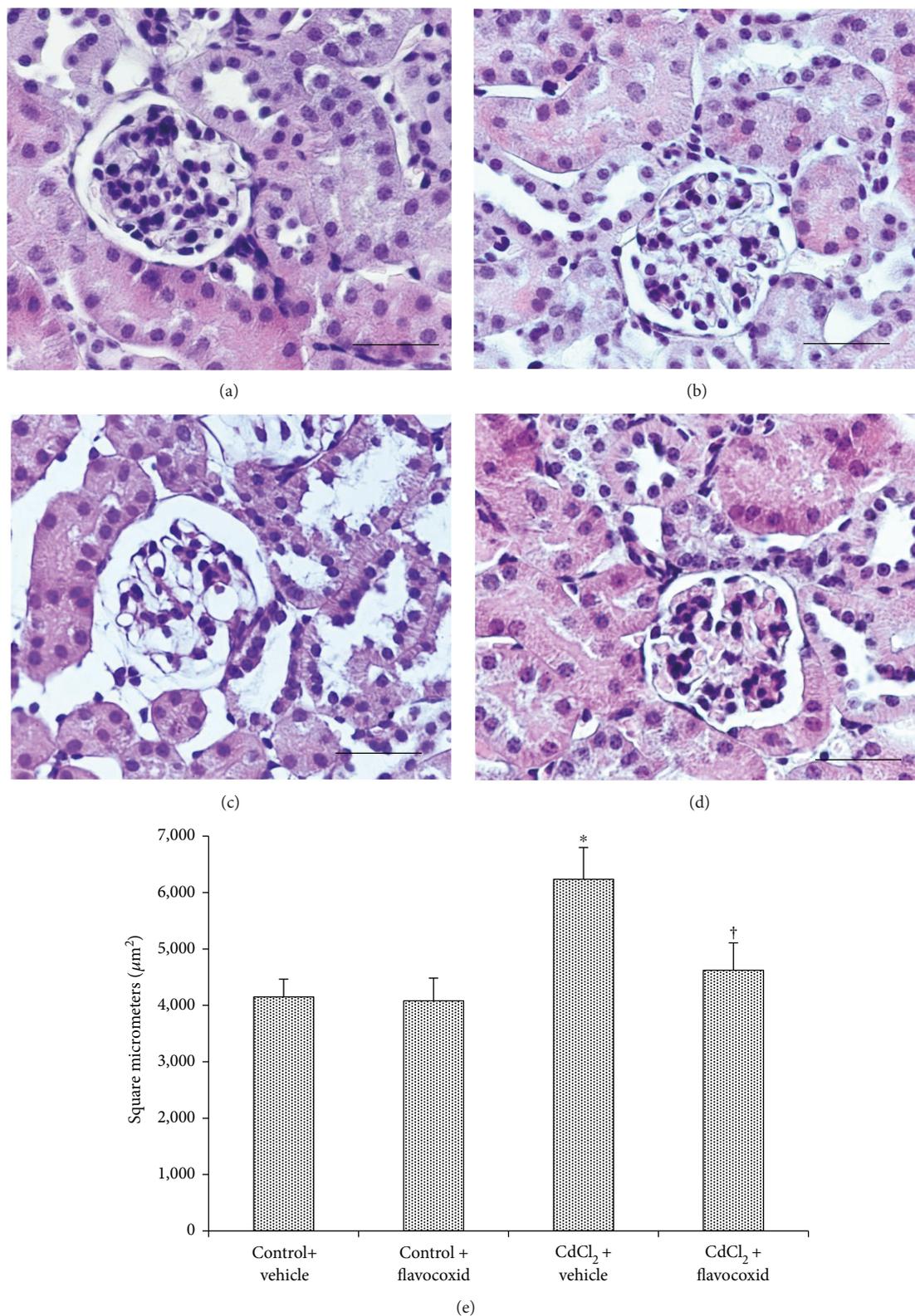

FIGURE 2: Structural organization of glomeruli and tubules of kidneys from mice of control plus vehicle (0.9% NaCl, 1 ml/kg/day i.p.), control plus flavocoxid (20 mg/kg/day i.p.), CdCl<sub>2</sub> (2 mg/kg/day i.p.) plus vehicle, and CdCl<sub>2</sub> plus flavocoxid groups (hematoxylin and eosin stain). (a, b) In both control groups, glomeruli and tubules show normal architecture. (c) In CdCl<sub>2</sub>-challenged mice, glomeruli present enlarged Bowman's space (arrow), while tubules show epithelial lesions (arrowhead). A mild interstitial edema is also present (\*). (d) In CdCl<sub>2</sub>-challenged mice administered with flavocoxid, glomerular and tubular morphology is normal. (e) Glomerular area evaluation. \* $p < 0.05$  versus both controls and † $p < 0.05$  versus CdCl<sub>2</sub> plus vehicle (scale bar: 50  $\mu\text{m}$ ).

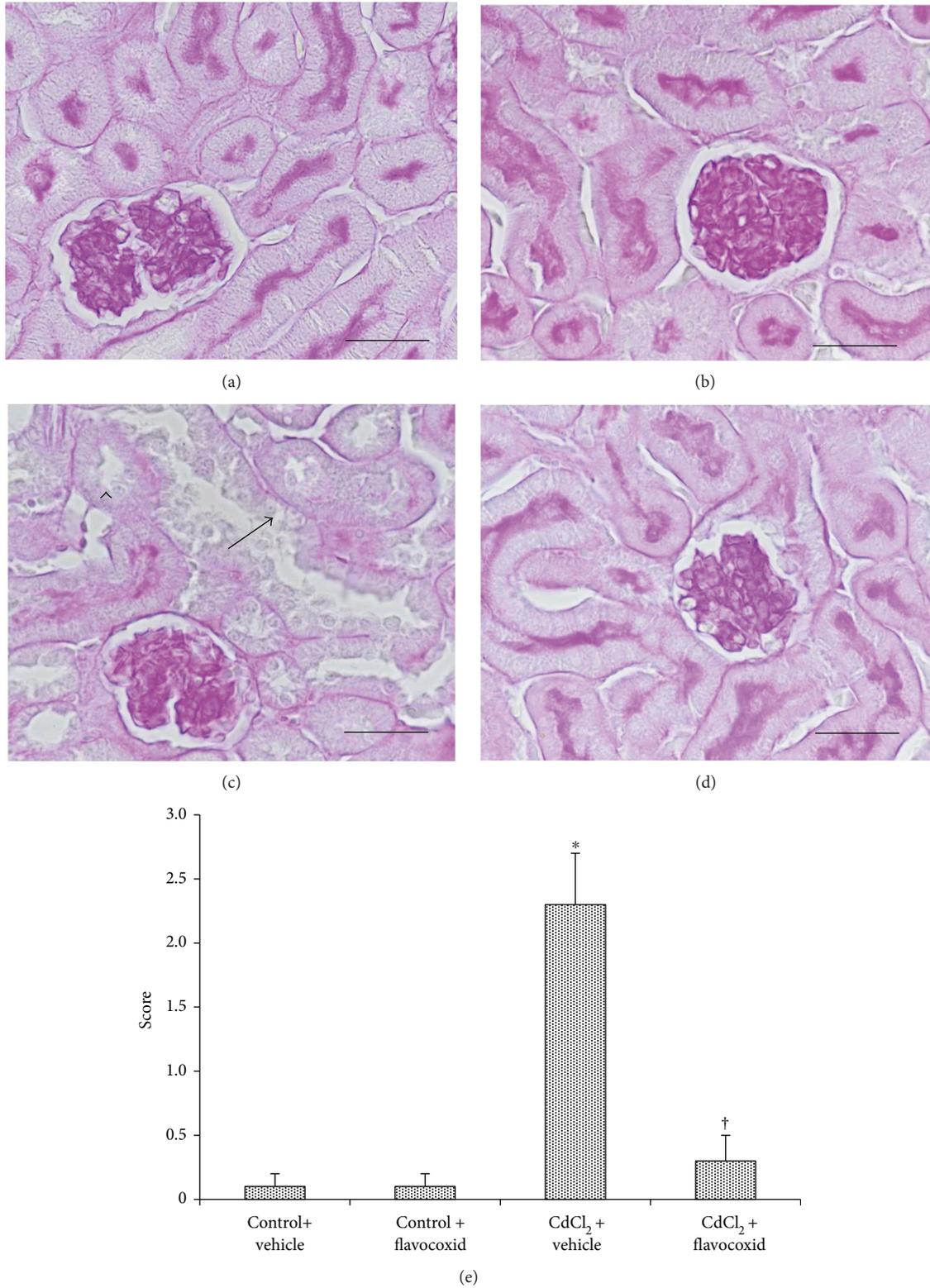

FIGURE 3: Tubular brush border of kidney sections from mice of control plus vehicle (0.9% NaCl, 1 ml/kg/day i.p.), control plus flavocoxid (20 mg/kg/day i.p.), CdCl<sub>2</sub> (2 mg/kg/day i.p.) plus vehicle, and CdCl<sub>2</sub> plus flavocoxid groups (periodic acid-Schiff stain). (a, b) In both control plus vehicle and control plus flavocoxid-treated mice, the proximal tubules show a regular and well-stained brush border. (c) In CdCl<sub>2</sub>-challenged mice, the brush border is particularly thin or absent (arrowhead) and the tubular epithelium shows structural changes (arrow), with mild interstitial edema. (d) In CdCl<sub>2</sub>-challenged mice administered with flavocoxid, the brush border has normal organization. (e) Tubular damage evaluation indicated by the brush border behavior. \**p* < 0.05 versus both controls and †*p* < 0.05 versus CdCl<sub>2</sub> plus vehicle (scale bar: 50 μm).

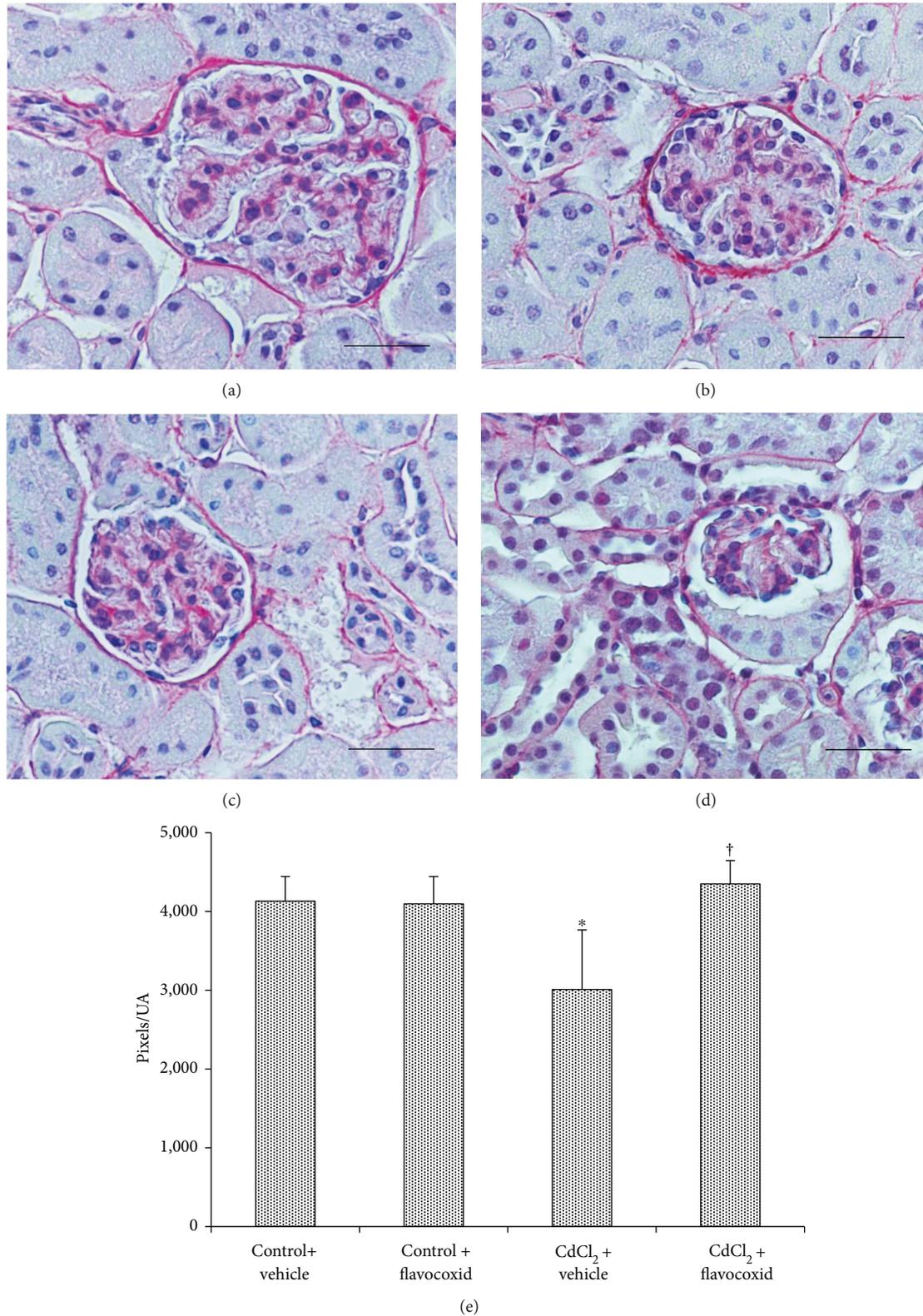

FIGURE 4: Structural organization of the interstitial connective tissue of kidneys from mice of control plus vehicle (0.9% NaCl, 1 ml/kg/day i.p.), control plus flavocoxid (20 mg/kg/day i.p.), CdCl<sub>2</sub> (2 mg/kg/day i.p.) plus vehicle, and CdCl<sub>2</sub> plus flavocoxid groups (Sirius red stain). (a, b) In both control plus vehicle and control plus flavocoxid-treated mice, the normal presence of collagen fibers is evident in the interstitial tissue. (c) In CdCl<sub>2</sub>-challenged mice, SR stain is less evident around the glomerular capsule and the tubules. (d) In CdCl<sub>2</sub> plus flavocoxid-treated mice, no apparent difference with normal specimens is present. (e) Quantitative evaluation of the SR-positive areas. \* $p < 0.05$  versus both controls and † $p < 0.05$  versus CdCl<sub>2</sub> plus vehicle (scale bar: 50  $\mu$ m).

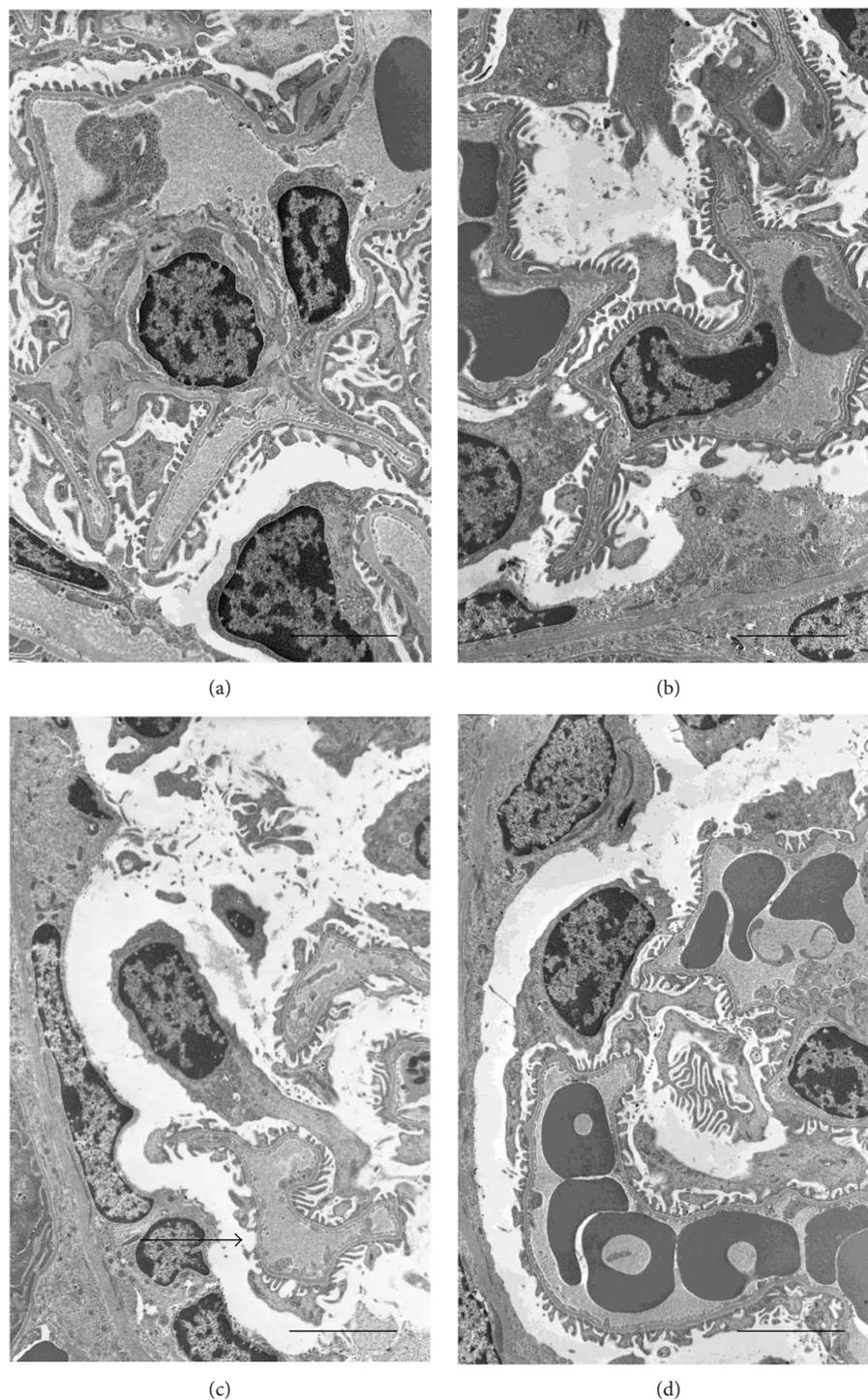

FIGURE 5: Ultrastructural organization of the glomeruli of kidneys from mice of control plus vehicle (0.9% NaCl, 1 ml/kg/day i.p.), control plus flavocoxid (20 mg/kg/day i.p.), CdCl<sub>2</sub> (2 mg/kg/day i.p.) plus vehicle, and CdCl<sub>2</sub> plus flavocoxid groups. (a, b) In both control plus vehicle and control plus flavocoxid-treated mice, glomeruli show normal morphology of either the podocytes or the endothelial cells. (c) In CdCl<sub>2</sub>-challenged mice, podocytes are elongated and fewer, and their contacts with the capillaries are lacking (arrow). (d) In CdCl<sub>2</sub> plus flavocoxid-treated mice, glomerular morphology was superimposable to controls (scale bar: 4 μm).

#### 4. Discussion

Free radicals have been associated in the etiology of many human diseases, among which cardiovascular and

gastrointestinal disorders, cancers, neurological disorders, diabetes, ischemia/reperfusion, and ageing are included [27].

Reactive oxygen species (ROS) are products of normal cellular metabolism and may play both deleterious and

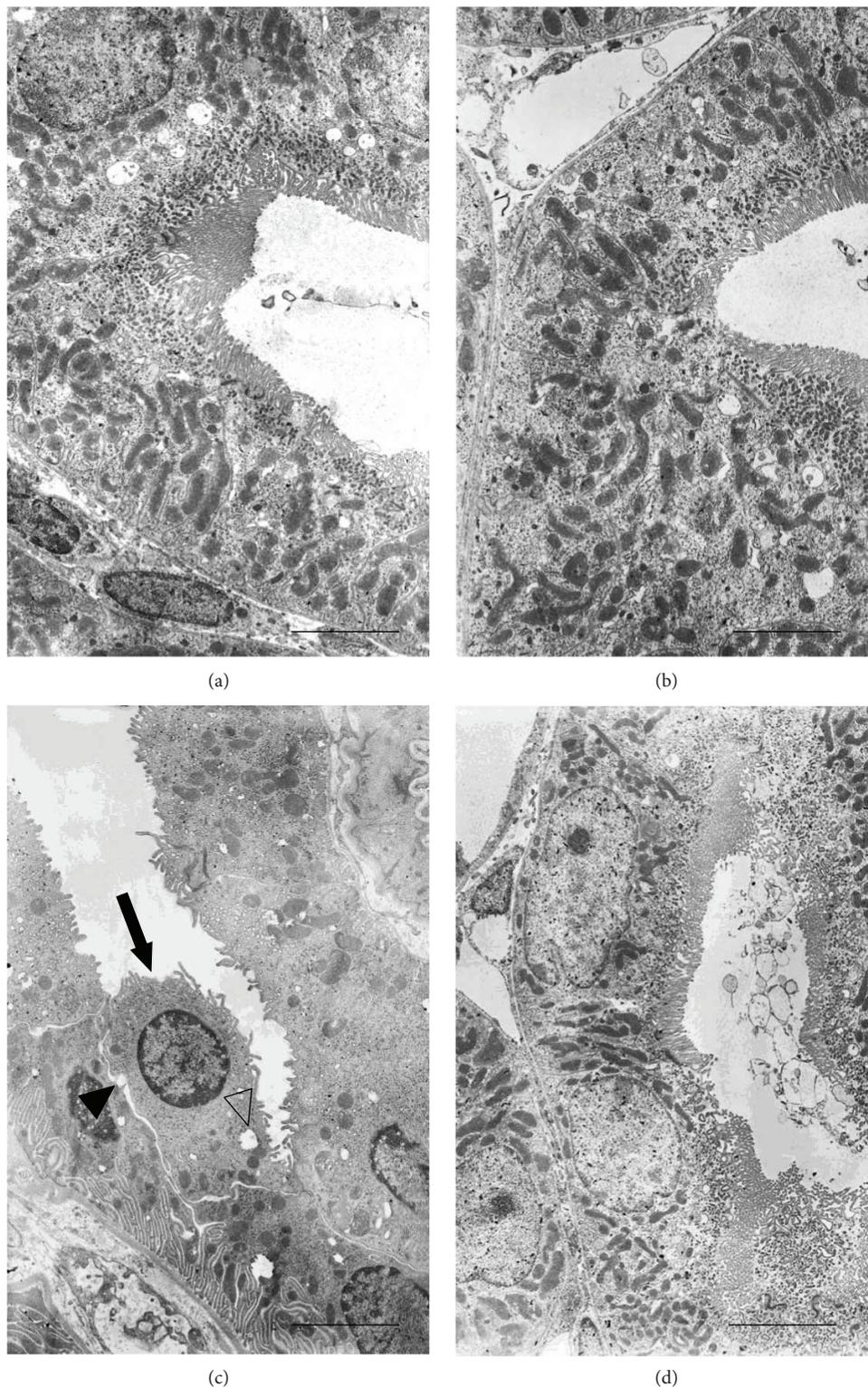

FIGURE 6: Ultrastructural organization of the proximal tubules of kidneys from mice of control plus vehicle (0.9% NaCl, 1 ml/kg/day i.p.), control plus flavocoxid (20 mg/kg/day i.p.), CdCl<sub>2</sub> (2 mg/kg/day i.p.) plus vehicle, and CdCl<sub>2</sub> plus flavocoxid groups. (a, b) In both control plus vehicle and control plus flavocoxid-treated mice, the epithelium of the proximal tubules shows a well-preserved brush border, normal intercellular junctions, and elongated mitochondria. (c) In CdCl<sub>2</sub>-challenged mice, apical microvilli are short, few, or sometimes absent (arrow), the intercellular spaces are wide (full arrowhead), and the tubular cells show round or swollen mitochondria and cytoplasmic vacuoles (empty arrowhead). (d) In CdCl<sub>2</sub> plus flavocoxid-treated mice, no apparent tubular lesions are present (scale bar: 4 μm).

beneficial roles in living systems [48]. The harmful effect of free radicals causes potential biological damage, and it is termed oxidative stress.

The kidney is a highly sensitive organ to oxidative stress, owing, in part, to its function as an oxygen sensor [49].

Cd, a serious environmental toxicant [50] found in phosphate fertilizers, in rechargeable nickel-cadmium batteries, and in tobacco is accumulated in the kidney, where its half-life was calculated over 15–30 years [51]. The proximal tubular epithelium, owing to its active role in reabsorption, is particularly sensitive to damage by oxidative stress, so that a possible link between Cd toxicity and renal cell injury was described [24]. However, Cd-induced structural changes of the glomeruli, consisting in increased mesangial matrix and glomerular swelling with wider urinary space, were also described [18, 19].

As to the mechanism involved, Cd is not a Fenton metal and it cannot produce redox reactions in biological systems. When it penetrates into the cells, Cd affects the function of many proteins interfering with the redox status of the cell, displacing endogenous redox active metals, such as iron and copper, from many cellular proteins, thus increasing the concentration of these unbound ions [20]. Furthermore, Cd may damage mitochondria inducing ROS [23], induce cellular death, in particular apoptosis [24], determine the disruption of cadherin-mediated cell-cell adhesion in the proximal tubule cells [25], and stimulate the inflammation pathways [9].

Several protective agents were found effective in defending against Cd-induced nephrotoxicity [9, 16, 19, 52–55].

In recent years, numerous studies have been performed on the potential therapeutic properties of extracts from various medicinal plants. The beneficial effects of flavonoids and natural antioxidants commonly found in vegetables, fruits, and beans were evaluated [56]: in particular, flavocoxid, a flavonoid containing a combination of extracts from *Scutellaria baicalensis* (baicalin) and *Acacia catechu* (catechin), revealed anti-inflammatory, antibacterial, antiviral, and anticancer properties and positive cardiovascular effects [35, 36]. Furthermore, the association of baicalin and catechin showed strong antioxidant activity both *in vitro* and *in vivo* [37], preventing the generation of MDA and inhibiting COX-2 and 5-LOX in mouse testes after Cd administration [38].

As no data are currently available on this topic, we investigated the effects of the coadministration of flavocoxid on Cd-induced kidney toxicity to find a new therapeutic approach based on natural antioxidants to prevent and counteract ROS generation.

CdCl<sub>2</sub>-treated mice showed an increased expression of iNOS in renal tissue, which could be related to the generation of ROS secondary to the structural lesions of tubular epithelial cells [26]. The consequent generation of nitric oxide may represent an important mediator of renal injury, able to induce the progression to renal failure. In fact, after CdCl<sub>2</sub> administration, iNOS was significantly increased in kidneys of mice when compared to controls. Flavocoxid showed a positive action on iNOS expression, which was reduced to close to control values.

When oxidative stress occurs, the consequent overproduction of ROS overcomes the cellular defence systems and activates many signaling protein kinases and transcription regulatory factors [27]. Among signaling protein kinases, an important role is played by extracellular signal-related kinases (ERKs) 1 and 2, which are members of the mitogen-activated protein kinase (MAPK) family. pERKs show an increased expression during the onset of inflammation [57] and can regulate gene expression, cell proliferation, apoptosis, differentiation, cell-matrix interactions, and cell migration [58]. It was demonstrated that CdCl<sub>2</sub> administration induces direct effects both *in vitro* and *in vivo* on specific inflammatory mediators and markers [59], among which pERKs are included [60]. As to the way by which pERK1/2 is stimulated by Cd challenge, in human endothelial cells a role of the epidermal growth factor receptor (EGFR) was proposed as the main target of ROS [61]. We have already shown that in mouse testis, p-ERK 1/2 was markedly expressed in CdCl<sub>2</sub>-challenged mice and flavocoxid was able to significantly reduce p-ERK 1/2 overexpression [38]. In the kidney, we demonstrated that CdCl<sub>2</sub> administration leads to an activation of pERK1/2 and, more importantly, that flavocoxid counteracted the increased pERK expression.

Recently, oxidative stress has been also considered able to increase circulating MMP-9 activity in patients with resistant albuminuria [28]. MMP-9, also called gelatinase B or 92 kDa gelatinase/type IV collagenase, can be activated either *in vitro* and *in vivo* [29], and it has a great specificity for substrates such as different types of collagen, proteoglycans, and elastin [29]. A higher expression of MMP-9 was shown in transformed PDV cell lines through the ROS-NFκB mechanism [62]. Furthermore, in human endothelial cells [61] and in embryonic BNL CL2 cells [29], MMP-9 levels were increased after exposure to Cd: the role of intracellular ROS was demonstrated through the activation of the EGFR, NFκB, and activator protein-1 pathways.

As Cd exposure causes oxidative stress, MMP-9 activity was evaluated in kidneys of mice exposed to CdCl<sub>2</sub>. It was shown that MMP-9 expression was significantly increased after 14 days of CdCl<sub>2</sub> administration, while it was significantly reduced after treatment with flavocoxid, thus indicating that a relationship exists also in the kidney between Cd exposure and MMP-9 expression, most likely secondary to oxidative stress.

As a consequence of the higher MMP-9 expression, the presence of collagen was reduced in CdCl<sub>2</sub>-challenged mice around both the glomerular capsule and the tubules in SR-stained specimens. MMP-9 specifically cleaves type IV collagen, which can degrade most components of the basal membrane either in embryonic development or in *in vitro* models [63]. Therefore, the increased MMP-9 levels could be responsible for tissue collagen-reduced stain at the basement membrane level of both glomeruli and tubules demonstrated with SR stain. These morphological data seem to be in contrast with previous results from a stereological study on mouse kidney exposed for four weeks to CdCl<sub>2</sub> [19], where an increased volume of the fibrous tissue was observed in HE-stained specimens compared to controls. The differences could be related to the longer time of

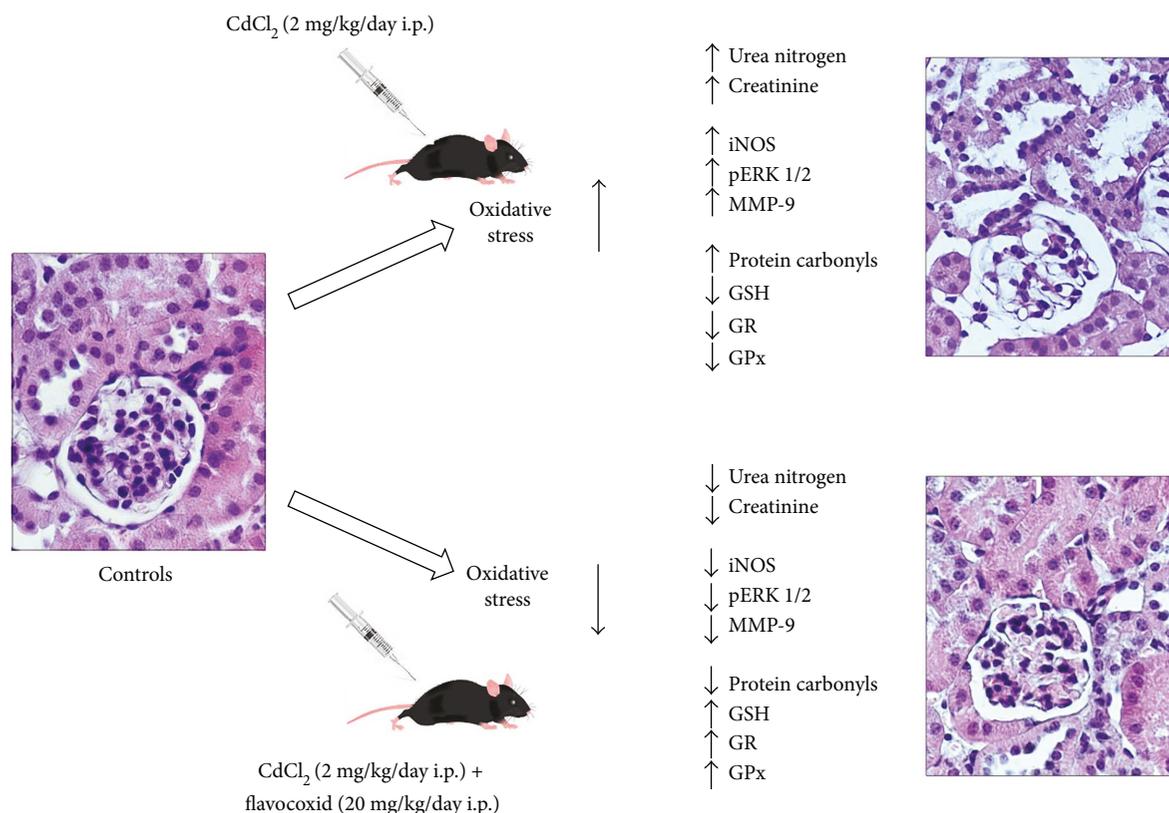

FIGURE 7: Graphical model indicating the different effects of CdCl<sub>2</sub> alone and CdCl<sub>2</sub> plus flavocoxid on the mouse kidney. CdCl<sub>2</sub> = cadmium chloride; iNOS = inducible nitric oxide synthase; pERK 1/2 = phosphorylated extracellular signal-regulated protein kinase 1/2; MMP-9 = matrix metalloproteinase 9; GSH = reduced glutathione; GR = glutathione reductase; GPx = glutathione peroxidase.

exposure to Cd in the work of Rafati et al. [19], which could have induced a more serious hypoxia with increase in fibrosis [64].

As to the structural organization of the kidneys of mice challenged with CdCl<sub>2</sub> alone or treated with flavocoxid, the behavior of glomeruli and proximal tubules was evaluated.

When glomeruli were considered, their total area was significantly increased in kidneys of mice exposed to CdCl<sub>2</sub> when compared to the controls. On the contrary, in CdCl<sub>2</sub>-challenged mice coadministered with flavocoxid, the glomerular area was significantly reduced if compared to the CdCl<sub>2</sub>-alone group. These data indicated that glomerular swelling, expression of kidney pathology [65] occurring in many renal diseases such as diabetes [44, 45], and cardiorenal syndrome [53] were present also after Cd exposure, as previously demonstrated [19].

Transmission electron microscopic examination showed ultrastructural changes in glomeruli of CdCl<sub>2</sub>-challenged animals. Previous studies demonstrated that in Cd-challenged rats, glomeruli exhibited thickening of the basement membrane, irregular foot processes, and myelin figures in podocytes [16]. In this study, Cd-induced alterations in glomeruli, in addition to the previously discussed increase of their area, included podocytes with elongated, swollen, and sometimes absent pedicles, thus indicating a negative role of Cd in the filtration system of the kidney. We demonstrated, as far as we know, for the first time that the

antioxidant treatment with flavocoxid reduced glomerular damage, as supported by the morphological data and by the morphometric analysis.

As to the cells of the proximal tubule, in CdCl<sub>2</sub>-challenged mouse lysosomes and myelin bodies, distorted or ring-shaped mitochondria, cytoplasmic vacuolization or cytolysis [13], decreased, irregular microvilli [16], fragmented and short basolateral invaginations [15], and condensed chromatin [17] have been described.

Our TEM micrographs showed that the proximal tubules had wide intercellular spaces and peculiar changes in their cells, such as round or swollen mitochondria, cytoplasmic vacuoles, and short, few, or sometimes absent apical microvilli. This morphological aspect in CdCl<sub>2</sub>-challenged mice was also confirmed by the PAS-stained sections. In fact, the PAS reaction stain structures correlated with adhesiveness and tightness of membranes, such as brush borders of tubules and basement membranes. Its lower positivity, or even its negativity, could reflect serious impairment of reabsorptive processes of the tubules, or even the absence of the mechanisms of active transport [14].

On the contrary, we demonstrated that flavocoxid protects against the CdCl<sub>2</sub>-induced structural and ultrastructural alterations in kidney of mice, as indicated by the organization of the proximal tubules. In fact, in CdCl<sub>2</sub>-challenged mice coadministered with flavocoxid, the PAS reaction was close to normal, the brush border was preserved, and the

tubular damage score, higher in CdCl<sub>2</sub>-challenged mice, was also normal.

This can be attributed to the antioxidant and free radical quenching efficacy of flavocoxid, which significantly reduced the oxidative stress [38].

## 5. Conclusion

The present study suggests that flavocoxid was able to significantly reduce CdCl<sub>2</sub>-induced oxidative damage secondary to ROS generation in the kidney (Figure 7). In fact, flavocoxid significantly lowered iNOS, pERK 1/2, and MMP-9 expression and reduced morphological changes of glomeruli and proximal tubules, which are known as key renal targets for Cd. The use of flavocoxid, a natural antioxidant, can be included among the several experimental strategies, which may have beneficial effects on kidney in humans during or after heavy metal exposure.

## Abbreviations

CdCl <sub>2</sub> :	Cadmium chloride
ROS:	Reactive oxygen species
iNOS:	Inducible nitric oxide synthase
pERK 1/2:	Phosphorylated extracellular signal-regulated protein kinase 1/2
MMP-9:	Matrix metalloproteinase 9
HE:	Hematoxylin and eosin
PAS:	Periodic acid-Schiff
SR:	Sirius red
MDA:	Malondialdehyde
COX:	Cyclooxygenase
LOX:	Lipoxygenase
MAPK:	Mitogen-activated protein kinase
PCO:	Protein carbonyl content
GSH:	Glutathione
GR:	Glutathione reductase
GPx:	Glutathione peroxidase.

## Disclosure

The paper was published as an abstract in the Proceedings of the Italian Society of Anatomy and Embriology, 71st National Meeting, 2017.

## Conflicts of Interest

The authors declare no actual or potential competing financial interests.

## Acknowledgments

The investigation was granted by a departmental funding. The authors thank Mr. Sebastiano Brunetto from the Department of Biomedical and Dental Sciences and Morphofunctional Images of the University of Messina for the dedicated technical assistance.

## References

- [1] IARC, "A review of human carcinogens: arsenic, metals, fibres, and dusts," *IARC Monographs on the Evaluation of Carcinogenic Risks to Humans*, vol. 100, no. C, pp. 121–145, 2012.
- [2] Q. Yang, J. Hao, M. Chen, and G. Li, "Dermatopontin is a novel regulator of the CdCl<sub>2</sub>-induced decrease in claudin-11 expression," *Toxicology In Vitro*, vol. 28, no. 6, pp. 1158–1164, 2014.
- [3] M. H. Arafa, N. S. Mohammad, and H. H. Atteia, "Fenugreek seed powder mitigates cadmium-induced testicular damage and hepatotoxicity in male rats," *Experimental and Toxicologic Pathology*, vol. 66, no. 7, pp. 293–300, 2014.
- [4] T. Lech and J. K. Sadlik, "Cadmium concentration in human autopsy tissues," *Biological Trace Element Research*, vol. 179, no. 2, pp. 172–177, 2017.
- [5] M. Interdonato, G. Pizzino, A. Bitto et al., "Cadmium delays puberty onset and testis growth in adolescents," *Clinical Endocrinology*, vol. 83, no. 3, pp. 357–362, 2015.
- [6] L. D. Thomas, K. Michaëlsson, B. Julin, A. Wolk, and A. Åkesson, "Dietary cadmium exposure and fracture incidence among men: a population-based prospective cohort study," *Journal of Bone and Mineral Research*, vol. 26, no. 7, pp. 1601–1608, 2011.
- [7] I. Zwolak and H. Zaporowska, "Selenium interactions and toxicity: a review," *Cell Biology and Toxicology*, vol. 28, no. 1, pp. 31–46, 2012.
- [8] H. Yang and Y. Shu, "Cadmium transporters in the kidney and cadmium-induced nephrotoxicity," *International Journal of Molecular Sciences*, vol. 16, no. 1, pp. 1484–1494, 2015.
- [9] A. A. Fouad and I. Jresat, "Protective effect of telmisartan against cadmium-induced nephrotoxicity in mice," *Life Sciences*, vol. 89, no. 1-2, pp. 29–35, 2011.
- [10] A. I. Morales, C. Vicente-Sánchez, J. M. S. Sandoval et al., "Protective effect of quercetin on experimental chronic cadmium nephrotoxicity in rats is based on its antioxidant properties," *Food and Chemical Toxicology*, vol. 44, no. 12, pp. 2092–2100, 2006.
- [11] T. Jacobo-Estrada, M. Cardenas-Gonzalez, M. Santoyo-Sánchez et al., "Evaluation of kidney injury biomarkers in rat amniotic fluid after gestational exposure to cadmium," *Journal of Applied Toxicology*, vol. 36, no. 9, pp. 1183–1193, 2016.
- [12] Y. Fujiwara, J. Y. Lee, M. Tokumoto, and M. Satoh, "Cadmium renal toxicity via apoptotic pathways," *Biological and Pharmaceutical Bulletin*, vol. 35, no. 11, pp. 1892–1897, 2012.
- [13] K. Matsuura, M. Takasugi, Y. Kunifuji, A. Horie, and A. Kuroiwa, "Morphological effects of cadmium on proximal tubular cells in rats," *Biological Trace Element Research*, vol. 31, no. 2, pp. 171–182, 1991.
- [14] M. M. Brzóška, M. Kamiński, D. Supernak-Bobko, K. Zwierz, and J. Moniuszko-Jakoniuk, "Changes in the structure and function of the kidney of rats chronically exposed to cadmium. I. Biochemical and histopathological studies," *Archives of Toxicology*, vol. 77, no. 6, pp. 344–352, 2003.
- [15] I. Sabolic, C. M. Herak-Kramberger, R. Antolovic, S. Breton, and D. Brown, "Loss of basolateral invaginations in proximal tubules of cadmium-intoxicated rats is independent of microtubules and clathrin," *Toxicology*, vol. 218, no. 2-3, pp. 149–163, 2006.
- [16] A. Kukner, N. Colakoglu, H. Kara, H. Oner, C. Ozogul, and E. Ozan, "Ultrastructural changes in the kidney of rats with

- acute exposure to cadmium and effects of exogenous metallothionein," *Biological Trace Element Research*, vol. 119, no. 2, pp. 137–146, 2007.
- [17] C. Venter, H. M. Oberholzer, F. R. Cummings, and M. J. Bester, "Effects of metals cadmium and chromium alone and in combination on the liver and kidney tissue of male Sprague-Dawley rats: an ultrastructural and electron-energy-loss spectroscopy investigation," *Microscopy Research & Technique*, vol. 80, no. 8, pp. 878–888, 2017.
- [18] J. M. Moulis and F. Thévenod, "New perspectives in cadmium toxicity: an introduction," *BioMetals*, vol. 23, no. 5, pp. 763–768, 2010.
- [19] A. Rafati, L. Hoseini, A. Babai, A. Noorafshan, H. Haghbin, and S. Karbalay-Doust, "Mitigating effect of resveratrol on the structural changes of mice liver and kidney induced by cadmium; a stereological study," *Preventive Nutrition and Food Science*, vol. 20, no. 4, pp. 266–275, 2015.
- [20] A. Rani, A. Kumar, A. Lal, and M. Pant, "Cellular mechanisms of cadmium-induced toxicity: a review," *International Journal of Environmental Health Research*, vol. 24, no. 4, pp. 378–399, 2014.
- [21] Z. A. Shaikh, T. T. Vu, and K. Zaman, "Oxidative stress as a mechanism of chronic cadmium-induced hepatotoxicity and renal toxicity and protection by antioxidants," *Toxicology and Applied Pharmacology*, vol. 154, no. 3, pp. 256–263, 1999.
- [22] F. Thévenod, "Nephrotoxicity and the proximal tubule. Insights from cadmium," *Nephron Physiology*, vol. 93, no. 4, pp. p87–p93, 2003.
- [23] F. Thévenod, "Cadmium and cellular signaling cascades: to be or not to be?," *Toxicology and Applied Pharmacology*, vol. 238, no. 3, pp. 221–239, 2009.
- [24] G. Gobe and D. Crane, "Mitochondria, reactive oxygen species and cadmium toxicity in the kidney," *Toxicology Letters*, vol. 198, no. 1, pp. 49–55, 2010.
- [25] W. C. Prozialeck and J. R. Edwards, "Mechanisms of cadmium-induced proximal tubule injury: new insights with implications for biomonitoring and therapeutic interventions," *The Journal of Pharmacology and Experimental Therapeutics*, vol. 343, no. 1, pp. 2–12, 2012.
- [26] B. Nazima, V. Manoharan, and S. Miltonprabu, "Grape seed proanthocyanidins ameliorates cadmium-induced renal injury and oxidative stress in experimental rats through the up-regulation of nuclear related factor 2 and antioxidant responsive elements," *Biochemistry and Cell Biology*, vol. 93, no. 3, pp. 210–226, 2015.
- [27] G. Aviello, J. M. Canadanovic-Brunet, N. Milic et al., "Potent antioxidant and genoprotective effects of boeravinone G, a rotenoid isolated from *Boerhaavia diffusa*," *PLoS One*, vol. 6, no. 5, article e19628, 2011.
- [28] H. Pulido-Olmo, C. F. Garcia-Prieto, G. Alvarez-Llamas et al., "Role of matrix metalloproteinase-9 in chronic kidney disease: a new biomarker of resistant albuminuria," *Clinical Science*, vol. 130, no. 7, pp. 525–538, 2016.
- [29] J. Lee and K. T. Lim, "Inhibitory effect of plant-originated glycoprotein (27 kDa) on expression of matrix metalloproteinase-9 in cadmium chloride-induced BNL CL.2 cells," *Journal of Trace Elements in Medicine and Biology*, vol. 25, no. 4, pp. 239–246, 2011.
- [30] Z. Yang, S. Yang, S. Y. Qian et al., "Cadmium-induced toxicity in rat primary mid-brain neuroglia cultures: role of oxidative stress from microglia," *Toxicological Sciences*, vol. 98, no. 2, pp. 488–494, 2007.
- [31] H. Hagar and W. Al Malki, "Betaine supplementation protects against renal injury induced by cadmium intoxication in rats: role of oxidative stress and caspase-3," *Environmental Toxicology and Pharmacology*, vol. 37, no. 2, pp. 803–811, 2014.
- [32] Q. Chen, R. Zhang, W. M. Li et al., "The protective effect of grape seed procyanidin extract against cadmium-induced renal oxidative damage in mice," *Environmental Toxicology and Pharmacology*, vol. 36, no. 3, pp. 759–768, 2013.
- [33] J. Renugadevi and S. M. Prabu, "Naringenin protects against cadmium-induced oxidative renal dysfunction in rats," *Toxicology*, vol. 256, no. 1–2, pp. 128–134, 2009.
- [34] Y. J. Zhou, S. P. Zhang, C. W. Liu, and Y. Q. Cai, "The protection of selenium on ROS mediated-apoptosis by mitochondria dysfunction in cadmium-induced LLC-PK<sub>1</sub> cells," *Toxicology In Vitro*, vol. 23, no. 2, pp. 288–294, 2009.
- [35] Y. Huang, S. Y. Tsang, X. Yao, and Z. Y. Chen, "Biological properties of baicalin in cardiovascular system," *Current Drug Targets Cardiovascular & Haematological Disorders*, vol. 5, no. 2, pp. 177–184, 2005.
- [36] D. Altavilla, L. Minutoli, F. Polito et al., "Effects of flavocoxid, a dual inhibitor of COX and 5-lipoxygenase enzymes, on benign prostatic hyperplasia," *British Journal of Pharmacology*, vol. 167, no. 1, pp. 95–108, 2012.
- [37] B. P. Burnett and R. M. Levy, "5-Lipoxygenase metabolic contributions to NSAID-induced organ toxicity," *Advances in Therapy*, vol. 29, no. 2, pp. 79–98, 2012.
- [38] L. Minutoli, A. Micali, A. Pisani et al., "Research article flavocoxid protects against cadmium-induced disruption of the blood-testis barrier and improves testicular damage and germ cell impairment in mice," *Toxicological Sciences*, vol. 148, no. 1, pp. 311–329, 2015.
- [39] P. Gong, F. Chen, X. Liu, X. Gong, J. Wang, and Y. Ma, "Protective effect of caffeic acid phenethyl ester against cadmium-induced renal damage in mice," *The Journal of Toxicological Sciences*, vol. 37, no. 2, pp. 415–425, 2012.
- [40] G. L. Ellman, "Tissue sulfhydryl groups," *Archives of Biochemistry and Biophysics*, vol. 82, no. 1, pp. 70–77, 1959.
- [41] I. K. Smith, T. L. Vierheller, and C. A. Thorne, "Assay of glutathione reductase in crude tissue homogenates using 5,5'-dithiobis(2-nitrobenzoic acid)," *Analytical Biochemistry*, vol. 175, no. 2, pp. 408–413, 1988.
- [42] L. Flohe and W. A. Gunzler, "[12] Assays of glutathione peroxidase," *Methods in Enzymology*, vol. 105, pp. 114–120, 1984.
- [43] P. Manna, M. Sinha, and P. C. Sil, "Taurine plays a beneficial role against cadmium-induced oxidative renal dysfunction," *Amino Acids*, vol. 36, no. 3, pp. 417–428, 2009.
- [44] Y. Yamamoto, Y. Maeshima, H. Kitayama et al., "Tumstatin peptide, an inhibitor of angiogenesis, prevents glomerular hypertrophy in the early stage of diabetic nephropathy," *Diabetes*, vol. 53, no. 7, pp. 1831–1840, 2004.
- [45] H. Okada, T. Senmaru, M. Fukui et al., "Senescence marker protein-30/gluconolactonase deficiency exacerbates diabetic nephropathy through tubular injury in a mouse model of type 1 diabetes," *Journal of Diabetes Investigation*, vol. 6, no. 1, pp. 35–43, 2015.
- [46] E. Kiss, J. Adams, H. J. Gröne, and J. Wagner, "Isotretinoin ameliorates renal damage in experimental acute renal allograft rejection," *Transplantation*, vol. 76, no. 3, pp. 480–489, 2003.

- [47] E. S. Reynolds, "The use of lead citrate at high pH as an electron-opaque stain in electron microscopy," *Journal of Cell Biology*, vol. 17, no. 1, pp. 208–212, 1963.
- [48] M. Valko, D. Leibfritz, J. Moncol, M. T. D. Cronin, M. Mazur, and J. Telser, "Free radicals and antioxidants in normal physiological functions and human disease," *The International Journal of Biochemistry & Cell Biology*, vol. 39, no. 1, pp. 44–84, 2007.
- [49] Y. Gorin, "The kidney: an organ in the front line of oxidative stress-associated pathologies," *Antioxidants & Redox Signaling*, vol. 25, no. 12, pp. 639–641, 2016.
- [50] S. Satarug, S. H. Garrett, M. A. Sens, and D. A. Sens, "Cadmium, environmental exposure, and health outcomes," *Environmental Health Perspectives*, vol. 118, no. 2, pp. 182–190, 2010.
- [51] Y. Suwazono, T. Kido, H. Nakagawa et al., "Biological half-life of cadmium in the urine of inhabitants after cessation of cadmium exposure," *Biomarkers*, vol. 14, no. 2, pp. 77–81, 2009.
- [52] Y. Wang, Y. Wu, K. Luo et al., "The protective effects of selenium on cadmium-induced oxidative stress and apoptosis via mitochondria pathway in mice kidney," *Food and Chemical Toxicology*, vol. 58, pp. 61–67, 2013.
- [53] K. H. Chen, C. H. Chen, C. G. Wallace et al., "Combined therapy with melatonin and exendin-4 effectively attenuated the deterioration of renal function in rat cardiorenal syndrome," *American Journal of Translational Research*, vol. 9, no. 2, pp. 214–229, 2017.
- [54] X. Zhou, J. Zhang, C. Xu, and W. Wang, "Curcumin ameliorates renal fibrosis by inhibiting local fibroblast proliferation and extracellular matrix deposition," *Journal of Pharmacological Sciences*, vol. 126, no. 4, pp. 344–350, 2014.
- [55] Q. Zhai, G. Wang, J. Zhao et al., "Protective effects of *Lactobacillus plantarum* CCFM8610 against chronic cadmium toxicity in mice indicate routes of protection besides intestinal sequestration," *Applied and Environmental Microbiology*, vol. 80, no. 13, pp. 4063–4071, 2014.
- [56] X. Li, X. Jiang, J. Sun et al., "Cytoprotective effects of dietary flavonoids against cadmium-induced toxicity," *Annals of the New York Academy of Sciences*, vol. 1398, no. 1, pp. 5–19, 2017.
- [57] D. A. Sawatzky, D. A. Willoughby, P. R. Colville-Nash, and A. G. Rossi, "The involvement of the apoptosis-modulating proteins ERK 1/2, Bcl-x<sub>L</sub> and Bax in the resolution of acute inflammation *in vivo*," *The American Journal of Pathology*, vol. 168, no. 1, pp. 33–41, 2006.
- [58] R. Mandal, M. Raab, Y. Matthes, S. Becker, R. Knecht, and K. Strebhardt, "pERK 1/2 inhibit caspase-8 induced apoptosis in cancer cells by phosphorylating it in a cell cycle specific manner," *Molecular Oncology*, vol. 8, no. 2, pp. 232–249, 2014.
- [59] T. Olszowski, I. Baranowska-Bosiacka, I. Gutowska, and D. Chlubek, "Pro-inflammatory properties of cadmium," *Acta Biochimica Polonica*, vol. 59, no. 4, pp. 475–482, 2012.
- [60] F. Squadrito, A. Micali, M. Rinaldi et al., "Polydeoxyribonucleotide, an adenosine-A2A receptor agonist, preserves blood testis barrier from cadmium-induced injury," *Frontiers in Pharmacology*, vol. 7, no. 537, 2017.
- [61] S. Lian, Y. Xia, P. N. Khoi et al., "Cadmium induces matrix metalloproteinase-9 expression via ROS-dependent EGFR, NF- $\kappa$ B, and AP-1 pathways in human endothelial cells," *Toxicology*, vol. 338, pp. 104–116, 2015.
- [62] N. Tobar, V. Villar, and J. F. Santibanez, "ROS-NF $\kappa$ B mediates TGF- $\beta$ 1-induced expression of urokinase-type plasminogen activator, matrix metalloproteinase-9 and cell invasion," *Molecular and Cellular Biochemistry*, vol. 340, no. 1-2, pp. 195–202, 2010.
- [63] C. F. Chantrain, P. Henriot, S. Jodele et al., "Mechanisms of pericyte recruitment in tumour angiogenesis: a new role for metalloproteinases," *European Journal of Cancer*, vol. 42, no. 3, pp. 310–318, 2006.
- [64] Z. Cheng, M. Limbu, Z. Wang et al., "MMP-2 and 9 in chronic kidney disease," *International Journal of Molecular Sciences*, vol. 18, no. 4, p. 776, 2017.
- [65] T. Samuel, W. E. Hoy, R. Douglas-Denton, M. D. Hughson, and J. F. Bertram, "Determinants of glomerular volume in different cortical zones of the human kidney," *Journal of the American Society of Nephrology*, vol. 16, no. 10, pp. 3102–3109, 2005.



Hindawi

Submit your manuscripts at  
[www.hindawi.com](http://www.hindawi.com)

