

Review Article

Postthrombotic Syndrome: Surgical Possibilities

Ajay K. Khanna and Shivanshu Singh

Department of General Surgery, Institute of Medical Sciences, Banaras Hindu University, Varanasi 221005, India

Correspondence should be addressed to Ajay K. Khanna, akhannabhu@gmail.com

Received 30 June 2011; Accepted 28 August 2011

Academic Editor: Takashi Yamaki

Copyright © 2012 A. K. Khanna and S. Singh. This is an open access article distributed under the Creative Commons Attribution License, which permits unrestricted use, distribution, and reproduction in any medium, provided the original work is properly cited.

Postthrombotic syndrome (PTS) is a late outcome of deep vein thrombosis characterized by cramping pain, swelling, hyperpigmentation, eczema, lipodermatosclerosis, and ulceration in the leg due to increased venous outflow resistance and reflux venous flow. Newer surgical and endovascular interventions have a promising result in the management of postthrombotic syndrome. Early surgical or endovascular interventions in appropriately selected patients may decrease the incidence of recurrent ulceration and skin changes and provide a better quality of life. Duplex and IVUS (intravenous ultrasound) along with venography serve as cornerstone investigative tools for assessment of reflux and obstruction. Venous obstruction, if present, should be addressed earlier than reflux. It requires endovenous stenting, endophlebectomy, or open bypass procedures. Venous stripping, foam sclerotherapy, radiofrequency, or laser ablation are used to abolish superficial venous reflux. Valvuloplasty procedures are useful for incompetent but intact deep venous valves, while transposition or axillary vein autotransplantation is done for completely destroyed valves.

1. Introduction

Postthrombotic syndrome (PTS) affects nearly 23–60% of patients following an episode of deep vein thrombosis (DVT) [1]. Incidence of venous ulcers is around 3–5% [2]. Development of PTS is the principal determinant of health-related quality of life after DVT [3]. PTS is associated with worse physical quality of life and increased pain [4]. The annual health care cost of PTS in the United States is approximately \$200 million [5]. The pathophysiology of PTS involves two key processes, namely, venous outflow obstruction as a result of partial recanalization of thrombus with decreased compliance of thrombotic vein and reflux venous flow due to valvular incompetence. Valve station fibrosis leads to luminal narrowing and valve redundancy or widening of commissural valve angle. These components result in distal venous stasis and venous hypertension in the lower limb. Reflux occurs not only in segments distal to postthrombotic stenosis but also in areas remote from them [6].

Work-up includes meticulous clinical history and examination. Duplex sonography of affected limb has become the initial investigation of choice. It can qualitatively identify site of reflux and stenosis. Presence of echoic lumen, reduced compressibility, impaired augmentation of flow on distal compression, and reduced or absent phasity is qualitative

parameters to identify venous thrombus [7]. Quantitative assessment of overall severity of reflux when multiple segments are involved can be studied. At present, multisegment score or presence of axial reflux are the best available measures [8]. Valve closure time has failed to have any clinical utility [9]. One of the most important drawbacks of duplex is its inability to properly assess iliac vein thrombus. Intravascular ultrasound (IVUS) provides better images of iliac vein and inferior vena cava thrombi [10]. It is readily used during stent procedures. Ascending venography is an invasive method of getting a panoramic view of lower limb venous outflow in infrainguinal area. Efficient collateralization is seen in femoropopliteal postthrombotic stenosis via profunda femoris vein. Problem of distal venous hypertension occurs in iliac vein stenosis due to poor collateral formation in the pelvic veins. This is the reason why ilio-caval postthrombotic stenosis needs intervention to reduce the impact of postthrombotic syndrome. Ambulatory venous pressure (AVP) provides an overall assessment of venous dysfunction [11]. AVP is maximum in limbs having venous obstruction with reflux than having either of the two alone. Investigations like magnetic resonance imaging and computed tomography provide three-dimensional view of the venous tree.

Compression therapy in the form of elastic stockings, unna boots, have been the traditional method of managing such patients. High level of noncompliance is a major limiting factor resulting in their failure [12]. Newer devices like Veinoplus have been tried to provide electrical stimulation to muscle calf pump. Contractions of calf muscle compress deep veins and improve the blood flow against resistance, decrease amount of reflux and the amount of venous stasis [13–15]. These all should be considered complimentary to newer surgical and endovascular techniques. The type of surgical or endovascular intervention depends upon the site and type of pathology. Venous obstruction, if present, should be treated earlier than reflux [3] with iliofemoral stenting, endophlebectomy, or venous bypass procedures. Venous bypass procedures include crossover bypass or inline bypass procedure. Superficial venous reflux is managed earlier than deep reflux with stripping, liquid compression, or foam sclerotherapy; endovenous radiofrequency or laser ablation of saphenous vein. Deep vein valve repair is considered a second-stage operation when minimally invasive therapies have failed [3]. Though superficial reflux is managed earlier than deep reflux, it has been suggested that both may be managed concomitantly [3]. Use of bioprosthetic valves (e.g., Portland valve), cryopreserved valves, gracilis sling procedure has been largely discouraging [3]. The modified Italian neovalve reconstruction seemed to improve valve continence result significantly [16]. Still, strict guidelines or criteria regarding who will be benefited most are not established [17]. Patients who are considered for surgical or endovascular interventions include those who had (1) failure of conservative therapy, (2) recurrent complications of postthrombotic syndrome, and (3) younger population suffering with this syndrome. Stasis skin changes are often the main indications of surgery [2].

2. Interventions for Iliofemorocaval Obstruction

2.1. Iliocaval Stenting. It has become the “procedure of choice” for the management of iliofemorocaval obstruction [18]. Compared to bypass procedures it is relatively simple, has lower risk, it’s an OPD basis procedure, has excellent stent patency and better symptom improvement. Under ultrasound guidance, ipsilateral femoral vein is accessed. Iliocaval thrombus is visualized by IVUS. The stenotic lesions are dilated by 15–16 mm balloon followed by placement of self-expanding stent. Intraoperative anticoagulation is done with minimal dose of heparin followed by daily dosage with aspirin. Gianturco Z stent has been used for stenting wide calibre vessels like inferior vena cava. Wallstent has been used for inferior vena cava, pelvic veins, and larger veins of thigh region. For medium-sized vessels, metallic stents with smaller profile, self-expanding, and longitudinal flexibility are used. Commonly used diameters are 12–14 mm. Hartung et al. found a technical success rate of stenting procedure to be 95.5% [19]. Venous clinical severity score had a median improvement from 8.5 to 2, and median venous disability score improved from 2 to 0. Cumulative primary, assisted primary, and secondary patency rates of the venous segments

at 3 years were 73%, 88%, and 90%, respectively, in intention to treat. The survival rate was 100% at 1 year and 97.3% at 5 years [19].

2.2. Crossover Bypass Procedure (Palma-Dale Procedure [20]). These procedures are done in cases of unsuccessful stenting attempts, stent failure, and long occlusions where stenting may not be feasible. They are more invasive, risky interventions and require longer anticoagulation therapy. According to Vollmar [21], prerequisites for success of cross-femoral grafts are patent contralateral iliofemoral vein and caval run-off; a supine resting pressure gradient in excess of 4 to 5 mmHg between the femoral veins in the involved and contralateral limbs; adequate distal venous system (a patent profunda femoris vein, preferably with an open or partially recanalized superficial femoral vein); a patent and competent greater saphenous vein on the recipient [run-off] side with a minimal diameter of 4 to 5 mm and no varicosities. In the crossover bypass, the great saphenous vein of the nonaffected limb (donor limb) is exposed and rotated at the saphenofemoral junction. An alternative to the use of autologous saphenous vein is use of a 10 mm PTFE (polytetrafluoroethylene) graft for femoro-femoral bypass procedure when adequate calibre saphenous vein is not available. The PTFE graft is more thrombogenic than the autologous graft. Under general anaesthesia, vertical incisions are made in both the groin regions to expose the common femoral, proximal superficial femoral, profunda femoris vein and other femoral tributaries. The saphenous vein graft from nonaffected limb is prepared. A deep tunnel in subcutaneous plane is made in suprapubic and subsartorial region. The saphenous vein is passed through these tunnels towards the affected side taking great care to avoid twisting of the vessel. It is anastomosed in an end to side fashion to the common femoral or proximal popliteal vein distal to the site of iliofemoral obstruction. An arteriovenous fistula is made between posterior tibial artery and vein to increase flow through the graft thus maintaining graft patency [22]. The fistula is usually closed 4 to 8 weeks after surgery. Anticoagulation therapy is given for at least 45 days in the postoperative period. In a study on 78 limbs, Husni reported a “clinical success” rate of 74% and patency was 73% during 7 to 144 months of followup [23]. Halliday et al. reported a cumulative patency rate of 75% during 5 yrs of followup [24].

2.3. In-Line Bypass Procedure. This procedure may be performed in the femoroiliocaval obstruction associated with segmental obstruction. Expanded PTFE graft (ePTFE graft) is most commonly used. An arteriovenous fistula is created distally to maintain adequate inflow. Life-long anticoagulation is usually required. Jost et al. showed a secondary patency rate of 54% at 2 years [25].

2.4. Endophlebectomy. It is an open surgical technique in which the postthrombotic vein is longitudinally exposed at various segments and the synechiae attached to the intimal layer are carefully removed with scissors at the base. Removal of the constricting bands increases the inflow in iliocaval stenting and outflow for vein valve transposition or transfer

and increase calf outflow. Puggioni and Lurie [26] reported a case series of 13 patients in which surgical disobliteration was performed in 23 deep venous segments with 14 deep venous reconstructions. In 77% of patients, the treated segments remained primarily patent at mean followup of 11 months. Overall, secondary patency rate was 93%.

3. Interventions to Correct Venous Reflux

Venous reflux in PTS can occur at three sites, namely, superficial venous system, deep, or at perforator level. The superficial reflux being easier to manage is attended earlier than more complicated deep venous reflux. Even in the presence of concomitant deep venous reflux, superficial venous surgery has shown to abolish deep venous reflux in 50% of such limbs and a 77% ulcer healing rate at 12 months [27]. Surgery for deep venous reflux includes valvuloplasty for intact but incompetent valves, valve transposition, or axillary vein autotransplantation for destroyed valves. The first open valvuloplasty was performed by Dr. Kistner in 1968 [28].

3.1. Ablation of Superficial Venous Reflux. Saphenous vein stripping is still the standard in managing truncal reflux in saphenous vein. Liquid or foam compression sclerotherapy, endovascular radiofrequency, or laser ablation of the great saphenous vein have all been used and have been rewarding. Liquid compression sclerotherapy is effective for cases of superficial venectasias and nontruncal varicosities with competent great and small saphenous vein [29]. Clinical and hemodynamic follow-up results have shown that foam sclerotherapy is better than liquid compression sclerotherapy for truncal reflux in great saphenous vein [30, 31]. Trials comparing stripping with endovascular radiofrequency ablation have shown lesser pain, shorter hospital stay, and earlier return to work in radiofrequency ablation group. However, at the end of 4 months, no significant difference was found in the two groups [32, 33]. Neglen and associates have combined iliofemoral stenting with obliteration of superficial venous reflux and found that it is safe, effective and minimally invasive single-stage procedure [34]. Ablation of superficial venous reflux along with subcutaneous fasciotomy for chronic and recurrent venous ulcers improves ulcer healing or success of skin grafting [35].

3.2. Interventions for Perforator Incompetence. Role of surgical treatment for perforator incompetence in the management of PTS has not been studied well. This is because incompetent perforators are rarely found in isolation in cases of postthrombotic syndrome [36]. The incompetent perforators are treated by SEPS (subfascial endoscopic perforator surgery) or ultrasound guided therapeutic radiofrequency ablation.

3.3. Interventions for Deep Venous Reflux. The first and second proximal femoral valve stations are surgically approached via an ipsilateral groin incision made in the direction of vessels. Profunda femoris exposure, if required, needs dissection of sartorius muscle fascia. By performing positive and negative strip tests, reflux at the valve station is assessed.

Reflux is demonstrated by venous refilling distally. The adventitia at the particular valve station is carefully dissected to expose the valve attachment lines. Failure to identify the attachment lines implies that the particular valve is completely destroyed, thus not suitable for valvuloplasty. Either transposition or autologous vein transfer may be required in such cases [37].

3.3.1. Internal Valvuloplasty. Following venotomy, the redundant valve cusps are exposed and apposed to the vein wall under direct vision with the help of 7–0 polypropylene suture. Plication of approximately 20% of valve length is usually sufficient to prevent reflux [38]. Dr. Kistner used longitudinal venotomy approach and opened the valve through anterior commissure [39]. Other approaches are supravalvular transverse venotomy without opening the valve [40], T-shaped venotomy [41]. A novel technique of trapdoor internal valvuloplasty has been described by Dr. Tripathi and Ktenidis [42]. After commissure identification, transverse venotomy involving half the circumference is made from the axis of the centre of one commissure to the other, one centimetre above and below the target valve. With the help of specially designed angled retractors, the valve cusps are kept away from the commissural axis. The anterior ends of the two transverse venotomy incisions are connected by a longitudinal venotomy along the more anterior of the two commissures. This creates a trapdoor at the level of target valve. It has the benefits of being technically less demanding and anatomically better defined and physiologically acceptable. The basic aim of all techniques is one, that is, plication of the redundant valve.

3.3.2. External Valvuloplasty. This technique involves transmural suturing through the valve attachment lines without performing a venotomy. It results in narrowing of the commissural angles, thus making the valves competent. Several modifications have been introduced since long-term results have shown it to be less durable repair. Limited anterior plication involves continuous mattress suturing from a point 3 to 4 mm proximal to the valve cusp insertion lines up to the angle of valve cusp insertion [43]. The aim was to reduce the amount of vein dissection and reducing the risk of progressive venous dilatation which occurs in some cases of valvuloplasty. It has promising long-term follow-up results in terms of improved venous refilling and decreased ambulatory venous pressure [43]. In 1991, Gloviczki and colleagues [44] described femoral vein valve repair under angioscopic guidance without performing a venotomy. The angioscope is introduced through the saphenous vein or one of its tributaries and navigated under vision through the common femoral vein to the bifurcation of femoral vein. If found to have primary valvular incompetence, repair of valve is done by external placement of 7–0 polypropylene sutures. Suture is placed lateral to the site of insertion of each valve. The elongated valves are gradually shortened. Valve competency is checked by infusion of irrigation fluid via the angioscope. An external PTFE cuff of size 1 to 1.5 cm width is placed around the site of repair to prevent venous dilatation.

3.3.3. Transcommissural Valvuloplasty. This technique offers the advantage of avoiding venotomy as well as need of an angioscope. Performed in cases of intact but incompetent valves, it is safe, simple, rapid, and multiple valve stations can be repaired at the same setting. An inverted V-shape is formed by the apices of the cusps of bicuspid venous valve. After adventitial dissection and identification of valve station, a through and through transluminal resuspension suture is passed obliquely across the inverted "V", traversing both the cusps near their attachment to the wall. Involvement of both the valve cusps is evident by puckering of the valve attachment lines. Further two to four more interrupted stitches are placed distally, each of them being less deep and less oblique. The last stitch is at one to two mm beyond the point of maximum bulge at the valve station. The aim is to shorten valve cusp length at each end of commissure by nearly 20%. Similar procedure is repeated at the other end of the cusp. Strip test is performed cautiously to check for valve competence. The internal valvuloplasty corrects the valve cusps only without considering the commissural angles while the external valvuloplasty only corrects the commissural angle without considering the valve cusps. The advantage of transcommissural valvuloplasty is that it corrects both the redundant valve cusps as well as commissural angles. The cumulative competency rates of 140 sites were 84% at 12 months, 72% at 24 months, and 59% at 30 months [28]. Median time to failure was 11 to 16 months (range 2–35 months) depending on the criteria used [28]. Among 36 multiple valves repaired, duplex scan revealed 11 failures. All 11 valves were single failures (i.e., only one of the repaired valves in the individual limb failed, with the other(s) remaining competent) [28]. The cumulative competency rate of the transcommissural repair is 59% to 69% depending on reflux criteria used. It is comparable to those reported for internal and external repair [45–47].

3.3.4. Neovalve Reconstruction. The Italian neovalve reconstruction is a technique of creating an antireflux mechanism. In this technique, the femoral vein is exposed via a 10 cm long longitudinal incision on the lateral border of sartorius extending up to 10–15 cm below the inguinal ligament. Intraoperative identification of incompetent valve station is most crucial though duplex and other preoperative tests may be used. A longitudinal or transverse venotomy of 2–3 cm length is performed. With the help of ophthalmic blade or microscissors, the intimal dissection is performed to raise an intimal flap. The depth of dissection depends on the vein wall thickness. A monocuspid or a bicuspid valve can be created in this fashion. The size of flap is properly assessed to prevent valve prolapse in case of excessive width. In a variation to the original technique, Lugli and associates stitched the free edge of the flap to the vein wall by 7/0 suture [16]. This prevents reattachment of the flap to the original vein wall that had resulted in failure of neovalve within a short period after surgery in earlier series. Contraindications to neovalve reconstruction include severely limited ambulation, thrombophilia, bleeding diathesis, severe comorbidity, possibility of other standard techniques like femoral transposition, or valve transplant [16]. Cumulative ulcer healing was 7.7/100

patient-months (16 cases per 206 patient-months) in the first series and 30.7/100 patient-months (20 cases per 65 patient-months) in the second [16]. The cumulative patency rates were 16 cases per 919 patient-months (1.7/100 patient-months) and 21 per 228 patient-months (9.2/100 patient-months), respectively, in the first and second series [16]. Postoperative duplex scan and air plethysmography measurements showed a significant improvement ($P < 0.001$) [48]. Thus, neovalve reconstruction seemed to be effective in restoring femoral competence in postthrombotic reflux.

3.3.5. Prosthetic Venous Valves. The need for prosthetic venous valves arises in cases of end-state chronic deep venous insufficiency afflicted with recurrent or resistant venous ulceration in which the available medical therapy and interventional procedures like superficial venous ablation or perforator surgery have failed to provide any clinical or hemodynamic benefit. Majority of the attempts of prosthetic venous valve repair have not shown good results. A bioprosthetic Portland valve (bicuspid square stent-based venous valve made from small intestinal submucosa) has been studied after percutaneous placement in the sheep external jugular vein [49]. It has 88% patency and competency rate. Valve tilting led to occlusion and valve insufficiency in three experimental animals [49]. Variations have been made to prevent tilting and to provide a longer cusp which is supposed to be more hemodynamic structure. Valve thickening is another problem with the prosthetic valves. Cryopreserved valves are superficial femoral vein containing valve allograft made by Cryo Life, Inc, Kennesaw, Georgia. They can prevent venous reflux up to 125 mmHg of retrograde venous pressure. They may require valvuloplasty at the time of implantation for optimal performance and competency [50]. The cryopreserved valve allografts have failed in early and midterm clinical trial and are not considered suitable for treating DVT [51]. Graft rejection is a concerning issue regarding graft failure. T-cell immunosuppressive drugs like cyclosporine and azathioprine may prevent graft rejection. Another technique of restoring deep venous valve competence involves intussusception of the vein into itself [52]. The bicuspid valve is made by two sutures placed at 180 degree to hold the inner vein wall in correct position. Short-term patency was good with competency rate of 90–100%. But hemodynamic results are not as fair as in the case of native valves. Modifications like thinning of the adventitia and partly of the media to decrease the thickness of these valves have been done and studied in canine model [53]. Problem of valve thrombosis is a limiting factor in prosthetic valve as compared to native valves. Repopulating a decellularized external vein containing valve allograft with donor smooth muscle cells and endothelial cells has been attempted to make the transplant quite similar to an autogenous vein in sheep experiments [54]. 75% of the valves (nine out of twelve) were patent and competent at 12 weeks. Two were affected by the neointimal growth and one had occluded [54]. Use of Z-type stent configuration with metal exoskeleton and a vein containing the valve lining inside has been used. The Z-configuration allows expansion in the area of valve which is

considered essential for proper valve cleansing and long-term function [55].

3.3.6. Axillary Vein Autotransplantation. First described in humans by Taheri in 1982 [56], this procedure is done in cases of deep venous reflux with destroyed valves. A 2-3 cm of axillary vein segment containing a competent valve or a reparable one is removed. The femoral vein is accessed, and the segment containing the incompetent valve is removed. Presence of intraluminal synechiae in the femoral vein near the site of anastomosis requires excision to create a sizeable lumen for proper anastomosis [57]. If the axillary vein valve explant is incompetent (as seen in 40% of the axillary vein explants), a bench repair by transcommissural external valvuloplasty technique is done before anastomosis [37, 38]. With the help of interrupted sutures, the proximal anastomosis of femoral vein with the axillary vein segment is performed. Proximal anastomosis is done earlier than the distal anastomosis as this allows to check for valvular competence and causes distension and lengthening of the axillary vein segment, thus facilitating better distal anastomosis. An external PTFE sleeve is placed over the axillary vein graft and secured in position by adventitial stitches. It prevents future dilatation of the graft segment.

3.3.7. Valve Transposition. It is a technique in which the incompetent venous system with destroyed valves is placed distal to the competent valve. Prerequisite for this procedure is that at least a single axial venous valve in the groin area is competent. Examples include transaction of incompetent femoral vein and reimplantation distal to the competent valve in the profunda femoris vein or distal to the competent great saphenous vein. Similarly, the incompetent profunda femoris vein can be transposed distal to the competent femoral vein valve. From the results of using the ipsilateral great saphenous vein transposition, it has been found to be safe and effective with good mid-term results, especially for pain. For ulcers, the primary success rate was 55% but it increased to 84% with proper surveillance and treatment of secondary insufficiency of the superficial venous system [58].

4. Conclusion

Postthrombotic syndrome is a challenging complication of deep vein thrombosis requiring multimodal approach for appropriate management. Prevention is better than cure holds true in this case. Identification of patients at risk for deep vein thrombosis is essential. Prevention of DVT in these high groups by using mechanical and chemoprophylaxis agents is required to decrease the incidence and complications of postthrombotic syndrome. Though many surgical options have been described, they are performed only at selected centres and are not full proof. The first line and easily available management includes use of graduated compression stockings, pneumatic compression devices, oral and injectable anticoagulants. Surgery or endovascular therapy, if feasible, should be considered complementary to medical management. Venous outflow obstruction is treated earlier than venous reflux. Superficial venous reflux is managed

before treatment of deep venous reflux. Surgical management is a more definitive treatment than the conservative treatment.

Conflict of Interests

There are no conflict of interests in the paper.

References

- [1] A. A. Ashrani and J. A. Heit, "Incidence and cost burden of post-thrombotic syndrome," *Journal of Thrombosis and Thrombolysis*, vol. 28, no. 4, pp. 465–476, 2009.
- [2] S. Raju, "Venous reconstruction in post-thrombotic syndrome," in *Haimovici's Vascular Surgery*, E. Ascher, L. H. Holler, D. E. Strandness, and J. B. Towne, Eds., pp. 1131–1138, Blackwell Publishing, Malden, Mass, USA, 2004.
- [3] S. R. Kahn, H. Shbaklo, D. L. Lamping et al., "Determinants of health-related quality of life during the 2 years following deep vein thrombosis," *Journal of Thrombosis and Haemostasis*, vol. 6, no. 7, pp. 1105–1112, 2008.
- [4] A. A. Ashrani, M. D. Silverstein, T. W. Rooke et al., "Impact of venous thromboembolism, venous stasis syndrome, venous outflow obstruction and venous valvular incompetence on quality of life and activities of daily living: a nested case-control study," *Vascular Medicine*, vol. 15, no. 5, pp. 387–397, 2010.
- [5] J. A. Heit, T. W. Rooke, M. D. Silverstein et al., "Trends in the incidence of venous stasis syndrome and venous ulcer: a 25-year population-based study," *Journal of Vascular Surgery*, vol. 33, no. 5, pp. 1022–1027, 2001.
- [6] E. M. Roumen-Klappe, M. C. Janssen, J. van Rossum et al., "Inflammation in deep vein thrombosis and the development of post-thrombotic syndrome: a prospective study," *Journal of Thrombosis and Haemostasis*, vol. 7, no. 4, pp. 582–587, 2009.
- [7] S. Raju and R. Fredericks, "Venous obstruction: an analysis of one hundred thirty-seven cases with hemodynamic, venographic, and clinical correlations," *Journal of Vascular Surgery*, vol. 14, no. 3, pp. 305–313, 1991.
- [8] S. Raju, "Post-thrombotic syndrome: clinical features, pathology, and treatment," in *The Vein Book*, J. J. Bergan, Ed., pp. 599–608, Elsevier Academic Press, Burlington, Vt, USA, 2007.
- [9] P. Neglén, J. F. Egger III, J. Olivier, and S. Raju, "Hemodynamic and clinical impact of ultrasound-derived venous reflux parameters," *Journal of Vascular Surgery*, vol. 40, no. 2, pp. 303–310, 2004.
- [10] P. Neglén and S. Raju, "Intravascular ultrasound scan evaluation of the obstructed vein," *Journal of Vascular Surgery*, vol. 35, no. 4, pp. 694–700, 2002.
- [11] S. Raju, P. Neglén, P. A. Carr-White, R. K. Fredericks, and M. Devidas, "Ambulatory venous hypertension: component analysis in 373 limbs," *Vascular and Endovascular Surgery*, vol. 33, no. 3, pp. 257–267, 1999.
- [12] J. C. Mayberry, G. L. Moneta, L. M. Taylor Jr, and J. M. Porter, "Fifteen-year results of ambulatory compression therapy for chronic venous ulcers," *Journal of Surgery*, vol. 109, no. 5, pp. 575–581, 1991.
- [13] A. N. Nicolaides, M. Griffin, D. Bond, G. Geroulakos, and E. Kalodiki, "The efficacy of new veinoplus stimulation technology to increase venous flow and prevent venous stasis," *Journal of Vascular Surgery*, vol. 51, no. 3, p. 790, 2010.

- [14] M. Griffin, A. N. Nicolaides, D. Bond, G. Geroulakos, and E. Kalodiki, “The efficacy of a new stimulation technology to increase venous flow and prevent venous stasis,” *European Journal of Vascular and Endovascular Surgery*, vol. 40, no. 6, pp. 766–771, 2010.
- [15] F. Zuccarelli, J. Launay, J. Lemagrex, R. Mollard, P. Fargier, and M. Pujo, “Activation de la pompe musculaire du mollet par électrostimulation Veinoplus®,” *Angéologie*, vol. 57, pp. 48–54, 2005.
- [16] M. Lugli, S. Guerzoni, M. Garofalo, G. Smedile, and O. Maleti, “Neovalve construction in deep venous incompetence,” *Journal of Vascular Surgery*, vol. 49, no. 1, pp. 156–162, 2009.
- [17] A. J. Comerota and P. K. Henke, “An update on etiology, prevention, and therapy of postthrombotic syndrome,” *Journal of Vascular Surgery*, vol. 53, no. 2, pp. 500–509, 2011.
- [18] P. Neglén, “Chronic venous obstruction: diagnostic considerations and therapeutic role of percutaneous iliac stenting,” *Vascular*, vol. 15, no. 5, pp. 273–280, 2007.
- [19] O. Hartung, A. Otero, M. Boufi et al., “Mid-term results of endovascular treatment for symptomatic chronic nonmalignant ilio caval venous occlusive disease,” *Journal of Vascular Surgery*, vol. 42, no. 6, pp. 1138–1144, 2005.
- [20] D. M. Radford and H. S. Walker, “Cross-femoral venous bypass in combination with tumor resection,” *Journal of Surgical Oncology*, vol. 50, no. 2, pp. 136–137, 1992.
- [21] J. Vollmar, “Reconstruction of the iliac veins and inferior vena cava,” in *The Treatment of Venous Disorders*, J. T. Hobbs, Ed., pp. 320–321, MTP Press, London, UK, 1977.
- [22] W. S. Edwards, “A-V fistula after venous reconstruction,” *Annals of Surgery*, vol. 196, no. 6, pp. 669–671, 1982.
- [23] E. A. Husni, “Clinical experience with femoropopliteal venous reconstruction,” in *Venous Problems*, J. J. Bergan and J. S. T. Yao, Eds., pp. 485–491, Yearbook Medical Publishers, Chicago, Ill, USA, 1978.
- [24] P. Halliday, J. Harris, and J. May, “Femoro-femoral crossover grafts (Palma operation): a long -term follow-up study,” in *Surgery of the Veins*, J. J. Bergan and J. S. T. Yao, Eds., pp. 241–254, Grune and Stratton, Orlando, Fla, USA, 1985.
- [25] C. J. Jost, P. Gloviczki, K. J. Cherry Jr et al., “Surgical reconstruction of iliofemoral veins and the inferior vena cava for nonmalignant occlusive disease,” *Journal of Vascular Surgery*, vol. 33, no. 2, pp. 327–328, 2001.
- [26] A. Puggioni and F. Lurie, “Advances in the surgical treatment of postthrombotic syndrome,” *Phlebology*, vol. 14, no. 3, pp. 99–104, 2007.
- [27] D. J. Adam, M. Bello, T. Hartshorne, and N. J. London, “Role of superficial venous surgery in patients with combined superficial and segmental deep venous reflux,” *European Journal of Vascular and Endovascular Surgery*, vol. 25, no. 5, pp. 469–472, 2003.
- [28] S. Raju, M. A. Berry, and P. J. Neglén, “Transcommissural valvuloplasty: technique and results,” *Journal of Vascular Surgery*, vol. 32, no. 5, pp. 969–976, 2000.
- [29] K. A. Rigby, S. J. Palfreyman, C. Beverley, and J. A. Michaels, “Surgery versus sclerotherapy for the treatment of varicose veins,” *Cochrane Database of Systematic Reviews*, vol. 18, no. 4, Article ID CD004980, 2004.
- [30] C. Hamel-Desnos, P. Desnos, J. C. Wollmann et al., “Evaluation of the efficacy of polidocanol in the form of foam compared with liquid form in sclerotherapy of the greater saphenous vein: initial results,” *Dermatologic Surgery*, vol. 29, no. 12, pp. 1170–1175, 2003.
- [31] T. Yamaki, M. Nozaki, S. Iwasaka, M. Goldman, and J. J. Bergan, “Comparative study of duplex-guided foam sclerotherapy and duplex-guided liquid sclerotherapy for the treatment of superficial venous insufficiency,” *Dermatologic Surgery*, vol. 30, no. 5, pp. 718–722, 2004.
- [32] T. Rautio, A. Ohinmaa, J. Perälä et al., “Endovenous obliteration versus conventional stripping operation in the treatment of primary varicose veins: a randomized controlled trial with comparison of the costs,” *Journal of Vascular Surgery*, vol. 35, no. 5, pp. 958–965, 2002.
- [33] F. Lurie, D. Creton, B. Eklof et al., “Prospective randomized study of endovenous radiofrequency obliteration (Closure procedure) versus ligation and stripping in a selected patient population (EVOLVeS Study),” *Journal of Vascular Surgery*, vol. 38, no. 2, pp. 207–214, 2003.
- [34] P. Neglén, “Invasive treatment of post-thrombotic symptoms,” *Phlebology*, vol. 13, no. 3, pp. 163–171, 2006.
- [35] J. T. Christenson, “Postthrombotic or non-postthrombotic severe venous insufficiency: impact of removal of superficial venous reflux with or without subcutaneous fasciotomy,” *Journal of Vascular Surgery*, vol. 46, no. 2, pp. 316–321, 2007.
- [36] K. A. Myers, R. W. Ziegenbein, G. H. Zeng, and P. G. Matthews, “Duplex ultrasonography scanning for chronic venous disease: patterns of venous reflux,” *Journal of Vascular Surgery*, vol. 21, no. 4, pp. 605–612, 1995.
- [37] S. Raju and J. D. Hardy, “Technical options in venous valve reconstruction,” *American Journal of Surgery*, vol. 173, no. 4, pp. 301–307, 1997.
- [38] S. Raju and R. Fredericks, “Valve reconstruction procedures for nonobstructive venous insufficiency: rationale, techniques, and results in 107 procedures with two- to eight-year follow-up,” *Journal of Vascular Surgery*, vol. 7, no. 2, pp. 301–310, 1988.
- [39] R. L. Kistner, “Surgical repair of a venous valve,” *Straub Clinic Proceedings*, vol. 34, pp. 41–43, 1968.
- [40] S. Raju, “Venous insufficiency of the lower limb and stasis ulceration. Changing concepts and management,” *Annals of Surgery*, vol. 197, no. 6, pp. 688–697, 1983.
- [41] V. S. Sottiurai, “Technique in direct venous valvuloplasty,” *Journal of Vascular Surgery*, vol. 8, no. 5, pp. 646–648, 1988.
- [42] R. Tripathi and K. D. Ktenidis, “Trapdoor internal valvuloplasty—a new technique for primary deep vein valvular incompetence,” *European Journal of Vascular and Endovascular Surgery*, vol. 22, no. 1, pp. 86–89, 2001.
- [43] G. Belcaro, A. N. Nicolaides, A. Ricci et al., “External femoral vein valvuloplasty with limited anterior plication (LAP): a 10-year randomized, follow-up study,” *Angiology*, vol. 50, no. 7, pp. 531–536, 1999.
- [44] P. Gloviczki, S. W. Merrell, and T. C. Bower, “Femoral vein valve repair under direct vision without venotomy: a modified technique with use of angioscopy,” *Journal of Vascular Surgery*, vol. 14, no. 5, pp. 645–648, 1991.
- [45] E. M. Masuda and R. L. Kistner, “Long-term results of venous valve reconstruction: a four- to twenty-one-year follow-up,” *Journal of Vascular Surgery*, vol. 19, no. 3, pp. 391–403, 1994.
- [46] S. Raju, R. K. Fredericks, P. N. Neglén, and J. D. Bass, “Durability of venous valve reconstruction techniques for “primary” and postthrombotic reflux,” *Journal of Vascular Surgery*, vol. 23, no. 2, pp. 357–367, 1996.
- [47] M. Perrin, B. Hiltbrand, and J. M. Bayon, “Results of valvuloplasty in patients presenting deep venous insufficiency and recurring ulceration,” *Annals of Vascular Surgery*, vol. 13, no. 5, pp. 524–532, 1999.

- [48] O. Maleti and M. Lugli, "Neovalve construction in postthrombotic syndrome," *Journal of Vascular Surgery*, vol. 43, no. 4, pp. 794–799, 2006.
- [49] D. Pavcnik, B. T. Uchida, H. A. Timmermans et al., "Percutaneous bioprosthetic venous valve: a long-term study in sheep," *Journal of Vascular Surgery*, vol. 35, no. 3, pp. 598–602, 2002.
- [50] P. Neglén and S. Raju, "Venous reflux repair with cryopreserved vein valves," *Journal of Vascular Surgery*, vol. 37, no. 3, pp. 552–557, 2003.
- [51] M. C. Dalsing, "Artificial venous valves : an ongoing quest to treat end-stage deep venous insufficiency," *Phlebology*, vol. 14, no. 2, pp. 80–85, 2007.
- [52] N. M. Wilson, D. L. Rutt, and N. L. Browse, "In situ venous valve construction," *British Journal of Surgery*, vol. 78, no. 5, pp. 595–600, 1991.
- [53] M. S. Rosenbloom, J. J. Schuler, R. A. Bishara, S. G. Ronan, and D. P. Flanigan, "Early experimental experience with a surgically created, totally autogenous venous valve: a preliminary report," *Journal of Vascular Surgery*, vol. 7, no. 5, pp. 642–646, 1988.
- [54] O. E. Teebken, C. Puschmann, T. Aper, A. Haverich, and H. Mertsching, "Tissue-engineered bioprosthetic venous valve: a long-term study in sheep," *European Journal of Vascular and Endovascular Surgery*, vol. 25, no. 4, pp. 305–312, 2003.
- [55] F. Lurie, R. L. Kistner, B. Eklof, and D. J. Kessler, "Mechanism of venous valve closure and role of the valve in circulation: a new concept," *Journal of Vascular Surgery*, vol. 38, no. 5, pp. 955–961, 2003.
- [56] S. A. Taheri, L. Lazar, S. Elias, P. Marchand, and R. Heffner, "Surgical treatment of postphlebitic syndrome with vein valve transplant," *The American Journal of Surgery*, vol. 144, no. 2, pp. 221–224, 1982.
- [57] S. Raju, P. Neglén, J. Doolittle, and E. F. Meydreich, "Axillary vein transfer in trabeculated postthrombotic veins," *Journal of Vascular Surgery*, vol. 29, no. 6, pp. 1050–1062, 1999.
- [58] J. M. Cardon, A. Cardon, A. Joyeux et al., "Use of ipsilateral greater saphenous vein as a valved transplant in management of post-thrombotic deep venous insufficiency: long-term results," *Annals of Vascular Surgery*, vol. 13, no. 3, pp. 284–289, 1999.



The Scientific
World Journal

Hindawi Publishing Corporation
<http://www.hindawi.com>
Volume 2014



Gastroenterology
Research and Practice

Hindawi Publishing Corporation
<http://www.hindawi.com>
Volume 2014



MEDIATORS
of
INFLAMMATION

Hindawi Publishing Corporation
<http://www.hindawi.com>
Volume 2014



Journal of
Diabetes Research

Hindawi Publishing Corporation
<http://www.hindawi.com>
Volume 2014



Disease Markers

Hindawi Publishing Corporation
<http://www.hindawi.com>
Volume 2014



Journal of
Immunology Research

Hindawi Publishing Corporation
<http://www.hindawi.com>
Volume 2014



PPAR Research

Hindawi Publishing Corporation
<http://www.hindawi.com>
Volume 2014



Hindawi

Submit your manuscripts at
<http://www.hindawi.com>



International Journal of
Endocrinology

Hindawi Publishing Corporation
<http://www.hindawi.com>
Volume 2014



BioMed
Research International

Hindawi Publishing Corporation
<http://www.hindawi.com>
Volume 2014



Journal of
Ophthalmology

Hindawi Publishing Corporation
<http://www.hindawi.com>
Volume 2014



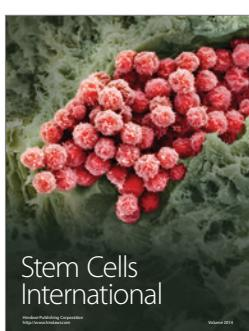

Stem Cells
International

Hindawi Publishing Corporation
<http://www.hindawi.com>
Volume 2014



eCAM
Evidence-Based
Complementary and
Alternative Medicine

Hindawi Publishing Corporation
<http://www.hindawi.com>
Volume 2014



Journal of
Obesity

Hindawi Publishing Corporation
<http://www.hindawi.com>
Volume 2014



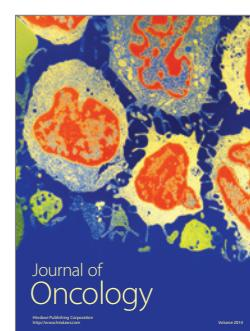

Journal of
Oncology

Hindawi Publishing Corporation
<http://www.hindawi.com>
Volume 2014



Computational and
Mathematical Methods
in Medicine

Hindawi Publishing Corporation
<http://www.hindawi.com>
Volume 2014



Behavioural
Neurology

Hindawi Publishing Corporation
<http://www.hindawi.com>
Volume 2014



Parkinson's
Disease

Hindawi Publishing Corporation
<http://www.hindawi.com>
Volume 2014



AIDS
Research and Treatment

Hindawi Publishing Corporation
<http://www.hindawi.com>
Volume 2014



Oxidative Medicine and
Cellular Longevity

Hindawi Publishing Corporation
<http://www.hindawi.com>
Volume 2014