

## *Retraction*

# **Retracted: Interventional Treatment of Bronchiectasis Macrosomia Based on Multirow CT Tomography Monitoring**

### **Journal of Healthcare Engineering**

Received 5 December 2023; Accepted 5 December 2023; Published 6 December 2023

Copyright © 2023 Journal of Healthcare Engineering. This is an open access article distributed under the Creative Commons Attribution License, which permits unrestricted use, distribution, and reproduction in any medium, provided the original work is properly cited.

This article has been retracted by Hindawi, as publisher, following an investigation undertaken by the publisher [1]. This investigation has uncovered evidence of systematic manipulation of the publication and peer-review process. We cannot, therefore, vouch for the reliability or integrity of this article.

Please note that this notice is intended solely to alert readers that the peer-review process of this article has been compromised.

Wiley and Hindawi regret that the usual quality checks did not identify these issues before publication and have since put additional measures in place to safeguard research integrity.

We wish to credit our Research Integrity and Research Publishing teams and anonymous and named external researchers and research integrity experts for contributing to this investigation.

The corresponding author, as the representative of all authors, has been given the opportunity to register their agreement or disagreement to this retraction. We have kept a record of any response received.

### **References**

- [1] D. Lu, W. Chai, X. Gao, and X. Yan, "Interventional Treatment of Bronchiectasis Macrosomia Based on Multirow CT Tomography Monitoring," *Journal of Healthcare Engineering*, vol. 2021, Article ID 9116765, 12 pages, 2021.

## Research Article

# Interventional Treatment of Bronchiectasis Macrosomia Based on Multirow CT Tomography Monitoring

DongDong Lu <sup>1</sup>, Wenshu Chai <sup>1</sup>, Xue Gao <sup>2</sup>, and Xue Yan <sup>1</sup>

<sup>1</sup>Department of Respiratory Medicine, The First Affiliated Hospital of Jinzhou Medical University, Jinzhou, Liaoning 121000, China

<sup>2</sup>Department of Ophthalmology, The First Affiliated Hospital of Jinzhou Medical University, Jinzhou, Liaoning 121000, China

Correspondence should be addressed to Xue Yan; [yanxue@jzmu.edu.cn](mailto:yanxue@jzmu.edu.cn)

Received 28 September 2021; Revised 3 November 2021; Accepted 5 November 2021; Published 9 December 2021

Academic Editor: Gu Xiaoqing

Copyright © 2021 DongDong Lu et al. This is an open access article distributed under the Creative Commons Attribution License, which permits unrestricted use, distribution, and reproduction in any medium, provided the original work is properly cited.

We present in this paper an in-depth study and analysis of bronchiectasis haemoptysis by multirow CT tomography and a multifaceted treatment and analysis of the interventions monitored by the scan. Although coronary CT is of great clinical value in the diagnosis and monitoring of coronary artery disease, the potential radiation damage caused by coronary CT should not be underestimated because CT imaging is based on X-rays and the actual effective dose is 5–30 mSv, which is reported in the literature to be high when using conventional imaging modalities for coronary CT. Although there is no direct evidence of a definite causal relationship between X-ray exposure during CT examinations and tumorigenesis, theoretically, even small doses of radiation exposure may pose some potential health risk. Therefore, in clinical practice, coronary CT examinations should be performed in strict compliance with the radiation protection rule “as low as reasonably achievable” (ALARA) recognized by the radiation industry. For longitudinal openings in the range of 0° to 59° and transverse openings in the range of 0° to 44°, the CB2 catheter is significantly more stable than the MIK catheter, and for longitudinal openings in the range of 60° to 119° and transverse openings in the range of 0° to 44°, the CB2 catheter is more stable than the MIK catheter. For longitudinal openings from 0° to 120° and lateral openings from 45° to 90°, there was no significant difference in cannulation stability between the CB2 and MIK catheters. There was a potential tendency for MIK cannulation stability to be higher than CB2 for longitudinal openings in the range of 120° to 180° and lateral openings in the range of 45° to 90°, but there was no significant difference.

## 1. Introduction

The bronchial artery (BA) is the main trophoblastic vessel of the lung, which delivers blood to the trachea, extra- and intrapulmonary airways, supporting tissues, nerves, oesophagus, lymph nodes, and visceral pleura, and has numerous and cumbersome anastomosing structures with various capillaries at the end of the pulmonary arterial. It is involved during various congenital and acquired conditions in humans, congenital diseases such as bronchopulmonary isolation and pulmonary venous pressure syndrome, and acquired disorders such as tumours and inflammatory diseases [1]. Because of the significant angiogenic potential of BA, bronchial arteries thicken, twist, and increase blood flow in these conditions, making bronchial circulation

a common source of haemoptysis. Given the degree of dilatation that can be achieved in the bronchial arteries, haemoptysis is often substantial and highly fatal, and its severity and natural course are clinically unpredictable [2]. The most common causes of haemoptysis in our country are mainly tuberculosis (active or its sequelae), bronchiectasis, primary bronchial carcinoma, hematogenous lung abscess, and less frequent etiologist such as chronic pneumonia, bronchial artery-pulmonary artery fistula due to pulmonary embolism, coronary artery-bronchial artery fistula, and rupture of aortic aneurysm [3]. Recently, most scholars believe that either primary or metastatic lung cancer is generally supplied by BA, which is the most common and important responsible vessel involved in lung cancer, while the pulmonary artery does not participate in blood supply,

and only a few reports can have pulmonary circulation to participate in lung cancer blood supply [4]. In contrast, intermediate and advanced central lung cancer is a common and frequent disease, and their morbidity and mortality rates are extremely high. Bronchopulmonary sequestration and pulmonary venous pressure syndrome acquired diseases such as tumours and inflammatory diseases. The confirmation of the diagnosis is mainly based on imaging methods, and the treatment relies mainly on bronchial artery embolization. Therefore, it is crucial to understand the changes in BA to the chest (especially for tumour surgery). In addition, in patients with acute and severe haemoptysis who are considered for bronchial artery embolization, the anatomy of the bronchial arterial system must be understood for accurate and safe embolization [5]. In the past, evaluation of the bronchial circulation usually required invasive imaging with angiography to determine the location of the haemorrhage, which was limited by the fact that the origin, number, coaptation, course, diameter, and course of BA varied from person to person and textbook descriptions of the bronchial arteries were rather superficial and not carefully depicted, which limited their clinical use because of the obvious invasiveness, high surgical risk, high cost, and lack of stereoscopic images.

Haemoptysis is one of the many symptoms of lung disease and usually refers to bleeding from the trachea, bronchi, their branches, and lung tissue below the laryngopharynx, as well as the process of coughing up the airways. Haemoptysis of between 300 and 600 mL or more in a day is usually specified as macrohaemoptysis, and the mortality rate of conservatively treated macrohaemoptysis exceeds 50%. Recurrent small amounts of haemoptysis, with a duration of more than 3 days and average daily haemoptysis of more than 100 mL, are considered clinically significant [6]. Both occasional small amounts of blood in the sputum and life-threatening large amounts of coughing can cause some psychological stress and burden on the patient's life. Because haemoptysis can be life-threatening and affect the patient's quality of life, it is especially important to clarify its aetiology and the mechanism of its development, especially to show the anatomy of the responsible vessels associated with haemoptysis and its relationship with the lesion, which is crucial for the early intervention of those patients with haemoptysis whose medical treatment is unsatisfactory and who cannot tolerate surgical procedures. In recent years, with the rapid development of CT imaging equipment, the display of microstructures has reached the millimetre level; coupled with the continuous improvement of CT-related postprocessing technology, CTA has been recognized by increased physicians because of its powerful spatial display capability, especially for microvascular lesions, which can show the origin and course of dilated bronchial arteries and the relationship between vessels and lesions. It can also show whether there is extrapulmonary circulation involved in the haemoptysis supply so that the responsible vessels for the haemoptysis can be detected in a one-stop scan.

Bronchiectasis can be classified as congenital or secondary, congenital due to congenital bronchial dysplasia or

other genetic disorders (e.g., pulmonary cystic fibrosis and congenital chondrodysplasia) and secondary due to recurrent bronchial infections and bronchial obstruction. The typical clinical presentation of bronchiectasis is frequent cough and profuse sputum production. Bronchial infections are the most common cause of bronchiectasis, and chronic inflammation leads to hypertrophy, distortion, and aneurysm formation in the bronchial arteries. Haemoptysis due to bronchiectasis occurs inconsistently, ranging from small amounts of sputum and blood to large amounts of haemoptysis, with approximately 50%–70% of patients having varying degrees of haemoptysis. In clinical practice, small amounts of haemoptysis tend to stop on their own after symptomatic treatment; if major haemoptysis occurs, it can lead to death due to ventricular rest or haemorrhagic shock, seriously endangering the patient's life. Vascular malformations are a common cause of haemoptysis and can be caused by congenital vascular malformations (e.g., congenital venous fistula), long-term chronic inflammatory infections, trauma, and diseases such as vasculitis. As the pressure in the pulmonary bronchial artery is higher than that in the pulmonary artery and pulmonary vein, rupture of the vessel occurs in the malformed vessel due to obstruction of blood flow leading to haemoptysis.

## 2. Related Work

The lungs are supplied with blood by two separate vascular systems, the bronchial arteries and the pulmonary arteries [7]. The pulmonary arteries supply 99% of the blood to the lungs, carry hypoxic blood at low pressure, and are involved in gas exchange in the alveolar capillaries; the bronchial arteries, on the other hand, carry oxygenated blood to the lungs at six times the pressure of the pulmonary arteries [8]. The bronchial arteries also provide the blood supply to the supporting structures of the lungs but are not generally involved in gas exchange [9]. The bronchial arteries coincide with the pulmonary arteries at the level of the alveoli and respiratory fine bronchi through several microvessels. In the fourth week of embryonic development, the 4th aortic arch gives off peribranchial vascular reticular tissue, which supplies the trachea and bronchi, and pulmonary vascular reticular tissue, which supplies the lung parenchyma [10]. Subsequently, the ventral root of the 6th aortic arch grows downward from the aortic bulb and fuses with the vascular network that grows dorsally from the pulmonary vascular reticular tissue to form the pulmonary arteries [11]. Thus, the primitive blood supply of the pulmonary vascular reticular tissue is transformed into the newly formed pulmonary artery, and the dorsal aortic vessels degenerate to form bronchial arteries. In early embryonic life, arteries of different origins on the pulmonary buds are connected to a common capillary network, and these capillary networks later differentiate into different arteries within and outside the lung that may remain connected to each other; that is, there are anastomoses between the pulmonary arteries and vessels of the body circulation, such as the bronchial arteries, these anastomosing branches are located in the bronchial wall, the pulmonary artery wall, and the pulmonary pleura,

and during embryonic development, the pulmonary circulation must obtain blood through anastomosing branches with the body circulation and for gas exchange [12]. However, after birth, the body circulation has only bronchial arteries supplying blood to the intrapulmonary bronchi, and there are also many traffic branches between the bronchial arteries and pulmonary vessels at the capillary and pre-capillary levels, which become completely occluded as potential traffic after birth. The interaction between the two circulations through these anastomoses can result in both anatomic developmental abnormalities, that is, vascular malformations and so on, and anatomic snow remodelling, which can lead to altered hemodynamics.

In the past decade or so, with the rapid development of multilayer spiral CT technology, especially with the introduction of 64-layer and later 128-layer, 256-layer, and 320-layer CT, the temporal resolution and z-axis coverage of CT equipment have been greatly improved, making the image quality and diagnostic efficacy of coronary CTA reliably guaranteed. Literature reports have shown that the sensitivity of multilayer spiral CT coronary CTA is 82%–99%; the specificity is 93%–98% and has a high negative predictive value (95%–100%) compared with conventional coronary angiography, suggesting that coronary CTA has a very efficient and credible clinical value for the diagnosis and exclusion of coronary artery disease [13]. Physical examination is usually the first examination for patients, and by taking a detailed history and performing a thorough physical examination, the patient's condition can be quickly grasped and provide key clues for diagnosis [14]. At the time of intake, it is necessary to ask if there is a history of infection, respiratory system diseases, gastrointestinal symptoms, and bleeding disorders. The physical examination requires a detailed examination of areas such as the nose and throat [15]. The diagnosis of haemoptysis requires attention to differentiate haemoptysis from gastrointestinal bleeding and upper respiratory bleeding. Since upper respiratory and upper gastrointestinal bleeding can also be aspirated into the trachea and expelled from the mouth, it is easy to misdiagnose the same symptoms as haemoptysis. Gastrointestinal bleeding is usually dark red, often mixed with food debris, and is accompanied by nausea and vomiting [16].

Treatment for haemoptysis should be tailored to the cause, the patient's condition, and medical resources. The principles of emergency treatment for patients with haemoptysis are to keep the airway open and isolate the source of bleeding. The clinical first aid measures are to first clear the airway and encourage the patient to remove the blood in the airway by coughing to avoid asphyxia; otherwise, it is easy to cause hypoxemia due to respiratory distress, and tracheal intubation is needed immediately if the patient has respiratory distress. While clearing the blood in the airway, isolation of the source of bleeding is also needed to prevent blood clots from blocking the airway and affecting the patient's breathing. While carrying out the above emergency management measures, simultaneous treatment with haemostatic drugs can be used to speed up the formation of clots by reducing the blood flow rate and activating clotting factors. Also, in terms of care, patients with massive

haemoptysis are asked to remain bedridden to avoid the aggravation of bleeding due to activity. Those with respiratory distress can be treated in a semirecumbent position and given oxygen.

### 3. Analysis of Bronchiectasis Macrohaemoptysis Monitored by Multirow CT Tomography

*3.1. Multirow CT Tomography Monitoring Design for Large Bronchial Dilatation.* After obtaining informed consent from the study subjects, 203 inpatients, aged 45–80 years, eligible for macrohaemoptysis from December 2019 to December 2020 in our hospital were selected according to the inclusion criteria. Each group of patients underwent bronchial artery embolization, and the bronchial artery embolus was a nonantigenic, absorbable medical gelatin sponge. Some of the study subjects used spring boluses with gelatin sponges. Inclusion criteria were as follows: generally, haemoptysis of  $\geq 500$  ml per day or more than 100 ml at one time was considered as massive haemoptysis [17]. The most common causes of haemoptysis are mainly pulmonary tuberculosis, bronchiectasis, primary bronchial carcinoma, blood-borne lung abscess, mycotoxin, and so on. The rare causes are chronic pneumonia, bronchial artery-pulmonary fistula caused by pulmonary embolism, coronary artery-bronchial fistula, arterial fistula, rupture of aortic aneurysm, and so on. In this trial, patients with daily haemoptysis  $>500$  ml or haemoptysis more than 100 ml at one time, where the aetiology included pulmonary tuberculosis, bronchiectasis, vascular malformation, and pulmonary tumour, were selected, and the above-included subjects were diagnosed by a combination of clinical manifestations, laboratory tests, chest CT, and bronchial artery CTA. The vessels responsible for haemoptysis were all bronchial arteries treated with BAE. Exclusion criteria include patients with autoimmune diseases, severe hepatic, renal insufficiency, acrombolic diseases, and preoperative transfusion.

All patients underwent routine blood, coagulation, liver and kidney function, cardiac enzymology, calcitonin, electrolytes, CT scan of the chest, and CTA of the bronchial artery. Bronchial arteriography and BAE treatment: the CTA results of the bronchial arteries of the patients need to be read carefully before the procedure to understand the condition of the lesions and to clarify the location of the responsible vessels. After disinfection of the right inguinal region, local anaesthesia was performed, and the 5F vascular sheath was placed through a modified Salinger's procedure, and the 5F C3, 5F MiK, and 5F VERT catheters were introduced separately before the DSA machine fluoroscopy bronchial arteriography was performed. The diluted injection was injected through a high-pressure syringe, and angiography was performed. The responsible vessel was identified, and its alignment, diameter, terminal blood supply, and relationship with the surrounding vessels were observed. After identification of the responsible vessel, a step-by-step embolization of the diseased vessel was performed using microcatheter superselective angiography. The degree of embolization was determined by the presence

of slowed blood flow or contrast spillage in the responsible vessel. After embolization is complete, the responsible vessel is again contrasted with iontophoresis injection, and successful embolization is judged by the fact that the terminal vessel is no longer visible. The patient was monitored throughout the procedure for cardiac, blood pressure, and finger pulse oxygen monitoring, and changes in vital signs and changes in subjective sensation were monitored [18]. After the procedure is completed, the puncture site is compressed for 15 minutes to stop bleeding, and the puncture site is bandaged with pressure. After returning to the ward, the patient needs to be placed in a flat position while the punctured limb is braked for 12 hours, and internal haemostasis and symptomatic treatment are required in case of bleeding, as shown in Figure 1.

Haemoptysis has numerous causes, not only respiratory diseases but also circulatory, hematologic, and traumatic diseases. The main underlying diseases of haemoptysis in our country include mainly bronchiectasis, pulmonary infections (tuberculosis, varicella, and other infections), and lung cancer. Another major underlying disease in Western countries is cystic fibrosis, which has ethnically inherited characteristics. Other rare underlying diseases include 5 areas: bronchopulmonary arteriovenous fistula, pulmonary isolation, ideology's disease (a rare submucosal arterial vasculopathy), anomalous somatic arteries supplying the basal segment of the normal lower lung, and true pulmonary aneurysms. Somatic arterial compensatory includes chronic pulmonary embolism, various congenital heart diseases such as tetralogy of Fallot, ventricular septal defect, patent ductus arteriosus, and pulmonary artery agenesis and pulmonary vein atresia; pulmonary contusions, stab wounds, rib fractures, postlung puncture biopsy, postradiofrequency ablation of lung tumours and postright heart catheterization chronic smoking haemoptysis; other rare diseases, such as pneumoconiosis, ruptured thoracic aortic aneurysm, idiopathic pulmonary hypertension, pulmonary endometriosis, and pulmonary-renal haemorrhagic syndrome.

The goal of minimally invasive techniques is to accomplish the same surgical results as traditional surgery, but with better visual detail, less tissue trauma, and smaller incisions. The advantages of minimally invasive techniques include less tissue damage (presumably with less probability of pain and inflammation), less perioperative bleeding, less need for postoperative analgesia, faster recovery of normal function, shorter hospital stays, and less reliance on rehabilitation. However, minimally invasive surgery cannot be performed in the presence of certain conditions, such as hemodynamic instability, sepsis, and coagulation disorders. In the past, the assessment of bronchial circulation usually requires invasive imaging of angiography to determine the location of bleeding because the origin, number, coin-tervention, course, diameter, and course of BA vary from person to person. The minimally invasive surgical technique involves the surgeon entering the patient from the dorsal side of the thoracolumbar segment, separating the spinal muscles at the location of the lesion, using a Casper cervical retractor to open and secure the wound, endoscopic access to the wound, endoscopic imaging to visualize the surgical

site, and a long-necked microscraper to perform a hemisection of the intervertebral foramen for spinal cord decompression. Disc herniation/extrusion and subsequent spinal cord compression are common causes of clinical motor deficits in dogs. Chronic disc herniation is more severe because the disc herniation may be hard and dense and often adheres to the dura and intervertebral venous plexus. These factors make removal by conventional surgical methods difficult while increasing the risk of medically induced spinal cord injury and venous sinus bleeding. Minimally invasive techniques offer a way to treat chronic disc herniations as well as remove some of the remaining disc material left in the interspace while reducing spinal cord manipulation and allowing for nerve root inspection. Retrospective studies have demonstrated the feasibility of this technique, as shown in Figure 2.

The line generator is mainly connected to the cathode electron generator by a high-voltage power supply to generate high-voltage electrons. Electrons collide with the anode tungsten target under the acceleration of high pressure, and about 1% of its kinetic energy is converted into X-rays. The generator is divided into two types of fixed and rotating anode tubes, with the long axis of the fixed tube parallel to the detector and the long axis of the rotating tube perpendicular to the detector. Fixed and rotating anodes are used in different generations of CT. Collimators are used in CT to ensure good image quality and to reduce unnecessary radiation doses to the patient. The collimator is used to limit the angular distribution of radiation reaching the detector assembly and serves to spatially position it. It consists of a set of collimator blades made of highly absorbent material such as tungsten or molybdenum. The openings of these vanes are adjusted according to the selected slice width and the size and position of the focal spot. The slice thickness of a single layer CT is defined. The filter serves to constrain the X-rays emitted by the X-ray tube into a hard beam of uniform energy distribution. It is used to remove soft X-rays and low energy X-rays that radiate and scatter doses strongly to the patient but have less effect on the detection signal. Flat filters made of copper or aluminium are placed between the X-ray source and the patient. They allow a uniform distribution of the X-ray spectrum over the entire field of view. Since the cross section of the patient is mostly elliptical, these filters are thinner in the middle and thicker at the edges, making them hardly attenuate the radiation in the centre and have a strong signal at the periphery. In some machines, comb collimators near the detector array are used to reduce the effective detector element width and thus increase the achievable geometric resolution [19]. Detectors are energy conversion devices; their role is to detect analog signals for digital-to-analog signal conversion, converting analog signals to digital signals. The most important characteristics of detectors are high conversion efficiency, stability, fast response, and accuracy. Detectors are generally classified as gas detectors and solid-state detectors.

Selective bronchial arteriography, with its high spatial resolution, clearly shows the main trunk of the bronchial arteries and their branches, and it is worth emphasizing the digital subtraction angiography DSA technique, which has

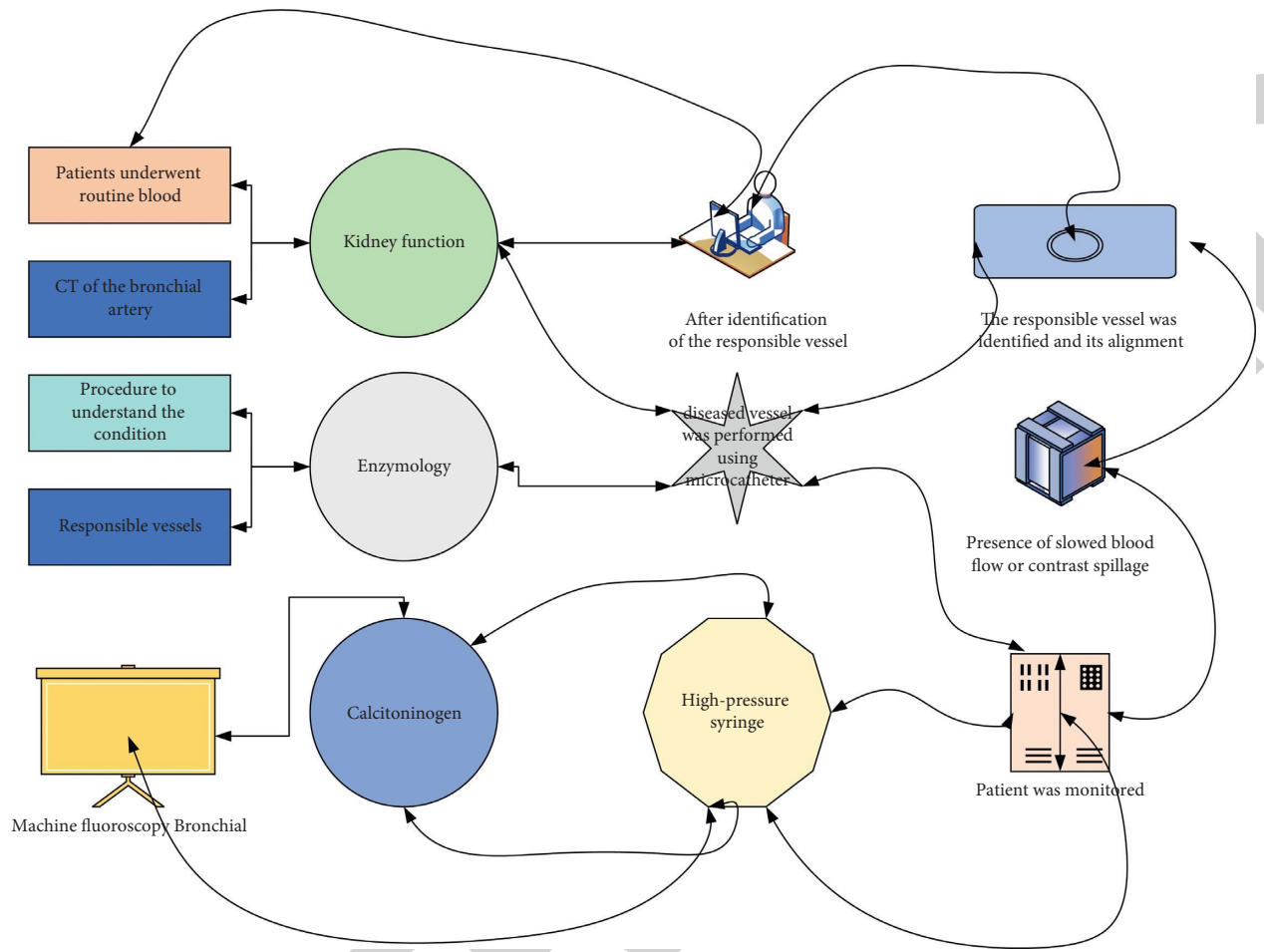

FIGURE 1: CT tomography monitoring framework.

been the gold standard in the in vivo study of bronchial arteries. Because haemoptysis can be life-threatening and affect the quality of life of patients, it is particularly important to understand its aetiology and the mechanism of its development. To show clearly the anatomy of the responsible blood vessels related to haemoptysis and its relationship with the disease is not effective for those medical treatments. Early interventional treatment of ideal patients with haemoptysis who cannot tolerate surgery is very important. It has obvious advantages in the direction of interventional treatment; for example, BAE, which is considered the main method of haemostasis in cases where medical treatment is ineffective and surgical procedures cannot be tolerated, is increasingly recognized clinically because of its rapid haemostasis, quick recovery, definite efficacy, and minimal trauma. DSA, as a confirmatory means of BAE, is considered the gold standard for the diagnosis of the vessel responsible for haemoptysis, and after clarifying the vessel responsible for haemoptysis, timely treatment with BAE treatment is very important for patients with haemoptysis. However, when selective bronchial arteriography is performed to reveal all bronchial arteries and some nonbronchial body arteries involved in the blood supply of the disease, the operation time, contrast dosage, and radiation dose are increased, which may lead to suboptimal intervention or

secondary interventions if they are not detected or missed in time.

**3.2. Experimental Design of Interventions for Bronchiectasis Macrosomia.** CT bronchial arteriography: all patients must have 4 cardiac leads attached to the anterior chest wall in a standard position and a localization and enhancement scan performed after the normal appearance of heart rate. The scope of the scan is generally from top to bottom, from the entrance of the thorax to the level of the lumbar I vertebrae, and from the foot side to the head side. The scan parameters were tube ball voltage 80–120 kV (conventional 120 kV), current 250 mAs (increase milliamperes for body mass index over 28), layer thickness 1.0 mm, layer spacing 1.0 mm, and rotation speed 0.27 s; tiopramide (370 mg/ml) was injected via the anterior elbow vein and the total amount varied according to the patient’s body mass (body mass ≤70 kg). Monitoring was started with a 15 s delay after drug injection, the scan was started when the region of interest reached the triggerable threshold, and the patient was instructed to hold his breath at the same time. The pitch of the chest biphasic enhanced CT is 0.16, the current is 250 mAs, the tube voltage is 120 kV, the matrix is 512 × 512, and the frame speed is 0.27 s/week. Tiopramide (370 mg/ml) was injected via the

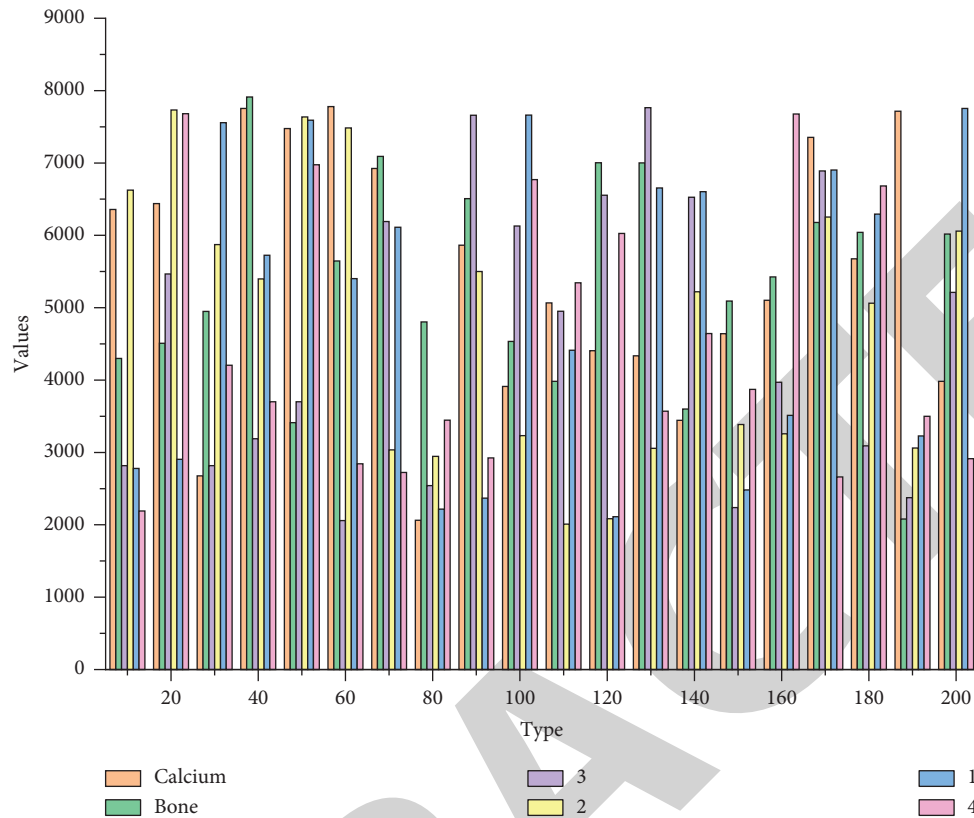

FIGURE 2: Bronchial dilatation macromonitoring.

anterior elbow vein and scanned from the level of the cervical 7 to lumbar I vertebrae, from the cephalad side to the pedicle side. The scan was started when the area of interest reached the triggerable threshold, and the patient was simultaneously instructed to hold his breath. At the end of the scan, the original image was reconstructed in the background, and the image layer thickness and layer spacing were 1.0 mm.

The degree of haemoptysis caused by bronchiectasis is inconsistent, from a small amount of sputum to a large amount of haemoptysis, and about 50%–70% of patients have different degrees of haemoptysis. Bronchial arteries originating from the thoracic aorta or intercostal arteries between the levels of the thoracic 5 and thoracic 6 vertebrae were coded as in situ arteries, and those originating beyond the expected level of origin (i.e., outside the descending aorta at levels T5 to T6) or from branch vessels of the thoracic aorta were coded as anomalous or ectopic openings, as shown in Figure 3.

CT has largely overturned traditional angiographic techniques. CT has been increasingly used in a wide range of clinical scenarios because it is noninvasive and easily accessible, combined with low radiation dose capacity and low noise, and provides good detail to determine the location and nature of lesions, driven by advances in technology and data showing improved results, and there is now a growing body of evidence that continues to refine and support the central role of CT in clinical care. The clinical application of CT is now gradually expanding to many noncoronary

cardiovascular diseases and can demonstrate the spatial anatomy and lesion characteristics of BA from a variety of angles quite perfectly due to the good submillimetre isotropic spatial resolution and contrast resolution, which allows multiplanar reconstruction in any plane; also, CT relies on timed, fast volume scans with an open scanning field and wide availability. The ability to acquire images continuously during the first circulation venous contrast through the vessel of interest allows visualization of the aorta and other vascular systems such as pulmonary arteries, veins, and adjacent parenchymal organs in a single scan, aiding in the diagnosis and identification of other pathologies that may explain nonspecific symptoms.

Because of the realistic morphology and colour of VR, its display is closer to the anatomical structure, and it can image various arterioles, soft tissues, and bone structures in three dimensions, so it can not only visually and three-dimensionally display the origin and opening position of BA but also display the three-dimensional relationship between bronchial arteries and adjacent surrounding tissues in multiple angles and directions and restore the overall shape of bronchial arteries and their course, which can provide exquisite anatomical images, but it has a high demand on the intravascular diameter and contrast injection pressure, flow rate, and concentration. In this group, 17 cases of MPR + VR could not identify the origin of BA, and only 108 branches of BA alignment could be completely displayed, which was considered to be related to its small diameter (1~2 mm), tortuous alignment, and insufficient filling of contrast agent

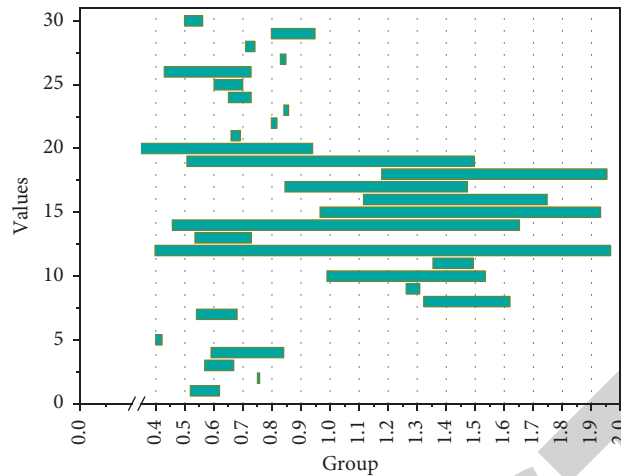

FIGURE 3: Results of display of bronchial artery origin.

in the diameter, resulting in a reduced display of bronchial arteries; it may also be because the post-VR cutting operation process is very complicated and related to the operator's handling, and once the wrong identification is made, it is very easy to cut off the relevant [20]. Therefore, it is important to be careful during the postcropping process and to focus on the cross-axis images.

CPR is a special form of 2D reconstruction, which is of great significance for tracing the panoramic view of the BA, showing the curved vessels clearly by "spot seeding" and observing the contrast filling in the lumen. However, the accuracy and objectivity of the image are dependent on the image processor, and the wall may be jagged if the lines are not smooth. There were 8 cases in our group in which the origin of BA could not be determined by MPR + CPR, which may be related to the fact that BA is slenderer or the patient's respiratory and heart rate artifacts produce artifacts on BA.

Xu Xiaoping performed FIB and D-dimer assays on 150 patients with non-small-cell lung cancer grouped and found that the levels of FIB and D-dimer were significantly higher in the group with lung cancer complicated by pulmonary artery embolization than in the group with lung cancer and the levels of both substances were significantly higher in lung cancer patients than in healthy controls. BAE injects embolic material into the bronchial artery to occlude the vessel, generally by directly blocking the rupture of the vessel and haemostasis or by reducing pressure and blood flow in the distal vessel, which contributes to platelet aggregation at the distal rupture to form a thrombus to seal the rupture. In malformed blood vessels, the blood flow is blocked and the blood vessels rupture causing massive haemoptysis. In the present study, both FIB and D-dimer increased significantly in patients after surgery compared to preoperative levels, and the concentrations were positively correlated with the efficacy of surgery, suggesting that surgery in BAE activates the coagulation system and thrombus formation contributes to sealing the ruptured vessel, which is positively correlated with the efficacy of surgery. The results of this study indicate that fibrinogen and D-dimer concentrations can be used as clinical indicators to assess recurrent haemoptysis after BAE

surgery, which has the advantages of being rapid, accurate, and inexpensive, does not require moving the patient, and is suitable for wide clinical application, as shown in Figure 4.

FIB and D-dimer can be detected by blood collection, which is simple to obtain and does not pose a serious risk to patients [21]. If FIB and D-dimer can be used to evaluate postoperative recurrent haemoptysis, with their advantages of simplicity, minimally invasive, and safety, clinicians can be guided to intervene promptly in patients at risk of recurrent haemoptysis and improve the cure rate. In this study, we found that patients' FIB and D-dimer concentrations were significantly higher after surgery compared with those before surgery, while there were significant differences between different efficacy groups, and the concentrations in the superior group were significantly higher than those in the poor group, indicating that both substances can be used as effective indicators to evaluate the effect of BAE.

## 4. Analysis of Results

**4.1. CT Tomography Monitoring Performance Results.** The bronchial arterial circulation has significant interindividual variability. The origin of the BA is thought to be either at the T5 and T6 vertebral levels of the descending aorta in the case of an in situ origin or at the level of a branch vessel from the thoracic aorta in the case of an ectopic origin, in addition to the expected origin (i.e., other than the T5 to T6 level of the descending aorta). Bronchial ectopic arteries originate most frequently from the thoracic aorta, aortic arch, subclavian artery, cephalic trunk, internal thoracic artery, and coronary arteries. For patients with haemoptysis exceeding 100 ml at a time, the causes include tuberculosis, bronchiectasis, vascular malformations, and lung tumours. The above-included subjects were diagnosed with comprehensive clinical manifestations, laboratory examinations, chest CT, and bronchial artery CTA. A total of 13 bronchial ectopic arteries were presented in the tumour group of this study, including 7 on the right and 6 on the left. Although the type VI BA was only 4.0%, it is critically important for finding BA during interventional procedures and plays a guiding role to avoid



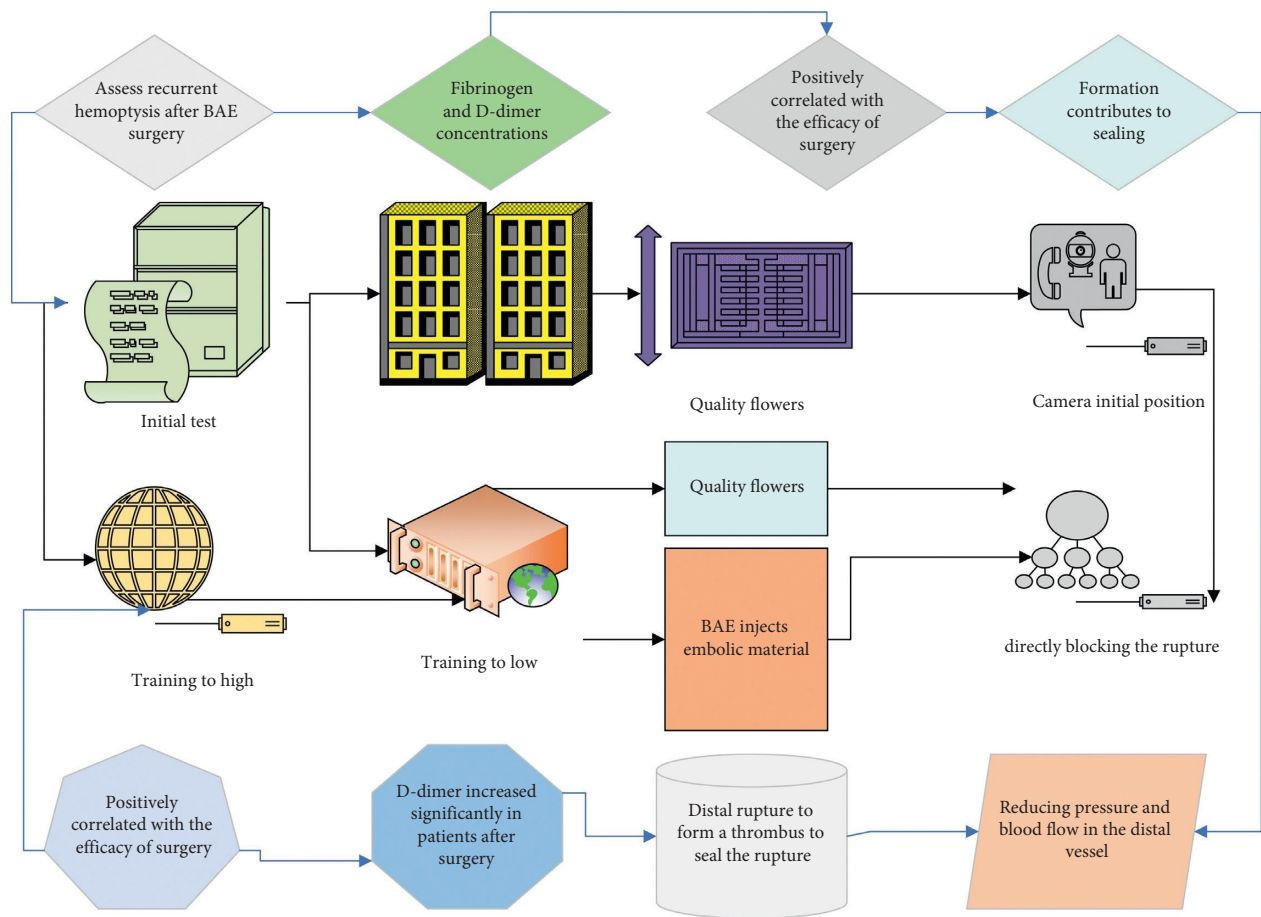

FIGURE 4: Interventional therapy experiment.

missing target vessels. For example, if a lung cancer or haemoptysis patient is successfully treated with interventional embolization and the mass enlarges or haemoptysis occurs again not long after, this is one of the possible causes. An issue of concern is that either BA originating from the coronary arteries or undercrossing with them is not an isolated case and has been reported in some cases, as Moberg and colleagues thought that some of these variants are present at birth but rarely lead to associated hemodynamic changes in humans.

At the same time, the radiation dose to the patient is reduced. The long scanning range, from the thoracic inlet to the lumbar I vertebral level, can be completed in a single scan, thus significantly expanding the examination range and depth of study. The submillimetre isotropic spatial resolution and contrast resolution have been greatly improved, and vessels with a diameter of less than 1 mm can be accurately displayed, thus making BA easier to develop. With powerful image postprocessing functions, multiplanar reconstruction of images in any plane becomes a reality. Previously, many researchers used MSCT chest double-phase enhancement scan to acquire the original image and then used MPR, MIP, VR, CPR, and other postprocessing methods to present the opening, number, and developmental variation of BA. The most important characteristics of the detector are high conversion efficiency,

stability, fast response, and high accuracy. Detectors are generally divided into gas detectors and solid-state detectors. The introduced EWB 4.0.2.145 workstation is known for its display of images with high contrast resolution and has the advantage of one-click debulking and automatic extraction of blood vessels during postprocessing, which can provide convenient operation for radiologists; then, the number of bronchial arteries is determined using MPR thin-layer axial images, the origin and opening orientation of BA are observed on MIP with a layer thickness of 3 mm, BA is observed on MIP images with a layer thickness of 30 mm MIP image, and the z-axis orientation of the BA is observed at the beginning of the descending aorta on the VR image. This combination of postprocessing techniques helps to guide successful catheter cannulation and rapid embolization of bronchial ectopic arteries. As can be seen, the exploration and innovation of postprocessing procedures are indispensable to obtain excellent projections such as BA walk, but no procedures specifically for BA imaging have yet emerged, as shown in Figure 5.

In the initial phase of coronary CTA imaging, the clinical routine is to use a retrospective spiral scan with synchronized ECG monitoring for imaging, during which the CT device performs a spiral scan at a low pitch while the scan bed is continuously fed at a low speed to complete the acquisition of all cardiac data, while the CT device

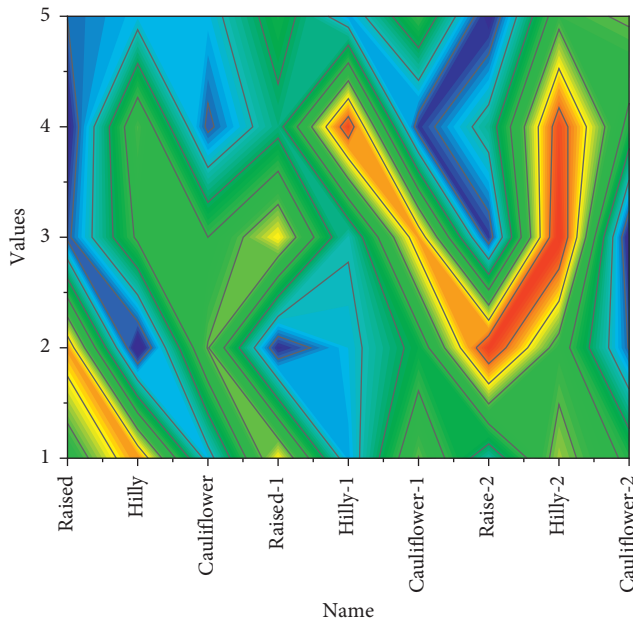

FIGURE 5: Distribution of severity of clinical signs.

automatically records the patient's ECG information during the scan and after the completion of the scan. After the scan is completed, this ECG information is used to guide the reconstruction of the image data and the selection of the optimal image phase. This scanning modality allows for multiphase data reconstruction, a wide range of adaptations for heart rate and rhythm, and the ability to improve the image quality of coronary CTA by editing the ECG in patients with arrhythmias. However, this imaging modality also has the disadvantage that, to obtain a good image quality that satisfies the diagnosis, it is necessary to maintain a low bed feed speed during the spiral scan to achieve a high degree of overlap between the spiral data, and therefore this imaging modality requires a high radiation dose, as shown in Figure 6. When selective bronchial arteriography wants to show all bronchial arteries and some nonbronchial body arteries that are involved in the blood supply of the disease, the operation time, contrast medium dosage, and radiation dose will all increase. If it is not found in time, it may lead to unsatisfactory interventional treatment effects or the need for secondary interventional treatment.

At a reduction of nearly 1/3 of the radiation dose, there is no compromise in coronary image quality or diagnostic power. At 256-layer spiral CT, the use of the dose iterative reconstruction algorithm allows for a more than 50% reduction in radiation dose for retrospective spiral scan coronary CTA imaging. In dual-source CT, using the IRIS iterative reconstruction algorithm for coronary CTA imaging at a tube voltage of 80/100 kV resulted in a 62% reduction in radiation dose compared with coronary CTA imaging at a tube voltage of 120 kV using the conventional filtered inverse projection algorithm, while the noise level of the images was essentially the same and showed better for stents than the latter. For second-generation 128-layer dual-source CT, moreover, the SAFIRE iterative reconstruction

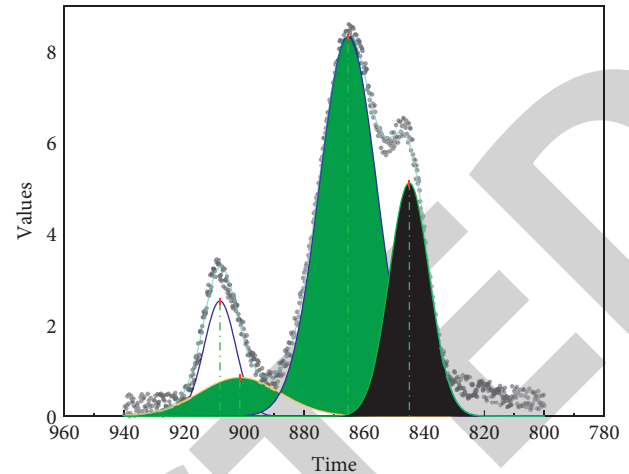

FIGURE 6: Comparison of success rates.

method has been used to perform prospective large-pitch helical-scan coronary CTA imaging, which reduced the radiation dose to an ultralow level of less than 0.1 mSv. In addition to low radiation dose capability and low noise, it can also provide good details to determine the location and nature of the lesion, so it is increasingly used in clinical scenarios. This is due to the advancement of technology and the improvement of display results.

**4.2. Experimental Results of Interventions for Bronchiectasis *Macrosomia*.** Selective bronchial arteriography, with its high spatial resolution, clearly shows the main trunk of the bronchial arteries and their branches, and it is worth emphasizing the digital subtraction angiography DSA technique, which has been the gold standard in the *in vivo* study of bronchial arteries. DSA is considered the gold standard for diagnosing the responsible vessel for haemoptysis as a means of confirming the diagnosis of BAE. Patients with haemoptysis need to receive timely treatment after identifying the responsible vessel for haemoptysis. Selective bronchial arteriography is to show that all bronchial arteries and some nonbronchial arteries are involved in the blood supply of the disease. Selective bronchial angiography showed that the operation time, contrast dose, and radiotherapy dose all increased, and if they are not detected or missed in time, it may lead to unsatisfactory intervention or secondary intervention, as shown in Figure 7.

Pulmonary vascular diseases include nodular aortitis; diseases of the extrapulmonary system include cardiogenic haemoptysis and endometriosis. Among the 106 patients in this subject, 60 cases of bronchiectasis, 13 cases of bronchiectasis with old tuberculosis, 4 cases of destroyed lung, 8 cases of lung cancer, 8 cases of pneumonia, 2 cases of bronchial artery malformation, 1 case of idiopathic aortitis, and 10 cases of unknown cause were diagnosed. Most etiologists were still dominated by infectious and inflammatory airway diseases and cancer. The aorta and other vascular systems such as pulmonary arteries, veins, and adjacent parenchymal organs can be seen in a single scan, which helps in the diagnosis and identification of other pathologies, and

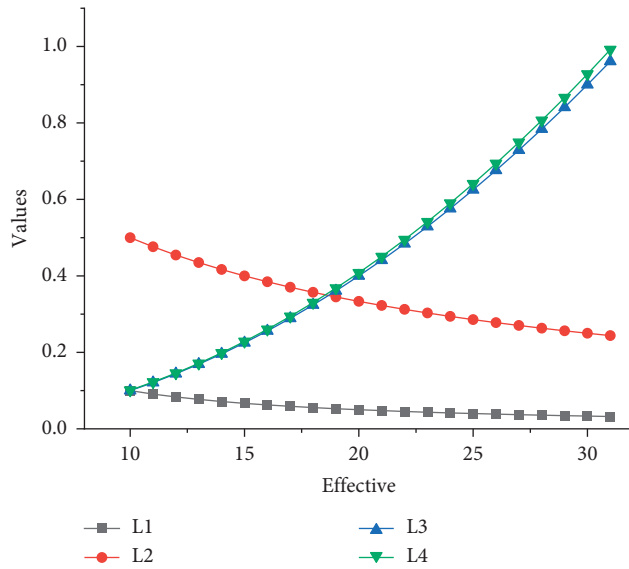

FIGURE 7: Preliminary results of treatment.

may explain nonspecific symptoms. It is generally believed that the imaging of abnormal BA is mainly of three types, showing obvious tortuous dilatation of the main trunk and poorly displayed peripheral branches, which are mostly seen in bronchial dilatation, and the degree of dilatation is positively correlated with the duration of the disease. BA main trunk and branches are dilated and thickened and may even reach below the lung segment, and the blood supply of multiple branches of BA can traffic anastomose with each other. The BA trunk and branches may be thickened and even reach below the lung segment. There are BA and extrapulmonary body circulation arteries supplying blood to the same lesion in the lesion area, and the extrapulmonary body circulation communicates with the intrapulmonary BA, which is mainly seen in tuberculosis. In the present study, bronchial artery CTA had a high quantitative ability to detect BA responsible for haemoptysis (93.55%, 145/155) but differed from DSA in terms of different imaging presentations. The direct signs of imaging macrohaemoptysis were manifested by spillage of contrast agent from the responsible vessel and indirect signs by thickening and distortion of the responsible vessel, aneurysmal dilatation, increased distal branch vascular disorder, B-P shunt or body-pulmonary circulation shunt, and aneurysm formation, as shown in Figure 8.

FIB is an acute-phase reactive protein, a coagulation factor, present in plasma, with an important role in platelet aggregation and changes in blood viscosity. Clinical studies have found that hyperfibrinogenaemia predicts the long-term risk of death after infarction. Statistics on European patients aged 40–79 years have found that FIB is associated with the long-term risk of death after cerebral infarction. Elevated concentrations of FIB Elevated FIB can be an independent risk factor for the development and progression of coronary artery disease. D-Dimers are degradation products resulting from the hydrolysis of fibrin monomers by fibrinolytic enzymes after the formation of crosslinks. The

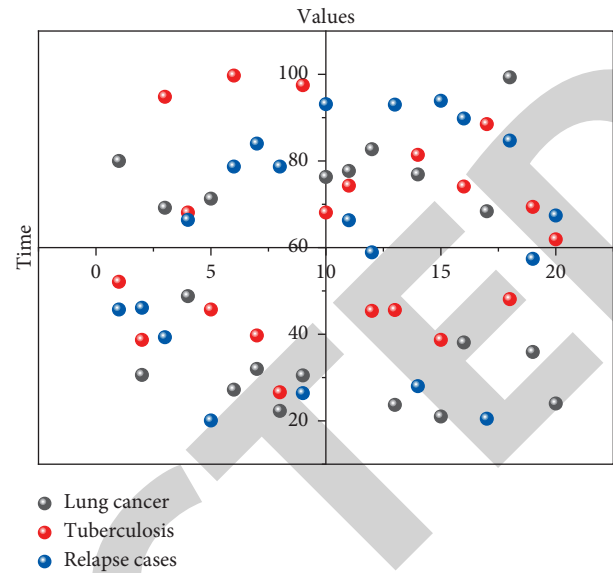

FIGURE 8: Statistics of recurrence cases at six months in the postoperative superiority group.

concentration of D-dimers in the peripheral blood of healthy individuals is very low and increases significantly in patients with thrombosis. D-Dimers can indicate fibrinolysis, which does not occur during primary fibrinolysis, and is significantly increased during thrombosis and secondary fibrinolysis, and its elevation can increase thrombin production. It has been shown that plasma D-dimer levels are significantly elevated in patients with acute cerebral infarction. In this study, there were 13 ectopic bronchial arteries in the tumour group, including 7 on the right side and 6 on the left side. Although type VI BA is only 4.0%, it is extremely important to find BA during interventional surgery. It plays a certain guiding role and can avoid missing target blood vessels.

Second, in terms of intraoperative contrast dosage, patients in group A underwent CTA preoperatively, and the operator could selectively cannulate normal and ectopic BAs directly by observing the reconstructed images after post-processing, without the need to do thoracic aortography to clarify the location and number of responsible BAs. Group B underwent thoracic aortography before cannulation and then selectively cannulated after the location and number of responsible BAs were clarified; however, only relying on thoracic aortic angiography has limitations. However, simple thoracic aortography has limited ability to detect certain ectopic BAs, so an extended angiogram is also needed to find possible supply arteries. Finally, group A was higher than group B in terms of first embolization success rate.

## 5. Conclusion

Although bronchial artery vascular imaging has not been technically successful enough for widespread use, the application of 256-layer spiral CT cardiac gated scanning for bronchial artery vascular imaging is an ideal imaging modality, and the use of MPR + MIP is a stepwise combined postprocessing method that provides a good representation

of the anatomy of the bronchial artery, including its origin and general course. Spiral CT to familiarize oneself with the depiction of bronchial arteries can provide useful information and guidance for bronchial artery interventions, and the anatomic information it provides can help guide successful catheter cannulation and rapid embolization of bronchial ectopic arteries, as well as depicting and detect abnormal nonbronchial systemic arteries and helping focus on the artery in question. The use of multirow spiral CT before angiography reduces the failure rate of interventional catheter insertion and the number of patients requiring surgical intervention, reduces imaging time, contrast dosage, and radiation dose, and reduces false embolization and postembolization complications, such as transverse myelitis. Like reconstructive CT, it will show more information about the responsible vessels and can provide interventionalists with rapid morphological and spatial anatomical information about the responsible vessels associated with haemoptysis, which can play an important role in the diagnosis and treatment of patients and interventional embolization. In clinical practice, the scanning protocol of bronchial artery CT can be optimized to provide more comprehensive and clear images for surgical or interventional treatment of chest diseases.

### Data Availability

The data used to support the findings of this study are available from the corresponding author upon request.

### Conflicts of Interest

The authors declare that there are no conflicts of interest.

### Acknowledgments

This work was supported by the Science and Technology Research Project of the Liaoning Education Department in 2020: Mechanism Research of CircFARSA as ceRNA Promotes Proliferation and Metastasis of NSCLC through mir-330-5p/EMP1 Molecular Axis (JYTJCZR2020057).

### References

- [1] Y. Zhao, Y. Ge, and Q. He, "Preoperative staging diagnosis of colorectal cancer based on multi-row spiral CT," *Journal of Medical Imaging and Health Informatics*, vol. 11, no. 6, pp. 1599–1607, 2021.
- [2] W. Anghong, K. Jiarakooop, and K. Tangtiang, "Differentiation of benign and malignant ampullary obstruction by multi-row detector CT," *Japanese Journal of Radiology*, vol. 36, no. 8, pp. 477–488, 2018.
- [3] L. Jin, Y. Gao, A. Q. Jiang, Z. Li, P. Wang, and M. Li, "Can the coronary artery calcium score scan reduce the radiation dose in coronary computed tomography angiography?" *Academic Radiology*, vol. 28, no. 3, pp. 364–369, 2021.
- [4] P. Cegła, A. Ciepłucha, M. Pachowicz, B. Chrapko, T. Piotrowski, and M. Lesiak, "Nuclear cardiology: an overview of radioisotope techniques used in the diagnostic workup of cardiovascular disorders," *Kardiologia Polska*, vol. 78, no. 6, pp. 520–528, 2020.
- [5] H. Nagata, K. Murayama, S. Suzuki et al., "Initial clinical experience of a prototype ultra-high-resolution CT for assessment of small intracranial arteries," *Japanese Journal of Radiology*, vol. 37, no. 4, pp. 283–291, 2019.
- [6] S. Mao, D. Li, D. Zhao et al., "Quantitative coronary calcium burden using ct scan with "as low as reasonably achievable" radiation dose and maintaining acceptable image quality," *Journal of Cardiovascular Computed Tomography*, vol. 14, no. 3, pp. S57–S58, 2020.
- [7] C. G. Colip, V. Gorantla, C. A. LeBedis, J. A. Soto, and S. W. Anderson, "Extremity CTA for penetrating trauma: 10-year experience using a 64-detector row CT scanner," *Emergency Radiology*, vol. 24, no. 3, pp. 223–232, 2017.
- [8] J.-Y. Hwang, K. S. Choo, Y. Y. Choi et al., "Subjective and objective image differences in pediatric computed tomography cardiac angiography using lower iodine concentration," *Pediatric Radiology*, vol. 47, no. 6, pp. 701–709, 2017.
- [9] C. Zhang, M. Sun, Y. Wei, H. Zhang, S. Xie, and T. Liu, "Automatic segmentation of arterial tree from 3D computed tomographic pulmonary angiography (CTPA) scans," *Computer Assisted Surgery*, vol. 24, no. sup2, pp. 79–86, 2019.
- [10] D. Spronk, Y. Luo, C. R. Inscoc, Y. Z. Lee, J. Lu, and O. Zhou, "Evaluation of carbon nanotube x-ray source array for stationary head computed tomography," *Medical Physics*, vol. 48, no. 3, pp. 1089–1099, 2021.
- [11] A. Devaraj, B. van Ginneken, A. Nair, and D. Baldwin, "Use of volumetry for lung nodule management: theory and practice," *Radiology*, vol. 284, no. 3, pp. 630–644, 2017.
- [12] M. M. Dawoud, A. A. Salama, T. A. El-Diasty, and M. Alhefnawy, "Diagnostic accuracy of computed tomography angiography in detection of post traumatic renal vascular injury," *The Egyptian Journal of Radiology and Nuclear Medicine*, vol. 49, no. 1, pp. 232–238, 2018.
- [13] X. Lei, "Application of CT imaging in the analysis of thigh muscle morphology of athletes," *Journal of Medical Imaging and Health Informatics*, vol. 10, no. 4, pp. 853–858, 2020.
- [14] T. K. Nowicki, K. Markiet, and E. Szurowska, "Diagnostic imaging of hepatocellular carcinoma - a pictorial essay," *Current Medical Imaging Reviews*, vol. 13, no. 2, pp. 140–153, 2017.
- [15] L. Yang, S. Zhang, R. Gu, C. Peng, and M. Wu, "Imaging features of primary spinal osseous tumors and their value in clinical diagnosis," *Oncology letters*, vol. 17, no. 1, pp. 1089–1093, 2019.
- [16] S. Lakshmanan, M. Holda, T. Joshi et al., "Measurement of liver fat by A novel 3d segmentation method of liver on non contrast cardiac ct in evaporate cohort: methods and reproducibility," *Journal of Cardiovascular Computed Tomography*, vol. 15, no. 4, pp. S37–S38, 2021.
- [17] M. Boussoussou, B. Vattay, B. Szilveszter et al., "The role of left atrial wall thickness and pulmonary vein anatomy in success of pulmonary vein isolation using the close protocol," *Journal of Cardiovascular Computed Tomography*, vol. 15, no. 4, pp. S38–S39, 2021.
- [18] M. K. A. Karim, A. Sabarudin, N. A. Muhammad, and K. H. Ng, "A comparative study of radiation doses between phantom and patients via CT angiography of the intra-/extracranial, pulmonary, and abdominal/pelvic arteries," *Radiological physics and technology*, vol. 12, no. 4, pp. 374–381, 2019.
- [19] K. T. Flicek, W. VanBuren, K. Dudiak et al., "Borderline epithelial ovarian tumors: what the radiologist should know," *Abdominal Radiology*, vol. 46, no. 6, pp. 2350–2366, 2021.
- [20] J.-B. Zhang, X.-Y. Li, W. Sun et al., "Multimode computed tomography evaluation of the efficacy and safety of an

extended thrombolysis time window (3-9 hours) for acute ischemic stroke: study protocol for a retrospective clinical trial based on medical records,” *Asia Pacific Journal of Clinical Trials: Nervous System Diseases*, vol. 3, no. 2, p. 43, 2018.

- [21] S. Wang, L. Zeng, J. Song, L. Zhou, M. Ding, and M. Yuchi, “Coherence factor-like beamforming for ultrasound computed tomography,” *Journal of Medical Imaging and Health Informatics*, vol. 10, no. 3, pp. 672–676, 2020.

RETRACTED