

Research Article

N - ^{11}C -Methyl-Dopamine PET Imaging of Sympathetic Nerve Injury in a Swine Model of Acute Myocardial Ischemia: A Comparison with ^{13}N -Ammonia PET

Weina Zhou,¹ Xiangcheng Wang,¹ Yulin He,¹ Yongzhen Nie,² Guojian Zhang,¹ Cheng Wang,¹ Chunmei Wang,¹ and Xuemei Wang¹

¹Department of Nuclear Medicine, Affiliated Hospital of Inner Mongolia Medical University, Hohhot, Inner Mongolia 010050, China

²Department of Anesthesiology, Affiliated People's Hospital of Inner Mongolia Medical University, Hohhot, Inner Mongolia 010020, China

Correspondence should be addressed to Xuemei Wang; wangxuemei201010@163.com

Received 24 November 2015; Accepted 6 January 2016

Academic Editor: James Russell

Copyright © 2016 Weina Zhou et al. This is an open access article distributed under the Creative Commons Attribution License, which permits unrestricted use, distribution, and reproduction in any medium, provided the original work is properly cited.

Objective. Using a swine model of acute myocardial ischemia, we sought to validate N - ^{11}C -methyl-dopamine (^{11}C -MDA) as an agent capable of imaging cardiac sympathetic nerve injury. **Methods.** Acute myocardial ischemia was surgically generated in Chinese minipigs. ECG and serum enzyme levels were used to detect the presence of myocardial ischemia. Paired ^{11}C -MDA PET and ^{13}N -ammonia PET scans were performed at baseline, 1 day, and 1, 3, and 6 months after surgery to relate cardiac sympathetic nerve injury to blood perfusion. **Results.** Seven survived the surgical procedure. The ECG-ST segment was depressed, and levels of the serum enzymes increased. Cardiac uptake of tracer was quantified as the defect volume. Both before and immediately after surgery, the images obtained with ^{11}C -MDA and ^{13}N -ammonia were similar. At 1 to 6 months after surgery, however, ^{11}C -MDA postsurgical left ventricular myocardial defect volume was significantly greater compared to ^{13}N -ammonia. **Conclusions.** In the Chinese minipig model of acute myocardial ischemia, the extent of the myocardial defect as visualized by ^{11}C -MDA is much greater than would be suggested by blood perfusion images, and the recovery from myocardial sympathetic nerve injury is much slower than the restoration of blood perfusion. ^{11}C -MDA PET may provide additional biological information during recovery from ischemic heart disease.

1. Introduction

Cardiovascular disease is the leading cause of death worldwide [1], and myocardial ischemia and myocardial infarction are the major causes of fatal heart failure. Early diagnosis of myocardial ischemia and myocardial infarction is required to reduce mortality, particularly through evaluation of electrophysiological changes after cardiac injury. Studies have shown that myocardial ischemia is followed by reduced perfusion and abnormalities of innervation, metabolism, and wall motion, as well as endothelial dysfunction [2–7]. The cardiac sympathetic nerves play a key role in regulating heart function [8]. It has been demonstrated in severe coronary artery stenosis that sympathetic tissues are more susceptible to ischemia than myocardial muscle cells [9, 10]. Accordingly, we hypothesized that cardiac sympathetic nerve injury may

be a more sensitive marker of postischemic cardiac damage than changes in blood perfusion during early stage coronary artery events. Many studies have explored myocardial reperfusion and metabolism. However, sympathetic nerve injury and reinnervation, particularly in regard to early diagnosis, have been less examined.

Several compounds have been used for sympathetic nerve receptor imaging in preclinical or clinical studies [11–16]. Both ^{123}I metaiodobenzylguanidine (^{123}I -MIBG) and ^{11}C -hydroxyephedrine (^{11}C -HED) are norepinephrine analogs [17, 18], which are accumulated via the norepinephrine transporter (NET) [19]. However, neither tracer has been found to be suitable for the early detection of sympathetic denervation [20]. 6 - ^{18}F -Fluorodopamine (^{18}F -DA) is an imaging agent used for the evaluation of primary or secondary lesions in

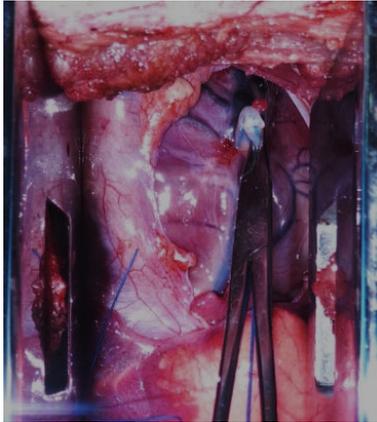

FIGURE 1: A thoracotomy with blocking of the left anterior descending coronary artery, to generate acute myocardial ischemia in a Chinese minipig.

sympathetic tissue [21, 22]. However, the synthesis of ^{18}F -MDA is expensive and produces low yields, and these problems have limited its use.

We have recently synthesized a novel tracer N - ^{11}C -methyl-dopamine (^{11}C -MDA) for cardiac sympathetic nerve imaging. The biological properties of ^{11}C -MDA were evaluated in normal mice and healthy Chinese minipigs [23]. ^{11}C -MDA had a high myocardium uptake in biodistribution studies. It could be clearly imaged in the heart by PET/CT, and this uptake was blocked by imipramine hydrochloride. Therefore, ^{11}C -MDA is a promising candidate radiotracer for imaging the cardiac sympathetic nervous system.

In this study, we established a model of acute myocardial ischemia in Chinese minipigs. Animals were imaged by PET/CT with ^{11}C -MDA and ^{13}N -ammonia for myocardial blood perfusion. In this way, we were able to observe cardiac sympathetic nerve injury and recovery over a period of 6 months.

2. Materials and Methods

2.1. Synthesis of ^{11}C -MDA and ^{13}N -Ammonia. ^{11}C -MDA and ^{13}N -ammonia were synthesized in-house in our PET center cyclotron facility as previously described [23]. Radiochemical purity was greater than 95% for both ^{11}C -MDA and ^{13}N -ammonia. Radiopharmaceuticals were passed through a $0.2\ \mu\text{m}$ membrane filter for in vivo use.

2.2. Animal Model of Cardiac Disease. The study reported here, as well as all aspects of animal maintenance and welfare, was approved by the Inner Mongolian Medical University Animal Care and Use Committee. Ten Chinese minipigs (Shihuang Shiji Mini-Pig Breeding Base, Beijing, China) were maintained in our large animal facility, housed singly, and supplied with the standard diet for swine.

Surgery was performed as follows: Animals were fasted for 6 hours and intramuscularly injected with ketamine (20 mg/kg) and diazepam (2 mg/kg) for anesthesia; an intravenous route was established at the ear vein and propofol

(2 mg/kg/h) was infused to maintain anesthesia. Pigs were placed on the operating table and connected to ECG and oxygen monitor. After successful intubation, the animal underwent ventilator-assisted breathing (tidal volume 8–10 mL/kg, respiratory rate 12–15 beats/min, and respiratory ratio of 1:1.5). Hair on the chest was shaved, and the skin was disinfected with 0.1% benzalkonium bromide solution. As shown in Figure 1, a direct thoracotomy was performed at the fifth intercostal space. A 3 mm diameter pneumatic coronary occluder was placed around the left anterior descending coronary artery below the second diagonal branch.

The onset of ischemia was identified by an increase or decrease in the ECG-ST segment of 0.2 mV. Coronary artery occlusion was then released to form acute myocardial ischemia model. Intraoperative electrocardiographic monitoring and venous blood serum enzyme examination (aspartate amino transferase, lactate dehydrogenase, creatine kinase, myocardial muscle creatine kinase, and hydroxybutyrate dehydrogenase) at 9–12 hours after surgery were conducted in all subjects.

2.3. PET/CT Image Acquisition. Chinese minipigs were fixed supinely in a special wooden frame and anesthetized as described above. Animals were injected with ^{11}C -MDA (74 MBq) and, 10 minutes later, given a 20-minute thoracic PET scan followed by CT. Six hours later, animals received intravenous ^{13}N -ammonia (555 MBq) and, after 5 minutes, a 20-minute thoracic PET scan. A clinical PET/CT scanner (DST16-PET/CT, GE Healthcare) was used for 2D nongated PET acquisition, and low dose CT was always performed for attenuation correction (tube voltage 120 kV, tube current 80 mA, rotation time 0.5 s, 1.2 pitch, and thickness 3.75 mm) before each PET scan.

2.4. PET/CT Image Reconstruction and Image Analysis. After acquisition, images were transferred to Xeleris (version 4.1, GE Healthcare, USA) and AW (version 4.4, GE Healthcare, USA) image processing workstation for image interpretation and semiquantitative analysis. All image reconstruction was conducted by Butterworth filter function, and the short axis, horizontal long axis, and vertical long axis of the three cross-sectional images were presented.

2.5. Statistical Analysis. Data are presented as the mean \pm SD. A paired t -test was used to compare the effect of treatment on the same imaging agent and an unpaired t -test was used to compare the results of two imaging agents. ANOVA was used to analyze the cardiac defect volumes of both imaging agents. SPSS13.0 software (IBM) was used for statistical analysis. A P value less than 0.05 was considered statistically significant.

3. Results

3.1. ECG and Myocardial Enzymes Changes Demonstrate the Induction of Acute Myocardial Ischemia in the Animal Model. Of the ten pigs that underwent surgery, 7 survived and were available for 6 months of follow-up. Evidence of acute myocardial ischemia was present in all 7 animals. The ECG-ST segment was depressed by over 0.2 mV at lead II (Figure 2).

TABLE 1: Serum levels of myocardial enzymes before and after surgery.

	AST (U/L)		LDH (U/L)		CK (U/L)		CK-MB (U/L)		HBDH (U/L)	
	Before	After	Before	After	Before	After	Before	After	Before	After
1	20.0	410.9	120.0	1992.0	180.0	23720.0	15.0	664.2	84.5	1617.0
2	18.0	123.1	135.0	978.0	154.8	18083.0	13.4	481.6	79.4	874.0
3	8.0	331.2	158.0	3227.0	198.0	4014.0	7.0	372.7	80.0	1548.0
4	21.0	195.6	181.0	2559.0	148.2	7418.0	14.0	164.7	154.0	822.0
5	30.0	164.6	153.0	1579.0	75.0	8185.0	6.9	265.2	135.4	1657.0
6	25.3	215.7	127.5	1375.0	176.0	5224.0	10.7	273.5	92.7	1385.0
7	27.8	305.5	159.3	1498.0	210.0	6718.0	13.2	318.7	127.4	1439.0
Mean	21.4	249.5	147.7	1886.9	163.1	10480.3	11.5	362.9	107.6	1334.6
SD	7.3	102.5	21.3	773.8	44.6	7431.2	3.3	165.2	30.6	345.8

AST: normal reference value (8–37 U/L); LDH: normal reference value (110–240 U/L); CK: normal reference value (0–250 U/L); CK-MB: normal reference value (0–25 U/L); HBDH: normal reference value (72–182 U/L).

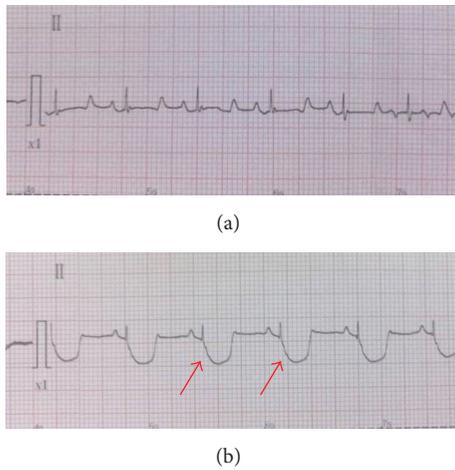

FIGURE 2: ECG records. (a) Before surgery. (b) After surgery. ST-T segments, showing characteristic depression, are indicated by arrows.

Blood serum enzymes (listed in Table 1) were examined 9–12 hours after surgery, and, for all enzymes examined, all animals showed a marked increase over baseline.

3.2. ¹¹C-MDA and ¹³N-Ammonia Imaging of Damage to Cardiac Tissue. Baseline ¹¹C-MDA PET showed uniform distribution of radioactivity in the left ventricular myocardium and mild uptake in the right ventricular wall, which was broadly similar to ¹³N-ammonia myocardium images (Figure 3). Serial ¹¹C-MDA and subsequent ¹³N-ammonia scans were performed 1 day and 1, 3, and 6 months after surgery. One day after the surgery, there was obvious uptake defect in ¹¹C-MDA imaging but not ¹³N-ammonia; the myocardial uptake defect was the widest in 3 months for both ¹¹C-MDA and ¹³N-ammonia. A total restoration of ¹³N-ammonia uptake was observed at 6 months, but recovery for ¹¹C-MDA uptake was still on its way. The ¹¹C-MDA PET images revealed a defect area that was wider than that suggested by ¹³N-ammonia PET. This was true at all time points examined,

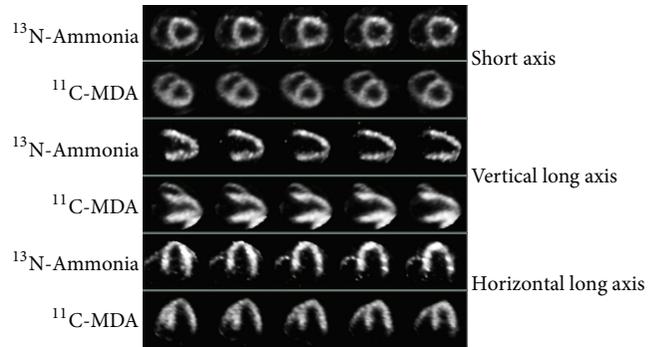

FIGURE 3: Baseline ¹¹C-MDA and ¹³N-ammonia PET in a preoperation pig. ¹¹C-MDA and ¹³N-ammonia PET scans were performed over a 6-hour interval. Short axis and vertical and horizontal long axis imaging of the myocardium are presented.

as ¹¹C-MDA imaging revealed that the defect area recovered slowly (Figures 4 and 5, Table 2), a finding confirmed by the bull's-eye diagram (Figure 6).

4. Discussion

In this study, we established acute cardiac ischemia model in Chinese minipig (Figures 1 and 2); we have found that ¹¹C-MDA imaging was more sensitive than ¹³N-ammonia for detection myocardium damage following acute ischemic event (Figures 3–6). Unfortunately, we were unable to directly compare ¹¹C-MDA and ¹²³I-MIBG in this study, owing to the absence of ¹²³I in China, and cardiac imaging with ¹³¹I-MIBG proved ineffective. However, our findings with ¹¹C-MDA are consistent with other tracers in clinical use. For example, in a study of 31 patients with coronary heart disease, Hartikainen et al. found that the defect area revealed by ¹²³I-MIBG and ^{99m}Tc-sestamibi (^{99m}Tc-MIBI) imaging was greater than that suggested by myocardial blood perfusion imaging [24]. In 8 patients with multivessel coronary heart disease but without myocardial infarction, Bülow et al. found significantly reduced ¹¹C-HED retention, while

TABLE 2: Comparison of defect scores, ischemic-to-normal ratios, and volume of ischemic myocardium for $^{11}\text{C-N-CH}_3$ -dopamine and $^{13}\text{N-ammonia}$ PET imaging at each time point after myocardial ischemia-reperfusion.

Time	Defect score		Ischemic-to-normal ratio		Volume of ischemic myocardium (cm^3)		P	
	$^{11}\text{C-N-CH}_3$ -dopamine	$^{13}\text{N-Ammonia}$	$^{11}\text{C-N-CH}_3$ -dopamine	$^{13}\text{N-Ammonia}$	$^{11}\text{C-N-CH}_3$ -dopamine	$^{13}\text{N-Ammonia}$		
1 day	10.2 ± 2.5	9.9 ± 0.9	NS	NS	3.79 ± 0.06	3.66 ± 0.08	NS	
1 month	13.3 ± 3.3	7.7 ± 1.0	<0.001	0.61 ± 0.12	0.60 ± 0.10	4.21 ± 0.34	2.54 ± 0.11	<0.001
3 months	18.6 ± 4.4	4.9 ± 1.0	<0.001	0.42 ± 0.13	0.60 ± 0.09	10.67 ± 0.71	2.47 ± 0.12	<0.001
6 months	10.7 ± 4.2	4.1 ± 0.9	<0.001	0.60 ± 0.17	0.60 ± 0.09	5.96 ± 0.50	2.43 ± 0.11	<0.001

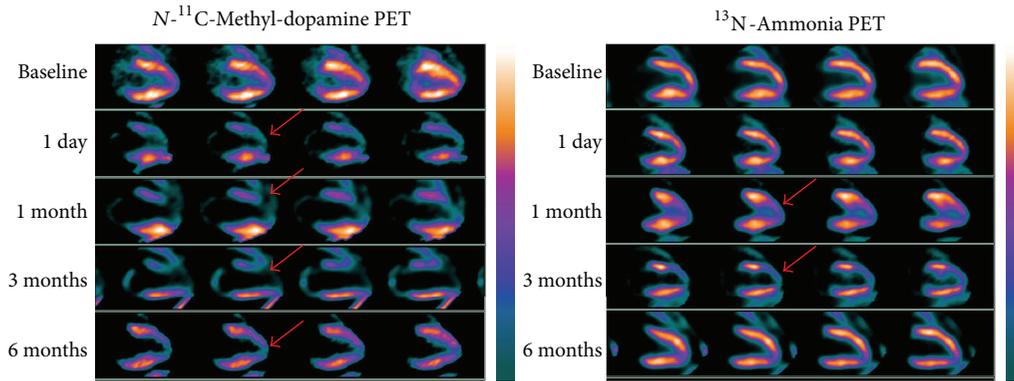

FIGURE 4: Serial ^{11}C -MDA and ^{13}N -ammonia PET imaging, shown in the vertical long axis of an injured pig at 1 day, 1 month, 3 months, and 6 months after surgery. The defective region is broader in ^{11}C -MDA images compared to ^{13}N -ammonia (arrows).

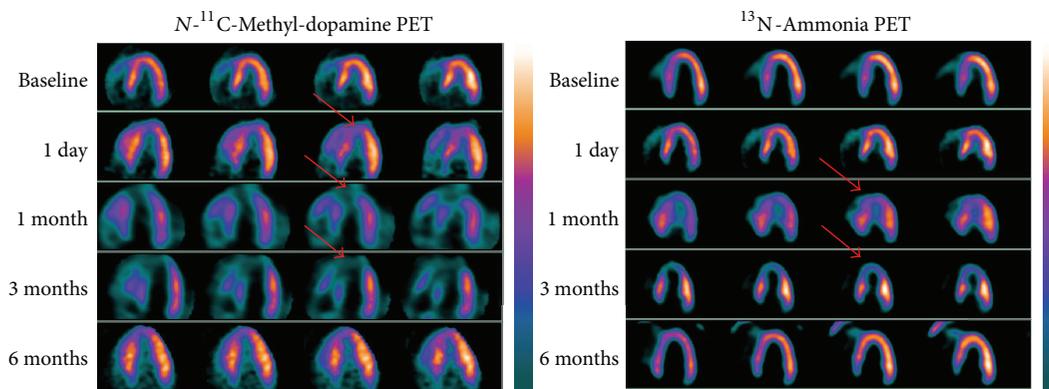

FIGURE 5: Serial ^{11}C -MDA and ^{13}N -ammonia PET imaging, shown in the horizontal long axis of an injured pig at 1 day, 1 month, 3 months, and 6 months after surgery. The defective region is broader in ^{11}C -MDA images compared to ^{13}N -ammonia (arrows).

^{13}N -ammonia was unperturbed [25]. Accordingly, ^{11}C -MDA provides more information than blood perfusion imaging for evaluation of post-acute ischemia induced myocardium injury and recovery.

Damage to nervous tissue is an inevitable consequence of myocardial ischemia or infarction, and activation of sympathetic reflex leads to increased vasospasm. As the nutrient supply is restricted and metabolic waste products cannot be efficiently cleared, further nerve damage ensues. Moreover, ATP pools in nerve terminals become depleted, also triggering damage to the nerve endings, and this damage is generally beyond repair. Reperfusion and calcium release from endothelial cells also contribute to damage.

The study also found that myocardial ischemia-reperfusion and cardiac sympathetic restoration occurred over different time scales (Figures 4–6). This finding was consistent with many other studies [26, 27], which showed that animals that had acute myocardial infarction would have varying degrees of cardiac sympathetic nerve regeneration. In 10 patients followed by ^{18}F -DA imaging, Fallen et al. [28] found that tracer uptake increased by 14%-15% between 2 weeks and 3 months after myocardial infarction, with no further changes being noted over the next 3 months. Our

results are thus in line with previously published data, bearing in mind the different experimental model and the difference between myocardial ischemia and myocardial infarction. The mismatch between the restoration of myocardial perfusion and normal myocardial sympathetic response could cause life-threatening ventricular arrhythmias [29], and at the same time immune reactions were more likely to occur to harmful ventricular arrhythmias [30, 31]. Sympathetic nerve regeneration plays a critical role in ventricular arrhythmias [32], and in general cardiac pathology [33], including sudden cardiac death, congestive heart failure, and diabetic autonomic neuropathy [34, 35]. Our study found that the use of ^{11}C -MDA PET/CT imaging could successfully detect abnormal sympathetic tissue in the damaged heart (Figures 4 and 5), and this agent may have an important role in cardiac imaging.

The objective of this study was to compare ^{11}C -MDA PET imaging sympathetic nerve recovery with ^{13}N -ammonia for blood perfusion; dynamic PET acquisition immediately after tracer inoculation was not conducted in this study. Dynamic PET data analysis for compartment modeling was not performed in this study, and a future study may need to focus on this issue.

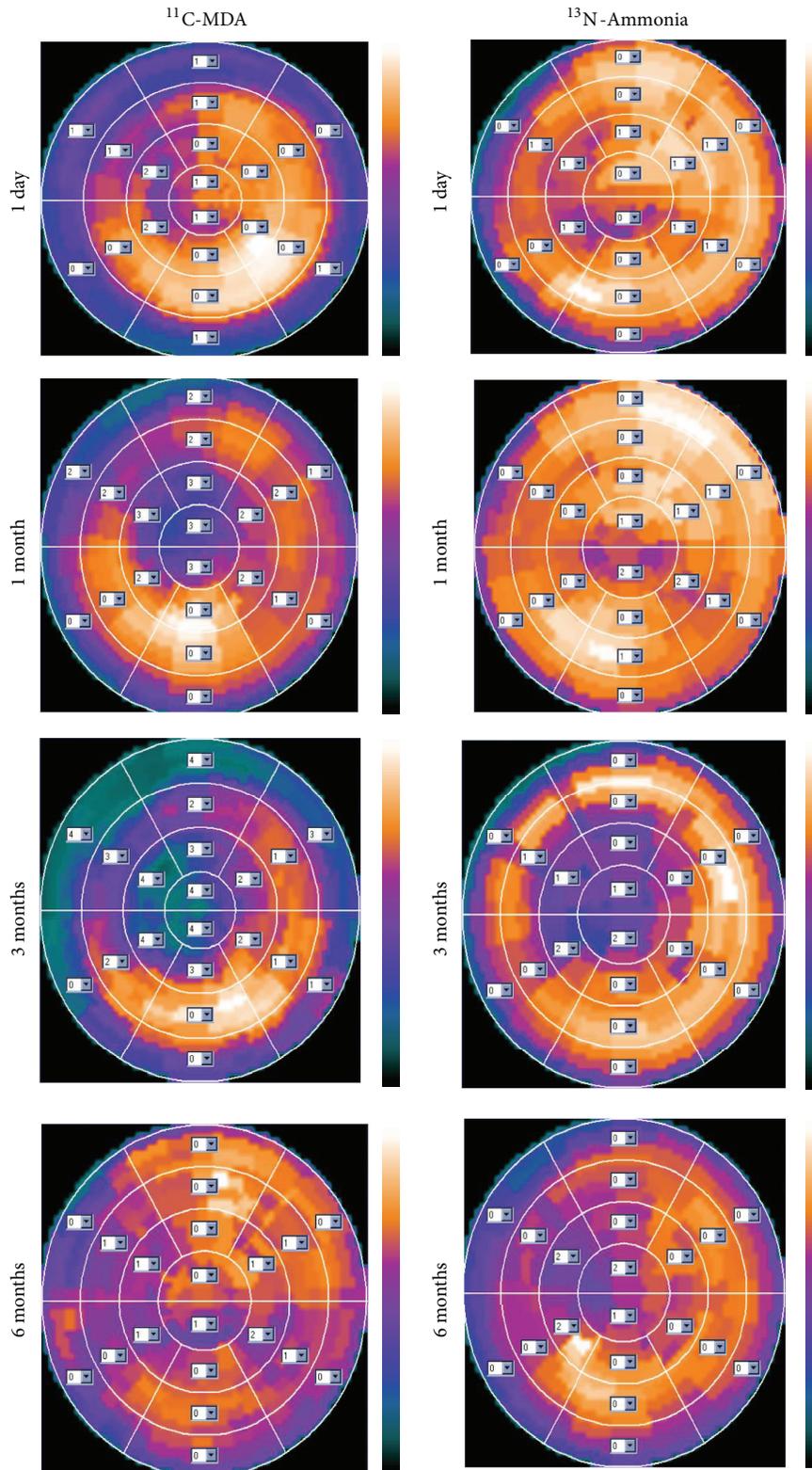

FIGURE 6: Bull's-eye diagram of ^{11}C -MDA and ^{13}N -ammonia PET during the 6 months following treatment.

5. Conclusion

Using a Chinese minipig model of acute myocardial ischemia, we have demonstrated that ^{11}C -MDA is capable of imaging cardiac damage and provides information that is distinct from blood perfusion imaging. ^{11}C -MDA PET may provide additional biological information during recovery from ischemic heart disease.

Conflict of Interests

The authors declare that there is no conflict of interests regarding the publication of this paper.

Authors' Contribution

Weina Zhou and Xiangcheng Wang contributed equally to this work.

Acknowledgments

This study was supported by Natural Science foundation of China (nos. 81060019, 81560686, and 81460271) and Natural Science foundation of Inner Mongolia (nos. 2012ZD11, 2014MS0859, and 2013MS1188) and Inner Mongolia Medical University Affiliated Hospital Scientific Research Project 2014NYFYB008. The authors thank Dr. Wei Fang from Cardiovascular Institute and Fuwai Hospital of China, for comments during preparation of this paper.

References

- [1] R. O. Bonow, L. A. Smaha, S. C. Smith Jr., G. A. Mensah, and C. Lenfant, "World Heart Day 2002: the international burden of cardiovascular disease: responding to the emerging global epidemic," *Circulation*, vol. 106, no. 13, pp. 1602–1605, 2002.
- [2] M. S. Stanton, M. M. Tuli, N. L. Radtke et al., "Regional sympathetic denervation after myocardial infarction in humans detected noninvasively using I-123-metaiodobenzylguanidine," *Journal of the American College of Cardiology*, vol. 14, no. 6, pp. 1519–1526, 1989.
- [3] A. I. McGhie, J. R. Corbett, M. S. Akers et al., "Regional cardiac adrenergic function using I-123 meta-iodobenzylguanidine tomographic imaging after acute myocardial infarction," *The American Journal of Cardiology*, vol. 67, no. 4, pp. 236–242, 1991.
- [4] M. W. Dae, J. M. Herre, J. W. O'Connell, E. H. Botvinick, D. Newman, and L. Munoz, "Scintigraphic assessment of sympathetic innervation after transmural versus nontransmural myocardial infarction," *Journal of the American College of Cardiology*, vol. 17, no. 6, pp. 1416–1423, 1991.
- [5] S. Simula, T. Lakka, T. Laitinen et al., "Cardiac adrenergic denervation in patients with non-Q-wave versus Q-wave myocardial infarction," *European Journal of Nuclear Medicine*, vol. 27, no. 7, pp. 816–821, 2000.
- [6] Y. Kawai, E. Tsukamoto, Y. Nozaki, K. Morita, M. Sakurai, and N. Tamaki, "Significance of reduced uptake of iodinated fatty acid analogue for the evaluation of patients with acute chest pain," *Journal of the American College of Cardiology*, vol. 38, no. 7, pp. 1888–1894, 2001.
- [7] K. Watanabe, T. Takahashi, S. Miyajima et al., "Myocardial sympathetic denervation, fatty acid metabolism, and left ventricular wall motion in vasospastic angina," *Journal of Nuclear Medicine*, vol. 43, no. 11, pp. 1476–1481, 2002.
- [8] D. M. Raffel and D. M. Wieland, "Assessment of cardiac sympathetic nerve integrity with positron emission tomography," *Nuclear Medicine and Biology*, vol. 28, no. 5, pp. 541–559, 2001.
- [9] S. Joho, H. Asanoi, J. Takagawa et al., "Cardiac sympathetic denervation modulates the sympathoexcitatory response to acute myocardial ischemia," *Journal of the American College of Cardiology*, vol. 39, no. 3, pp. 436–442, 2002.
- [10] F. M. Bengel and M. Schwaiger, "Assessment of cardiac sympathetic neuronal function using PET imaging," *Journal of Nuclear Cardiology*, vol. 11, no. 5, pp. 603–616, 2004.
- [11] K. Sakata, M. Shirohani, H. Yoshida, and C. Kurata, "Iodine-123 metaiodobenzylguanidine cardiac imaging to identify and localize vasospastic angina without significant coronary artery narrowing," *Journal of the American College of Cardiology*, vol. 30, no. 2, pp. 370–376, 1997.
- [12] Y. Inobe, K. Kugiyama, H. Miyagi et al., "Long-lasting abnormalities in cardiac sympathetic nervous system in patients with coronary spastic angina: quantitative analysis with iodine 123 metaiodobenzylguanidine myocardial scintigraphy," *American Heart Journal*, vol. 134, no. 1, pp. 112–118, 1997.
- [13] A. Cohen-Solal, F. Rouzet, A. Berdeaux et al., "Effects of carvedilol on myocardial sympathetic innervation in patients with chronic heart failure," *Journal of Nuclear Medicine*, vol. 46, no. 11, pp. 1796–1803, 2005.
- [14] S. Yamashina and J.-I. Yamazaki, "Neuronal imaging using SPECT," *European Journal of Nuclear Medicine and Molecular Imaging*, vol. 34, supplement 1, pp. S62–S73, 2007.
- [15] R. Lautamäki, D. Tipre, and F. M. Bengel, "Cardiac sympathetic neuronal imaging using PET," *European Journal of Nuclear Medicine and Molecular Imaging*, vol. 34, supplement 1, pp. S74–S85, 2007.
- [16] F. M. Bengel, "Imaging targets of the sympathetic nervous system of the heart: translational considerations," *Journal of Nuclear Medicine*, vol. 52, no. 8, pp. 1167–1170, 2011.
- [17] D. M. Wieland, L. E. Brown, W. L. Rogers et al., "Myocardial imaging with a radioiodinated norepinephrine storage analog," *Journal of Nuclear Medicine*, vol. 22, no. 1, pp. 22–31, 1981.
- [18] M. Schwaiger, V. Kalff, K. Rosenspire et al., "Noninvasive evaluation of sympathetic nervous system in human heart by positron emission tomography," *Circulation*, vol. 82, no. 2, pp. 457–464, 1990.
- [19] D. M. Raffel and D. M. Wieland, "Assessment of cardiac sympathetic nerve integrity with positron emission tomography," *Nuclear Medicine and Biology*, vol. 28, no. 5, pp. 541–559, 2001.
- [20] K. S. Jang, Y.-W. Jung, P. S. Sherman, C. A. Quesada, G. Gu, and D. M. Raffel, "Synthesis and bioevaluation of [^{18}F]4-fluoro-*m*-hydroxyphenethylguanidine ([^{18}F]4F-MHPG): a novel radiotracer for quantitative PET studies of cardiac sympathetic innervation," *Bioorganic & Medicinal Chemistry Letters*, vol. 23, no. 6, pp. 1612–1616, 2013.
- [21] I. Ilias, C. C. Chen, J. A. Carrasquillo et al., "Comparison of 6- ^{18}F -fluorodopamine PET with 123I- metaiodobenzylguanidine and 111In-pentetreotide scintigraphy in localization of nonmetastatic and metastatic pheochromocytoma," *Journal of Nuclear Medicine*, vol. 49, no. 10, pp. 1613–1619, 2008.
- [22] H. J. L. M. Timmers, C. C. Chen, J. A. Carrasquillo et al., "Comparison of ^{18}F -fluoro-L-DOPA, ^{18}F -fluoro-deoxyglucose,

- and ^{18}F -fluorodopamine PET and ^{123}I -MIBG scintigraphy in the localization of pheochromocytoma and paraganglioma," *Journal of Clinical Endocrinology and Metabolism*, vol. 94, no. 12, pp. 4757–4767, 2009.
- [23] Y. L. He, W. N. Zhou, X. C. Wang et al., "The synthesis of a new cardiac sympathetic nerve imaging agent N - ^{11}C CH₃-dopamine and biodistribution study," *Journal of Radioanalytical and Nuclear Chemistry*, vol. 301, no. 2, pp. 469–474, 2014.
- [24] J. Hartikainen, J. Mustonen, J. Kuikka, E. Vanninen, and R. Kettunen, "Cardiac sympathetic denervation in patients with coronary artery disease without previous myocardial infarction," *American Journal of Cardiology*, vol. 80, no. 3, pp. 273–277, 1997.
- [25] H. P. Bülow, F. Stahl, B. Lauer et al., "Alterations of myocardial presynaptic sympathetic innervation in patients with multivessel coronary artery disease but without history of myocardial infarction," *Nuclear Medicine Communications*, vol. 24, no. 3, pp. 233–239, 2003.
- [26] I. Matsunari, U. Schricke, F. M. Bengel et al., "Extent of cardiac sympathetic neuronal damage is determined by the area of ischemia in patients with acute coronary syndromes," *Circulation*, vol. 101, no. 22, pp. 2579–2585, 2000.
- [27] M. V. Simões, P. Barthel, I. Matsunari et al., "Presence of sympathetically denervated but viable myocardium and its electrophysiologic correlates after early revascularised, acute myocardial infarction," *European Heart Journal*, vol. 25, no. 7, pp. 551–557, 2004.
- [28] E. L. Fallen, G. Coates, C. Nahmias et al., "Recovery rates of regional sympathetic reinnervation and myocardial blood flow after acute myocardial infarction," *American Heart Journal*, vol. 137, no. 5, pp. 863–869, 1999.
- [29] H. V. Huikuri, M. J. P. Raatikainen, R. Moerch-Joergensen et al., "Prediction of fatal or near-fatal cardiac arrhythmia events in patients with depressed left ventricular function after an acute myocardial infarction," *European Heart Journal*, vol. 30, no. 6, pp. 689–698, 2009.
- [30] D. S. Goldstein, B. Eldadah, Y. Sharabi, and F. B. Axelrod, "Cardiac sympathetic hypo-innervation in familial dysautonomia," *Clinical Autonomic Research*, vol. 18, no. 3, pp. 115–119, 2008.
- [31] T. Sasano, M. R. Abraham, K.-C. Chang et al., "Abnormal sympathetic innervation of viable myocardium and the substrate of ventricular tachycardia after myocardial infarction," *Journal of the American College of Cardiology*, vol. 51, no. 23, pp. 2266–2275, 2008.
- [32] D. P. Zipes and M. Rubart, "Neural modulation of cardiac arrhythmias and sudden cardiac death," *Heart Rhythm*, vol. 3, no. 1, pp. 108–113, 2006.
- [33] P. J. Schwartz, "The autonomic nervous system and sudden death," *European Heart Journal*, vol. 19, supplement F, pp. F72–F80, 1998.
- [34] M. Packer, "The neurohormonal hypothesis: a theory to explain the mechanism of disease progression in heart failure," *Journal of the American College of Cardiology*, vol. 20, no. 1, pp. 248–254, 1992.
- [35] D. J. Ewing, "Diabetic autonomic neuropathy and the heart," *Diabetes Research and Clinical Practice*, vol. 30, supplement, pp. 31–36, 1996.



Hindawi
Submit your manuscripts at
<http://www.hindawi.com>

