## Effects of CoQ10 replacement therapy on the audiological characteristics of pediatric patients with COQ6 variants

Dong Woo Nam, Sang Soo Park, So Min Lee, Myung-Whan Suh, Moo Kyun Park, Jae-Jin Song, Byung Yoon Choi, Jun Ho Lee, Seung Ha Oh, Kyung Chul Moon, Yo Han Ahn, Hee Gyung Kang, Hae Il Cheong, Ji Hyun Kim, Sang-Yeon Lee

Fig.S2

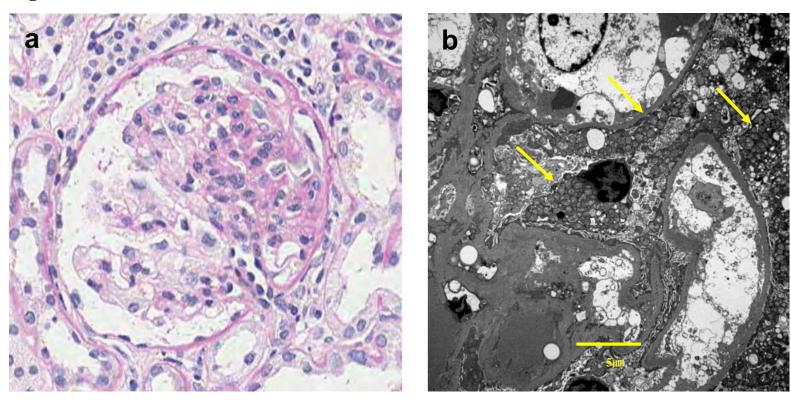

**Supplementary figure S2.** Light microscopic (a) and electron microscopic (b) findings of kidney biopsies of the patients with biallelic *COQ6* mutations manifesting as steroid-resistant focal segmental glomerulosclerosis and sensorineural hearing loss. A glomerulus featuring segmental sclerosis of the not-otherwise-specified variant (a: Patient 9, 400×, periodic acid-Schiff staining). A large collection of morphologically abnormal and distorted mitochondria (arrows) in podocyte cytoplasm (b: Patient 8-1).