Supplementary data



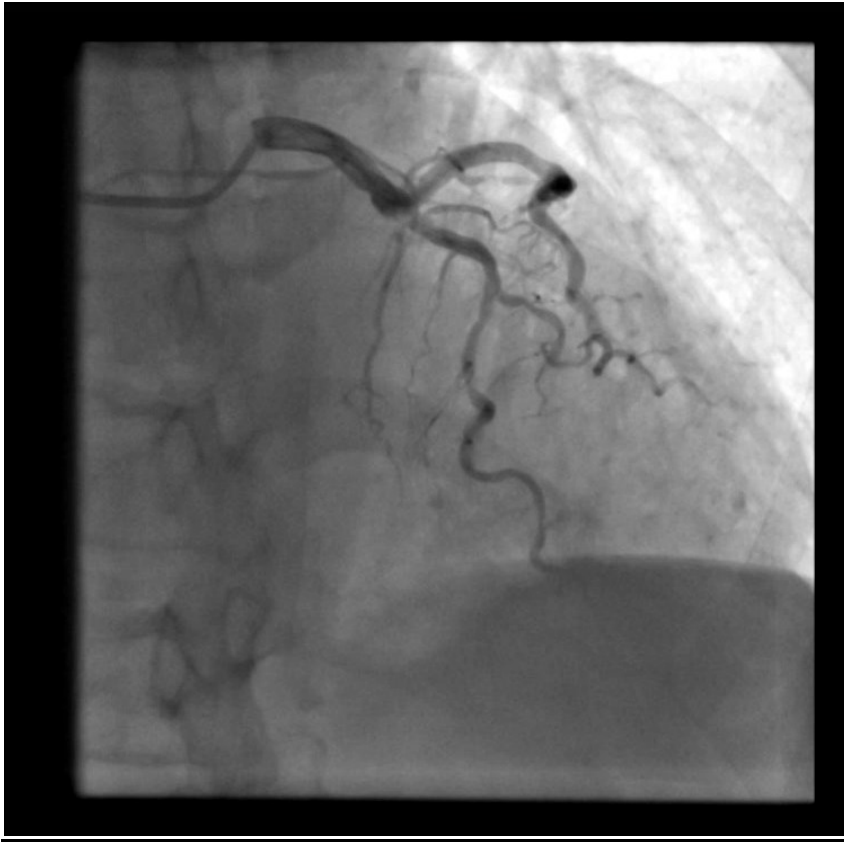

Moving Image 1. Diagnostic coronary angiogram (Right anterior oblique cranial).



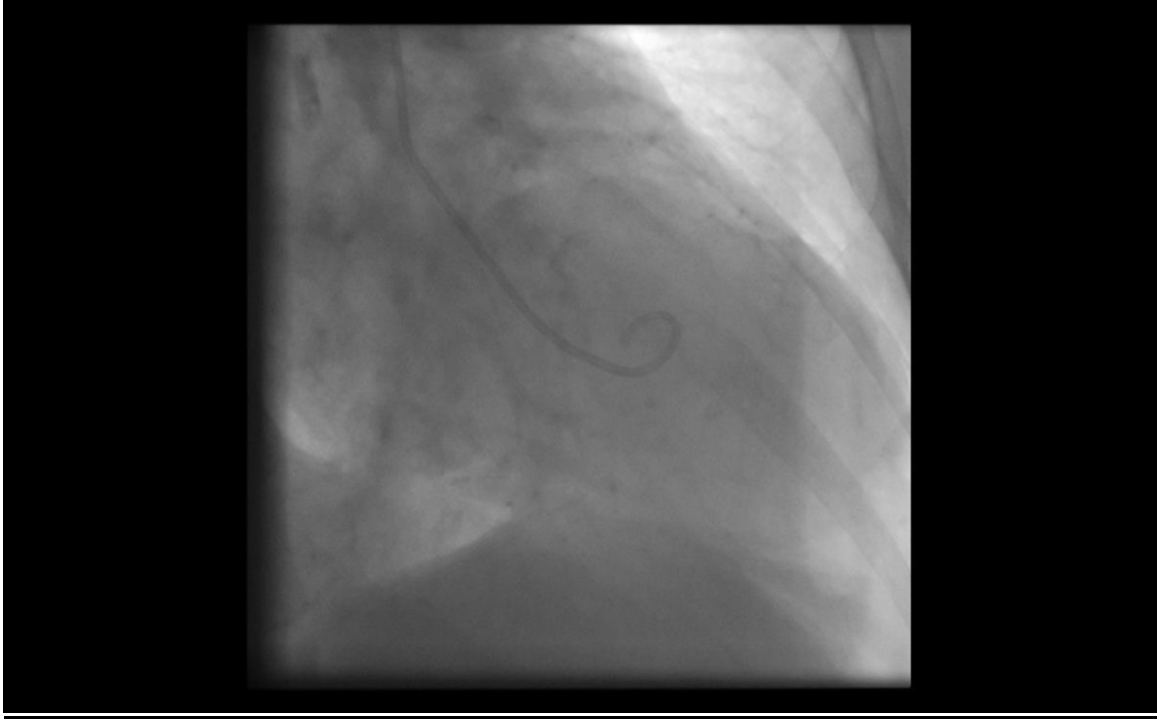

Moving image 2. Diagnostic left ventriculography (Right anterior oblique cranial).



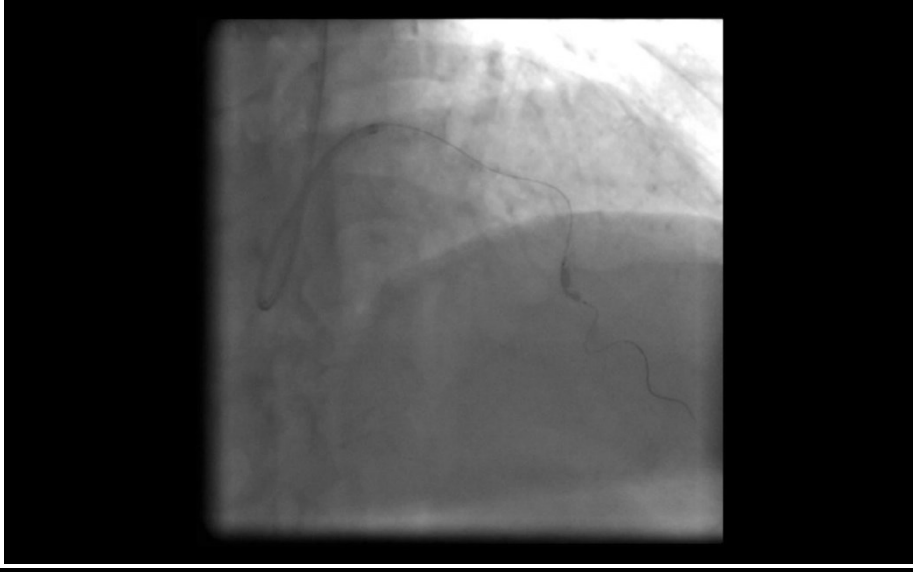

Moving image 3. Percutaneous intervention. (Right anterior oblique cranial).



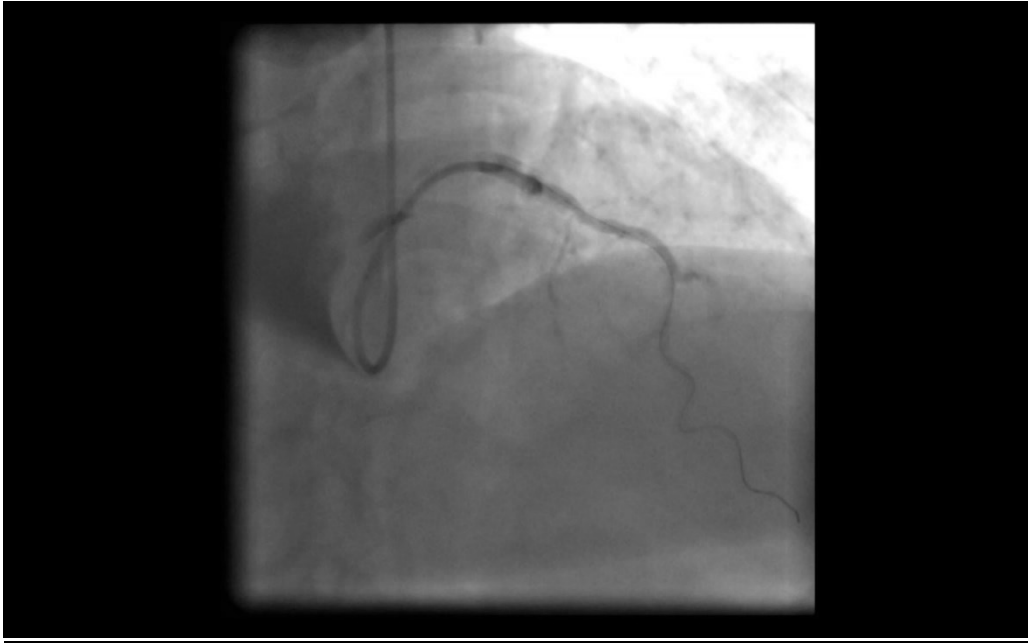

Moving image 4. Left anterior descending artery dissection (Right anterior oblique cranial).



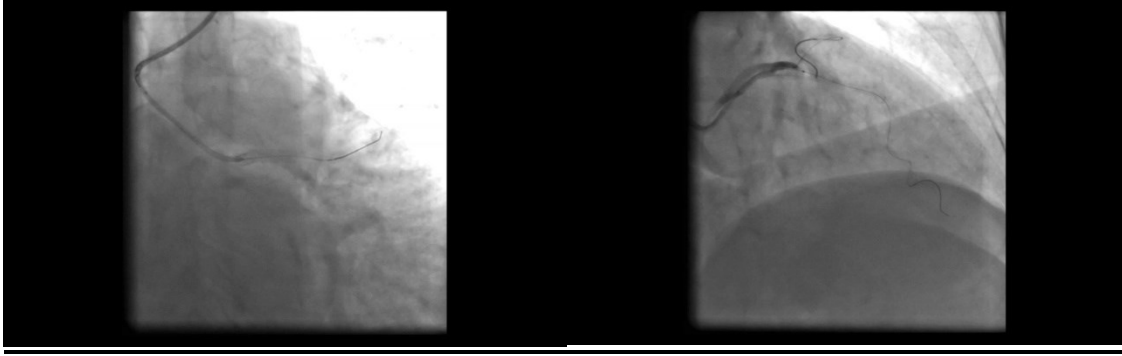

Moving images 5. A: Percutaneous treatment of the left anterior descending artery, left main and aortic cusp dissection B: Final result. (Right anterior oblique cranial (A) and caudal (B)).



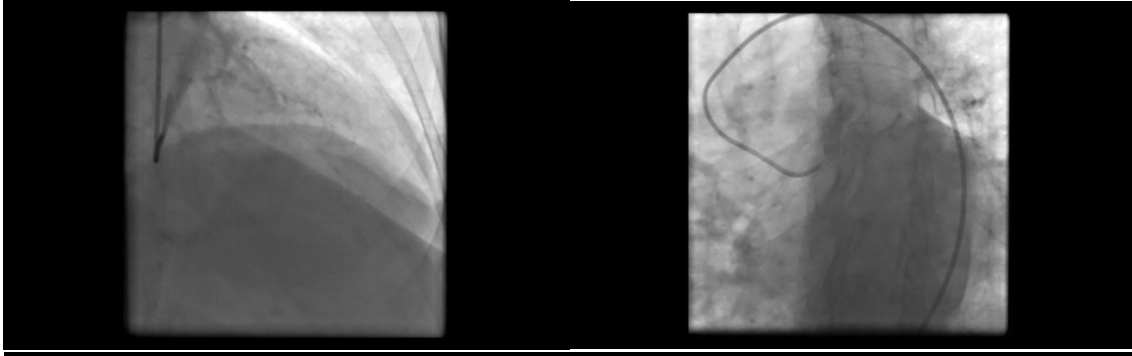

Moving image 6. Fifteen months later (Right anterior oblique cranial (A) and caudal (B)).



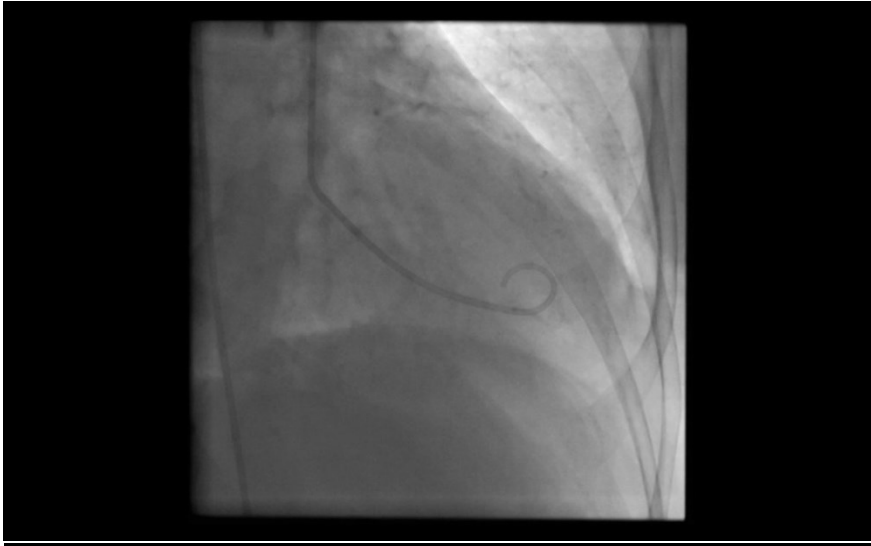

Moving image 7. Ventriculography fifteen months later (Right anterior oblique cranial).