

Case Report

New Implant Design with Midcrestal and Apical Wing Thread for Increased Implant Stability in Single Postextraction Maxillary Implant

Antonio Scarano  ^{1,2,3}, Bartolomeo Assenza,¹ Francesco Inchingolo,⁴
Filiberto Mastrangelo  ⁵ and Felice Lorusso  ¹

¹Department of Medical, Oral and Biotechnological Sciences and CeSi-MeT, University of Chieti-Pescara, Via dei Vestini, 31, 66100 Chieti, Italy

²Zirconia Implant Research Group (Z.I.R.G), International Academy of Ceramic Implantology, USA

³Department of Oral Implantology, Dental Research Division, Colledge Ingà, UNINGÁ, Cachoeiro de Itapemirim 29312, Brazil

⁴Department of Interdisciplinary Medicine, University of Bari "Aldo Moro", 70121 Bari, Italy

⁵Department of Clinical and Experimental Medicine, University of Foggia, Foggia, Italy

Correspondence should be addressed to Antonio Scarano; ascarano@unich.it

Received 11 June 2019; Revised 6 August 2019; Accepted 14 August 2019; Published 5 September 2019

Academic Editor: Giuseppe Alessandro Scardina

Copyright © 2019 Antonio Scarano et al. This is an open access article distributed under the Creative Commons Attribution License, which permits unrestricted use, distribution, and reproduction in any medium, provided the original work is properly cited.

Background. The immediate placement of a dental implant could represent an option treatment for the rehabilitation of a postextractive missing tooth socket to replace compromised or untreatable teeth, with the advantage of single-session surgery. In this way, the anatomy of the alveolar bone defect, the preservation of the buccal cortical bone, and the primary stability of the fixture represent the critical factors that consent a precise implant placement. **Objective.** This case report describes a novel fixture design for postextractive alveolar socket immediate implant. **Methods.** Two patients (25 and 31 years old) were treated for postextractive dental implant placement to replace both central upper incisor teeth with four implants. The residual bone implant gap was not filled with graft or bone substitute. The restoration was provided following a standard loading protocol by a cement-sealed prosthetic abutment. **Results.** Clinically, all implants positioned showed an excellent insertion torque. No postoperative complications were reported. At 6 months of healing, the buccal cortical bone and the implant stability were present and well maintained. **Conclusion.** The evidence of this study allows us to underline the possible advantages of this new fixture design for postextractive implant technique.

1. Introduction

Nowadays, dental implants are recognized as a reliable treatment option for replacing missing teeth for periodontal defects, endodontic problems, trauma, fracture, and bone tissue atrophy is often present, which is more marked in a horizontal direction [1, 2].

The presence of vertical and horizontal lack of bone tissue represents an indispensable condition in order to reach stable implant-prosthetic rehabilitation over time [3–5]. Primary implant stability is a key factor that influences the success rate of these implants and determines the timing of

prosthetic loading [6]. Many factors influence implant stability such as quality and quantity [7], shape, size, length, and the variety of surfaces [8, 9]. Primary implant stability is also important in case of immediate implant placement into fresh extraction sockets [10].

In this clinical situation, there is a bone defect and primary implant stability is very difficult to achieve. The surgical method allows reaching aspired aesthetical results, but a certain failure percentage has been reported [11, 12] due to different causes such as the presence of bacteria, absence of good primary stability, and lack of adequate bone support. Nowadays, the most used surgical protocol constitutes



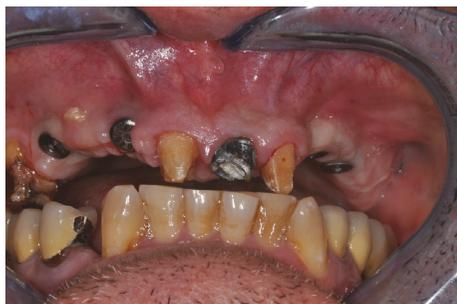

FIGURE 1: The teeth before extraction.

removing the causal element and waiting 2 months or more in order to reach socket healing. In a case of inadequate bone tissue where regenerative surgery is used to rehabilitate function and aesthetics [12, 13], it is necessary to wait an additional healing period.

In case of immediate postextractive implants for increasing the implant stability, a new implant geometry was introduced, aimed specifically at enabling better initial and long-term stability. This implant has a specially designed expanded diameter and a midcrestal and apical “wing” thread, which provides added bone contact for a higher insertion torque for primary stability.

The aim of this case report was to evaluate this novel implant design in two patients with immediate postextractive implant in an aesthetic area.

2. Case Report

A total of two patients, a 25-year-old male and a 31-year-old female, who required extraction of both central upper incisor teeth because of caries were selected. Neither patient presented chronic or acute diseases that could influence osseointegration. The patients were nonsmokers with a good and correct domiciliary oral hygiene. A three-dimensional radiographic tomography scan (CBCT) (Vatech Ipax 3D PCH-6500, Fort Lee, NJ, USA) was performed before and after 6 months of implant placement. Two grams of amoxicillin was prescribed to both patients 2 hours before surgery. Chlorhexidine digluconate mouthwashes (Curaden Healthcare S.p.A., Saronno, Italy) were also recommended for at least 7 days after every meal or beverage, avoiding rinsing by water.

The extraction of the teeth was executed without flap in order to allow postextractive implant placement (Figures 1 and 2). To prepare the implant site, a 2 mm diameter bur was first used that was 15° palatally inclined and worked along the socket remaining after extraction; this inclination allows the palatal direction preserving greater quantity of vestibular bone tissue. It must be emphasized that the implant sites did not respect socket length completely, since they had to move apically in a palatal direction. Compared to the implant, the site has to have a smaller section (0.5 mm) in order to guarantee greater quantity of vestibular bone tissue and assure valid primary stability. The final bur length has to be equal to the inserting fixture, which was 12 mm in these two cases. The implant site was prepared with



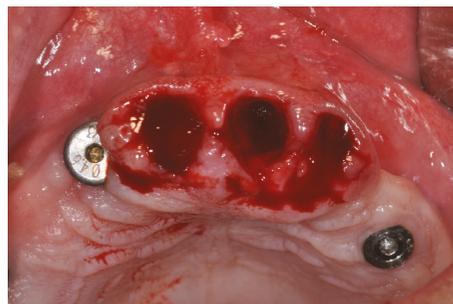

FIGURE 2: Extraction of the compromised element without flap elevation.



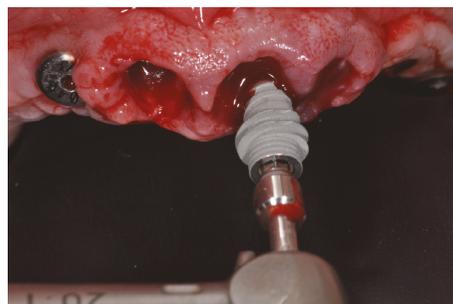

FIGURE 3: Placement of the implant with expanded diameter thread in the midcrestal and apical area.

dedicated surgical cutters, as indicated by the manufacturer with a sequential cutter passage: pilot cutter 2 mm and 3.1 mm, 3.9 mm then 4.25 mm terminal cutter. To verify the height of the implant site preparation, a 2 mm diameter and 12 mm length measurer was inserted. The insertion of a 4.5 mm diameter and 12 mm length X-Space implant (Bone System® Implant System, Milano, Italy) completed the surgery (Figure 3). This dental implant has a rounded apex and two sharp and highly engaging threads, located close to each other to facilitate implant insertion.

The implants were placed with a mean insertion torque of 35.5 ± 4 Ncm measured with a manual torque wrench by the dentist and recorded for statistical analysis (GraphPad 6.0, Prism, San Diego, USA). No bone substitute was used for filling the implant gap. The implants were loaded with standard protocol, and the reverse torque was evaluated at 6 months after healing in the second phase surgery [14, 15].

3. Results

The four implant implants showed good radiologic osseointegration (Figure 4). The application of a 60 Ncm torque by a manual torque after 6 months of implant placement was not sufficient for detaching them from the bone. This confirms the good integration of the implants. A three-dimensional radiographic tomography scan (CBCT) (Vatech Ipax 3D PCH-6500, Fort Lee, NJ, USA) was performed before the procedure. The CBCT image after 6 months of implant placement showing the preserved buccal plate and the gap was filled by a new bone (Figure 4).

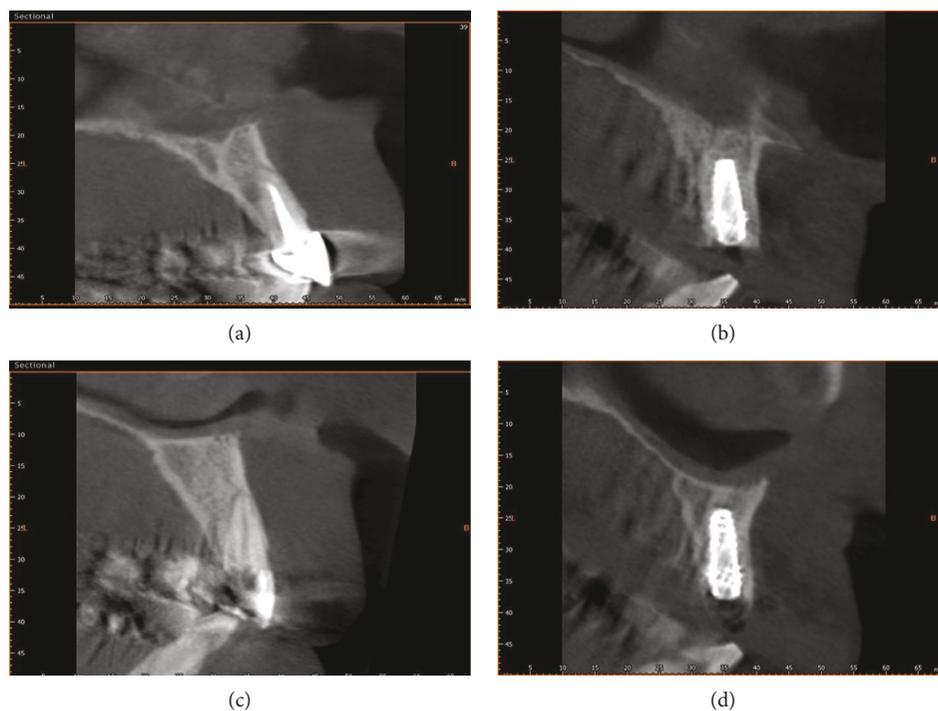

FIGURE 4: (a) Before extraction the CBCT image showing a thin buccal plate. (b) After 6 months of implant placement, the buccal plate was preserved and the gap was filled by new a bone. (c) Second clinical case. Before extraction, there is a thin buccal plate. (d) After 6 months of implant placement. Also in this case, the buccal plate was preserved.

4. Discussion

The application of this new implant design in immediate postextractive socket guarantees a valid primary stability that is indispensable for following implant osseointegration. The use of the studied implant with an expanded diameter and midcrestal and apical “wing” thread, inserted by dynamometer ratchet pressure, determines preservation of the postextractive site and increases implant stability. Immediate implant placement into fresh extraction sockets is extensively used in clinical practice and is considered a predictable and acceptable procedure [16, 17]. In this report, the procedure for immediate implant placement with an expanded diameter thread in the midcrestal and apical area was conducted as planned and a favourable result was obtained, as shown by the initial postoperation images. Ever since the immediate implant placement procedure was developed, the maintenance of the buccal bony wall and implant stability has always been a major concern for implantologists.

5. Conclusion

After 6 months of clinical observation, this report demonstrates that the stability of immediately placed implants can be ensured by an expanded diameter thread in the midcrestal and apical area. However, due to the limitations associated with the use of only two case reports and four implants, further research is required to confirm it.

Conflicts of Interest

The authors declare that they have no conflicts of interest.

References

- [1] C. E. Jansen and A. Weisgold, “Presurgical treatment planning for the anterior single-tooth implant restoration,” *Compendium of Continuing Education in Dentistry*, vol. 16, no. 8, 1995.
- [2] P. S. Wöhrle, “Single-tooth replacement in the aesthetic zone with immediate provisionalization: fourteen consecutive case reports,” *Practical Periodontics and Aesthetic Dentistry*, vol. 10, no. 9, pp. 1107–1114, 1998.
- [3] A. Scarano, A. Piattelli, G. Murmura, G. Iezzi, B. Assenza, and C. Mancino, “Delayed expansion of the atrophic mandible by ultrasonic surgery: a clinical and histologic case series,” *The International Journal of Oral & Maxillofacial Implants*, vol. 30, no. 1, pp. 144–149, 2015.
- [4] A. Scarano, G. Murmura, G. Vantaggiato et al., “Delayed expansion of atrophic mandible (deam): a case report,” *Oral & Implantology*, vol. 10, no. 2, pp. 190–196, 2017.
- [5] A. Scarano, F. Carinci, B. Assenza, M. Piattelli, G. Murmura, and A. Piattelli, “Vertical ridge augmentation of atrophic posterior mandible using an inlay technique with a xenograft without miniscrews and miniplates: case series,” *Clinical Oral Implants Research*, vol. 22, no. 10, pp. 1125–1130, 2011.
- [6] L. Sennerby and N. Meredith, “Implant stability measurements using resonance frequency analysis: biological and biomechanical aspects and clinical implications,” *Periodontology 2000*, vol. 47, no. 1, pp. 51–66, 2008.

- [7] F. Javed and G. E. Romanos, "The role of primary stability for successful immediate loading of dental implants. A literature review," *Journal of Dentistry*, vol. 38, no. 8, pp. 612–620, 2010.
- [8] P. Cappare, G. Sannino, M. Minoli, P. Montemezzi, and F. Ferrini, "Conventional versus digital impressions for full arch screw-retained maxillary rehabilitations: a randomized clinical trial," *International Journal of Environmental Research and Public Health*, vol. 16, no. 5, p. 829, 2019.
- [9] P. Capparé, R. Vinci, D. A. di Stefano et al., "Correlation between initial BIC and the insertion torque/depth integral recorded with an instantaneous torque-measuring implant motor: an in vivo study," *Clinical Implant Dentistry and Related Research*, vol. 17, Supplement 2, pp. e613–e620, 2015.
- [10] A. Scarano, "Traditional postextractive implant site preparation compared with pre-extractive interradicular implant bed preparation in the mandibular molar region, using an ultrasonic device: a randomized pilot study," *The International Journal of Oral & Maxillofacial Implants*, vol. 32, no. 3, pp. 655–660, 2017.
- [11] A. Piattelli, A. Scarano, and M. Piattelli, "Microscopical aspects of failure in osseointegrated dental implants: a report of five cases," *Biomaterials*, vol. 17, no. 12, pp. 1235–1241, 1996.
- [12] L. Huys, "Replacement therapy and the immediate post-extraction dental implant," *Implant Dentistry*, vol. 10, no. 2, pp. 93–102, 2001.
- [13] D. P. Tarnow and R. N. Eskow, "Considerations for single-unit esthetic implant restorations," *Compendium of Continuing Education in Dentistry*, vol. 16, no. 8, 1995.
- [14] N. Mall, B. Dhanasekar, and I. N. Aparna, "Validation of implant stability: a measure of implant permanence," *Indian Journal of Dental Research*, vol. 22, no. 3, pp. 462–467, 2011.
- [15] S. G. Simeone, M. Rios, and J. Simonpietri, "Reverse torque of 30 Ncm applied to dental implants as test for osseointegration—a human observational study," *International Journal of Implant Dentistry*, vol. 2, no. 1, p. 26, 2016.
- [16] L. Tettamanti, C. Andrisani, M. A. Bassi, R. Vinci, J. Silvestre-Rangil, and A. Tagliabue, "Post extractive implant: evaluation of the critical aspects," *Oral & Implantology*, vol. 10, no. 2, pp. 119–128, 2017.
- [17] A. Barone, P. Toti, A. Quaranta, G. Derchi, and U. Covani, "The clinical outcomes of immediate versus delayed restoration procedures on immediate implants: a comparative cohort study for single-tooth replacement," *Clinical Implant Dentistry and Related Research*, vol. 17, no. 6, pp. 1114–1126, 2015.



Hindawi

Submit your manuscripts at
www.hindawi.com

