

Case Report

Endobronchial Foreign Body Presenting as Exacerbation of Asthma

James E. Tsang,¹ June Sun,² Gaik C. Ooi,³ and Kenneth W. Tsang²

¹Royal College of Surgeons in Ireland, Dublin 2, Ireland

²University Department of Medicine, The University of Hong Kong and Queen Mary Hospital, Pok Fu Lam Road, Pok Fu Lam, Hong Kong

³University Department of Diagnostic Radiology, The University of Hong Kong and Queen Mary Hospital, Pok Fu Lam Road, Pok Fu Lam, Hong Kong

Correspondence should be addressed to Kenneth W. Tsang; kwtsang@hku.hk

Received 11 August 2017; Accepted 23 October 2017; Published 13 December 2017

Academic Editor: Yahia A. Raja'a

Copyright © 2017 James E. Tsang et al. This is an open access article distributed under the Creative Commons Attribution License, which permits unrestricted use, distribution, and reproduction in any medium, provided the original work is properly cited.

Airway foreign bodies are a leading cause of death among children and require urgent recognition by medical personnel. While most cases are diagnosed readily from a clinical history of acute respiratory distress, some cases remain more indolent and present later. We report the case of a 7-year-old boy who aspirated a “LEGO” toy and presented with a week history of increasing respiratory distress compatible with known asthma. Despite a normal chest X-ray, a low-dose computed tomography showed the presence of a foreign body in the left main bronchus, which was subsequently removed by fiberoptic bronchoscopy. Our case serves to reemphasize the importance of considering airway foreign bodies as a cause of respiratory distress, especially in young children.

1. Introduction

Accidental aspiration of a foreign body is the 4th most common cause of death among infants and preschool children [1], affecting thousands of children every year, and it remains a common and significant health hazard [2, 3]. In the United States alone, airway FBs are the 3rd commonest cause of death due to unintentional injury in children younger than 1 year [4] and account for more than 17,000 emergency department visits and 220 deaths in children aged 14 years or younger [4]. A prompt and accurate diagnosis, followed by urgent retrieval of the airway FB, is therefore of the utmost importance.

The diagnosis of airway FB is usually obvious with acute onset of dyspnoea, wheezing, and respiratory distress and can be made in 85% of cases at the first physician encounter, as reported in a series of 1269 FB events. However, the remaining 15% of cases can present more elusively, with diagnoses often made after >1 week of delay, leading to complications including pneumonia and atelectasis [5]. Some series report that complications, albeit usually mild, arise in 22–33% of children with airway FB. However, more serious complications such as hydropneumothorax, bronchial stenosis, pulmonary abscess, atelectasis, bronchiectasis, and

foreign body dislodgement can also develop, particularly in delayed treatment [6]. Although bronchoscopy is the treatment of choice and usually safe and effective, potentially serious complications occur in 6–8% of procedures, including the development of pneumomediastinum, trachea laceration, vocal cords laceration, subglottic oedema, and necessity for thoracotomy, bronchotomy, or lobectomy [7]. It is therefore imperative not to overlook airway FB among children with respiratory symptoms [8].

We recently encountered a 7-year-old Caucasian asthmatic boy with a 1-week history of subacute deterioration of asthma. He was subsequently found to have a LEGO toy lodged in his left main bronchus. Upon removal of the FB, the patient made a rapid recovery. Our case serves to reemphasize the importance of considering the harbouring of an airway FB in children and adolescents with unexplained respiratory distress.

2. Case Presentation

An otherwise healthy 7-year-old Caucasian boy (CS) was admitted as an emergency case on the evening of 23 August 2013 to the Paediatrics Unit of the Hong Kong Adventist

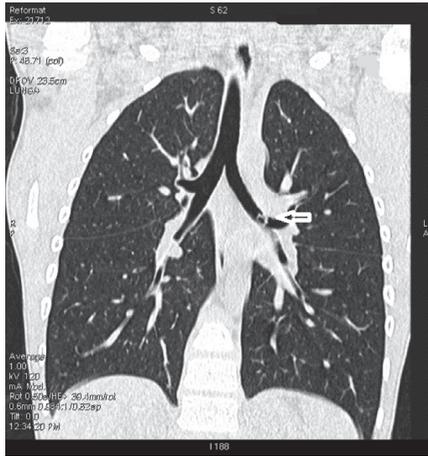

FIGURE 1: A low-dose CT thorax, at coronal plane, showing an intraluminal foreign body with an inverted U appearance (arrow) lodged at the distal left main bronchus measuring $5.4 \times 6.8 \times 7$ mm.

Hospital with a 4-day history of increasing respiratory distress. He was well until an incident when he was playing with a LEGO toy at 9 pm four nights before. During this event, CS apparently inhaled a small, round item. He subsequently experienced moderately severe choking and coughing but improved after sleep. The next day, he became wheezy but had no fever or cough. Persistent wheezing led his parents to consult his family physician the day before his admission. CS was prescribed a Salbutamol inhaler for use as required, as the situation was misidentified as a case of asthma, without knowledge of the above incident. He subsequently experienced increasing wheezing and coughing but had no haemoptysis or fever. CS had suffered from regular “bronchitis,” consistent with mild asthma, twice a year since 3 years of age. He, nonetheless, had a clinically uneventful preceding year until the episode in question. He was hospitalised briefly with an episode of community-acquired pneumonia two years beforehand. He was on no regular medication and had no known allergy.

Physical examination initially showed a well-developed boy who was rather uncomfortable. He had hoarseness, which was apparently long-standing. His blood pressure was 110/59 mmHg and weight was 23.5 kg. He had a fever of 37.6°C and a room air SaO₂ of 95%. Examination of his chest showed isolated left-sided wheezing and reduced breath sounds, but otherwise normal for respiratory examination. He had no cervical lymphadenopathy or finger clubbing. There was no surgical emphysema. Physical examination was otherwise normal for the cardiovascular and abdominal systems. His chest X-rays taken one day before admission, by his family physician, and upon emergency admission were both normal. He, therefore, underwent a low-dose CT thorax, which showed an intraluminal foreign body with an inverted U appearance lodged at the distal left main bronchus measuring $5.4 \times 6.8 \times 7$ mm (Figure 1).

The patient, therefore, underwent a fiberoptic bronchoscopy, using a standard size Olympus BF F260 adult bronchoscope under local anesthesia and sedation, on the evening of 25 August 2013 with the help of a senior anaesthetist. At

bronchoscopy, the upper airway, including the vocal cords, was normal. The entire trachea was normal and carina was sharp. Right main bronchus had mildly copious amount of mucus and the left main bronchus had moderate mucosal inflammation with mucus stagnation. There was a foreign body, with similar morphology revealed by the CT thorax, wedged firmly in the proximal left main bronchus with surrounding mild mucosal inflammation and haemorrhage (Figure 2(a)). A Paired Wire Helical Stone Retrieval Basket (Germini™, Boston Scientific) was, therefore, passed via the suction channel of the bronchoscope and was able to grip tightly around the FB. The FB was subsequently removed with withdrawal of the bronchoscope after the first attempt (Figure 2(b)). Upon removal of such, the left main bronchus showed slight mucosal haemorrhage, which subsided spontaneously. Subsequent examination of the left upper, lingula, and left lower lobes was normal down to subsegmental level.

CS was, therefore, treated after bronchoscopy with IV fluid, IV Maxipime 1g BD, and nebulized Salbutamol and Budesonide. He was immediately relieved of his cough and respiratory distress, and his chest became normal on examination, post-op. There was a spike of 38.5°C which lasted for 4 hours post-op. His chest X-ray the day after bronchoscopy was again normal. His chest became clear, and his SaO₂ on room air on discharge was 99%. There was no fever. He was discharged on 25th September 2013, 2 days after his emergency admission on Augmentin for three days and Symbicort 80 one puff BD. Upon review one week later at the outpatient clinic, CS reported no respiratory symptoms and repeatedly stated he had become extra cautious with his LEGO and other toys. His chest was clear on examination and there was no cervical lymphadenopathy. He was discharged and has been symptom-free to date.

3. Discussion

Asthma is the commonest chronic disease among children, and industrialized countries experience high lifetime asthma prevalence that has increased over recent decades [9]. The diagnosis for asthma is usually obvious clinically, although this is occasionally confused with other conditions, most notably with airway obstruction from other pathology. Asthma is occasionally wrongly diagnosed in the presence of airway FBs both in children and in adults, although this is seldom reported. In one case, a 9-year-old child was misdiagnosed as having asthma, which stemmed from symptoms secondary to stagnation of a tack in the bronchial tree for several years [10]. Occasionally, airway FB presents with clinical features suggestive of late-onset asthma, as reported in a 56-year-old Japanese subject, who even developed physiological evidence of obstructive pulmonary dysfunction and airway hyperresponsiveness to inhaled Methacholine [11]. In our patient, the typical wheezing and dyspnoea in a long-standing history compatible with asthma made it difficult to initially appreciate the presence of an airway FB, until intensive cross-examination of the patient and parents. This case serves to reemphasize the need to actively exclude airway FB among children, especially those under three years of age, with unexplained respiratory distress [5].

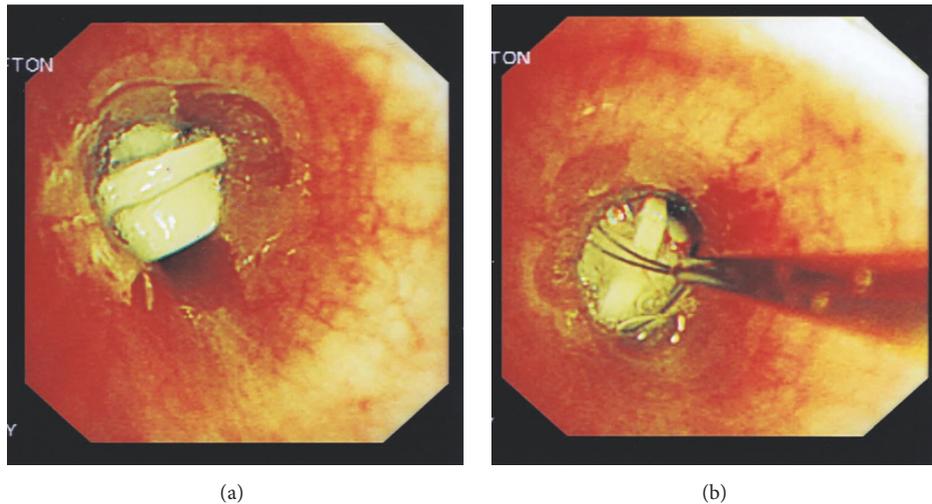

FIGURE 2: (a) Photograph showing the wedging of a “LEGO” in the left main bronchus of our patient (CS) and surrounding mucosal inflammation. (b) Photograph showing the capture of the “LEGO” in the left main bronchus of our patient (CS) by the Dormia Basket (Gemini).

The risk factors for airway foreign bodies in adults include psychiatric and neurological disorders, severe trauma, alcoholism, sedative usage, poor dentition, and advanced age [12]. Such clear stereotyping has not been identified among children with inhalation of airway FB, but such frequent occurrence is attributed to young children’s tendency to suckle and store foreign materials including foodstuffs in their mouths, alongside a proclivity for simultaneous running and crying. Paediatric airway foreign bodies are more common among children <3 years of age [5], boys [13], and nonwhites [14], compared with their counterparts. A large variety of airway FBs have been reported, including food (75%) and other organic materials such as plants (7%), inorganic materials such as metal and plastic objects (14%), and less commonly toys or parts of toys (1%) [15, 16]. These are predominantly located in the right bronchial tree (48–49%), less in the left (39–44%), and least likely in the upper airway or tracheal (4–13%) [15, 16]. Younger children appear to have a higher tendency to inhale organic food material while their counterparts inhale inorganic materials [17]. One series on 165 children showed that conforming objects such as balloons caused significantly more deaths in those ≥ 3 years than their counterparts and accounted for 29% of all deaths [14].

Inhalation of FB into the airways may be witnessed. Presence of a witness for the inhalation incident is usually diagnostic, although this does not guarantee the presence of an airway FB in situ as the patient can dislodge or cause migration of the airway FB through intensive coughing. There is a clear need for an early diagnosis for patients with airway FB although it is not always easy to diagnose airway foreign body, especially as young children under the age of three often cannot present a clear story. About 5.3% of the cases present 4–12 weeks after the aspiration incident [18] and thus present challenges in the diagnosis. The presence of choking, wheezing, and coughing occurs in 47.9–95% of cases [13, 17–19], but these symptoms are common and often nonspecific

among children. In contrast, acute or recurrent infection was the most frequent clinical presentation among adults with airway FB, which is uncommon for the general adult population [20]. The presence of an abnormal chest X-ray, including ipsilateral hyperinflation, atelectasis, infiltration or frank consolidation, and at later stages bronchiectasis, occurs in 42–73% of patients. A normal chest X-ray occurs in 33–52.4% of patients [21]. The use of inspiratory and expiratory views or fluoroscopy, to demonstrate air trapping or mediastinal shift, is not sensitive and nondiagnostic [19, 20, 22, 23]. Magnetic resonance imaging with T1-weighted images can also be useful for the diagnosis and location of peanut fragments in the lower airway [24], but the long scanning time, poor visualization of lung parenchyma, and the potential claustrophobia present challenges in an unwell child. Low-dose computed tomography (CT) is the most appropriate imaging modality, especially before proceeding to bronchoscopy, in light of its high speed, clear airway, and lung parenchymal resolution and availability [25]. Among 45 consecutive children with suspected FB aspiration, low-dose CT thorax identified 100% of the FBs, and its negative findings for such prevented 3 patients from proceeding to bronchoscopy [26]. Fiberoptic bronchoscopy is generally considered as the gold standard of diagnosis, as it will permit direct visualization of the major airways where FBs are often lodged [1]. More recently, the use of virtual CT bronchoscopy has also been proposed to examine the airways in the event of a suspected FB in situ and to help plan the bronchoscopic procedure [27].

Before the advent of bronchoscopic techniques, the mortality rate for airway FBs was unacceptably high at around 50% [28]. Many clinicians advocate the use of rigid bronchoscopy, performed under general anesthesia, as the standard FB extraction procedure [29]. The use of such, however, is associated with morbidity and mortalities. In one series, 5 patients (0.6%) died after the bronchoscopic procedures

[13], whether or not it was possible to directly attribute to the rigid bronchoscopy, general anesthesia, or individual patient parameters. Flexible bronchoscopy is generally regarded as the first-line procedure to remove airway FB in adult patients [30]. With increasing experience and development of better accessories, removal using a flexible bronchoscope under local anesthesia can be performed safely and successfully, as demonstrated in our case. A recent review of a series of 400 cases showed a success rate of 86% using flexible bronchoscopy [31]. Some authors also advocate proceeding directly to bronchoscopy, even with a negative chest X-ray, if there is clinical suspicion of an airway FB in children [13, 19].

Foreign body inhalation is not uncommon in children and bronchoscopy should be performed at the earliest opportunity when there is suspicion of foreign body inhalation, even in the case of a negative chest radiograph, preferably after an urgent low-dose CT thorax.

Conflicts of Interest

The authors declare that there are no conflicts of interest regarding the publication of this paper.

References

- [1] A. M. Salih, M. Alfaki, and D. M. Alam-Elhuda, "Airway foreign bodies: a critical review for a common pediatric emergency," *World Journal of Emergency Medicine*, vol. 7, no. 1, pp. 5–12, 2016.
- [2] M. Maraynes and K. Agoritsas, "Inhaled foreign bodies in pediatric patients: proven management techniques in the emergency department," *Pediatric Emergency Medicine Practice*, vol. 12, no. 10, pp. 1–14, 2015.
- [3] C. B. Franzese and J. M. Schweinfurth, "Delayed diagnosis of a pediatric airway foreign body: case report and review of the literature," *Ear, Nose, & Throat Journal*, vol. 81, no. 9, pp. 655–656, 2002.
- [4] National Safety Council, "Injury, Death and Fatality Statistics," http://www.nsc.org/news_resources/injury_and_death_statistics/Pages/InjuryDeathStatistics.aspx.
- [5] J. Reilly, J. Thompson, and C. MacArthur, "Pediatric aerodigestive foreign body injuries are complications related to timeliness of diagnosis," *The Laryngoscope*, vol. 107, no. 1, pp. 17–20, 1997.
- [6] K. H. Steen and T. Zimmermann, "Tracheobronchial aspiration of foreign bodies in children: A study of 94 cases," *The Laryngoscope*, vol. 100, no. 5, pp. 525–530, 1990.
- [7] J. T. Zerella, M. Dimler, L. C. McGill, and K. J. Pippus, "Foreign body aspiration in children: Value of radiography and complications of bronchoscopy," *Journal of Pediatric Surgery*, vol. 33, no. 11, pp. 1651–1654, 1998.
- [8] C. F. D. Oliveira, J. F. L. D. Almeida, E. J. Troster, and F. A. C. Vaz, "Complications of tracheobronchial foreign body aspiration in children: report of 5 cases and review of the literature," *Revista do Hospital das Clínicas*, vol. 57, no. 3, pp. 108–111, 2002.
- [9] J. P. Hollenbach and M. M. Cloutier, "Childhood asthma management and environmental triggers," *Pediatric Clinics of North America*, vol. 62, no. 5, pp. 1199–1214, 2015.
- [10] A. Arias Cruz, S. N. González Díaz, G. Galindo Rodríguez, and C. Canseco González, "Bronchial foreign body as a differential diagnosis of asthma. A report of a case and literature review," *Revista Alergia México*, vol. 49, no. 3, pp. 95–98, 2002.
- [11] H. Matsuse, T. Shimoda, T. Kawano et al., "Airway foreign body with clinical features mimicking bronchial asthma," *Respiration*, vol. 68, no. 1, pp. 103–105, 2001.
- [12] R. H. Stewardson and L. M. Nyhus, "Pulmonary aspiration: an update," *JAMA Surgery*, vol. 112, no. 10, pp. 1192–1197, 1977.
- [13] I. Paşaoğlu, R. Doğan, M. Demircin, A. Hatipoğlu, and A. Y. Bozer, "Bronchoscopic removal of foreign bodies in children: retrospective analysis of 822 cases," *The Thoracic and Cardiovascular Surgeon*, vol. 39, no. 2, pp. 95–98, 1991.
- [14] F. L. Rimell, A. Thome, S. Stool et al., "Characteristics of objects that cause choking in children," *Journal of the American Medical Association*, vol. 274, no. 22, pp. 1763–1766, 1995.
- [15] J. J. Travassos, S. V. Barbas, J. M. Fernandes et al., "Foreign-body aspiration in adults," *Revista do Hospital Das Clínicas*, vol. 46, no. 4, pp. 193–195, 1991.
- [16] A. L. Causey, D. S. Talton, R. C. Miller, and E. T. Warren, "Aspirated safety pin requiring thoracotomy: Report of a case and review," *Pediatric Emergency Care*, vol. 13, no. 6, pp. 397–400, 1997.
- [17] P. S. Lemberg, D. H. Darrow, and L. D. Holinger, "Aerodigestive tract foreign bodies in the older child and adolescent," *Annals of Otolaryngology & Laryngology*, vol. 105, no. 4, pp. 267–271, 1996.
- [18] S. P. S. Yadav, J. Singh, N. Aggarwal, and A. Goel, "Airway foreign bodies in children: Experience of 132 cases," *Singapore Medical Journal*, vol. 48, no. 9, pp. 850–853, 2007.
- [19] A. B. Silva, H. R. Muntz, and R. Clary, "Utility of conventional radiography in the diagnosis and management of pediatric airway foreign bodies," *Annals of Otolaryngology & Laryngology*, vol. 107, no. 10, pp. 834–838, 1998.
- [20] M. Blanco Ramos, A. Fernández-Villar, J. E. Rivo et al., "Extraction of airway foreign bodies in adults: experience from 1987–2008," *Interactive Cardiovascular and Thoracic Surgery*, vol. 9, no. 3, pp. 402–405, 2009.
- [21] K. S. Sodhi, A. K. Saxena, M. Singh, K. L. N. Rao, and N. Khandelwal, "CT virtual bronchoscopy: New non invasive tool in pediatric patients with foreign body aspiration," *The Indian Journal of Pediatrics*, vol. 75, no. 5, pp. 511–513, 2008.
- [22] R. M. Esclamado and M. A. Richardson, "Laryngotracheal Foreign Bodies in Children: A Comparison With Bronchial Foreign Bodies," *American Journal of Diseases of Children*, vol. 141, no. 3, pp. 259–262, 1987.
- [23] L. C. Mu, D. Q. Sun, and P. He, "Radiological diagnosis of aspirated foreign bodies in children: review of 343 cases," *The Journal of Laryngology & Otolaryngology*, vol. 104, no. 10, pp. 778–782, 1990.
- [24] H. Imaizumi, M. Kaneko, S. Nara, H. Saito, K. Asakura, and H. Akiba, "Definitive diagnosis and location of peanuts in the airways using magnetic resonance imaging techniques," *Annals of Emergency Medicine*, vol. 23, no. 6, pp. 1379–1382, 1994.
- [25] I. Adaletli, S. Kurugoglu, S. Ulus et al., "Utilization of low-dose multidetector CT and virtual bronchoscopy in children with suspected foreign body aspiration," *Pediatric Radiology*, vol. 37, no. 1, pp. 33–40, 2007.
- [26] W. Bai, X. Zhou, X. Gao, C. Shao, J. A. Califano, and P. K. Ha, "Value of chest CT in the diagnosis and management of tracheobronchial foreign bodies," *Pediatrics International*, vol. 53, no. 4, pp. 515–518, 2011.
- [27] N. Cevizci, A. I. Dokucu, D. Baskin et al., "Virtual bronchoscopy as a dynamic modality in the diagnosis and treatment of suspected foreign body aspiration," *European Journal of Pediatric Surgery*, vol. 18, no. 6, pp. 398–401, 2008.

- [28] C. Jackson, "Observations on the pathology of foreign bodies in the air and food passages: based on the analysis of 628 cases," *Surgery, Gynecology & Obstetrics*, vol. 28, pp. 201–261, 1919.
- [29] D. Passali, M. Lauriello, L. Bellussi, G. C. Passali, F. M. Passali, and D. Gregori, "Foreign body inhalation in children: An update," *Acta Otorhinolaryngologica Italica*, vol. 30, no. 1, pp. 27–32, 2010.
- [30] A. J. Rodrigues, E. Q. Oliveira, P. R. Scordamaglio, M. G. Gregório, M. Jacomelli, and V. R. Figueiredo, "Flexible bronchoscopy as the first-choice method of removing foreign bodies from the airways of adults," *Jornal Brasileiro de Pneumologia*, vol. 38, no. 3, pp. 315–320, 2012.
- [31] A. L. Rafanan and A. C. Mehta, "Adult airway foreign body removal: what's new?" *Clinics in Chest Medicine*, vol. 22, no. 2, pp. 319–330, 2001.



Hindawi
Submit your manuscripts at
<https://www.hindawi.com>

