

## Case Report

# Traumatic Pseudoaneurysm of the Middle Meningeal Artery Causing an Intracerebral Hemorrhage

Wellingson Silva Paiva,<sup>1</sup> Almir Ferreira de Andrade,<sup>2</sup> Robson Luis Amorim,<sup>1</sup>  
Eberval Gadelha Figueiredo,<sup>1</sup> and Manoel Jacobsen Teixeira<sup>1</sup>

<sup>1</sup>Division of Neurosurgery, Department of Neurology, Hospital Das Clinicas, University of Sao Paulo Medical School, 05406000 Sao Paulo, Brazil

<sup>2</sup>Neurosurgical Emergency Unit, Division of Neurosurgery, Department of Neurology, Hospital Das Clinicas, University of Sao Paulo Medical School, Eneas Aguiar Street, Number 255, 4th floor, 05403010 Sao Paulo, Brazil

Correspondence should be addressed to Wellingson Silva Paiva, wellingsonpaiva@yahoo.com.br

Received 24 January 2010; Accepted 8 March 2010

Academic Editor: Richard A. Wennberg

Copyright © 2010 Wellingson Silva Paiva et al. This is an open access article distributed under the Creative Commons Attribution License, which permits unrestricted use, distribution, and reproduction in any medium, provided the original work is properly cited.

Traumatic aneurysms comprise less than 1% of all intracranial aneurysms. Most of these aneurysms are actually false aneurysms, or pseudoaneurysms, which are caused by the rupture of entire vessel wall layers, with the wall of the aneurysm being formed by the surrounding cerebral structures. Traumatic pseudoaneurysms of the middle meningeal artery are also rare. Only four cases have been reported in the literature with intracerebral hematoma. In this paper, the authors report a case of a patient with a ruptured traumatic pseudoaneurysm of the MMA who presented with an intracerebral hematoma in the left temporal region immediately after trauma; the patient underwent endovascular treatment.

## 1. Introduction

Traumatic aneurysms of the middle meningeal artery (MMA) are uncommon and are a well-known cause of intracranial hemorrhage (ICH). Traumatic aneurysms comprise less than 1% of all intracranial aneurysms [1]. Most of these aneurysms are actually false aneurysms, or pseudoaneurysms, which are caused by the rupture of entire vessel wall layers, with the wall of the aneurysm being formed by the surrounding cerebral structures [2]. Traumatic pseudoaneurysms of the middle meningeal artery (MMA) are also rare. Acute or delayed epidural hematoma is the most frequent presentation of traumatic pseudoaneurysms [2, 3], nonetheless they may sometimes be associated with a subdural hematoma or subarachnoid hemorrhage [2, 3].

Intracerebral hematoma due to ruptured traumatic pseudoaneurysm of the MMA is extremely rare [4]; only four cases have been reported in the literature, and our case is the first application of specific diagnosis technique. The authors report a case of a patient with a ruptured traumatic pseudoaneurysm of the MMA who presented

with an intracerebral hematoma (ICH) in the left temporal region immediately after trauma; the patient underwent endovascular treatment.

## 2. Case Report

A 33-years-old man suffered blunt head trauma in an automobile accident and was admitted to a local neurosurgical hospital. On admission, the patient was drowsy and his Glasgow Coma Scale (GCS) score was 13/15. Both pupils were isocoric and reactive to light. Neurological exam revealed no further abnormalities. Head Computed Tomography (CT) scan revealed a small intracerebral hematoma in the left middle cranial fossa associated with temporal fracture (Figure 1(a)). A multislice angioCT scan revealed a pseudoaneurysm of meningeal middle artery underneath temporal fracture (Figure 1(b)). Sequentially, the patient was submitted to cerebral angiogram that revealed active bleeding from the left MMA and an active extravasation of contrast media, and a pseudoaneurysm with 0.3 cm in

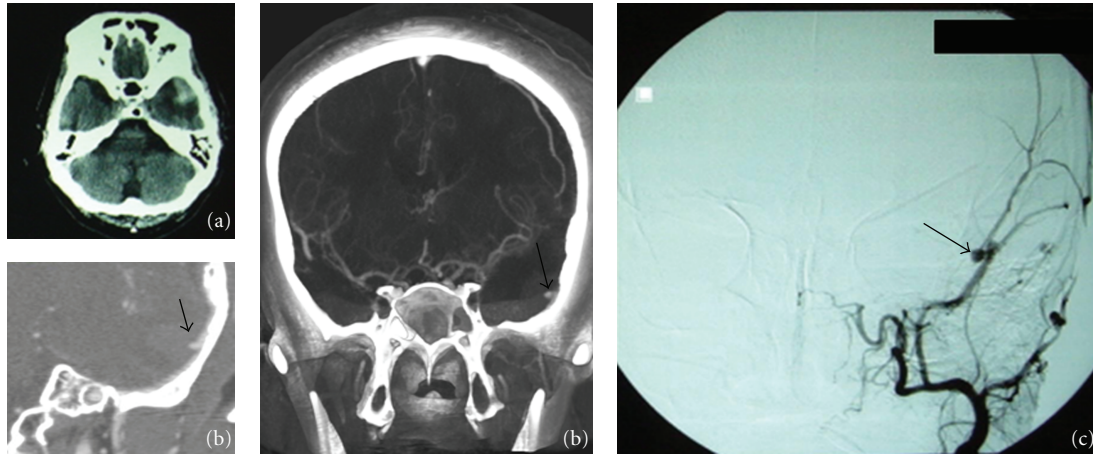

FIGURE 1: Patient with traumatic intracerebral hematoma: in (a) skull computed tomography with temporal hematoma, in (b) angiogram with hematoma and pseudoaneurysm, and in (c) digital angiography confirms a pseudoaneurysm in middle meningeal artery.

diameter, that had arisen from the anterior branch of the left MMA (Figure 1(c)). Embolization of MMA with Hystoacryl was performed to complete obliteration of the artery. Follow-up head CT scan showed no significant hematoma enlargement. The patient presented an improvement in consciousness for GCS score 15 after two days. On discharge, four days after trauma his GCS score was 15.

### 3. Discussion

Hematomas by ruptured traumatic pseudoaneurysms of MMA usually present with extradural hematomas [5, 6]. However, traumatic pseudoaneurysms of the MMA, although rare, have been considered as a possible etiology of acute intracerebral hematoma. Only four cases of ICHs caused by the rupture of traumatic MMA pseudoaneurysms have been reported in the English literature [7–10]. In this paper, we describe the first application of angioCT for diagnosis of pseudoaneurysm of MMA.

In 92% of cases, traumatic aneurysms are associated with a skull fracture extending across the course of the meningeal artery and causing a tear in the arterial wall. Histologically, they are false aneurysms that contain none of the normal arterial layers but are lined by fibro-connective tissue surrounding a hole in the arterial wall [11].

On angiography, meningeal pseudoaneurysms have specific characteristics [12, 13]; they are peripherally located at a distance from a branching point and do not show evidence of a neck. The sac is sometimes irregular. Its filling and emptying are delayed and very slow, so that the contrast medium has time to settle at the bottom of the aneurysm and the pre- and postaneurysmal segments of the meningeal artery are not opacified at the same time. In our case, the diagnosis was realized by CT, and the angiogram performed for confirm the diagnosis and to treat the aneurysm. The findings in angiogram indicate that brain hematoma arises to pseudoaneurysm of MMA.

The natural history of traumatic aneurysms is not well known, but progressive growth of traumatic aneurysms has been demonstrated on repeated angiograms [14, 15]. Traumatic PMMA may regress, thrombose, enlarge, or rupture. Pseudoaneurysm of the middle meningeal artery carries a high risk of rupture, producing an abrupt neurological deterioration due to intracranial hematoma after a 3- to 30-day interval [16], which is associated with a mortality of 50% [16, 17]. Therefore, preventive therapy is required for this vascular lesions [17, 18]. Because rupture of a pseudoaneurysm of the middle meningeal artery can be lethal, like this case, we emphasize early diagnosis and early preventive treatment.

### References

- [1] B. G. Benoit and G. Wortzman, "Traumatic cerebral aneurysms: clinical features and natural history," *Journal of Neurology Neurosurgery and Psychiatry*, vol. 36, no. 1, pp. 127–138, 1973.
- [2] M. Morard, N. de Tribolet, and T. Eller, "Traumatic aneurysm of the posterior inferior cerebellar artery: case report," *Neurosurgery*, vol. 29, no. 3, pp. 438–441, 1991.
- [3] A. F. de Andrade, E. G. Figueiredo, J. G. Caldas, et al., "Intracranial vascular lesions associated with small epidural hematomas," *Neurosurgery*, vol. 62, no. 2, pp. 416–420, 2008.
- [4] K. Korosue, T. Kondoh, Y. Ishikawa, T. Nagao, N. Tamaki, and S. Matsumoto, "Acute subdural hematoma associated with nontraumatic middle meningeal artery aneurysm: case report," *Neurosurgery*, vol. 22, no. 2, pp. 411–413, 1988.
- [5] R. Garza-Mercado and R. A. Rangel, "Extradural hematoma associated with traumatic middle meningeal artery pseudoaneurysm. Report of two cases," *Neurosurgery*, vol. 5, no. 4, pp. 500–503, 1979.
- [6] T. Kimura, K. Sako, M. Satoh, et al., "Posttraumatic pseudoaneurysm of the middle meningeal artery. A case report," *Neurological Surgery*, vol. 23, no. 11, pp. 1021–1025, 1995.
- [7] M. Bruneau, T. Gustin, K. Zekhnini, and C. Gilliard, "Traumatic false aneurysm of the middle meningeal artery causing

- an intracerebral hemorrhage: case report and literature review,” *Surgical Neurology*, vol. 57, no. 3, pp. 174–178, 2002.
- [8] D. Lim, T. S. Kim, S. P. Joo, and S. H. Kim, “Intracerebral hematoma caused by ruptured traumatic pseudoaneurysm of the middle meningeal artery: a case report,” *Journal of Korean Neurosurgical Society*, vol. 42, pp. 416–418, 2007.
- [9] C. L. Rumbaugh, R. T. Bergeron, and T. Kurze, “Intracranial vascular damage associated with skull fractures: radiographic aspects,” *Radiology*, vol. 104, no. 1, pp. 81–87, 1972.
- [10] P. Bozzetto-Ambrosi, G. Andrade, and H. Azevedo-Filho, “Traumatic pseudoaneurysm of the middle meningeal artery and cerebral intraparenchymal hematoma: case report,” *Surgical Neurology*, vol. 66, supplement 3, pp. S29–S31, 2006.
- [11] A. W. Auld, H. A. Aronson, and F. Gargano, “Aneurysm of the middle meningeal artery,” *Archives of Neurology*, vol. 13, no. 4, pp. 369–371, 1965.
- [12] I. Higazi, A. el-Banhawy, and F. El-Nady, “Importance of angiography in identifying false aneurysm of the middle meningeal artery as a cause of extradural hematoma. Case report,” *Journal of Neurosurgery*, vol. 30, no. 2, pp. 172–176, 1969.
- [13] R. A. Kuhn and H. Kugler, “False aneurysms of the middle meningeal artery,” *Journal of Neurosurgery*, vol. 21, pp. 92–96, 1964.
- [14] J.-F. Meder, A. Gaston, L. Merienne, S. Godon-Hardy, and D. Fredy, “Traumatic aneurysms of the internal and external carotid arteries. One case and a review of the literature,” *Journal of Neuroradiology*, vol. 19, no. 4, pp. 248–255, 1992.
- [15] H. Okumura, H. Tenjin, and S. Ueda, “A case of traumatic pseudoaneurysm of the middle meningeal artery treated with endovascular surgery,” *Neurological Surgery*, vol. 26, no. 10, pp. 929–933, 1998.
- [16] J. S. Flores, J. Vaquero, R. G. Sola, E. Rossi, R. Martinez, and P. Martinez, “Traumatic false aneurysms of the middle meningeal artery,” *Neurosurgery*, vol. 18, no. 2, pp. 200–203, 1986.
- [17] B. Holmes and R. E. Harbaugh, “Traumatic intracranial aneurysms: a contemporary review,” *Journal of Trauma*, vol. 35, no. 6, pp. 855–860, 1993.
- [18] M. Tsutsumi, K. Kazekawa, A. Tanaka, et al., “Traumatic middle meningeal artery pseudoaneurysm and subsequent fistula formation with the cavernous sinus: case report,” *Surgical Neurology*, vol. 58, no. 5, pp. 325–328, 2002.





**Hindawi**  
Submit your manuscripts at  
<http://www.hindawi.com>

