

Case Report

Successful Clipping of a Giant Anterior Inferior Cerebellar Artery Aneurysm with Combined Transpetrosal Approach

The-Hao Nguyen,¹ Van-Thanh-Cong Pham,¹ Quynh-Trang Pham,¹ Hao Nguyen Si Anh  ,² Phong Tran Nhu,³ and Hoang-Long Vo  ,²

¹Department of Neurosurgery, Bach Mai Hospital, Hanoi, Vietnam

²Institute for Preventive Medicine and Public Health, Hanoi Medical University, Hanoi, Vietnam

³Public Health Department, Nursing Faculty, Dai Nam University, Hanoi, Vietnam

Correspondence should be addressed to Hoang-Long Vo; vohoanglonghmu@gmail.com

Received 16 May 2019; Revised 29 July 2019; Accepted 8 August 2019; Published 18 September 2019

Academic Editor: Samuel T. Gontkovsky

Copyright © 2019 The-Hao Nguyen et al. This is an open access article distributed under the Creative Commons Attribution License, which permits unrestricted use, distribution, and reproduction in any medium, provided the original work is properly cited.

Background. The anterior inferior cerebellar artery (AICA) aneurysms are rare lesions whose treatment can be challenging. There are only a few previous reports of surgical treatment for such lesions. **Objectives.** We present a case of a basilar-AICA aneurysm undergoing surgery with the combined transpetrosal approach. **Case Description.** A 58-year-old female patient presented clinical signs including headache, diplopia, and right hemiparesis. The radiological imaging showed a basilar-AICA aneurysm measuring 25×19 mm. The patient was operated via left combined transpetrosal approach. The outcome was graded mRankin 1. Follow-up computerized tomographic angiography showed no aneurysmal residual and total preservation of basilar artery. **Discussions.** Surgical indication's purposes were aneurysmal elimination and reduction of mass effect. Combined transpetrosal approach: proximal segment control and enough space for clipping manipulation. **Clipping techniques:** Temporary clip for aneurysmal collapsing, “orienting clip”. **Conclusion.** Giant basilar-AICA aneurysm is very rare lesion. Combined transpetrosal approach is appropriate for surgical clipping. Good surgical outcome is achieved with complete elimination of aneurysm.

1. Introduction

The aneurysms located near the verterbrobasilar junction or the anterior inferior cerebellar artery (AICA) aneurysms are uncommon lesions, accounting for only about 1% of all intracerebral aneurysms. There are important structures in this region concerning middle and lower clivus such as the pontine and the cranial nerves. Surgical approach to this region is still a challenge for neurosurgeons. Samii (1992) named the clivus as “no man’s land” [1]. In 1948, Schwartz performed the first surgically treated case of AICA aneurysm clipping [2]. Until 2005, one of the biggest series of AICA aneurysm clipping was reported by Gonzalez with 34 cases. Subtemporal approach described by Drake (1978) was quite successful except for some cases with the vein of Labbé infarct. This approach requires the temporal lobe retraction, but it is still hard to control the lower part of basilar artery [3]. Kawase (1985)

reported two cases of AICA aneurysm clipping via anterior petrosectomy without any complications; however, he acknowledged that he had difficulty controlling the proximal artery [4]. In 1996, Kawase reported another series of 14 cases experiencing midbasilar artery aneurysms clipping with anterior petrosectomy, posterior petrosectomy, and far-lateral approach [5]. Lawton (1997) applied modified orbitozygomatic and far-lateral approaches to treat 28 patients with large and giant midbasilar artery aneurysms. Then this surgical treatment outcome was recorded to be 75% patients with good outcome and 11% of those were having permanent treatment-associated neurological deficits [6]. Nowadays, with modern microsurgical instruments and better anatomical understanding, it is easier for neurosurgeons to treat the lesions of this region. The combined transpetrosal approach for the tumoral lesions is quite common; however, it is still controversial for aneurysmal clipping (Figure 1). We present



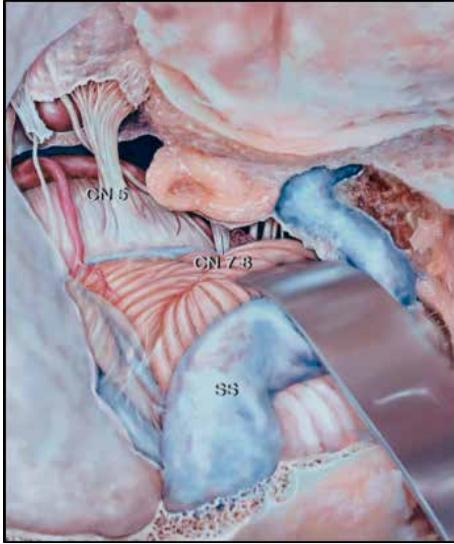

FIGURE 1: Combined transpetrosal approach schema.

a case of giant AICA aneurysm successfully clipped via combined transpetrosal approach, and evaluate the possibility, the advantages, and the inconveniences of this approach, along with sharing our experiences on used approach.

2. Case Presentation

2.1. Clinical and Imaging Features. A 58-year-old woman with medical history of hypertension presented with onset of headache, diplopia, and right sided weakness within 2 weeks. She was admitted to the Department of Neurosurgery (Bach Mai hospital) on 12 February 2018. Here, a cerebral computed tomography (CT) was performed, showing a hyperdense mass in the brainstem. CT angiography (CTA) revealed that a partially thrombosed aneurysm measuring 25×19 mm was located at the vertebrobasilar junction (AICA arises), causing mass effect on the pons (Figure 2). The radiologists found that endovascular treatment was a challenge for this aneurysm because of its wide neck and its compression on the brainstem. Our patient underwent the surgery on 28 February 2018 with combined transpetrosal approach.

2.2. Operation. The patient was in the supine position with the head turned right 80° and extended 30° (Figure 3). C-shaped incision was made from mastoid process to hairline on the left side (Figure 4). Temporal muscle was dissected to expose the temporobasal region as well as zygomatic root, and the lateral suboccipital region as well as the complete mastoid (Figures 5 and 6). The posterior petrosectomy was performed with high speed drill under the microscope to expose the atrium while preserving the semicircular canals, unroofing the sigmoid sinus, and a part of tranverse sinus until the presigmoid dura was exposed. A subtemporal craniotomy was performed for the exposure of Kawase triangle. The anterior part of the petrous bone was totally drilled until the posterior fossa dura and the inferior petrosal sinus were exposed. When the temporobasal dura was opened, the cerebrospinal fluid (CSF)

was drained for the brain relaxation. Through the Kawase triangle opening, the posterior fossa dura was incised with two cuts crossing the superior petrosal sinus at anterior one-third and the cerebellar tentorium to its border. Transverse and sigmoid sinuses were retracted posteriorly, then the presigmoid dura was opened close to the inferior border of the superior petrosal sinus. The arachnoid was opened to expose the vertebrobasilar junction, the aneurysms, and the middle part of the basilar artery. One temporary clip was put on the proximal basilar artery through the posterior petrosal opening. The aneurysm wall was torn during the first clip application. Finally, the aneurysm was clipped with two long Yasargil clips through Kawase triangle opening. Dura closure was performed with the free flap of the temporal fascia, the abdominal fat tissue, and the biological glue.

3. Results

The patient was extubated after 48 hours. Despite without motor deficit, CSF leak through the external auditory canal and facial paralysis (House-Brackmann Grade III) were observed. The management for the CSF leak was with lumbar drainage within 10 days. At three-month follow-up, the patient had full recovery of facial nerve palsy, and was able to walk normally. CTA showed that the aneurysm was totally occluded with no sign of basilar artery stenosis (Figures 7–11).

4. Discussion

4.1. Surgical Indication. In this endovascular era, surgical indication for the complex aneurysms becomes less and less. In 2004, the biggest series of operated AICA aneurysms were firstly reported by Gonzalez [7]. A Xialin' literature review (2016) through Pubmed reported 47 cases of anterior inferior cerebellar aneurysms (in 30 previous reports), in which 21 cases were treated surgically [8]. We did not find any other large series of AICA aneurysms operated in the literature. Most previous authors made case reports for only endovascular treatment of AICA aneurysms. For example, Kawase (1996) reported 14 cases of vertebrobasilar aneurysms, in which there were only 2 cases of AICA aneurysms [5]. In another publication, six cases of operated AICA aneurysms were reported by XinLi (2012) [9]. According to Gonzalez (2004), the endovascular coiling should be indicated for treating residual aneurysms after surgery, proximal aneurysms located anterior to the arteriovenous malformations, and high-grade patients with small aneurysms with an adequate dome-to-neck ratio. However, endovascular coiling has not been indicated for the large and giant aneurysms resulting in compression of the brainstem.

We did not choose the coiling treatment because of the mass effect on the brainstem. The radiologists performed the flow diversion for this case but they did not succeed. Finally, we decided the surgical clipping for giant AICA aneurysm using combined petrosectomy approach with two purposes: (i) eliminating the aneurysm, and (ii) relieving the mass effect on the brainstem.

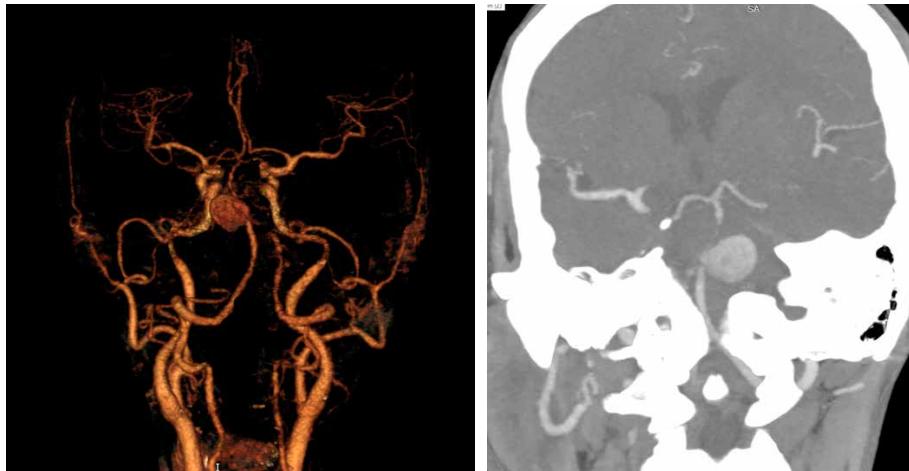

FIGURE 2: Pre-op CTA.



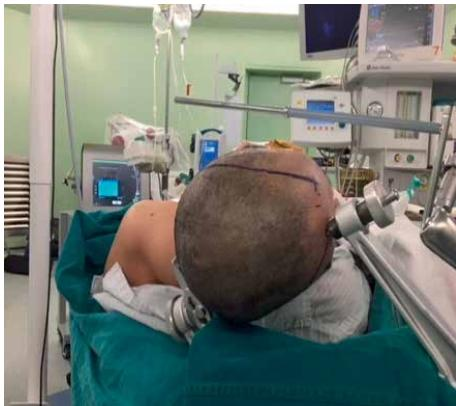

FIGURE 3: Head position.

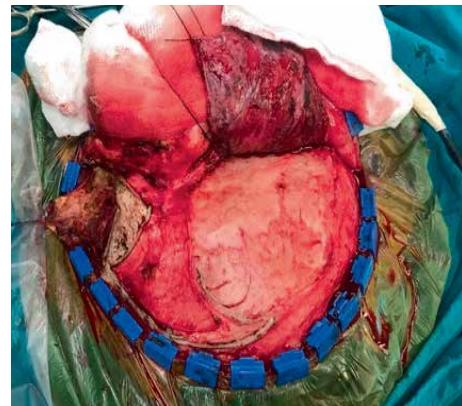

FIGURE 5: Temporal muscle dissection.



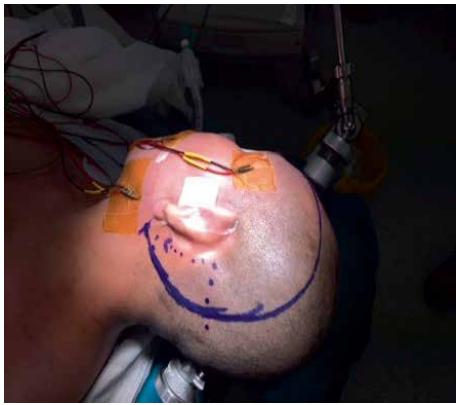

FIGURE 4: C-shaped incision.

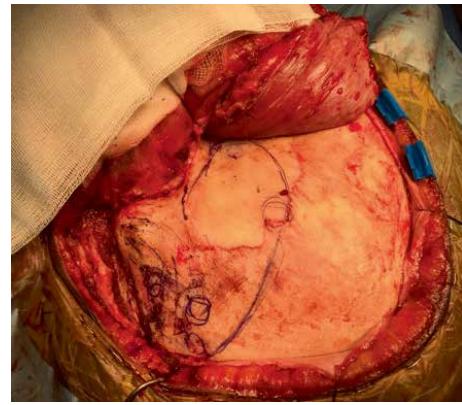

FIGURE 6: Mastoid drilling.

4.2. Combined Transpetrosal Approach. Gonzalez (2004) performed hypothermic cardiac standstill in 9 patients with large and giant aneurysms. This surgical technique softens the aneurysmal sac, therefore, proximal control is no longer necessary [7]. At our hospital, we did not have the possibility for the cardiac standstill, so the approach for our patient must be large enough for both clipping and proximal control. The anterior petrosectomy is enough to clip AICA aneurysm.

Inferior limit of anterior approach is internal auditory canal. AICA aneurysm surgery requires more space, especially for the proximal control. The posterior petrosectomy responded to this requirement.

In our case, the limitation of the combined transpetrosal approach was that its operating time was longer than others such as pterional, subtemporal, or pure Kawasé approach. It took us 5 hours 20 minutes for this approach, in which 3 hours

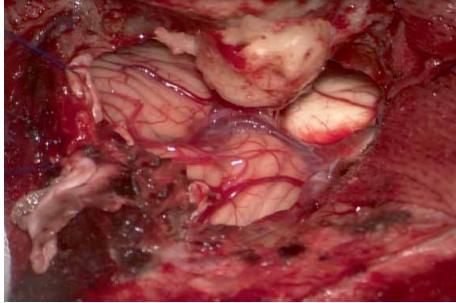

FIGURE 7: Dural opening.



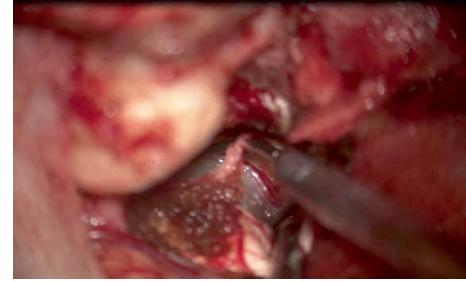

FIGURE 9: Applying clip.

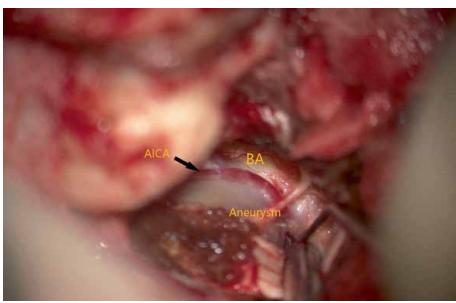

FIGURE 8: Aneurysm exposure.



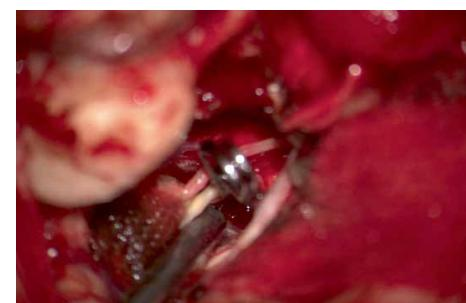

FIGURE 10: Clip applied.

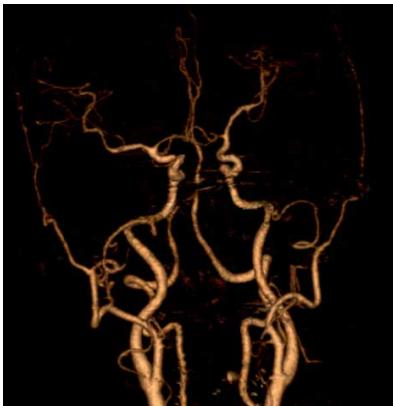

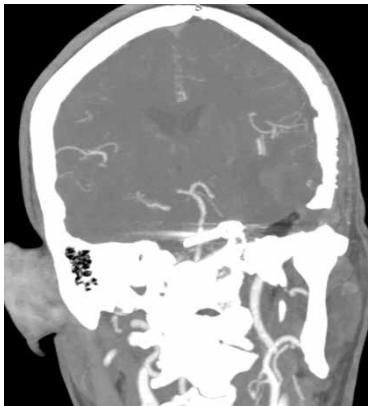

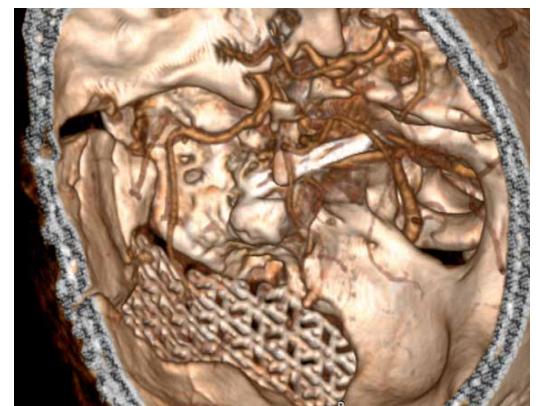

FIGURE 11: Post-op CTA.

15 minutes is for the posterior petrosectomy. This long time for the posterior petrosectomy was recorded because some steps such as unroofing of the sigmoid sinus or skeletonizing the semicircular canal must be taken meticulously. However, we have not found any comment about the operating time concerning skullbase approaches in the literature.

Kawase was the first surgeon who used anterior petrosectomy for midbasilar aneurysm clipping. However, he realized that it was difficult to control the proximal artery [4]. Later, anterior petrosectomy was used for the tumoral lesions. Inferior limit of anterior approach was internal auditory canal. Aneurysm clipping required more space, especially for the proximal control in the large and giant aneurysms. Posterior petrosectomy responded to this requirement.

4.3. Clipping Technique. Based on general techniques, we put temporary clips on 2 vertebral arteries through the posterior

petrosal opening in order to soften the giant aneurysm. The temporary clipping time was about 6 min. Calcification of aneurysmal wall, intraluminal thrombus can make this step challenging.

We had no difficulties in clipping this aneurysm because its projection was anterior-posterior and superior-inferior. Therefore, the clips could be put on the neck directly through the drilled Kawase triangle. However, because of the wide neck and thin wall, the aneurysm wall was torn during the first clip application. Fortunately, this first clip was put far from the real neck, hence, with the second clip, the laceration was completely closed. Lawton (2011) described the technique of “orientation”. He put the first long clip not too close to the aneurysmal neck, just to orientate the following clips [6, 8].

In this case, the anterior petrosectomy is sufficient enough for clip application. However, if the aneurysm is more complex or the projection is superiorly/anteriorly, maybe there will not

be enough space for the manipulation. An extended approach to zygomatic bone may be necessary to gain more space for the surgeon.

4.4. Surgical Results. Giant AICA aneurysm was totally occluded. The mRankin was 1 after 3 months. In the earlier reports, good surgical outcome for the basilar aneurysms was about 80%, but no study was big enough to evaluate the surgical outcome of midbasilar aneurysm [5, 6]. Mass effect disappeared after 3 months. This is also an advantage of clipping in comparison with endovascular treatments according to other authors' reports [8, 10].

5. Conclusion

Giant AICA aneurysm is a very rare lesion. Based on our experience in this case, we propose that combined transpetrosal approach is appropriate for surgical clipping. A good surgical outcome is achieved with the complete elimination of aneurysm.

Data Availability

The data used to support the findings of this study are available from the corresponding author upon request.

Ethical Approval

This is a case report. Hence it does not require a review from the ethics committee.

Consent

Written informed consent was obtained from the patient for publication of this case report and accompanying images.

Conflicts of Interest

The authors declare that they have no conflicts of interest.

Funding

There were no sources of funding.

Acknowledgments

All authors want to sincerely thank the patient and her families. All members working at Department of Neurosurgery (Bach Mai Hospital) during the treatment time are gratefully acknowledged.

References

- [1] M. Samii and E. Knosp, *Approaches to the Clivus: Approaches to No Man's Land*, Springer Science & Business Media, 1992.
- [2] H. G. Schwartz, "Arterial aneurysm of the posterior Fossa," *Journal of Neurosurgery*, vol. 5, no. 3, pp. 312–316, 1948.
- [3] C. Drake, "Treatment of Aneurysms of the Posterior Cranial Fossa," *Microsurgical Approach to Cerebro-Spinal Lesions*, Karger Publisherspp. 122–194, 1978.
- [4] T. Kawase, S. Toya, R. Shiobara, and T. Mine, "Transpetrosal approach for aneurysms of the lower basilar artery," *Journal of Neurosurgery*, vol. 63, no. 6, pp. 857–861, 1985.
- [5] T. Kawase, H. Bertalanffy, M. Otani, R. Shiobara, and S. Toya, "Surgical approaches for vertebro-basilar trunk aneurysms located in the midline," *Acta Neurochirurgica*, vol. 138, no. 4, pp. 402–410, 1996.
- [6] M. T. Lawton, C. P. Daspit, and R. F. Spetzler, "Technical aspects and recent trends in the management of large and giant midbasilar artery aneurysms," *Neurosurgery*, vol. 41, no. 3, pp. 513–521, 1997.
- [7] L. F. Gonzalez, M. J. Alexander, C. G. McDougall, and R. F. Spetzler, "Anteroinferior cerebellar artery aneurysms surgical approaches and outcomes—a review of 34 cases," *Neurosurgery*, vol. 55, no. 5, pp. 1025–1035, 2004.
- [8] X. Lv, H. Ge, H. He, C. Jiang, and Y. Li, "Anterior inferior cerebellar artery aneurysms segments and results of surgical and endovascular managements," *Interventional Neuroradiology*, vol. 22, no. 6, pp. 643–648, 2016.
- [9] X. Li, D. Zhang, and J. Zhao, "Anterior inferior cerebellar artery aneurysms: six cases and a review of the literature," *Neurosurgical Review*, vol. 35, no. 1, pp. 111–119, 2012.
- [10] L. F. Gonzalez, M. J. Alexander, C. G. McDougall, and R. F. Spetzler, "Anteroinferior cerebellar artery aneurysms: surgical approaches and outcomes—a review of 34 cases," *Neurosurgery*, vol. 55, no. 5, pp. 1025–1035, 2004.



**The Scientific
World Journal**



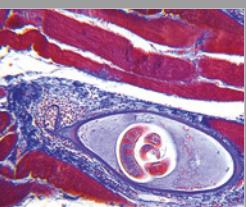

Gastroenterology
Research and Practice



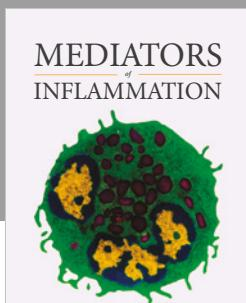

MEDIATORS
of
INFLAMMATION



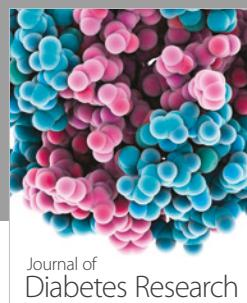

Journal of
Diabetes Research



Disease Markers



Journal of
Immunology Research



PPAR Research



Hindawi

Submit your manuscripts at
www.hindawi.com



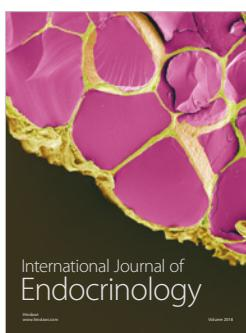

International Journal of
Endocrinology



BioMed
Research International



Journal of
Ophthalmology



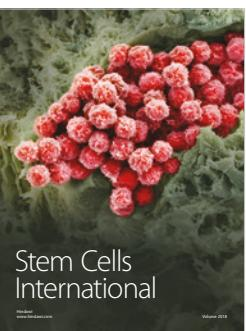

Stem Cells
International



eCAM
Evidence-Based
Complementary and
Alternative Medicine



Journal of
Obesity



Journal of
Oncology



Computational and
Mathematical Methods
in Medicine



Behavioural
Neurology



Parkinson's
Disease



AIDS
Research and Treatment



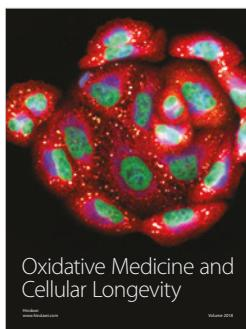

Oxidative Medicine and
Cellular Longevity