

Case Report

Intravitreal Brolucizumab for Choroidal Neovascularization Associated to Angioid Streaks

Somnath Chakraborty¹ and Jay Umed Sheth²

¹Retina Institute of Bengal, Siliguri, India

²Surya Eye Institute and Research Center, Mumbai, India

Correspondence should be addressed to Somnath Chakraborty; somnathboom@gmail.com

Received 27 February 2022; Accepted 2 July 2022; Published 14 July 2022

Academic Editor: Stephen G. Schwartz

Copyright © 2022 Somnath Chakraborty and Jay Umed Sheth. This is an open access article distributed under the Creative Commons Attribution License, which permits unrestricted use, distribution, and reproduction in any medium, provided the original work is properly cited.

A 44-year-old-female with angioid streak- (AS-) associated choroidal-neovascularization (CNV) was treated with one dose of intravitreal brolucizumab (IB). At one-month, the patient's visual acuity (VA) improved from 20/120 to 20/40 with a dry macula on spectral-domain optical-coherence tomography (SD-OCT). After observation, the VA improved further to 20/32 with absence of any fluid on the SD-OCT at three months. No ocular or systemic adverse events were noted. In conclusion, intravitreal brolucizumab (IB) is an efficacious and safe therapeutic option for the management of CNV secondary to AS. Further prospective studies with a larger sample size, varied therapeutic regimens, and longer follow-up period are needed to corroborate our findings.

1. Introduction

Angioid streaks (AS) are linear cracks or dehiscence in an unusually weak or calcified Bruch's membrane [1]. They can be caused by systemic diseases such as pseudoxanthoma elasticum (PXE), Ehlers–Danlos syndrome, Paget's disease, or sickle cell disease, although up to 50% of patients may have no obvious systemic association [1]. One of the most significant complications of AS is choroidal neovascularization (CNV), which has been recorded in 70–86% of eyes [1, 2]. Over time, 71% of these patients also develop CNV in the contralateral eye [1, 2]. Subfoveal and juxtafoveal CNV in AS have been treated with photodynamic therapy (PDT) with suboptimal visual outcomes in the long term [3, 4]. Similarly, equivocal results with considerable recurrences have been observed in extrafoveal CNV treated with thermal laser (TL) photocoagulation [5, 6].

According to recent research, the use of antivascular endothelial growth factor (anti-VEGF) therapy is efficacious in the management of CNV secondary to AS [7–12]. The use of ranibizumab, bevacizumab, and aflibercept, among the existing anti-VEGF medications, has been documented for treating AS-related CNV [7–12]. The most recently FDA-

approved treatment for neovascular age-related macular degeneration (nAMD) is the brolucizumab (Beovu[®]; Novartis, Basel, Switzerland) molecule [13]. It has been successfully used in the management of recalcitrant diabetic macular edema (DME) as an off-label medication [13].

We herein report a novel case of AS-associated CNV which was successfully treated with intravitreal brolucizumab (IB).

2. Case Report

A 44-year-old female presented with a reduction in vision and metamorphopsia in the left eye (OS) for 3 months. Her best-corrected visual acuity (BCVA) was 20/20 in the right eye (OD) and 20/120 in OS. Both eyes (OU) anterior segments were unremarkable with normal intraocular pressure (IOP) of 18 mmHg. Fundus examination of OD was normal while OS showed the presence of AS with subretinal hemorrhage (SRH). On spectral-domain optical coherence tomography (SD-OCT), there was the presence of subretinal hyperreflectivity, subretinal fluid (SRF), and a thickened Bruch's membrane. A diagnosis of CNV secondary to AS was made and the patient underwent treatment with

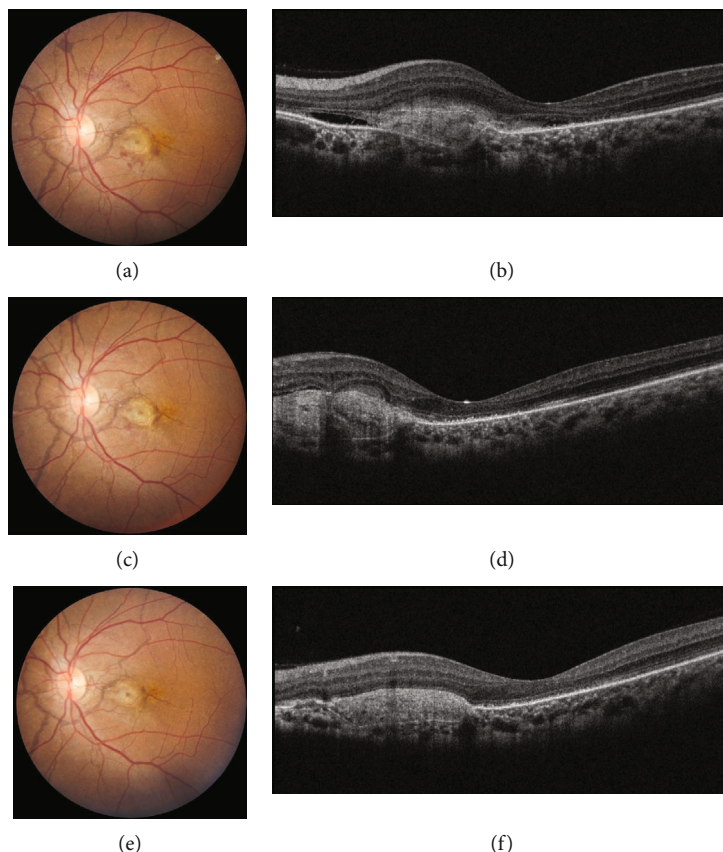

FIGURE 1: At baseline, the color fundus photograph (CFP) of the left eye (OS) showed the presence of angioid streaks (AS) with subretinal hemorrhage (SRH) suggestive of an underlying choroidal neovascularization (CNV) (a). Spectral-domain optical coherence tomography of the OS illustrated the presence of subretinal fluid (SRF) with subretinal hyperreflectivity and thickened Bruch's membrane (b). After undergoing intravitreal brolocizumab injection, the SRH reduced significantly at one month (c) and disappeared completely by three months (e) as noted on the CFP. The SD-OCT scans at months 1 (d) and 3 (f) demonstrated complete resolution of the fluid and a reduction in the subretinal hyperreflectivity.

intravitreal brolocizumab (IB) (6 mg/0.5 ml) following a discussion of all the therapeutic options. At one month, the patient's BCVA improved to 20/40 with a dry macula on SD-OCT. Trace SRH was present clinically, and the patient was observed. The trace SRH resolved completely by the end of three months with an improvement in BCVA to 20/32. The SD-OCT was dry at this stage too. There were no ocular or systemic adverse effects observed. Figure 1 depicts the changes in color fundus photograph (CFP) and SD-OCT in OU throughout the course of the treatment.

3. Discussion

In our case report, we describe a patient with AS who developed CNV which was successfully treated by brolocizumab injection. To date, although off-label, the use of brolocizumab for CNV management in AS has not been reported. In our case, we found no ocular or systemic adverse effects.

The AS is histologically characterized as cracks in the elastic lamina of the Bruch's membrane (BM) with accompanying calcification [1, 14]. The majority of AS are asymptomatic and need periodic fundus examination [1, 2]. AS can cause substantial vision impairment due to CNV development [2]. The risk factors for the development of CNV

include advancing age and the length, width, and location of the AS [2, 14, 15]. Wider and longer AS have been linked to an increased likelihood of CNV in several studies [2, 15]. Moreover, if the AS is situated within one optic disc diameter of the foveola, the probability of CNV formation is significantly increased [15, 16]. Various therapeutic modalities, including PDT and TL, have been explored in the past but are no longer employed due to poor outcomes [3–6, 17]. After VEGF inhibitors were established in the treatment of CNV secondary to nAMD, they provided an effective therapeutic option for other chorioretinal disorders such as AS [1, 2].

Cases with AS and associated CNV are infrequent, and hence, there have been very few studies evaluating the efficacy of intravitreal anti-VEGF therapy in its management. Teixeira et al. initially reported the use of intravitreal bevacizumab injection in a patient with subfoveal CNV and AS [18]. Subsequently, the use of the other anti-VEGF molecules, including ranibizumab and aflibercept, has been reported in the literature [7, 8, 11, 12]. A retrospective series of 35 eyes with CNV secondary to AS treated with ranibizumab was evaluated by Mimoun et al. [19]. At a mean follow-up of 24.1 months, the authors noted an improvement or stabilization of BCVA in 30 eyes (85.7%), absence of leakage

on fundus fluorescein angiography (FFA) in 23 eyes (65.7%), and reduction or stabilization of central macular thickness (CMT) in 18 eyes (51.5%) [19]. The Italian EYLEA-STRIE study was a multicentre, open-label, phase IIb study evaluating the safety and efficacy of intravitreal aflibercept therapy on a pro-re-nata basis in 23 eyes of 20 patients with CNV secondary to AS [11]. At 48 weeks, the authors observed an improvement in BCVA with visual stabilization within 15 letters in 81.8% of the eyes and a significant reduction in CMT [11]. According to Sekfali et al., switching to aflibercept injection was a good treatment choice for patients with CNV secondary to AS who had resistant or recurrent illness after at least 12 months of ranibizumab therapy [20]. The authors demonstrated an improvement in BCVA with a significant reduction in CMT, along with 71% of the eyes having no intraretinal (IRF)/SRF and 77% having no leakage on FFA among the 14 eyes [20]. However, the efficacy of brolucizumab injection in these cases, whether treatment-naïve or with recalcitrant/recurrent disease, has not been reported in the literature.

Brolucizumab is a single-chain humanized antibody fragment with a relatively small molecular size and a weight of only 26 kDa [13]. Brolucizumab's effective molar dose is 12-fold greater than aflibercept and 22-fold more than ranibizumab due to its low molecular weight, which is 1/1.8 of that of ranibizumab and 1/4 of that of aflibercept [13]. Smaller molecules, such as brolucizumab, have exhibited superior target-tissue penetration, resulting in longer durability, better efficacy, and reduced systemic exposure [21]. These molecular properties of brolucizumab can be advantageous in a condition such as AS which has thickened and calcified Bruch's membrane and an abnormal retinal pigment epithelium (RPE) [1, 14]. Theoretically, its smaller size and increased tissue penetration make it an ideal candidate to pass through this abnormal RPE-Bruch's membrane tissue complex and act on the CNV. With this backdrop, our patient received intravitreal brolucizumab (IB) and demonstrated promising visual and anatomical outcomes. Moreover, although intraocular inflammation (IOI) remains a concern with brolucizumab therapy, we did not note any ocular or systemic adverse event in our case up to three months [13].

In conclusion, this is the first reported case demonstrating the role of intravitreal brolucizumab injection in the management of CNV secondary to AS. Further prospective studies with a larger sample size and different therapeutic regimens are needed to validate our findings.

Conflicts of Interest

None of the authors has any conflicts of interest to disclose.

References

- [1] I. Chatziralli, G. Saitakis, E. Dimitriou et al., "Angioid streaks," *Retina*, vol. 39, no. 1, pp. 1–11, 2019.
- [2] I. Georgalas, D. Papaconstantinou, C. Koutsandrea et al., "Angioid streaks, clinical course, complications, and current therapeutic management," *Therapeutics and Clinical Risk Management*, vol. 5, no. 1, pp. 81–89, 2009.
- [3] A. C. Browning, A. K. Chung, F. Ghanchi et al., "Verteporfin photodynamic therapy of choroidal neovascularization in angioid streaks: one-year results of a prospective case series," *Ophthalmology*, vol. 112, no. 7, pp. 1227–1231.e1, 2005.
- [4] A. C. Browning, W. M. Amoaku, A. K. Chung et al., "Photodynamic therapy for angioid streaks," *Ophthalmology*, vol. 114, no. 8, pp. 1592–1592.e1, 2007.
- [5] J. I. Lim, N. M. Bressler, M. J. Marsh, and S. B. Bressler, "Laser treatment of choroidal neovascularization in patients with angioid streaks," *American Journal of Ophthalmology*, vol. 116, no. 4, pp. 414–423, 1993.
- [6] A. Pece, P. Avanza, L. Galli, and R. Brancato, "Laser photocoagulation of choroidal neovascularization in angioid streaks," *Retina*, vol. 17, no. 1, pp. 12–16, 1997.
- [7] I. D. Ladas, A. I. Kotsolis, D. S. Ladas et al., "Intravitreal ranibizumab treatment of macular choroidal neovascularization secondary to angioid streaks: one-year results of a prospective study," *Retina*, vol. 30, no. 8, pp. 1185–1189, 2010.
- [8] J. Tilleul, G. Mimoun, G. Querques et al., "Intravitreal ranibizumab for choroidal neovascularization in angioid streaks: four-year follow-up," *Retina*, vol. 36, no. 3, pp. 483–491, 2016.
- [9] C. Alagöz, N. Alagöz, A. Özkaya et al., "Intravitreal bevacizumab in the treatment of choroidal neovascular membrane due to angioid streaks," *Retina*, vol. 35, no. 10, pp. 2001–2010, 2015.
- [10] M. Sawa, F. Gomi, M. Tsujikawa, H. Sakaguchi, and Y. Tano, "Long-term results of intravitreal bevacizumab injection for choroidal neovascularization secondary to angioid streaks," *American Journal of Ophthalmology*, vol. 148, no. 4, pp. 584–590.e2, 2009.
- [11] M. B. Parodi, M. V. Cicinelli, A. Marchese et al., "Intravitreal aflibercept for management of choroidal neovascularization secondary to angioid streaks: the Italian EYLEA-STRIE study," *European Journal of Ophthalmology*, vol. 31, no. 3, pp. 1146–1153, 2021.
- [12] E. Esen, S. Sizmaz, and N. Demircan, "Intravitreal aflibercept for management of subfoveal choroidal neovascularization secondary to angioid streaks," *Indian Journal of Ophthalmology*, vol. 63, no. 7, pp. 616–618, 2015.
- [13] D. Chakraborty, J. U. Sheth, S. Boral, and T. K. Sinha, "Off-label intravitreal brolucizumab for recalcitrant diabetic macular edema: a real-world case series," *American Journal of Ophthalmology Case Reports*, vol. 24, article 101197, 2021.
- [14] J. S. Shilling and R. K. Blach, "Prognosis and therapy of angioid streaks," *Transactions of the Ophthalmological Societies of the United Kingdom*, vol. 95, no. 2, pp. 301–306, 1975.
- [15] A. M. Mansour, N. H. Ansari, J. A. Shields, W. H. Annesley Jr., C. M. Cronin, and E. L. Stock, "Evolution of angioid streaks," *Ophthalmologica*, vol. 207, no. 2, pp. 57–61, 1993.
- [16] A. M. Mansour, J. A. Shields, and W. H. Annesley Jr., "Macular degeneration in angioid streaks," *Ophthalmologica*, vol. 197, no. 1, pp. 36–41, 1988.
- [17] V. Govindhari and J. Chhablani, "To laser or not?," *Indian Journal of Ophthalmology*, vol. 66, no. 3, pp. 463–466, 2018.
- [18] A. Teixeira, N. Moraes, M. E. Farah, and P. P. Bonomo, "Choroidal neovascularization treated with intravitreal injection of bevacizumab (Avastin) in angioid streaks," *Acta Ophthalmologica Scandinavica*, vol. 84, no. 6, pp. 835–836, 2006.

- [19] G. Mimoun, J. Tilleul, A. Leys, G. Coscas, G. Soubrane, and E. H. Souied, "Intravitreal ranibizumab for choroidal neovascularization in angioid streaks," *American Journal of Ophthalmology*, vol. 150, no. 5, pp. 692–700.e1, 2010.
- [20] R. Sekfali, G. Mimoun, S. Y. Cohen et al., "Switching from ranibizumab to aflibercept in choroidal neovascularization secondary to angioid streaks," *European Journal of Ophthalmology*, vol. 30, no. 3, pp. 550–556, 2020.
- [21] Q. D. Nguyen, A. Das, D. V. Do et al., "Brolucizumab: evolution through preclinical and clinical studies and the implications for the management of neovascular age-related macular degeneration," *Ophthalmology*, vol. 127, no. 7, pp. 963–976, 2020.