Hindawi Publishing Corporation Case Reports in Surgery Volume 2015, Article ID 387037, 3 pages http://dx.doi.org/10.1155/2015/387037



Case Report

Surgical Extirpation of Apical Left Ventricular Thrombus in Takotsubo Cardiomyopathy

Tetsuya Niino and Satoshi Unosawa

Department of Cardiovascular Surgery, National Hospital Organization Disaster Medical Center, Japan

Correspondence should be addressed to Tetsuya Niino; tetsuyan77@gmail.com

Received 16 March 2015; Accepted 19 May 2015

Academic Editor: Christoph Schmitz

Copyright © 2015 T. Niino and S. Unosawa. This is an open access article distributed under the Creative Commons Attribution License, which permits unrestricted use, distribution, and reproduction in any medium, provided the original work is properly cited.

We report a patient with takotsubo cardiomyopathy who underwent surgical resection of apical left ventricular thrombus. A 59-year-old woman was transferred to our hospital in shock with hypothermia and diabetic ketoacidosis. The electrocardiogram showed ST segment elevation, while echocardiography revealed a reduced ejection fraction with apical and midventricular akinesis. Emergency coronary angiography showed normal coronary arteries, so takotsubo cardiomyopathy was diagnosed. Follow-up echocardiography revealed improvement of the ejection fraction. A mobile apical thrombus was also detected. Thrombectomy was performed via a left apical incision and postoperative recovery was uneventful.

1. Introduction

Takotsubo cardiomyopathy, which is also known as transient left ventricular apical ballooning syndrome, typically occurs in persons under severe emotional or physical stress. Takotsubo cardiomyopathy induced by diabetic ketoacidosis has also been reported [1].

The prognosis of takotsubo cardiomyopathy is generally favorable, with normalization of ventricular wall motion occurring after a number of weeks, but serious complications such as heart failure, mural thrombus, thromboembolism, ventricular tachycardia, and cardiac rupture have been reported [2, 3].

We present a case of takotsubo cardiomyopathy complicated by left ventricular apical thrombus, in which the thrombus was successfully removed via apical left ventriculotomy.

2. Case Report

A 59-year-old woman was admitted to our institution with unconsciousness. She had no relevant medical history. On admission, she had shock state and systolic blood pressure was 63 mmHg, with dehydration and prominent Kussmaul breathing. Her temperature was 30.9°C and her blood glucose was 1018 mg/dL. Blood gas analysis revealed severe

metabolic acidosis (pH: 6.89) and an increased base excess (-30.4 mmol/L). Electrocardiography showed significant ST segment elevation in leads II, III, aV_F, and V₃₋₆ (Figure 1).

The patient remained in shock despite treatment of her hypothermia and dehydration. Transthoracic echocardiography (TTE) demonstrated apical and midventricular akinesis of the left ventricle, with preservation of basal contraction. The ejection fraction (EF) was reduced to less than 25%. Cardiac enzymes were elevated, with creatine kinase being 1951 IU/L, creatine kinase-MB being 230 IU/L, and troponin I being 7.94 ng/mL. Coronary angiography was performed immediately. Because her coronary arteries were normal, takotsubo cardiomyopathy was diagnosed. The patient was treated with an intra-aortic balloon pump (IABP) for hemodynamic support and anticoagulation with heparin. On the 2nd day, she was weaned from the IABP. TTE showed improvement of the EF to 40–50% with no apical thrombus, so heparin was stopped on day 6. New-onset type 1 diabetes mellitus was also diagnosed and she started insulin therapy.

On day 13, TTE revealed normalization of left ventricular wall motion but also showed a mobile round thrombus at the apex of the ventricle (Figure 2). Anticoagulant therapy with warfarin was started, and we explained the risks and benefits of surgical treatment and anticoagulant therapy. The patient has agreed on surgical thrombectomy, which was indicated

2 Case Reports in Surgery

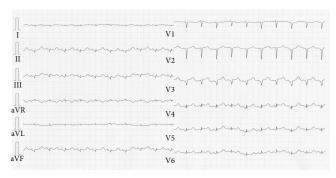

FIGURE 1: Electrocardiogram showed significant ST-elevation in leads II, III, aV $_{\rm F}$, and V $_{\rm 3-6}$.

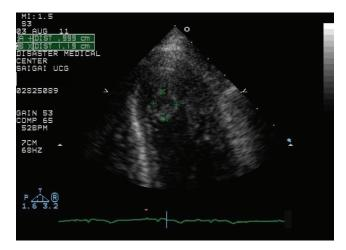

FIGURE 2: Echocardiogram showed a mobile mural thrombus in the apex of left ventricle.

because of the embolic potential in a patient recovering from takotsubo cardiomyopathy.

Median sternotomy was performed and cardiopul-monary bypass was established from the superior and inferior vena cava to the ascending aorta. After cross-clamping the ascending aorta, cold crystalloid cardioplegic solution was administered antegradely via the aortic root. An incision was made at the apex of the left ventricle parallel to the left anterior descending artery and the thrombus was extirpated. The thrombus was fragile and less than 1 cm in size. Then the ventriculotomy was closed with a buttressed mattress structure and a continuous suture. The aortic cross-clamping time, cardiopulmonary bypass time, and operating time were 29, 67, and 139 minutes, respectively. The present patient was weaned from cardiopulmonary bypass using low-dose dopamine (2 μ g/kg/min), but this was unnecessary at end of surgery.

Pathological examination of apical myocardial tissue revealed interstitial fibrosis and rupture of myocardial fibers, which were findings suggestive of myocarditis. Her postoperative course was uneventful and postoperative echocardiography revealed normal left ventricular function.

3. Discussion

The prognosis of patients with takotsubo cardiomyopathy is generally favorable, although death sometimes occurs due to complications such as heart failure, mural thrombus, thromboembolism, or cardiac rupture [2, 3].

De Gregorio et al. reported intracavitary thrombus in 2.5% of patients with takotsubo cardiomyopathy and embolic complications in 33.3% of those with left ventricular thrombosis, including stroke, renal infarction, and popliteal thrombosis [4]. Accordingly, anticoagulant therapy is recommended for patients with takotsubo cardiomyopathy, but thromboembolism has been reported in some patients despite anticoagulation with heparin or warfarin [5]. It has been reported that plasma catecholamine levels are markedly elevated in patients with takotsubo cardiomyopathy, suggesting the possibility of catecholamine-induced platelet activation and aggregation [6–8].

However, takotsubo cardiomyopathy complicated ventricular apical rupture due to transmural myocardial necrosis with hemorrhage has been reported. Therefore, whether anticoagulant therapy with warfarin should be routinely performed in these patients to prevent thrombosis remains controversial.

Surgery and anesthesia have been associated with takotsubo cardiomyopathy, and it has been suggested that excessive circulating levels of catecholamines due to surgical stress may induce this cardiomyopathy [9]. Dobutamine stress test has also possibility of induced takotsubo cardiomyopathy [10].

The thromboembolism occurred in 0 to 20% with left ventricular thrombus in takotsubo cardiomyopathy under anticoagulation therapy [11–13]. Management of left ventricular thrombus in patients with takotsubo cardiomyopathy is controversial; conservative therapy has the possibility to be effective and safe if the thrombi are smooth, conform to the cavity shape, and are relatively stable. But the risk of embolism is relatively high when the thrombus is located in the apical region and surgical thrombectomy needs to be considered, especially in patients with a mobile thrombus [14]. There have been previous reports about thrombectomy via apical left ventriculotomy or a transmitral approach, although the latter gives a poor view of the target [13, 15]. In our patient, apical ventriculotomy provided good access for thrombectomy.

In conclusion, we found that left apical ventriculotomy was useful to approach an apical thrombus, and surgical thrombectomy is an option for left apical thrombus in patients with takotsubo cardiomyopathy.

Conflict of Interests

The authors have no conflict of interests.

References

 S. Nanda, S. Longo, S. P. Bhatt, J. Pamula, S. G. Sharma, and T. H. Dale, "Stress cardiomyopathy—a unique presentation of diabetic ketoacidosis," *Annals of Clinical Biochemistry*, vol. 46, no. 3, pp. 257–260, 2009. [2] K. A. Bybee, T. Kara, A. Prasad et al., "Systematic review: transient left ventricular apical ballooning: a syndrome that mimics ST-segment elevation myocardial infarction," *Annals of Internal Medicine*, vol. 141, no. 11, pp. 858–865, 2004.

- [3] J. Sacha, J. Masełko, A. Wester, Z. Szudrowicz, and W. Pluta, "Left ventricular apical rupture caused by takotsubo cardiomyopathy—comprehensive pathological heart investigation," *Circulation Journal*, vol. 71, no. 6, pp. 982–985, 2007.
- [4] C. de Gregorio, P. Grimaldi, and C. Lentini, "Left ventricular thrombus formation and cardioembolic complications in patients with Takotsubo-like syndrome: a systematic review," *International Journal of Cardiology*, vol. 131, no. 1, pp. 18–24, 2008.
- [5] N. Nerella, A. Lodha, C. T. Tíu, P. A. Chandra, and M. Rose, "Thromboembolism in takotsubo syndrome: a case report," *International Journal of Cardiology*, vol. 124, no. 2, pp. e37–e38, 2008.
- [6] N. G. Ardlie, G. Glew, and C. J. Schwartz, "Influence of catecholamines on nucleotide-induced platelet aggregation," *Nature*, vol. 212, no. 5060, pp. 415–417, 1966.
- [7] I. J. Núñez-Gil, E. Bernardo, G. Feltes et al., "Platelet function in Takotsubo cardiomyopathy," *Journal of Thrombosis and Thrombolysis*, vol. 39, no. 4, pp. 452–458, 2015.
- [8] I. S. Wittstein, D. R. Thiemann, J. A. C. Lima et al., "Neurohumoral features of myocardial stunning due to sudden emotional stress," *The New England Journal of Medicine*, vol. 352, no. 6, pp. 539–548, 2005.
- [9] J. B. Jensen and J. F. Malouf, "Takotsubo cardiomyopathy following cholecystectomy: a poorly recognized cause of acute reversible left ventricular dysfunction," *International Journal of Cardiology*, vol. 106, no. 3, pp. 390–391, 2006.
- [10] R. Margey, P. Diamond, H. McCann, and D. Sugrue, "Dobutamine stress echo-induced apical ballooning (Takotsubo) syndrome," *European Journal of Echocardiography*, vol. 10, no. 3, pp. 395–399, 2009.
- [11] D. Haghi, T. Papavassiliu, F. Heggemann, J. J. Kaden, M. Borggrefe, and T. Suselbeck, "Incidence and clinical significance of left ventricular thrombus in tako-tsubo cardiomyopathy assessed with echocardiography," QJM, vol. 101, no. 5, pp. 381–386, 2008.
- [12] S. Kurisu, I. Inoue, T. Kawagoe et al., "Incidence and treatment of left ventricular apical thrombosis in Tako-tsubo cardiomyopathy," *International Journal of Cardiology*, vol. 146, no. 3, pp. e58–e60, 2011.
- [13] R. Suzuki, T. Kudo, H. Kurazumi et al., "Transapical extirpation of a left ventricular thrombus in takotsubo cardiomyopathy," *Journal of Cardiothoracic Surgery*, vol. 8, no. 1, article 135, 2013.
- [14] G. L. Early, M. Ballenger, H. Hannah III, and S. R. Roberts, "Simplified method of left ventricular thrombectomy," *Annals of Thoracic Surgery*, vol. 72, no. 3, pp. 953–954, 2001.
- [15] M. J. Seitz, M. K. McLeod, M. D. O'Keefe, and P. W. Seah, "A rare cause of Takotsubo cardiomyopathy related left ventricular apical thrombus requiring surgery," *Heart Lung and Circulation*, vol. 21, no. 4, pp. 245–246, 2012.

















Submit your manuscripts at http://www.hindawi.com























