

Case Report

Posttransplant Lymphoproliferative Disease Presenting as an Extracranial Mass

Reuben J. Arasaratnam and Alejandro Restrepo

Department of Medicine, Section of Infectious Diseases, Baylor College of Medicine, Houston, TX, USA

Correspondence should be addressed to Reuben J. Arasaratnam; reuben.arasaratnam@utsouthwestern.edu

Received 9 May 2017; Revised 7 August 2017; Accepted 30 August 2017; Published 11 October 2017

Academic Editor: Ryszard Grenda

Copyright © 2017 Reuben J. Arasaratnam and Alejandro Restrepo. This is an open access article distributed under the Creative Commons Attribution License, which permits unrestricted use, distribution, and reproduction in any medium, provided the original work is properly cited.

Posttransplant lymphoproliferative disease is a serious complication following stem cell and solid organ transplantation. Early recognition of the disease is important in facilitating timely therapy and improving long-term outcomes. We report a renal transplant recipient presenting with an extracranial frontoparietal soft tissue mass that was subsequently diagnosed as a B-cell lymphoma. The patient was treated successfully with immunosuppression reduction, anti-CD20 monoclonal antibody therapy, and cytotoxic chemotherapy. Our case highlights the importance of recognizing soft tissue masses in the head and neck as a potential clinical manifestation of PTLTD in solid organ transplant recipients.

1. Introduction

Posttransplant lymphoproliferative disease (PTLD) is a serious immunosuppressive-related complication of patients following solid organ or stem cell transplantation with a reported incidence between 1 and 25% [1–4] and mortality as high as 50% [5, 6]. Identifying patients with PTLD remains challenging not least because of the variety of initial clinical manifestations. These range from nonspecific presentations such as fever, weight loss, and night sweats to lymphoma-like masses in native organs and even overt sepsis [7, 8]. Soft tissue manifestations of PTLD at extracranial sites are rare and if not recognized in a timely manner can result in delay of diagnosis and treatment. In this case, we describe a patient presenting with a forehead mass nine months following renal transplantation that was subsequently diagnosed as a B-cell lymphoma (PTLD) and successfully treated.

2. Case Presentation

A 24-year-old man with end-stage renal disease secondary to hypertension underwent a cadaveric renal transplant (donor Epstein-Barr virus (EBV) IgG positive, recipient EBV IgG negative) with basiliximab induction and maintenance

immunosuppression consisting of tacrolimus, mycophenolate mofetil, and prednisone. Nine months after the transplant, he presented to the clinic complaining of a forehead mass that had been present for four weeks. He ascribed the development of this mass to mild head trauma sustained previously when he fell out of bed. He denied neurological or constitutional symptoms. His physical examination was notable for a golf-ball-sized mass in the left frontoparietal region that was firm in consistency, nonmobile, with no overlying skin abnormality. There were no neurological abnormalities, hepatosplenomegaly, or peripheral lymphadenopathy. Further imaging of the mass was ordered with an MRI of the brain which showed focal cranial bone marrow infiltration and a left frontoparietal $6 \times 2 \times 9$ cm dominant extracranial soft tissue lesion (Figure 1) with thickened enhanced dura below this site. A complete blood count, comprehensive metabolic panel, blood cultures, and urinalysis were unremarkable. A core biopsy of the mass revealed large atypical lymphocytes (Figure 2(a)) that stained positive for the B-cell marker CD20 (Figure 2(b)), with a high Ki-67 proliferative index and positive EBER staining (detecting for in situ EBV replication) (Figure 2(c)).

Cerebrospinal fluid studies were negative for malignant cells. Further staging imaging with a contrast-enhanced

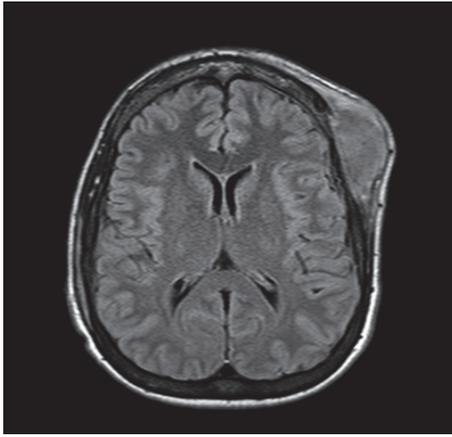

FIGURE 1: MRI of the brain displaying left frontoparietal dominant extracranial soft tissue lesion.

CT of the chest, abdomen, and pelvis showed necrotic retroperitoneal lymphadenopathy. A serum EBV viral load performed was elevated at 75,000 copies/ml. A final diagnosis of Epstein-Barr virus (EBV) positive B-cell lymphoma was made. Mycophenolate mofetil was stopped. The patient was considered to be at high risk for central nervous system disease and received a single dose of prophylactic intrathecal cytarabine. He underwent his first cycle of R-CHOP (rituximab, cyclophosphamide, doxorubicin, vincristine, and prednisone) as an inpatient and was monitored closely for treatment toxicities. Aside from a chemotherapy-related neutrophil nadir of 800 neutrophils/microliter which recovered quickly with growth factor support (granulocyte-colony stimulating factor), he suffered no adverse treatment-related events. By the end of his first cycle of R-CHOP, the forehead mass had decreased mildly in size and his serum EBV viral load had declined to 20,400 copies/ml. He went on to complete a further 6 cycles of R-CHOP (total of 7 cycles) and achieved remission 6 months later. Transplant immunosuppression was maintained with tacrolimus and prednisone both during and following his chemotherapy, and renal allograft function remained normal with no acute rejection events.

3. Discussion

The necessary use of long-term immunosuppression following solid organ transplantation (SOT) is associated with a number of infectious and noninfectious complications, including PTLD. PTLD represents a spectrum of clinical disorders due to lymphoid hyperproliferation (most often B-cell in origin), ranging from a benign hyperplasia to an aggressive malignant lymphoma [9]. In approximately 50% of cases [10, 11], Epstein-Barr virus plays an oncogenic role by inducing transformation and proliferation of B-lymphocytes, which continues unchecked when the EBV-specific cytotoxic T-cell response is impaired due to iatrogenic immunosuppression [12]. Consequently, solid organ transplant patients at the highest risk of PTLD include EBV-seronegative recipients

of an allograft from an EBV-seropositive donor and those receiving high-intensity immunosuppression including lymphocyte depleting therapies [13]. The clinical presentation of PTLD most frequently involves extranodal sites such as the gastrointestinal tract, lungs, central nervous system, and the transplanted allograft [14]. Skin and soft tissue presentations of PTLD have also been described. These include nodules, ulcerative lesions, and plaques that are characteristically localized to the extremities, trunk, and face [15]. To our knowledge, only two prior presentations of PTLD in adult SOT recipients, presenting as forehead soft tissue masses, have been described in the literature [16, 17]. Importantly, these extracranial lesions could potentially be mistaken for a benign or trauma-related mass resulting in diagnostic delay. Regardless of the clinical presentation, a definitive diagnosis of PTLD requires biopsy and comprehensive analysis of the tumor tissue including histopathology for functional architecture, immunophenotyping to characterize the predominant lymphocyte subset, and detection of EBV in the tissue using *in situ* hybridization with an EBV-encoded RNA probe (EBER-ISH) [18].

The mainstay of treatment for PTLD is the reduction of immunosuppression which has led to variable response rates of between 6 and 48% [19–21]. Not all patients can tolerate or respond to immunosuppression reduction and this approach increases the risk of allograft rejection which has been reported to be as high as 32–39% [19, 20]. If reduction of immunosuppression is unsuccessful, the most frequently employed therapeutic modalities are the use of rituximab (monoclonal anti-CD20 antibody) and combination chemotherapy with cyclophosphamide, doxorubicin, vincristine, and prednisone (CHOP) [22, 23]. Work by Trappe and colleagues, looking at the treatment of CD20-positive PTLD in solid organ transplant recipients, showed that high remission rates can be achieved by using sequential therapy with rituximab followed by chemotherapy with CHOP [24]. In this multicenter prospective trial, solid organ transplant recipients with CD20+ PTLD received 4 cycles of rituximab followed by 4 cycles of CHOP and achieved remission rates (complete or partial) of 90%, with treatment-related mortality of 11%. A further modification of this approach, using the initial response to rituximab therapy to guide further consolidation therapy with rituximab alone or rituximab with CHOP chemotherapy, was recently published by these same authors, showing that select patients can achieve sustained responses with single agent rituximab therapy, avoiding chemotherapy altogether and its associated toxicities [25].

The use of antiviral drug therapy for preventing or treating PTLD remains controversial. Lytic EBV replication can be inhibited *in vitro* by the guanine nucleoside analogs acyclovir and ganciclovir [26, 27]. However, these antiviral drugs require monophosphorylation by EBV thymidine kinase prior to being incorporated into viral DNA. The limited expression of EBV-encoded thymidine kinase in latently transformed B-cells renders these drugs of limited therapeutic value *in vivo* when PTLD is established [28]. Furthermore, a large recent systematic review showed no prophylactic benefit of these antiviral agents for the prevention of PTLD in high risk (EBV-naïve) pediatric and adult solid

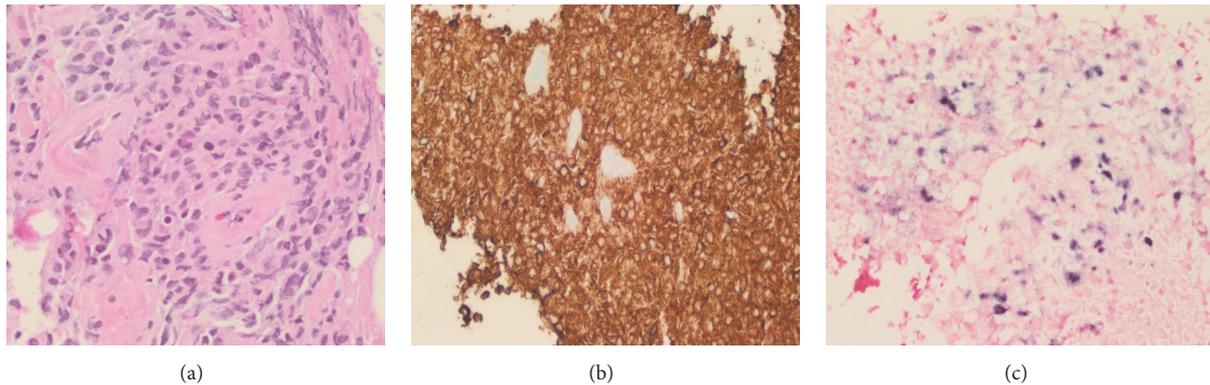

FIGURE 2: Biopsy of this lesion confirmed an EBV positive B-cell lymphoma. (a) Histology showed large atypical lymphocytes; hematoxylin and eosin (H&E) ($\times 40$ magnification). (b) Immunostaining revealed that these lymphocytes were CD20 positive. (c) In situ hybridization with EBV-encoded small RNA (EBER) was additionally positive ($\times 40$ magnification).

organ transplant recipients [29]. Cidofovir and foscarnet are broad-spectrum antiviral medications including activity against EBV. The mechanism of action of these drugs, directly inhibiting the viral DNA polymerase (without the need for prior phosphorylation), provides a strong rationale for their use in PTLD. However, to date, success of these antiviral drugs used either alone or in combination with intravenous immunoglobulin to treat PTLD in SOT recipients has been limited to case reports and small case series [30–32].

An alternative and promising therapy is the use of adoptive transfer of EBV-specific cytotoxic T-lymphocytes, which has been successful in a number of studies for the treatment and prevention of PTLD in allogeneic stem cell transplant recipients and to a lesser degree in solid organ transplant recipients [33–35]. Haque and colleagues conducted a phase II multicenter trial in which allogeneic EBV-specific cytotoxic T-lymphocytes (matched at 2 to 5 HLA alleles) were administered to 31 solid organ transplant and 2 stem cell transplant recipients with PTLD who had failed initial conventional therapy [36]. Following administration, there were no immediate infusion-related events or episodes of allograft rejection. Response rates of 64% and 52% were seen at 5 weeks and 6 months, respectively. Although these immunotherapies have characteristically been limited to the research setting, recent developments simplifying the manufacturing process [37] and establishing banks of virus-specific T-cells enabling an “off-the-shelf” use [38, 39] may serve to increase the availability of this therapy in the future to treat refractory viral infections (including PTLD) in transplant recipients.

As a strong association between EBV and PTLD exists, detection of the EBV genome (in the form of quantitative polymerase chain reaction of EBV DNA from peripheral blood) has been proposed as a potential screening strategy to guide therapeutic interventions to prevent the development of PTLD [40]. Lee et al. implemented a protocol in their center to evaluate the benefit of EBV viral load driven reduction of immunosuppression on the incidence of PTLD in 73 pediatric liver transplant recipients [41]. They prospectively

monitored EBV viral load in the posttransplant setting and used a threshold of 4000 copies/microgram DNA on two consecutive measurements to trigger a decrease in tacrolimus dosing (to a trough goal 4–6 ng/ml) and cessation of steroids. Using this protocol, they found a dramatic reduction in the incidence of PTLD from 16% (preintervention) to 2% (postintervention). Importantly, out of the 11 patients who underwent immunosuppression reduction, only one patient developed acute allograft rejection which was successfully managed with steroid pulsing and cessation of tacrolimus tapering and no requirement for retransplant. More recently, Choquet et al. designed a protocol whereby EBV viral load thresholds of 10^5 and 10^6 copies/ml were used to guide not only reduction of immunosuppression (stopping mycophenolate mofetil and reducing cyclosporin dose) but also administration of single-dose rituximab (375 mg/m^2) in 299 adult heart transplant recipients [42]. Following implementation of this protocol, they also found a significant decrease in the incidence of PTLD compared to a historical control group and no significant increase in the risk of allograft rejection. Other successful interventions based on EBV viral load monitoring that have been described include the combined use of antivirals and immunosuppression reduction [43] and the infusion of autologous EBV-specific cytotoxic T-lymphocytes [44]. Together, these studies allude to the potential benefit of using EBV viral load monitoring in the posttransplant setting to guide interventions to prevent the development of PTLD. However, before such practices can be widely adopted, further research is needed to identify the optimal approach to viral load monitoring (including assay, screening interval, and action threshold), the relative benefits and risks of different interventions, and overall cost-effectiveness of such an approach [18, 45].

In summary, PTLD is a rare but serious complication of solid organ transplantation. Awareness of the potential clinical manifestations of this disease is important in making an early diagnosis. Our case highlights the importance of considering PTLD in the differential diagnosis of a transplant recipient presenting with a soft tissue extracranial mass.

Conflicts of Interest

The authors declare that they have no conflicts of interest regarding the publication of this paper.

References

- [1] M. Nalesnik, R. Jaffe, J. Reyes et al., "Posttransplant lymphoproliferative disorders in small bowel allograft recipients," *Transplantation Proceedings*, vol. 32, no. 6, p. 1213, 2000.
- [2] G. Opelz and B. Döhler, "Lymphomas after solid organ transplantation: a collaborative transplant study report," *American Journal of Transplantation*, vol. 4, no. 2, pp. 222–230, 2004.
- [3] G. Opelz and R. Henderson, "Incidence of non-Hodgkin lymphoma in kidney and heart transplant recipients," *The Lancet*, vol. 342, no. 8886–8887, pp. 1514–1516, 1993.
- [4] C. Hartmann, M. Schuchmann, and T. Zimmermann, "Post-transplant lymphoproliferative disease in liver transplant patients," *Current Infectious Disease Reports*, vol. 13, no. 1, pp. 53–59, 2011.
- [5] I. M. Ghobrial, T. M. Habermann, M. J. Maurer et al., "Prognostic analysis for survival in adult solid organ transplant recipients with post-transplantation lymphoproliferative disorders," *Journal of Clinical Oncology*, vol. 23, no. 30, pp. 7574–7582, 2005.
- [6] G. Dotti, R. Fiocchi, T. Motta et al., "Lymphomas occurring late after solid-organ transplantation: influence of treatment on the clinical outcome," *Transplantation*, vol. 74, no. 8, pp. 1095–1102, 2002.
- [7] G. Gouya, G. Hartmann, P. Faè et al., "A case of fulminant post-transplant lymphoproliferative disorder and septicemia," *Clinical Transplantation*, vol. 20, no. 2, pp. 261–264, 2006.
- [8] M. L. Nijland, M. J. Kersten, S. T. Pals, F. J. Bemelman, and I. J. ten Berge, "Epstein-barr virus-positive posttransplant lymphoproliferative disease after solid organ transplantation," *Transplantation Direct*, vol. 2, no. 1, p. e48, 2016.
- [9] Z. Al-Mansour, B. P. Nelson, and A. M. Evens, "Post-transplant lymphoproliferative disease (PTLD): risk factors, diagnosis, and current treatment strategies," *Current Hematologic Malignancy Reports*, vol. 8, no. 3, pp. 173–183, 2013.
- [10] D. Dierickx, T. Tousseyn, X. Sagaert et al., "Single-center analysis of biopsy-confirmed posttransplant lymphoproliferative disorder: incidence, clinicopathological characteristics and prognostic factors," *Leukemia and Lymphoma*, vol. 54, no. 11, pp. 2433–2440, 2013.
- [11] A. M. Evens, K. A. David, I. Helenowski et al., "Multicenter analysis of 80 solid organ transplantation recipients with post-transplantation lymphoproliferative disease: outcomes and prognostic factors in the modern era," *Journal of Clinical Oncology*, vol. 28, no. 6, pp. 1038–1046, 2010.
- [12] H. E. Heslop, "How I treat EBV lymphoproliferation," *Blood*, vol. 114, no. 19, pp. 4002–4008, 2009.
- [13] R. San-Juan, P. Comoli, S. Caillard, B. Moulin, H. H. Hirsch, and P. Meylan, "Epstein-Barr virus-related post-transplant lymphoproliferative disorder in solid organ transplant recipients," *Clinical Microbiology and Infection*, vol. 20, supplement 7, pp. 109–118, 2014.
- [14] C. V. Paya, J. J. Fung, M. A. Nalesnik et al., "Epstein-barr virus-induced posttransplant lymphoproliferative disorders," *Transplantation*, vol. 68, no. 10, pp. 1517–1525, 1999.
- [15] D. P. Beynet, S. A. Wee, S. S. Horwitz et al., "Clinical and pathological features of posttransplantation lymphoproliferative disorders presenting with skin involvement in 4 patients," *Archives of Dermatology*, vol. 140, no. 9, pp. 1140–1146, 2004.
- [16] M. M. Hanasono, B. M. Parrett, and A. S. Breitbart, "Posttransplant lymphoproliferative disorder presenting as a cutaneous forehead mass," *Otolaryngology - Head and Neck Surgery*, vol. 130, no. 3, pp. 372–374, 2004.
- [17] N. Basic-Jukic, P. Kes, L. Bubic-Filipi, and M. Coric, "An unusual case of forehead post-transplant lymphoproliferative disease," *Kidney International*, vol. 73, no. 1, p. 136, 2008.
- [18] U. D. Allen, J. K. Preiksaitis, and Practice ASTIDCo, "Epstein-Barr virus and posttransplant lymphoproliferative disorder in solid organ transplantation," *American Society of Transplant Surgeons*, vol. 13, supplement 4, pp. 107–120, 2013.
- [19] R. Reshef, S. Vardhanabhuti, M. R. Luskin et al., "Reduction of immunosuppression as initial therapy for posttransplantation lymphoproliferative disorder," *American Journal of Transplantation*, vol. 11, no. 2, pp. 336–347, 2011.
- [20] L. J. Swinnen, M. Leblanc, T. M. Grogan et al., "Prospective study of sequential reduction in immunosuppression, interferon alpha-2B, and chemotherapy for posttransplantation lymphoproliferative disorder," *Transplantation*, vol. 86, no. 2, pp. 215–222, 2008.
- [21] J. S. Knight, A. Tsodikov, D. M. Cibrik, C. W. Ross, M. S. Kaminski, and D. W. Blayney, "Lymphoma after solid organ transplantation: risk, response to therapy, and survival at a transplantation center," *Journal of Clinical Oncology*, vol. 27, no. 20, pp. 3354–3362, 2009.
- [22] H. Zimmermann and R. U. Trappe, "Therapeutic options in post-transplant lymphoproliferative disorders," *Therapeutic Advances in Hematology*, vol. 2, no. 6, pp. 393–407, 2011.
- [23] H. Zimmermann and R. U. Trappe, "EBV and posttransplantation lymphoproliferative disease: what to do?" *Hematology*, vol. 2013, no. 1, pp. 95–102, 2013.
- [24] R. Trappe, S. Oertel, V. Leblond et al., "Sequential treatment with rituximab followed by CHOP chemotherapy in adult B-cell post-transplant lymphoproliferative disorder (PTLD): the prospective international multicentre phase 2 PTLD-1 trial," *The Lancet Oncology*, vol. 13, no. 2, pp. 196–206, 2012.
- [25] R. U. Trappe, D. Dierickx, H. Zimmermann et al., "Response to rituximab induction is a predictive marker in B-cell post-transplant lymphoproliferative disorder and allows successful stratification into rituximab or r-chop consolidation in an international, prospective, multicenter Phase II trial," *Journal of Clinical Oncology*, vol. 35, no. 5, pp. 536–543, 2017.
- [26] B. M. Colby, J. E. Shaw, G. B. Elion, and J. S. Pagano, "Effect of acyclovir [9-(2-hydroxyethoxymethyl)guanine] on Epstein-Barr virus DNA replication," *Journal of Virology*, vol. 34, no. 2, pp. 560–568, 1980.
- [27] C. S. Crumpacker, "Drug therapy: ganciclovir," *New England Journal of Medicine*, vol. 335, no. 10, pp. 721–729, 1996.
- [28] J. A. Kanakry and R. F. Ambinder, "EBV-related lymphomas: new approaches to treatment," *Current Treatment Options in Oncology*, vol. 14, no. 2, pp. 224–236, 2013.
- [29] M. A. AlDabbagh, M. R. Gitman, D. Kumar, A. Humar, C. Rotstein, and S. Husain, "The role of antiviral prophylaxis for the prevention of Epstein-Barr virus-associated posttransplant lymphoproliferative disease in solid organ transplant recipients: a systematic review," *American Journal of Transplantation*, vol. 17, no. 3, pp. 770–781, 2017.

- [30] K. Afshar, A. P. Rao, V. Patel, K. Forrester, and S. Ganesh, "Use of foscarnet therapy for ebv infection following control of pttld with enhancement of cellular immunity in a lung-transplant recipient," *Journal of Transplantation*, vol. 2011, Article ID 919651, 4 pages, 2011.
- [31] S. H. Oertel, I. Anagnostopoulos, M. W. Hummel, S. Jonas, and H. B. Riess, "Identification of early antigen BZLF1/ZEBRA protein of Epstein-Barr virus can predict the effectiveness of antiviral treatment in patients with post-transplant lymphoproliferative disease," *British Journal of Haematology*, vol. 118, no. 4, pp. 1120–1123, 2002.
- [32] R. Trappe, H. Riess, I. Anagnostopoulos et al., "Efficiency of antiviral therapy plus IVIG in a case of primary EBV infection associated PTLD refractory to rituximab, chemotherapy, and antiviral therapy alone," *Annals of Hematology*, vol. 88, no. 2, pp. 167–172, 2009.
- [33] A. Papadopoulou, U. Gerdemann, U. L. Katari et al., "Activity of broad-spectrum T cells as treatment for AdV, EBV, CMV, BKV, and HHV6 infections after HSCT," *Science Translational Medicine*, vol. 6, no. 242, Article ID 242ra83, 2014.
- [34] A. M. Leen, C. M. Bollard, A. M. Mendizabal et al., "Multicenter study of banked third-party virus-specific T cells to treat severe viral infections after hematopoietic stem cell transplantation," *Blood*, vol. 121, no. 26, pp. 5113–5123, 2013.
- [35] C. M. Bollard, C. M. Rooney, and H. E. Heslop, "T-cell therapy in the treatment of post-transplant lymphoproliferative disease," *Nature Reviews Clinical Oncology*, vol. 9, no. 9, pp. 510–519, 2012.
- [36] T. Haque, G. M. Wilkie, M. M. Jones et al., "Allogeneic cytotoxic T-cell therapy for EBV-positive posttransplantation lymphoproliferative disease: results of a phase 2 multicenter clinical trial," *Blood*, vol. 110, no. 4, pp. 1123–1131, 2007.
- [37] U. Gerdemann, U. L. Katari, A. Papadopoulou et al., "Safety and clinical efficacy of rapidly-generated trivirus-directed T cells as treatment for adenovirus, EBV, and CMV infections after allogeneic hematopoietic stem cell transplant," *Molecular Therapy*, vol. 21, no. 11, pp. 2113–2121, 2013.
- [38] M. A. Vickers, G. M. Wilkie, N. Robinson et al., "Establishment and operation of a good manufacturing practice-compliant allogeneic Epstein-Barr virus (EBV)-specific cytotoxic cell bank for the treatment of EBV-associated lymphoproliferative disease," *British Journal of Haematology*, vol. 167, no. 3, pp. 402–410, 2014.
- [39] R. J. O'Reilly, S. Prockop, A. N. Hasan, G. Koehne, and E. Doubrovina, "Virus-specific T-cell banks for 'off the shelf' adoptive therapy of refractory infections," *Bone Marrow Transplantation*, vol. 51, no. 9, pp. 1163–1172, 2016.
- [40] V. R. Dharnidharka, "Peripheral Blood Epstein-Barr Viral Nucleic Acid Surveillance as a Marker for Posttransplant Cancer Risk," *American Journal of Transplantation*, vol. 17, no. 3, pp. 611–616, 2017.
- [41] T. C. Lee, B. Savoldo, C. M. Rooney et al., "Quantitative EBV viral loads and immunosuppression alterations can decrease PTLD incidence in pediatric liver transplant recipients," *American Journal of Transplantation*, vol. 5, no. 9, pp. 2222–2228, 2005.
- [42] S. Choquet, S. Varnous, C. Deback, J. L. Golmard, and V. Leblond, "Adapted treatment of epstein-barr virus infection to prevent posttransplant lymphoproliferative disorder after heart transplantation," *American Journal of Transplantation*, vol. 14, no. 4, pp. 857–866, 2014.
- [43] N. A. Bakker, E. A. M. Verschuuren, M. E. Erasmus et al., "Epstein-Barr virus-DNA load monitoring late after lung transplantation: a surrogate marker of the degree of immunosuppression and a safe guide to reduce immunosuppression," *Transplantation*, vol. 83, no. 4, pp. 433–438, 2007.
- [44] B. Savoldo, J. A. Goss, M. M. Hammer et al., "Treatment of solid organ transplant recipients with autologous Epstein Barr virus-specific cytotoxic T lymphocytes (CTLs)," *Blood*, vol. 108, no. 9, pp. 2942–2949, 2006.
- [45] J. K. Preiksaitis, X. L. Pang, J. D. Fox, J. M. Fenton, A. M. Caliendo, and G. G. Miller, "Interlaboratory comparison of Epstein-Barr virus viral load assays," *American Journal of Transplantation*, vol. 9, no. 2, pp. 269–279, 2009.



Hindawi
Submit your manuscripts at
<https://www.hindawi.com>

