

Review Article

Markers of Oral Lichen Planus Malignant Transformation

Mircea Tampa^{1,2}, **Constantin Caruntu**^{3,4}, **Madalina Mitran**^{1,2}, **Cristina Mitran**^{1,2},
Isabela Sarbu², **Laura-Cristina Rusu**⁵, **Clara Matei**², **Carolina Constantin**^{6,7},
Monica Neagu^{6,7,8} and **Simona-Roxana Georgescu**^{1,2}

¹“Victor Babeș” Clinical Hospital for Infectious Diseases, 281 Mihai Bravu, 030303 Bucharest, Romania

²“Carol Davila” University of Medicine and Pharmacy, 37 Dionisie Lupu, 020021 Bucharest, Romania

³Department of Physiology, “Carol Davila” University of Medicine and Pharmacy, 8 Eroii Sanitari, 050474 Bucharest, Romania

⁴Department of Dermatology, “Prof. N. Paulescu” National Institute of Diabetes, Nutrition and Metabolic Diseases, 22-24 Gr. Manolescu, 011233 Bucharest, Romania

⁵Oral Pathology Department, Faculty of Dentistry, “Victor Babeș” University of Medicine and Pharmacy, 2 Eftimie Murgu, 300041 Timisoara, Romania

⁶Immunology Department, “Victor Babeș” National Institute of Pathology, 99-101 Spl. Independentei, 050096 Bucharest, Romania

⁷Colentina Clinical Hospital, 19-21 Ștefan cel Mare Blv., 020125 Bucharest, Romania

⁸Faculty of Biology, University of Bucharest, 91-95 Spl. Independentei, 76201 Bucharest, Romania

Correspondence should be addressed to Constantin Caruntu; costin.caruntu@gmail.com

Received 25 September 2017; Accepted 15 January 2018; Published 26 February 2018

Academic Editor: Felix Peter Koch

Copyright © 2018 Mircea Tampa et al. This is an open access article distributed under the Creative Commons Attribution License, which permits unrestricted use, distribution, and reproduction in any medium, provided the original work is properly cited.

Oral lichen planus (OLP) is a chronic inflammatory disease of unknown etiology with significant impact on patients' quality of life. Malignant transformation into oral squamous cell carcinoma (OSCC) is considered as one of the most serious complications of the disease; nevertheless, controversy still persists. Various factors seem to be involved in the progression of malignant transformation; however, the mechanism of this process is not fully understood yet. Molecular alterations detected in OLP samples might represent useful biomarkers for predicting and monitoring the malignant progression. In this review, we discuss various studies which highlight different molecules as ominous predictors of OLP malignant transformation.

1. Introduction

Oral lichen planus (OLP) is a chronic inflammatory T cell-mediated disease, clinically manifested as white, lacy plaques, located mainly on the buccal mucosa and tongue [1, 2]. Several clinical entities of OLP—namely, reticular, atrophic, plaque-like, erosive, and bullous—have been described. Histopathologically, OLP is characterized by the presence of a band-like lymphocytic infiltrate at the interface between the epithelium and connective tissue and by the destruction of the basal layer [1].

According to the World Health Organization, OLP is categorized into the group of potentially malignant disorders [3, 4], while its most severe complication is the progression into oral squamous cell carcinoma (OSCC).

OSCC accounts for 90% of malignant tumors of the head and neck region. It is most commonly diagnosed in 60–70-year-old individuals. It is a multifactorial disease; tumor development is based on both genetic and environmental factors [5, 6]. Various risk factors have been suggested, but controversy still persists. Thus, the main factors proposed to be involved in OSCC pathogenesis include smoking, immunosuppressive agents, chronic inflammation, certain viruses, accumulation of genetic mutations, and a diet low in fresh vegetables and fruits [3, 7–10]. The chosen therapeutic approach for OSCC depends on the stage of the disease and the nonsurgical methods represent an increasingly studied field [11–14].

The first case of malignant transformation of OLP was reported in 1910 [15]. Landini et al. analyzed the studies

related to the malignant transformation of OLP during 1924–2012. The reported rate of OLP malignant transformation varied between 0 and 10% [16]. A recent meta-analysis reported that 1.1% of OLP lesions progress into OSCC with a higher incidence in smokers, alcohol users, and in those infected with hepatitis C virus [17]. It seems that erosive OLP is the type that has the highest frequency to progress into OSCC [18, 19]. Most commonly, malignant transformation occurs in lesions that are localized on the tongue [20]. Muñoz et al. have found that, on the average, it takes 5.5 years for OLP lesions to transform into an established OSCC; moreover, the study has revealed that patients with OSCC developed on a preexisting OLP lesions show a higher rate of tumor recurrence when compared to those with primary OSCC [21].

Current research shows that the malignant process is based on increased proliferation of the basal-layer cells under the influence of mediators released from the inflammatory infiltrate that activate different pathways and can lead to tumor development [22]. Recently, a significant amount of studies aimed at identifying robust biomarkers that can predict the malignant potential of OLP lesions; hence, in this review, we present the latest studies focused on this issue.

2. Method

We performed a nonsystematic review using Pubmed and Google Scholar databases. We selected articles written in English based on relevance and our experience in the presented topic; we did not use conventional inclusion and exclusion criteria.

3. Results and Discussions

We identified a great number of markers of oral lichen planus malignant transformation and classified them into the following categories: apoptosis-related biomarkers, cell cycle regulators, tissue remodeling factors, inflammation-related factors, galectins, and intercellular adhesion proteins.

3.1. Apoptosis-Related Biomarkers. Alterations of apoptosis pathways proved to be involved in general in the onset of malignant processes [23, 24]. Two main pathways of apoptosis have been described, namely, the intrinsic (mitochondrial) and extrinsic (death receptor) pathways (Figure 1) [25]. Certain stimuli, such as hypoxia or free radicals, trigger the initiation of the intrinsic pathway inducing an increased permeability of mitochondrial pores, followed by the release of proapoptotic molecules, such as cytochrome *c* and apoptosis-inducing factor (AIF), from mitochondria into the cell cytoplasm. Cytochrome *c* activates procaspase 9, resulting in formation of the apoptosome [26]. This pathway is modulated by B-cell lymphoma protein 2 (BCL-2) family and proteins including proapoptotic proteins (BCL-2-associated X protein (BAX), BCL-2 antagonist killer 1 (BAK), BCL-2 antagonist of cell death (BAD), BH3 interacting-domain death agonist (BID), etc.) and antiapoptotic proteins (BCL-2, BCL-2-related protein (BCL-XL),

BCL-2-like 2 protein (BCL-W), myeloid cell leukemia-1 (MCL-1), etc.) [25].

The extrinsic pathway implies the binding of transmembrane receptors (called death receptors), primarily tumor necrosis factor (TNF) receptors and FasR, to their corresponding ligands—TNF- α and FasL, respectively [26]. After the connection of ligand to the receptor, the TNF receptor-associated death domain (TRADD) and Fas-associated death domain (FADD) are recruited. The formed complexes associate with procaspase 8, resulting in the formation of death-inducing signaling complex (DISC) and subsequently activation of caspase 8 [27–29]. The end point of both intrinsic and extrinsic pathways is the activation of caspases, leading to cellular destruction [26] (Figure 1).

An increasing number of studies aiming to emphasize the malignant potential of OLP have focused on the evaluation of apoptosis and identification of useful biomarkers [30, 31].

Apoptosis regulation of basal keratinocytes seems to be a key process in the pathogenesis of OLP. Apoptosis can be induced through various mechanisms which activate caspase pathways leading to keratinocyte death. CD8+ cytotoxic T lymphocytes bear a central role in apoptosis promotion (e.g., through secretion of TNF- α and release of granzymes). Moreover, it has been shown that a decreased number of apoptotic inflammatory cells in OLP lesions contribute to progression into OSCC [32–34].

Kaur et al. analyzed the apoptotic cells in the saliva of patients with precancerous lesions (OLP, leukoplakia, and oral submucosal fibrosis) and OSCC and found a significantly lower number of salivary apoptotic cells in OSCC compared to that in precancerous lesions [35].

The main proapoptotic molecules are p53, caspase 3, and BAX. Caspase 3 is considered an early marker of apoptosis [36, 37]. In the study by Calenic et al., expression of caspase 3 was lower in OLP than that in the control group, while BAX expression was higher in OLP than that in controls. P53 expression was increased in the OLP group compared to that in controls and BCL-2 expression showed no differences between the two groups. These results may lead to the conclusion that in OLP, an antiapoptotic mechanism is initiated and OLP is resistant to p53-mediated caspase-3-dependent apoptosis [37].

3.1.1. p53. p53 is the major tumor suppressor gene located on chromosome 17 encoding one of the main proteins, p53 [38], involved in the prevention of carcinogenesis. This protein is involved in DNA repair and destruction of defective cells through the induction of apoptosis. Thus, processes such as cell cycle arrest, apoptosis, and senescence are governed by the activation of p53 [39].

Under normal conditions, p53 level is low as a result of rapid proteolysis: p53 is inactivated by mouse double minute 2 homolog (MDM2), which enhances the degradation of p53 by proteasomes. In p53-induced apoptosis, mRNA increases for BID [40]; p53 also induces p53 upregulated modulator of apoptosis (PUMA) and NOXA expression, followed by the release of BAX and BAK from their complexes with antiapoptotic proteins and consequently mitochondrial outer membrane channel formation (Figure 2) [41–44]. Moreover,

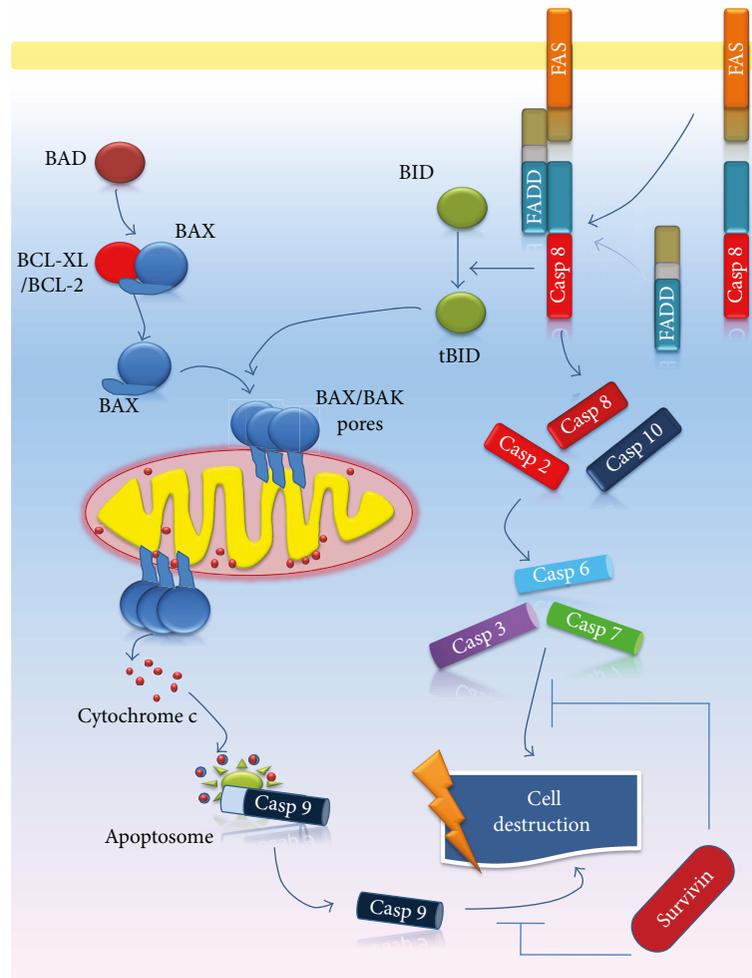

FIGURE 1: Schematic illustration of apoptosis. Intracellular apoptotic signaling pathways are represented by the intrinsic (mitochondrial) pathway—the activation of BAX and BAK proapoptotic proteins, release of cytochrome c from mitochondria, formation of the apoptosome, and caspase 9 activation—and the extrinsic (death receptor) pathway—FasR/FasL interaction, association of FADD to the complex, followed by DISC formation, and caspase 8 activation. The end point of both intrinsic and extrinsic pathways is cell destruction.

p53 releases BAK from the complex that the latter forms with MCL-1; therefore, BAK protein becomes available for mitochondrial pore formation [45]. Another mechanism by which p53 protein contributes to the initiation and progress of apoptosis is the increase in transcription of p53-regulated apoptosis-inducing factor-1 (p53AIF-1) protein; p53AIF-1 is a protein found in mitochondria, and its action involves the dissipation of the mitochondrial transmembrane potential, an important event of the intrinsic apoptotic pathway followed by the cytosolic release of the cytochrome c and other mitochondrial proapoptotic proteins [43].

Valente et al. evaluated p53 expression in 28 patients diagnosed with OLP. Of those, 15 did not show any degree of dysplasia, 7 presented concurrently OLP and OSCC, and 6 progressed to OSCC. An enhanced expression of p53 protein was observed in patients with OLP and OSCC and in those who progressed to OSCC, as compared to those with OLP without dysplastic lesions. They raised the hypothesis that mutations in the *p53* gene might be involved in malignant transformation and suggested that p53 overexpression

might be an indicator of malignant transformation [46]. A recent study also revealed a higher expression of p53 in the saliva of patients with OSCC than in those with OLP [47]. Crosthwaite et al. suggested that benign lesions that are positive for p53 should be carefully monitored [48]. In addition, in the study by Tanda et al., in 20% of OLP cases, the suprabasal layer localization of p53 was observed [49]. Studies have shown that the suprabasal expression of p53 is associated with an increased risk of malignant transformation, such as the study of Cruz et al. that revealed that 86% of premalignant lesions expressing p53 in the suprabasal layers have evolved into carcinomas [50].

p63 and p73 belong to the p53 family, having roles in embryogenesis and cell differentiation. p63 and p73 exhibit functions similar to p53, being involved in the removal of damaged cells and induction of apoptosis. It was observed that when *p53* gene is mutated, *p73* can substitute its function to a certain extent. There are few studies on the role of p73 in OLP [51, 52]. The increased expression of p73 was observed in samples of dysplastic oral mucosa, irrespective of the

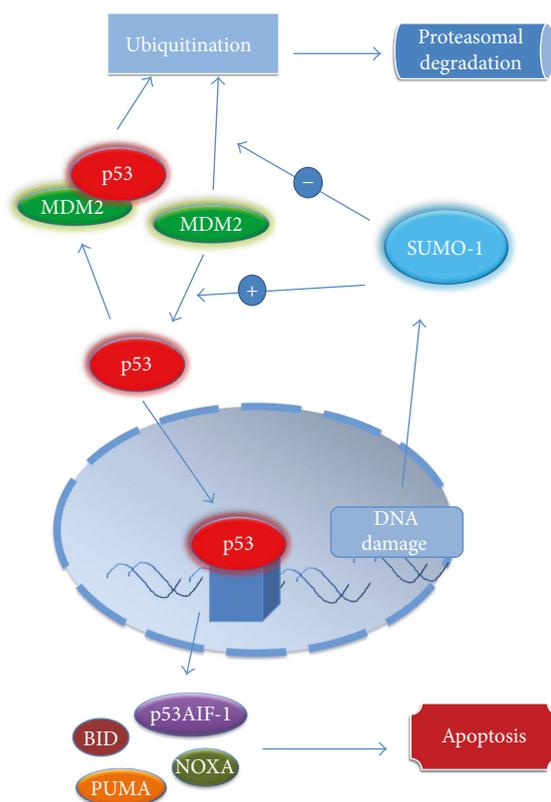

FIGURE 2: The relationship of p53, MDM2, and SUMO-1 in apoptosis regulation. MDM2 induces p53 ubiquitination and its proteasomal degradation, acting as an E3 ubiquitin ligase; the decrease in p53 level will lead to an inhibition of apoptosis. Under normal conditions, SUMO-1 regulates MDM2 level: MDM2 is undergoing self-ubiquitination and proteasomal degradation; DNA damage leads to SUMO-1 binding MDM2 and blocking its self-ubiquitination, conducting to an increase in MDM2 ubiquitin ligase activity towards p53. While p53 acts by inducing transcription of p53AIF-1, PUMA, BID, and NOXA, leading to the induction of apoptosis, reducing p53 levels by MDM2- and SUMO-1-conjugated action will lead to inhibition of apoptosis.

degree of dysplasia, compared to normal mucosa [53]. *p63* gene encodes proteins with essential role in the development of oral mucosa, salivary glands, teeth, and skin [53, 54]. Ebrahimi et al. detected antibodies against p63 and p73 in sera of OLP patients and speculated that there might be a positive correlation with the duration and severity of the disease [55].

Although one would think that an overexpression of a tumor-suppressor protein would not be an indicator of tumorigenesis, the above-presented findings show that subtle mutations in the gene that encodes for p53 family of proteins can be at the base of antiapoptotic and protumorigenic transformations in OSCC.

3.1.2. MDM2 and SUMO-1. There is a strong link between p53, MDM2, and small ubiquitin-like modifier 1 (SUMO-1), molecules involved in cell proliferation and apoptosis. P53 is inactivated by MDM2 that increases p53 proteasomal degradation. MDM2 acts as an E3 ubiquitin ligase for p53:

following ubiquitination under the action of MDM2, p53 will be massively degraded by proteasomes, leading to a decrease in p53 level and, consequently, to the apoptosis inhibition [56]. In addition, it appears that MDM2 can restrain p53 activity by forming a complex with p53 [57].

As for MDM2, its level is regulated by SUMO-1; under normal conditions, MDM2 is undergoing self-ubiquitination and proteasomal degradation; in case of DNA damage, SUMO-1 binds MDM2 and abrogates its self-ubiquitination, leading to an increase in MDM2 ubiquitin ligase activity towards p53. In this particular manner, SUMO-1 regulates MDM2 level and, subsequently, p53 level (Figure 2) [58].

Katayama et al. have revealed that overexpression of MDM2 as an effect of SUMO-1 overexpression may function as a marker of tumor development and aggressiveness even in OSCC's early stages. In this light, SUMO-1 in conjunction with MDM2 might be employed not only as an indicator for tumor occurrence but also as a possible target for future pharmacological therapy [59].

However, another study that has analyzed the expression of proteins p53, MDM2, and SUMO-1 in 4 diseases localized on the oral mucosa (inflammatory fibrous hyperplasia, OLP, oral epithelial dysplasia, and OSCC) compared to normal mucosa proved p53 and MDM2 overexpression in OLP, establishing hence a promalignant transformation environment. As for the expression of SUMO-1 in OLP, it was found to be similar in both normal mucosa and inflammatory fibrous hyperplasia, implying that alterations of SUMO-1 develop at later stages of carcinogenesis, as an important overexpression of this protein was found in oral epithelial dysplasia and established OSCC [60].

3.1.3. BCL-2/BAX. BCL-2 is an inhibitor of apoptosis, whereas BAX, also a member of BCL-2 family, participates in the activation of intrinsic apoptotic pathway, having an opposite effect to BCL-2. Elevated expression of BCL-2 promotes a high survival rate of malignant cells that predisposes to an increased risk of developing new mutations [30, 36, 61].

An increased expression of BCL-2 was found in the lymphocytic infiltrate which is characteristically encountered in OLP lesions, on one hand. On the other hand, the expression of BAX was elevated in epithelial basement keratin in OLP group compared to that in the control group, which included healthy subjects. These observations suggest a link between alteration of apoptosis and carcinogenesis [62]. The same idea is supported by the study of Pigatti, which found that 92% of OLP patients had a positive expression of BCL-2 in inflammatory infiltrate [63]. It seems that BCL-2 plays a role in the inhibition of apoptosis of lymphocytes, while BAX is involved in the induction of apoptosis of keratinocytes [64]. Although scientifically tempting to consider BCL-2 as a prognostic marker, Hadzi has postulated that BCL-2 should not be regarded as a prognostic marker for OSCC development [65].

3.1.4. MCL-1. MCL-1 is an antiapoptotic protein pertaining to the BCL-2 family, it binds proapoptotic protein BAK in normal healthy cells. BAK is therefore sequestered until various cytotoxic signals activate a combination of BH3-only

proteins that can displace BAK from this bondage, such as NOXA. Consequently, BAK can form oligomers that will organize as channels in mitochondria, leading to cytochrome c exiting into the cytosol and, subsequently, to caspase activation and apoptosis execution (Figure 3) [66].

Shin et al. suggested that MCL-1 could be a novel biomarker for the malignant potential of OLP. However, the study included a small number of samples (11 biopsies of OLP, 3 of normal human oral mucosa, and 2 human oral cancer cell lines—MC-3 and HSC-3). Expression of MCL-1 was increased in OLP lesions and in the 2 tested cell lines, compared to that in the normal mucosa. The study highlighted the decrease of MCL-1 expression in cancer lines after treatment with sorafenib and mithramycin A, along with a decrease in cell replication, suggesting that the decline of MCL-1 expression could influence the process of malignant transformation [67].

In many neoplasms, it was observed that MCL-1 overexpression is associated with cell resistance to apoptosis. This phenomenon is based on the interaction between MCL-1 and proapoptotic members of the BCL-2 family (BAK, BAX, etc). In another study on OSCC, Shin et al. evaluated the role of mithramycin and it was found that it inhibits MCL-1 expression. Using this chemotherapeutic agent, good therapeutic results were obtained, therefore supporting once more the role of MCL-1 in carcinogenesis [68].

3.1.5. Survivin. Survivin is a member of the inhibitor of apoptosis (IAP) gene family. It seems that survivin plays an important role in carcinogenesis, being a molecule that modulates apoptosis and inhibits cell division [69]. Multiple molecular mechanisms for survivin involvement in carcinogenesis have been shown; one of them is survivin's inhibitory action of caspase 9, caspases 3 and 7, inhibition that leads to apoptosis blocking (Figure 1). Moreover, survivin expression seems to be modulated, among others, by p53 protein: wild-type p53 represses survivin transcription, an effect that mutated p53 seems to fail to accomplish [70]. In contrast, survivin enhances p53 proteasomal degradation as a result of inhibition of MDM2 cleavage by blocking the caspases [71].

A recent study investigated the role of survivin in OLP. Survivin expression with moderate intensity was observed in the basal layer of OLP lesions. Its expression in normal tissues was modest or absent, while a higher expression of survivin was identified in OSCC samples, suggestive for its role in carcinogenesis [72].

3.2. Cell Cycle Regulators. Deregulators of cell cycle controllers have also been studied as a possible important process involved in the malignant transformation of OLP. Most studies focus on the role of p16, B-cell-specific-Moloney murine leukemia virus integration site 1 (BMI1), and Ki67.

3.2.1. p16 and Cyclin-Dependent Kinases. Cell cycle is governed by the action of cyclin-dependent kinases (CDKs) and their main inhibitors p16, p21, and p27, which are important tumor suppressors [73]. CDKs associate with cyclin proteins and act on the cell cycle. CDK4 and CDK6

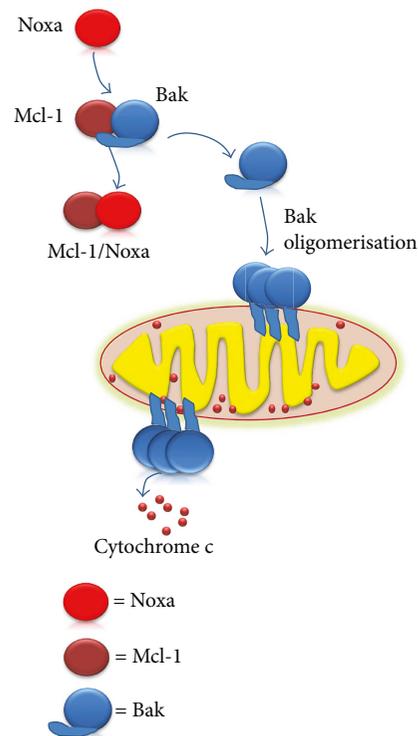

FIGURE 3: The role of MCL-1 in apoptosis. Under normal conditions, MCL-1 binds BAK. As a result of various cytotoxic signals, NOXA can displace BAK from this bondage. Subsequently, BAK leads to channel formation in mitochondria, cytochrome c release, and caspase activation.

associate with cyclin D and participate in G1 phase progression. Cyclin D, CDK4, and CDK6 form a complex that promotes the progression of cells from S to G1 phase by phosphorylation of retinoblastoma proteins (pRb). p16 has an inhibitory role in cyclin D-CDK4-CDK6 complex, preventing phosphorylation of pRb, and the final result is the inhibition of the cell cycle [74].

As aforementioned, p16 protein is involved in the antitumor response, promotes tumor suppression, and acts on the cell cycle [75]. Increased levels of p16 have been identified in senescent cells; therefore, it has been suggested that p16 may be responsible for the induction of cell senescence, preventing malignant cell transformation. Loss of p16 expression is a feature commonly found in neoplasms and has been early detected in the process of carcinogenesis [76]. Montebugnoli et al. analyzed the role of p16 in the progression of OLP into OSCC. They found an increased expression of p16 in 64% of OLP patients as compared to that in only 28% of patients with oral leukoplakia. No differences were observed between samples from patients with OLP and those with nonspecific reactive inflammation. Interestingly, differences were observed between leukoplakia with signs of inflammation, where p16 expression was increased, and leukoplakia without signs of inflammation, where p16 expression was normal [77]. The findings were in line with other studies that have shown a link between proinflammatory cytokines such as TNF- α and an increased p16 expression [78]. Montebugnoli concluded that p16

expression is influenced by the presence of inflammation, being overexpressed in such conditions, and the results should be interpreted taking into account that particular fact [77]. Moreover, Salehinejad et al., also studying p16 expression in OLP patients, concluded that the effect of cytokines on p16 expression should not be neglected; therefore, it cannot be used as a predictor of malignant transformation [79]. However, in other studies, an increased expression of p16 has been identified in 15 to 30% of cases of OSCC [80–82].

Goel et al. have revealed an increased expression of cytoplasmic p16 and CDK4 in OLP patients compared to that in normal mucosa. However, compared to OSCC, cytoplasmic expression of p16 and CDK4 were lower in OLP. Comparing nonerosive and erosive OLP, only the overexpression of cytoplasmic CDK4 was observed in erosive OLP samples. Cytoplasmic expression of p16 and CDK4 might be a predictor of the OLP malignant progression [83]. In addition, Poomsawat et al. studied the role of CDK6, but he noticed that CDK6 expression in OLP did not differ from normal mucosa, an observation which suggests that CDK6 is not significantly involved in OLP pathogenesis [74].

3.2.2. BMI1. BMI1, a polycomb-group protein and a stem cell factor, is involved in cell cycle and in cell proliferation and plays a role in the self-renewal of stem cells. Increased expression of BMI1 has been determined in many tumors [84] and seems to be associated with cellular dysplasia, a process on which carcinogenesis is based [85].

BMI1 was proposed by Ma et al. as a marker for identifying oral lesions at high risk of progressing into OSCC [86]. After taking samples from 96 patients with OLP, followed over a period of 54 months, the authors identified 87 patients with OLP who did not evolve into OSCC and 9 patients with OLP who did. In the first group, BMI1 expression was identified in 36.8% of cases (32 out of 87), while in the second group in 88.9% (8 out of 9) of cases. They also analyzed the BMI1 expression in 10 patients with normal oral mucosa and 6 patients with OSCC, developed on OLP lesions. None of the samples of normal oral mucosa exhibited BMI1 expression, but BMI1 expression was shown in all OSCC samples [86]. The same authors have found an abnormal expression of BMI1 in oral samples of leukoplakia [87].

Other research has investigated the possible links between BMI1 and p16 functions, as previously discussed in this section. Thus, Huber et al. studied 252 samples of oral and oropharyngeal SCC. They found an increased BMI1 expression along with a decreased p16 expression in SCC cells. Moreover, they obtained correlations of these markers with survival and recurrence rates. Thus elevated BMI1 expression and reduced p16 expression correlate with a poor prognosis and a high rate of relapse. It seems that BMI1 has an inhibitory effect on p16 [88].

Another study by Kang et al. brings other important information to our attention regarding BMI1 involvement. The authors blocked endogenous BMI1 in cultures of normal keratinocytes and SCC keratinocytes and found that cell replication was affected suggesting its role in cancer cells proliferation. In addition, the study offers information about the

link between BMI1 and p16. Differences in p16 expression in cells with and without BMI1 suppression were not observed and it was suggested that BMI1 may act through p16-independent pathways to stimulate the malignant proliferation process. Moreover, BMI1 overexpression was observed in pre-neoplastic oral lesions, showing various degrees of dysplasia, an important clue that suggests that BMI1 is expressed early in the process of carcinogenesis [85].

3.2.3. Ki67. It is commonly known that Ki67 is involved in the active phases of cell cycle and is considered an ubiquituary marker of cell proliferation. Ki67 is being expressed starting with S phase of the cell cycle and it reaches a maximum when mitosis occurs [38]. Zargaran et al. determined the expression of Ki67 in patients with epithelial hyperplasia, in patients with OLP, in patients with varying degrees of epithelial dysplasia of oral mucosa, and in patients with well or poorly differentiated OSCC. Ki67 expression progressively increased from epithelial hyperplasia to OSCC. Ki67 expression in OLP was higher than that in epithelial hyperplasia but similar to that in mild dysplasia. The number of cells with genetic alterations was higher in OLP than that in epithelial hyperplasia [89]. Studies have shown that there is a link between Ki67 expression and loss of heterozygosity [77].

3.3. Tissue Remodeling Factors—Matrix Metalloproteinases and Their Inhibitors. Matrix metalloproteinases (MMPs) are zinc-dependent enzymes involved in inflammatory and malignant processes [6, 90–93]. Under the action of factors such as transforming growth factor beta (TGF- β) and interleukin 8 (IL-8), macrophages, neutrophils, and fibroblasts release various MMPs. MMPs participate in the process of malignant transformation through mechanisms such as stimulation of different growth factors or inhibition of natural killer (NK) cell function. Additionally, MMPs regulate the bioavailability of vascular endothelial growth factor receptor (VEGFR) and consequently promote angiogenesis [94, 95].

Giannelli et al. conducted the first study that revealed the role of MMPs in the pathogenesis of OLP and hypothesized that these molecules may be involved in the destruction process of the basement membrane through an imbalance between the level of MMPs and their inhibitors [96].

Other research that included patients with oral leukoplakia showed a positive correlation between MMP-9, VEGFR2, and the degree of epithelial dysplasia [97].

Chen et al. investigated the expression of MMPs (MMP-2, MMP-9) in normal mucosa, nonatrophic OLP, atrophic OLP, and OSCC, and they observed a progressive increase of their expression. The same progressive increase was observed for tissue inhibitor of metalloproteinases (TIMP) 2, an inhibitor of MMP-2, and TGF- β 1, a modulator of the MMPs activity. The study suggested that MMPs, especially MMP-9, might be a predictor of OLP lesions' malignant transformation. This research showed that atrophic OLP apparently has a higher risk of malignant progression than nonatrophic OLP [98]. In addition, it has been shown that MMP-9 expression is increased in the tissue, saliva, and serum of patients with premalignant oral lesions (OLP, oral leukoplakia, and oral submucous

fibrosis) compared to that of the healthy individuals [94]. Immunohistochemistry studies on OLP specimens have revealed expression of MMP-2 and MMP-3 in the epithelium, while MMP-9 was identified in the adjacent inflammatory infiltrate [99, 100]. Agha-Hosseini et al. have noticed that MMP-3 expression has increased gradually when they analyzed cases of reticular OLP, erosive OLP, early-stage OSCC, and advanced OSCC [101].

The physiological inhibitors of MMPs are TIMPs. Shrestha et al. have studied the complex MMP-2/TIMP 2 in OSCC lesions and revealed that the activity of MMP-2 might be a marker associated with a low survival rate. The two markers correlated with the stage of the disease and the existence of metastases [102]. In addition, in accordance with the study by Katayama et al., TIMP 2 is an important marker which may be used to identify patients with SCC with poor prognosis in early stages of evolution [103]. Another study revealed that an increased level of MMP-13 could be used as a biomarker in OSCC of the tongue [90]. However, Agha-Hosseini et al. observed no differences in saliva and serum levels of MMP-13 between patients with OLP and OSCC [104].

3.4. Inflammation-Related Factors

3.4.1. Cytokines. Inflammatory cells release a variety of molecules that may be involved in cell proliferation and angiogenesis. Studies have shown that in the course of a chronic inflammatory process, cytokines can participate in malignant cell transformation, contributing to an increase in mutation rate [105–107]. Cytokines and chemokines encountered in tumor microenvironment have a pivotal role in tumor progression, exhibiting an inhibitory or stimulatory effect. Thus, interleukins such as IL-6, IL-17, or IL-23 contribute to tumor progression, and TNF- α , TGF- β , or IL-6 has a direct effect on the cell growth and survival rate [108].

It seems that inflammatory processes may play a role in the progression of OLP lesions into OSCC [109]. Rhodus et al. proposed the determination of salivary cytokines as a method of monitoring the evolution of OLP. They determined the level of TNF- α , IL-1, IL-6, and IL-8 (NF- κ B-dependent cytokines) in the saliva of 13 OLP patients with different degrees of dysplasia, 13 OSCC patients and 13 control subjects. TNF- α levels were elevated in OLP patients with moderate or severe dysplasia, similar to those with OSCC, while IL-6 and IL-8 levels were lower in OSCC. IL-1a level in moderate dysplasia was similar to that identified in OSCC samples, whereas in severe dysplasia, it was lower [110]. Similar results were obtained by Juretic et al., and they proposed TNF- α and IL-6 as markers with prognostic significance [111]. Lisa Cheng et al. also highlighted that IL-6 measurement in saliva can be a useful tool in OSCC detection [112]. Another study has revealed that IL-10 is increased in early stages of leukoplakia and OSCC, whereas interferon gamma (IFN- δ) is decreased in advanced cases of leukoplakia and OSCC [109].

Like in other types of cancer, the proinflammatory cytokine types prevail upon the anti-inflammatory ones sustaining thus the tumorigenesis potential of inflammation.

3.4.2. Cyclooxygenase-2. As previously discussed, the presence of inflammation, especially chronic inflammation, is a condition contributing to the occurrence of carcinogenesis. Inflammatory stimuli lead to the activation of numerous signaling pathways, including cyclooxygenase (COX) expression [113]. COX has two isoforms: COX-1 and COX-2. COX-1 is expressed in normal tissues and plays a role in the maintenance of homeostasis, while COX-2 expression is induced by inflammatory molecules, growth factors, or hormones. Under normal conditions, COX-2 is almost not expressed in most tissues [113, 114]. Increased expression of COX-2 has been identified in many cancers (e.g., gastric cancer and lung cancer) [115]. Recent studies have shown that COX-2 participates in the process of carcinogenesis by inhibiting apoptosis, stimulating angiogenesis, and inducing immunosuppression [116]. Based on these observations, COX-2 is considered a prognostic marker in various malignancies [117].

Changkong reported an increased COX-2 expression in OLP lesions and the correlation between COX-2 expression and disease severity [118]. The study conducted by Neppelberg and Johannessen concluded that COX-2 is not a marker for malignant transformation of OLP into SCC [119]. However, studies suggest that COX-2 may represent a marker indicating the risk of malignant transformation of precancerous oral lesions [115, 120]. Itoh et al. have showed overexpression of COX-2 in 13.9% of SCC cases. They established that COX-2 overexpression correlates with lymph node involvement, tumor recurrences, and disease-free survival. They have highlighted the role of COX-2 inhibitors in SCC therapy [121].

3.5. Galectins—Important Players in Inflammation and Carcinogenesis. Galectins comprise a family of endogenous carbohydrate-binding proteins with affinity for b-galactosides [122]. Galectins act on immune cellular processes through intra- and extracellular mechanisms, such as the stimulation of inflammation, activation of T cells, and modulation of Treg cell activity. Galectins are involved in growth, migration, adhesion, and cell apoptosis. Galectins participate both in immunomodulation and stimulation of angiogenesis. Galectin 1 confers an immune protection to malignant cells, allowing them to avoid host immune response [123–125]. Galectin 9 has a dual action; it promotes T cell death via the C terminal domain on the one hand and leads to proliferation and activation of dendritic cells via the N terminal domain [126] on the other hand. It seems that galectin 9 is involved in CD3 and CD8 T cell death by activating caspase 1 [127].

Muniz et al. emphasized the role of galectins in the differentiation of OSCC and premalignant lesions. They studied the expression of galectins 1, 3, and 9 in OSCC, OLP, and oral leukoplakia in comparison with a normal histopathological profile. They have noticed a higher expression of galectin 9 in OSCC samples compared to that in samples of oral premalignant conditions and samples with normal histopathological aspect. The results regarding the expression of galectin 1 and 3 were heterogeneous in the studied groups [127].

Ding et al. proposed galectin 1 as a predictor for progression of oral leukoplakia lesions into OSCC, revealing the overexpression of this protein in biopsies taken from patients with OSCC and oral leukoplakia [128]. Galectin 1 overexpression was identified in several types of cancer including melanoma, prostate cancer, or laryngeal SCC [129, 130]. Noda et al. have shown that galectin 1 could be a useful marker in classifying lesions of the mouth in reactive and neoplastic lesions [131].

3.6. Intercellular Adhesion Proteins—E-Cadherin Role. Transmembrane cadherins are proteins involved in intercellular adhesion and cellular differentiation. Reduction in their expression is associated with loss of characteristics of epithelial cells, and therefore, cadherins are involved in tumor differentiation, lymph nodes invasion, and occurrence of metastases. Altered E-cadherin expression was reported in large, poorly differentiated and metastatic tumors, E-cadherin being known as a molecule which inhibits tumor progression [132, 133]. Regarding OLP, the E-cadherin expression results are highly contradictory.

Du and Li have revealed abnormal positive expression of E-cadherin among OLP patients. Thus, 51.9% of the OLP patients had an abnormal positive expression of E-cadherin compared to only 4.8% of healthy controls. Based on the results of various studies in which E-cadherin expression was associated with the development of malignancies, it has been suggested that E-cadherin may be a marker of malignant transformation of OLP [134]. Sridevi et al. analyzed the expression of E-cadherin in several diseases of the oral cavity, oral submucosal fibrosis, oral leukoplakia, OLP, and OSCC. In the OLP group, E-cadherin expression was weak in six subjects and moderate to strong in three subjects; in the OSCC group, the results were similar. Low E-cadherin expression was associated with poorly differentiated cancers. These results do not allow the conclusion that E-cadherin is a prognostic marker of the malignant transformation of OLP [135]. Moreover, Neppelberg and Johannessen found that there is no correlation between the loss of E-cadherin expression and the risk of the malignant development of OLP lesions [119]. However, in another study, they concluded that E-cadherin may be involved in the destruction of the basal layer and T cell migration into the epithelial compartment in OLP lesions [136].

4. Conclusions

OLP is considered by many researchers as a premalignant lesion; therefore, patients should be monitored in order to identify ominous signs of malignant transformation into OSCC in the very early stages. It is of paramount importance to understand the pathogenesis of OLP and establish what determines its progression to OSCC, as well as to monitor it adequately. Up to now, numerous biomarkers show promising results, including modulators of apoptosis (p53, MCL-1), cell cycle regulators (BMI1, p16), tissue remodeling factors (MMPs), and inflammation-related factors (TNF- α , IL-6, and COX-2). Although many researchers have suggested various biomarkers that may be useful in the

detection of malignant progression, further studies are needed in order to establish the role of these biomarkers in current medical practice.

Conflicts of Interest

The authors declare that they have no conflicts of interest.

Authors' Contributions

All authors have equally contributed to writing and editing the manuscript.

Acknowledgments

This paper is partly supported by Young Researchers grant from the Carol Davila University of Medicine and Pharmacy, no. 33884/11.11.2014 and 33897/11.11.2014 and by Grant PN-III-P1-1.2-PCCDI-2017-0341 financed by the Executive Agency for Higher Education, Research, Development and Innovation.

References

- [1] L. Zhang, C. Michelsen, X. Cheng, T. Zeng, R. Priddy, and M. P. Rosin, "Molecular analysis of oral lichen planus. A premalignant lesion?," *The American Journal of Pathology*, vol. 151, no. 2, pp. 323–327, 1997.
- [2] S. R. Georgescu, C. D. Ene, I. Nicolae et al., "Reflectometric analysis for identification of various pathological conditions associated with lichen planus," *Revista de Chimie*, vol. 68, no. 5, pp. 1103–1108, 2017.
- [3] Z. Y. Shen, W. Liu, J. Q. Feng, H. W. Zhou, and Z. T. Zhou, "Squamous cell carcinoma development in previously diagnosed oral lichen planus: de novo or transformation?," *Oral Surgery, Oral Medicine, Oral Pathology, Oral Radiology, and Endodontology*, vol. 112, no. 5, pp. 592–596, 2011.
- [4] Q. Peng, J. Zhang, X. Ye, and G. Zhou, "Tumor-like microenvironment in oral lichen planus: evidence of malignant transformation?," *Expert Review of Clinical Immunology*, vol. 13, no. 6, pp. 635–643, 2017.
- [5] A. C. Sathiyasekar, P. Chandrasekar, A. Pakash, K. U. Kumar, and M. S. Jaishlal, "Overview of immunology of oral squamous cell carcinoma," *Journal of Pharmacy & Bioallied Sciences*, vol. 8, Supplement 1, pp. S8–S12, 2016.
- [6] V. Voiculescu, B. Calenic, M. Ghita et al., "From normal skin to squamous cell carcinoma: a quest for novel biomarkers," *Disease Markers*, vol. 2016, Article ID 4517492, 14 pages, 2016.
- [7] M. A. Gonzalez-Moles, C. Scully, and J. A. Gil-Montoya, "Oral lichen planus: controversies surrounding malignant transformation," *Oral Diseases*, vol. 14, no. 3, pp. 229–243, 2008.
- [8] M. A. Olson, R. S. Rogers III, and A. J. Bruce, "Oral lichen planus," *Clinics in Dermatology*, vol. 34, no. 4, pp. 495–504, 2016.
- [9] M. Gorsky and J. B. Epstein, "Oral lichen planus: malignant transformation and human papilloma virus: a review of potential clinical implications," *Oral Surgery, Oral Medicine, Oral Pathology, Oral Radiology, and Endodontology*, vol. 111, no. 4, pp. 461–464, 2011.
- [10] M. Carrozzo and R. Thorpe, "Oral lichen planus: a review," *Minerva Stomatologica*, vol. 58, no. 10, pp. 519–537, 2009.

- [11] K. Omura, "Current status of oral cancer treatment strategies: surgical treatments for oral squamous cell carcinoma," *International Journal of Clinical Oncology*, vol. 19, no. 3, pp. 423–430, 2014.
- [12] S. Charabi, V. Balle, B. Charabi, A. Berthelsen, and J. Thomsen, "Squamous cell carcinoma of the oral cavity: the results of the surgical and non-surgical therapeutic modalities in a consecutive series of 156 patients treated in Copenhagen county," *Acta Oto-Laryngologica*, vol. 117, no. sup529, p. 226, 1997228, 1997.
- [13] L. Shi, X. Wang, Q. Tu et al., "Treating cutaneous squamous cell carcinoma using 5-aminolevulinic acid poly(lactic-co-glycolic acid) nanoparticle-mediated photodynamic therapy in a mouse model," *International Journal of Nanomedicine*, vol. 10, p. 347, 2015.
- [14] C. Matei, M. Tampa, R. M. Ion, M. Neagu, and C. Constantin, "Photodynamic properties of aluminium sulphonated phthalocyanines in human dysplastic oral keratinocytes experimental model," *Digest Journal of Nanomaterials & Biostructures*, vol. 7, no. 4, pp. 1535–1547, 2012.
- [15] H. Hallopeau, "Sur un cas de lichen de Wilson gingival avec neoplasie voisine dans la region maxillaire," *Bulletin De La Societe Francaise De Dermatologie Et De Syphiligraphie*, vol. 17, p. 3, 1910.
- [16] G. Landini, P. Mylonas, I. Z. Shah, and J. Hamburger, "The reported rates of transformation of oral lichen planus," *Journal of Oral and Maxillofacial Surgery, Medicine, and Pathology*, vol. 26, no. 2, pp. 213–220, 2014.
- [17] S. M. H. Aghbari, A. I. Abushouk, A. Attia et al., "Malignant transformation of oral lichen planus and oral lichenoid lesions: a meta-analysis of 20095 patient data," *Oral Oncology*, vol. 68, pp. 92–102, 2017.
- [18] M. D. Mignogna, L. Lo Muzio, L. Lo Russo, S. Fedele, E. Ruoppo, and E. Bucci, "Clinical guidelines in early detection of oral squamous cell carcinoma arising in oral lichen planus: a 5-year experience," *Oral Oncology*, vol. 37, no. 3, pp. 262–267, 2001.
- [19] B. R. Kaplan, "Oral lichen planus and squamous carcinoma: case report and update of the literature," *Rhode Island Dental Journal*, vol. 24, pp. 5–9, 1991.
- [20] G. P. Bombeccari, G. Guzzi, M. Tettamanti et al., "Oral lichen planus and malignant transformation: a longitudinal cohort study," *Oral Surgery, Oral Medicine, Oral Pathology, Oral Radiology, and Endodontology*, vol. 112, no. 3, pp. 328–334, 2011.
- [21] A. A. Muñoz, R. I. Haddad, S. B. Woo, and N. Bhattacharyya, "Behavior of oral squamous cell carcinoma in subjects with prior lichen planus," *Otolaryngology—Head and Neck Surgery*, vol. 136, no. 3, pp. 401–404, 2016.
- [22] Y. Liu, D. V. Messadi, H. Wu, and S. Hu, "Oral lichen planus is a unique disease model for studying chronic inflammation and oral cancer," *Medical Hypotheses*, vol. 75, no. 6, pp. 492–494, 2010.
- [23] C. B. Thompson, "Apoptosis in the pathogenesis and treatment of disease," *Science*, vol. 267, no. 5203, pp. 1456–1462, 1995.
- [24] G. Evan and T. Littlewood, "A matter of life and cell death," *Science*, vol. 281, no. 5381, pp. 1317–1322, 1998.
- [25] R. S. Y. Wong, "Apoptosis in cancer: from pathogenesis to treatment," *Journal of Experimental & Clinical Cancer Research*, vol. 30, no. 1, p. 87, 2011.
- [26] S. Elmore, "Apoptosis: a review of programmed cell death," *Toxicologic Pathology*, vol. 35, no. 4, pp. 495–516, 2016.
- [27] K. Schulze-Osthoff, "Apoptosis. How cells die: apoptosis and other cell death pathways," in *Cytotoxicity and Cell Proliferation*, H. J. Rode, Ed., Roche Diagnostics GmbH, Mannheim, Germany, 4th edition, 2008.
- [28] U. Ziegler and P. Groscurth, "Morphological features of cell death," *Physiology*, vol. 19, no. 3, pp. 124–128, 2004.
- [29] M. Tampa, C. L. Matei, S. A. Popescu et al., "Zinc trisulphonated phthalocyanine used in photodynamic therapy of dysplastic oral keratinocytes," *Revista de Chimie*, vol. 64, no. 6, pp. 639–645, 2013.
- [30] F. A. C. G. de Sousa, T. C. Paradella, Y. R. Carvalho, and L. E. B. Rosa, "Comparative analysis of the expression of proliferating cell nuclear antigen, p53, bax, and bcl-2 in oral lichen planus and oral squamous cell carcinoma," *Annals of Diagnostic Pathology*, vol. 13, no. 5, pp. 308–312, 2009.
- [31] S. Nafarzadeh, S. Jafari, and A. Bijani, "Assessment of bax and bcl-2 immunoexpression in patients with oral lichen planus and oral squamous cell carcinoma," *International Journal of Molecular and Cellular Medicine*, vol. 2, no. 3, pp. 136–142, 2013.
- [32] S. B. Ismail, S. K. S. Kumar, and R. B. Zain, "Oral lichen planus and lichenoid reactions: etiopathogenesis, diagnosis, management and malignant transformation," *Journal of Oral Science*, vol. 49, no. 2, pp. 89–106, 2007.
- [33] P. B. Sugerman and N. W. Sabage, "Oral lichen planus: causes, diagnosis and management," *Australian Dental Journal*, vol. 47, no. 4, pp. 290–297, 2002.
- [34] C. Bascones-Ilundain, M. A. Gonzalez-Moles, G. Esparza-Gómez, J. A. Gil-Montoya, and A. Bascones-Martínez, "Importance of apoptotic mechanisms in inflammatory infiltrate of oral lichen planus lesions," *Anticancer Research*, vol. 26, no. 1A, pp. 357–362, 2006.
- [35] J. Kaur, C. Politis, and R. Jacobs, "Salivary apoptotic cells in oral (pre-) cancer as a potential diagnostic means," *Journal of Clinical and Experimental Dentistry*, vol. 7, no. 3, pp. e400–e404, 2015.
- [36] C. Bascones, M. A. Gonzalez-Moles, G. Esparza et al., "Apoptosis and cell cycle arrest in oral lichen planus: hypothesis on their possible influence on its malignant transformation," *Archives of Oral Biology*, vol. 50, no. 10, pp. 873–881, 2005.
- [37] B. Calenic, K. Okamura, K. Yaegaki, S. Tovar, T. Tanaka, and T. Imai, "Role of p53-mediated apoptotic pathway in oral lichen planus: relationship among pro-apoptotic, anti-apoptotic, and keratinocytic markers," *Journal of Oral and Maxillofacial Surgery, Medicine, and Pathology*, vol. 26, no. 2, pp. 221–227, 2014.
- [38] S. Humayun and V. R. Prasad, "Expression of p53 protein and ki-67 antigen in oral premalignant lesions and oral squamous cell carcinomas: an immunohistochemical study," *National Journal of Maxillofacial Surgery*, vol. 2, no. 1, pp. 38–46, 2011.
- [39] M. Charni, R. Aloni-Grinstein, A. Molchadsky, and V. Rotter, "p53 on the crossroad between regeneration and cancer," *Cell Death & Differentiation*, vol. 24, no. 1, pp. 8–14, 2017.
- [40] J. K. Sax, P. Fei, M. E. Murphy, E. Bernhard, S. J. Korsmeyer, and W. S. el-Deiry, "p53 regulation by p53 contributes to chemosensitivity," *Nature Cell Biology*, vol. 4, no. 11, pp. 842–849, 2002.

- [41] J. Yu and L. Zhang, "PUMA, a potent killer with or without p53," *Oncogene*, vol. 27, no. S1, pp. S71–S83, 2008.
- [42] K. Nakano and K. H. Vousden, "PUMA, a novel proapoptotic gene, is induced by p53," *Molecular Cell*, vol. 7, no. 3, pp. 683–694, 2001.
- [43] K. Oda, H. Arakawa, T. Tanaka et al., "p53AIP1, a potential mediator of p53-dependent apoptosis, and its regulation by Ser-46-phosphorylated p53," *Cell*, vol. 102, no. 6, pp. 849–862, 2000.
- [44] R. S. Akhtar, Y. Geng, B. J. Klocke et al., "BH3-only proapoptotic Bcl-2 family members Noxa and Puma mediate neural precursor cell death," *Journal of Neuroscience*, vol. 26, no. 27, pp. 7257–7264, 2006.
- [45] J. I. J. Leu, P. Dumont, M. Hafey, M. E. Murphy, and D. L. George, "Mitochondrial p53 activates Bak and causes disruption of a Bak-Mcl1 complex," *Nature Cell Biology*, vol. 6, no. 5, pp. 443–450, 2004.
- [46] G. Valente, M. Pagano, M. Carrozzo et al., "Sequential immunohistochemical p53 expression in biopsies of oral lichen planus undergoing malignant evolution," *Journal of Oral Pathology & Medicine*, vol. 30, no. 3, pp. 135–140, 2001.
- [47] F. Agha-Hosseini, I. Mirzaii-Dizgah, and N. Miri-Zarandi, "Unstimulated salivary p53 in patients with oral lichen planus and squamous cell carcinoma," *Acta Medica Iranica*, vol. 53, no. 7, pp. 439–443, 2015.
- [48] N. Crosthwaite, D. Teale, C. Franklin, G. A. Foster, and B. M. Stringer, "p53 protein expression in malignant, pre-malignant and non-malignant lesions of the lip," *Journal of Clinical Pathology*, vol. 49, no. 8, pp. 648–653, 1996.
- [49] N. Tanda, S. Mori, K. Saito, K. Ikawa, and S. Sakamoto, "Expression of apoptotic signaling proteins in leukoplakia and oral lichen planus: quantitative and topographical studies," *Journal of Oral Pathology & Medicine*, vol. 29, no. 8, pp. 385–393, 2000.
- [50] I. B. Cruz, P. J. F. Snijders, and C. J. Meijer, "P53 expression above the basal cell layer in oral mucosa is an early event of malignant transformation and has predictive value for developing oral squamous cell carcinoma," *Journal of Pathology*, vol. 184, no. 4, pp. 360–368, 1998.
- [51] A. Bisso, L. Collavin, and G. Del Sal, "p73 as a pharmaceutical target for cancer therapy," *Current Pharmaceutical Design*, vol. 17, no. 6, pp. 578–590, 2011.
- [52] M. K. Yoon, J. H. Ha, M. S. Lee, and S. W. Chi, "Structure and apoptotic function of p73," *BMB Reports*, vol. 48, no. 2, pp. 81–90, 2015.
- [53] M. Ebrahimi, K. Nylander, and I. Van Der Waal, "Oral lichen planus and the p53 family: what do we know?," *Journal of Oral Pathology & Medicine*, vol. 40, no. 4, pp. 281–285, 2011.
- [54] B. Calenic, M. Greabu, C. Caruntu, C. Tanase, and M. Battino, "Oral keratinocyte stem/progenitor cells: specific markers, molecular signaling pathways and potential uses," *Periodontology 2000*, vol. 69, no. 1, pp. 68–82, 2015.
- [55] M. Ebrahimi, Y. B. Wahlin, P. J. Coates, A. Wiik, G. Roos, and K. Nylander, "Detection of antibodies against p 63 and p73 isoforms in sera from patients diagnosed with oral lichen planus," *Journal of Oral Pathology and Medicine*, vol. 36, no. 2, pp. 93–98, 2007.
- [56] L. Chen and J. Chen, "MDM2-ARF complex regulates p53 sumoylation," *Oncogene*, vol. 22, no. 34, pp. 5348–5357, 2003.
- [57] S. C. Girod, P. Pfeiffer, J. Ries, and H. D. Pape, "Proliferative activity and loss of function of tumour suppressor genes as 'biomarkers' in diagnosis and prognosis of benign and pre-neoplastic oral lesions and oral squamous cell carcinoma," *British Journal of Oral and Maxillofacial Surgery*, vol. 36, no. 4, pp. 252–260, 1998.
- [58] T. Buschmann, S. Y. Fuchs, C. G. Lee, Z. Q. Pan, and Z. Ronai, "SUMO-1 modification of Mdm2 prevents its self-ubiquitination and increases Mdm2 ability to ubiquitinate p53," *Cell*, vol. 101, no. 7, pp. 753–762, 2000.
- [59] A. Katayama, T. Ogino, N. Bandoh et al., "Overexpression of small ubiquitin-related modifier-1 and sumoylated Mdm2 in oral squamous cell carcinoma: possible involvement in tumor proliferation and prognosis," *International Journal of Oncology*, vol. 31, no. 3, pp. 517–524, 2007.
- [60] M. G. Oliveira Alves, I. Balducci, Y. Rodarte Carvalho, L. A. G. Cabral, F. D. Nunes, and J. D. Almeida, "Evaluation of the expression of p53, MDM2, and SUMO-1 in oral lichen planus," *Oral Diseases*, vol. 19, no. 8, pp. 775–780, 2013.
- [61] C. Matei, M. Tampa, C. Caruntu et al., "Protein microarray for complex apoptosis monitoring of dysplastic oral keratinocytes in experimental photodynamic therapy," *Biological Research*, vol. 47, no. 1, p. 33, 2014.
- [62] X. R. Li, J. Guo, and X. M. Li, "The expression and changes of apoptosis protein Bcl-2 and Bax in oral lichen planus," *Shanghai Journal of Stomatology*, vol. 24, no. 4, pp. 465–469, 2015.
- [63] F. M. Pigatti, L. A. de Assis Taveira, and C. T. Soares, "Immunohistochemical expression of Bcl-2 and Ki-67 in oral lichen planus and leukoplakia with different degrees of dysplasia," *International Journal of Dermatology*, vol. 54, no. 2, pp. 150–155, 2015.
- [64] Y. Fan, Z. Zhan, T. Peng, X. L. Song, and Z. Q. Feng, "The expression of apoptosis-associated proteins Bcl-2, Bax in oral leukoplakia and lichen planus," *Shanghai Journal of Stomatology*, vol. 13, no. 6, pp. 497–501, 2004.
- [65] M. Hadzi-Mihailovic, H. Raybaud, R. Monteil, S. Cakic, M. Djuric, and L. Jankovic, "Bcl-2 expression and Its possible influence on malignant transformation of oral lichen planus," *Official Journal of the Balkan Union of Oncology*, vol. 15, no. 2, pp. 362–368, 2010.
- [66] S. N. Willis, L. Chen, G. Dewson et al., "Proapoptotic Bak is sequestered by Mcl-1 and Bcl-xL, but not Bcl-2, until displaced by BH3-only proteins," *Genes & Development*, vol. 19, no. 11, pp. 1294–1305, 2005.
- [67] J. Shin, J. M. Seo, S. Oh, S. D. Cho, and K. E. Lee, "Myeloid cell leukemia-1 is a molecular indicator for malignant transformation of oral lichen planus," *Oncology Letters*, vol. 11, no. 2, pp. 1603–1607, 2016.
- [68] J. A. Shin, J. Y. Jung, M. H. Ryu, S. Safe, and S. D. Cho, "Mithramycin A inhibits myeloid cell leukemia-1 to induce apoptosis in oral squamous cell carcinomas and tumor xenograft through activation of Bax and oligomerization," *Molecular Pharmacology*, vol. 83, no. 1, pp. 33–41, 2012.
- [69] D. C. Altieri, "Survivin, versatile modulation of cell division and apoptosis in cancer," *Oncogene*, vol. 22, no. 53, pp. 8581–8589, 2003.
- [70] X. Chen, N. Duan, C. Zhang, and W. Zhang, "Survivin and tumorigenesis: molecular mechanisms and therapeutic strategies," *Journal of Cancer*, vol. 7, no. 3, pp. 314–323, 2016.
- [71] Z. Wang, S. Fukuda, and L. M. Pelus, "Survivin regulates the p53 tumor suppressor gene family," *Oncogene*, vol. 23, no. 49, pp. 8146–8153, 2004.

- [72] G. Suganya, R. M. Bavle, K. Paremala, S. Makarla, M. Sudhakar, and V. Reshma, "Survivin expression in oral lichen planus: role in malignant transformation," *Journal of Oral and Maxillofacial Pathology*, vol. 20, no. 2, pp. 234–238, 2016.
- [73] R. Zhao, B. Y. Choi, M. H. Lee, A. M. Bode, and Z. Dong, "Implications of genetic and epigenetic alterations of CDKN2A (p16 INK4a) in cancer," *eBioMedicine*, vol. 8, pp. 30–39, 2016.
- [74] S. Poomsawat, W. Buajeeb, S.-o. P. Khovidhunkit, and J. Punyasingh, "Overexpression of cdk4 and p16 in oral lichen planus supports the concept of premalignancy," *Journal of Oral Pathology & Medicine*, vol. 40, no. 4, pp. 294–299, 2011.
- [75] J. Dang, Y. Q. Bian, J. Y. Sun et al., "MicroRNA-137 promoter methylation in oral lichen planus and oral squamous cell carcinoma," *Journal of Oral Pathology & Medicine*, vol. 42, no. 4, pp. 315–321, 2013.
- [76] K. M. LaPak and C. E. Burd, "The molecular balancing act of p16 INK4a in cancer and aging," *Molecular Cancer Research*, vol. 12, no. 2, pp. 167–183, 2014.
- [77] L. Montebugnoli, M. Venturi, D. B. Gissi, E. Leonardi, A. Farnedi, and M. P. Foschini, "Immunohistochemical expression of p16INK4A protein in oral lichen planus," *Oral Surgery, Oral Medicine, Oral Pathology, Oral Radiology, and Endodontology*, vol. 112, no. 2, pp. 222–227, 2011.
- [78] A. Sklavounou-Andrikopoulou, E. Chrysomali, M. Iakovou, G. A. Garinis, and A. Karameris, "Elevated serum levels of the apoptosis related molecules TNF-alpha, Fas/Apo-1 and Bcl-2 in oral lichen planus," *Journal of Oral Pathology and Medicine*, vol. 33, no. 7, pp. 386–390, 2004.
- [79] J. Salehinejad, N. Sharifi, M. Amirchaghmaghi, N. Ghazi, M. T. Shakeri, and A. Ghazi, "Immunohistochemical expression of p16 protein in oral squamous cell carcinoma and lichen planus," *Annals of Diagnostic Pathology*, vol. 18, no. 4, pp. 210–213, 2014.
- [80] D. M. Muirhead, H. T. Hoffman, and R. A. Robinson, "Correlation of clinicopathological features with immunohistochemical expression of cell cycle regulatory proteins p16 and retinoblastoma: distinct association with keratinisation and differentiation in oral cavity squamous cell carcinoma," *Journal of Clinical Pathology*, vol. 59, no. 7, pp. 711–715, 2006.
- [81] L. Ai, K. K. Stephenson, W. Ling et al., "The p16 (CDKN2a/INK4a) tumor-suppressor gene in head and neck squamous cell carcinoma: a promoter methylation and protein expression study in 100 cases," *Modern Pathology*, vol. 16, no. 9, pp. 944–950, 2003.
- [82] J. A. Nemes, L. Deli, Z. Nemes, and I. J. Márton, "Expression of p16INK4A, p53, and Rb proteins are independent from the presence of human papillomavirus genes in oral squamous cell carcinoma," *Oral Surgery, Oral Medicine, Oral Pathology, Oral Radiology, and Endodontology*, vol. 102, no. 3, pp. 344–352, 2006.
- [83] S. Goel, N. Khurana, A. Marwah, and S. Gupta, "Expression of cdk4 and p16 in oral lichen planus," *Journal of Oral & Maxillofacial Research*, vol. 6, no. 2, article e4, 2015.
- [84] H. R. Siddique and M. Saleem, "Role of BMI1, a stem cell factor, in cancer recurrence and chemoresistance: preclinical and clinical evidences," *Stem Cells*, vol. 30, no. 3, pp. 372–378, 2012.
- [85] M. K. Kang, R. H. Kim, S. J. Kim et al., "Elevated Bmi-1 expression is associated with dysplastic cell transformation during oral carcinogenesis and is required for cancer cell replication and survival," *British Journal of Cancer*, vol. 96, no. 1, pp. 126–133, 2007.
- [86] L. Ma, H. Wang, H. Yao, L. Zhu, W. Liu, and Z. Zhou, "Bmi1 expression in oral lichen planus and the risk of progression to oral squamous cell carcinoma," *Annals of Diagnostic Pathology*, vol. 17, no. 4, pp. 327–330, 2013.
- [87] W. Liu, J. Q. Feng, X. M. Shen, H. Y. Wang, Y. Liu, and Z. T. Zhou, "Two stem cell markers, ATP-binding cassette, G2 subfamily (ABCG2) and BMI-1, predict the transformation of oral leukoplakia to cancer: a long-term follow-up study," *Cancer*, vol. 118, no. 6, pp. 1693–1700, 2012.
- [88] G. F. Huber, A. Albinger-Hegyí, A. Soltermann et al., "Expression patterns of Bmi-1 and p16 significantly correlate with overall, disease-specific, and recurrence-free survival in oropharyngeal squamous cell carcinoma," *Cancer*, vol. 117, no. 20, pp. 4659–4670, 2011.
- [89] M. Zargarán, S. Jamshidi, N. Eshghyar, and A. Moghimbeigi, "Suitability/unsuitability of cell proliferation as an indicator of malignant potential in oral lichen planus: an immunohistochemical study," *Asian Pacific Journal of Cancer Prevention*, vol. 14, no. 11, pp. 6979–6983, 2013.
- [90] L. K. Mäkinen, V. Häyry, T. Atula et al., "Prognostic significance of matrix metalloproteinase-2, -8, -9, and -13 in oral tongue cancer," *Journal of Oral Pathology and Medicine*, vol. 41, no. 5, pp. 394–399, 2012.
- [91] M. Lupu, A. Caruntu, C. Caruntu et al., "Neuroendocrine factors: the missing link in non-melanoma skin cancer (review)," *Oncology Reports*, vol. 38, no. 3, pp. 1327–1340, 2017.
- [92] M. Lupu, C. Caruntu, M. A. Ghita et al., "Gene expression and proteome analysis as sources of biomarkers in basal cell carcinoma," *Disease Markers*, vol. 2016, Article ID 9831237, 9 pages, 2016.
- [93] S. Zurac, M. Neagu, C. Constantin et al., "Variations in the expression of TIMP1, TIMP2 and TIMP3 in cutaneous melanoma with regression and their possible function as prognostic predictors," *Oncology Letters*, vol. 11, no. 5, pp. 3354–3360, 2016.
- [94] A. Venugopal and T. N. Uma Maheswari, "Expression of matrix metalloproteinase-9 in oral potentially malignant disorders: a systematic review," *Journal of Oral and Maxillofacial Pathology*, vol. 20, no. 3, pp. 474–479, 2016.
- [95] C. Gialeli, A. D. Theocharis, and N. K. Karamanos, "Roles of matrix metalloproteinases in cancer progression and their pharmacological targeting," *FEBS Journal*, vol. 278, no. 1, pp. 16–27, 2011.
- [96] G. Giannelli, J. Brassard, and C. Foti, "Altered expression of basement membrane proteins and their integrin receptors in lichen planus: possible pathogenetic role of gelatinases A and B," *Laboratory Investigation*, vol. 74, pp. 1091–1010, 1996.
- [97] C. A. de Carvalho Fraga, L. C. Farias, M. V. M. de Oliveira et al., "Increased VEGFR2 and MMP9 protein levels are associated with epithelial dysplasia grading," *Pathology, Research and Practice*, vol. 210, no. 12, pp. 959–964, 2014.
- [98] Y. Chen, W. Zhang, N. Geng, K. Tian, and L. Jack Windsor, "MMPs, TIMP-2, and TGF- β 1 in the cancerization of oral lichen planus," *Head & Neck*, vol. 30, no. 9, pp. 1237–1245, 2008.
- [99] L. L. Tsai, S. F. Yang, C. H. Tsai, M. Y. Chou, and Y. C. Chang, "Concomitant upregulation of matrix metalloproteinase-2 in

- lesions and circulating plasma of oral lichen planus,” *Journal of Dental Sciences*, vol. 4, no. 1, pp. 7–12, 2009.
- [100] V. Paulusová, J. Laco, I. Drížhal, and R. Slezák, “Expression of matrix metalloproteinase 9 in patients with oral lichen planus,” *Acta Medica (Hradec Kralove, Czech Republic)*, vol. 55, no. 1, pp. 23–26, 2012.
- [101] F. Agha-Hosseini, I. Mirzaii-Dizgah, N. Mahboobi, S. Shirazian, and I. Harirchi, “Serum and saliva MMP-3 in patients with OLP and oral SCC,” *The Journal of Contemporary Dental Practice*, vol. 16, no. 2, pp. 107–111, 2015.
- [102] B. Shrestha, D. Bajracharya, A. A. Byatnal, A. Kamath, and R. Radhakrishnan, “May high MMP-2 and TIMP-2 expressions increase or decrease the aggressivity of oral cancer?,” *Pathology & Oncology Research*, vol. 23, no. 1, pp. 197–206, 2017.
- [103] A. Katayama, N. Bandoh, K. Kishibe et al., “Expressions of matrix metalloproteinases in early-stage oral squamous cell carcinoma as predictive indicators for tumor metastases and prognosis,” *Clinical Cancer Research*, vol. 10, no. 2, pp. 634–640, 2004.
- [104] F. Agha-Hosseini and I. Mirzaii-Dizgah, “Serum and saliva collagenase-3 (MMP-13) in patients with oral lichen planus and oral squamous cell carcinoma,” *Medical Journal of the Islamic Republic of Iran*, vol. 29, article 26478876, p. 218, 2015.
- [105] G. Landskron, M. De la Fuente, P. Thuwajit, C. Thuwajit, and M. A. Hermoso, “Chronic inflammation and cytokines in the tumor microenvironment,” *Journal of Immunology Research*, vol. 2014, Article ID 149185, 19 pages, 2014.
- [106] I. L. Aivaliotis, I. S. Pateras, M. Papaioannou et al., “How do cytokines trigger genomic instability?,” *BioMed Research International*, vol. 2012, Article ID 536761, 12 pages, 2012.
- [107] M. Neagu, C. Caruntu, C. Constantin et al., “Chemically induced skin carcinogenesis: updates in experimental models (review),” *Oncology Reports*, vol. 35, no. 5, pp. 2516–2528, 2016.
- [108] S. I. Grivennikov, F. R. Greten, and M. Karin, “Immunity, inflammation, and cancer,” *Cell*, vol. 140, no. 6, pp. 883–899, 2010.
- [109] Y. Sun, N. Liu, X. Guan, H. Wu, Z. Sun, and H. Zeng, “Immunosuppression induced by chronic inflammation and the progression to oral squamous cell carcinoma,” *Mediators of Inflammation*, vol. 2016, Article ID 5715719, 12 pages, 2016.
- [110] N. L. Rhodus, B. Cheng, S. Myers, L. Miller, V. Ho, and F. Ondrey, “The feasibility of monitoring NF- κ B associated cytokines: TNF- α , IL-1 α , IL-6, and IL-8 in whole saliva for the malignant transformation of oral lichen planus,” *Molecular Carcinogenesis*, vol. 44, no. 2, pp. 77–82, 2005.
- [111] M. Juretic, R. Cerovic, M. Belusic-Gobic et al., “Salivary levels of TNF- α and IL-6 in patients with oral premalignant and malignant lesions,” *Folia Biologica*, vol. 59, no. 2, pp. 99–102, 2013.
- [112] Y. S. Lisa Cheng, L. Jordan, L. M. Gorugantula, E. Schneiderman, H. S. Chen, and T. Rees, “Salivary Interleukin-6 and -8 in patients with oral cancer and patients with chronic oral inflammatory diseases,” *Journal of Periodontology*, vol. 85, no. 7, pp. 956–965, 2014.
- [113] B. Yang, L. Jia, Q. Guo, H. Ren, Y. Hu, and T. Xie, “Clinicopathological and prognostic significance of cyclooxygenase-2 expression in head and neck cancer: a meta-analysis,” *Oncotarget*, vol. 7, no. 30, pp. 47265–47277, 2016.
- [114] E. Ricciotti and G. A. FitzGerald, “Prostaglandins and inflammation,” *Arteriosclerosis, Thrombosis, and Vascular Biology*, vol. 31, no. 5, pp. 986–1000, 2011.
- [115] T. J. Li and J. Cui, “COX-2, MMP-7 expression in oral lichen planus and oral squamous cell carcinoma,” *Asian Pacific Journal of Tropical Medicine*, vol. 6, no. 8, pp. 640–643, 2013.
- [116] G. Pitiyage, W. M. Tilakaratne, M. Tavassoli, and S. Warnakulasuriya, “Molecular markers in oral epithelial dysplasia: review,” *Journal of Oral Pathology & Medicine*, vol. 38, no. 10, pp. 737–752, 2009.
- [117] M. Pandey, O. Prakash, W. S. Santhi, C. S. Soumithran, and R. M. Pillai, “Overexpression of COX-2 gene in oral cancer is independent of stage of disease and degree of differentiation,” *International Journal of Oral and Maxillofacial Surgery*, vol. 37, no. 4, pp. 379–383, 2008.
- [118] T. Chankong, P. Chotjumlong, T. Sastraruji, S. Pongsiriwet, A. Iamaroon, and S. Krisanaprakornkit, “Increased cyclooxygenase 2 expression in association with oral lichen planus severity,” *Journal of Dental Sciences*, vol. 11, no. 3, pp. 238–244, 2016.
- [119] E. Neppelberg and A. C. Johannessen, “DNA content, Cyclooxygenase-2 expression and loss of E-cadherin expression do not predict risk of malignant transformation in oral lichen planus,” *European Archives of Oto-Rhino-Laryngology*, vol. 264, no. 10, pp. 1223–1230, 2007.
- [120] S. Lysitsa, J. Samson, C. Gerber-Wicht, U. Lang, and T. Lombardi, “COX-2 expression in oral lichen planus,” *Dermatology*, vol. 217, no. 2, pp. 150–155, 2008.
- [121] S. Itoh, K. Matsui, I. Furuta, and Y. Takano, “Immunohistochemical study on overexpression of cyclooxygenase-2 in squamous cell carcinoma of the oral cavity: its importance as a prognostic predictor,” *Oral Oncology*, vol. 39, no. 8, pp. 829–835, 2003.
- [122] V. V. Sundblad, G. A. Rabinovich, V. Mathieu, and R. Kiss, “Galectins: Key Players in the Tumor Microenvironment,” in *Cancer Immunotherapy: Immune Suppression and Tumor Growth*, pp. 537–563, Academic Press, Cambridge, MA, USA, 2nd edition, 2013.
- [123] N. Rubinstein, M. Alvarez, N. W. Zwirner et al., “Targeted inhibition of galectin-1 gene expression in tumor cells results in heightened T cell-mediated rejection: a potential mechanism of tumor-immune privilege,” *Cancer Cell*, vol. 5, no. 3, pp. 241–251, 2004.
- [124] S. P. Méndez-Huergo, A. G. Blidner, and G. A. Rabinovich, “Galectins: emerging regulatory checkpoints linking tumor immunity and angiogenesis,” *Current Opinion in Immunology*, vol. 45, pp. 8–15, 2017.
- [125] S. Aggarwal, S. C. Sharma, and S. N. Das, “Galectin-1 and galectin-3: plausible tumour markers for oral squamous cell carcinoma and suitable targets for screening high-risk population,” *Clinica Chimica Acta*, vol. 442, pp. 13–21, 2015.
- [126] Y. Li, J. Feng, S. Geng et al., “The N- and C-terminal carbohydrate recognition domains of galectin-9 contribute differently to its multiple functions in innate immunity and adaptive immunity,” *Molecular Immunology*, vol. 48, no. 4, pp. 670–677, 2011.
- [127] J. M. Muniz, C. R. B. Borges, M. Beghini et al., “Galectin-9 as an important marker in the differential diagnosis between oral squamous cell carcinoma, oral leukoplakia and oral lichen planus,” *Immunobiology*, vol. 220, no. 8, pp. 1006–1011, 2015.

- [128] Y. M. Ding, J. H. Dong, L. L. Chen, and H. D. Zhang, "Increased expression of galectin-1 is associated with human oral squamous cell carcinoma development," *Oncology Reports*, vol. 21, no. 4, pp. 983–987, 2009.
- [129] A. Danguy, I. Camby, and R. Kiss, "Galectins and cancer," *Biochimica et Biophysica Acta (BBA) - General Subjects*, vol. 1572, no. 2-3, pp. 285–293, 2002.
- [130] S. Saussez, C. Decaestecker, F. Lorfevre et al., "Increased expression and altered intracellular distribution of adhesion/growth-regulatory lectins galectins-1 and -7 during tumour progression in hypopharyngeal and laryngeal squamous cell carcinomas," *Histopathology*, vol. 52, no. 4, pp. 483–493, 2008.
- [131] Y. Noda, Y. Kondo, M. Sakai, S. Sato, and M. Kishino, "Galectin-1 is a useful marker for detecting neoplastic squamous cells in oral cytology smears," *Human Pathology*, vol. 52, pp. 101–109, 2016.
- [132] H. Shiozaki, H. Oka, M. Inoue, S. Tamura, and M. Monden, "E-cadherin mediated adhesion system in cancer cells," *Cancer*, vol. 77, no. 8, pp. 1605–1613, 1996.
- [133] P. T. Nguyen, Y. Kudo, M. Yoshida, N. Kamata, I. Ogawa, and T. Takata, "N-cadherin expression is involved in malignant behavior of head and neck cancer in relation to epithelial-mesenchymal transition," *Histopathology and Histopathology*, vol. 26, no. 2, pp. 147–156, 2011.
- [134] Y. Du and H. Li, "Expression of E-cadherin in oral lichen planus," *Experimental and Therapeutic Medicine*, vol. 10, no. 4, pp. 1544–1548, 2015.
- [135] U. Sridevi, A. Jain, V. Nagalaxmi, U. V. Kumar, and S. Goyal, "Expression of E-cadherin in normal oral mucosa, in oral precancerous lesions and in oral carcinomas," *European Journal of Dentistry*, vol. 9, no. 3, pp. 364–372, 2015.
- [136] E. Neppelberg, L. L. Loro, G. Øijordsbakken, and A. C. Johannessen, "Altered CD40 and E-cadherin expression—putative role in oral lichen planus," *Journal of Oral Pathology & Medicine*, vol. 36, no. 3, pp. 153–160, 2007.



Hindawi

Submit your manuscripts at www.hindawi.com

