

Research Article

Prevalence of Gastric and Small-Intestinal Mucosal Injury in Elderly Patients Taking Enteric-Coated Aspirin by Magnetically Controlled Capsule Endoscopy

Feng Gao , Xue Chen , and Jie Zhang 

Digestive Department, Beijing An Zhen Hospital, Capital Medical University, Beijing 100029, China

Correspondence should be addressed to Jie Zhang; zhangjie4155@sina.com

Received 22 August 2019; Revised 23 September 2019; Accepted 3 October 2019; Published 5 November 2019

Academic Editor: Tatsuya Toyokawa

Copyright © 2019 Feng Gao et al. This is an open access article distributed under the Creative Commons Attribution License, which permits unrestricted use, distribution, and reproduction in any medium, provided the original work is properly cited.

Objective. To investigate aspirin-related gastric and small-intestinal mucosal injury in elderly patients by magnetically controlled capsule endoscopy (MCCE). **Methods.** Patients taking enteric-coated aspirin attending the outpatient department of Beijing Anzhen Hospital, Capital Medical University, from September 2017 to July 2019 underwent MCCE to assess injury to the gastric and small-intestinal mucosa. The patients were divided into the elderly group (age ≥ 60 years) and middle-aged group (45 years \leq age < 60 years), and their clinical data were evaluated. **Results.** Sixty-eight patients (34 per group) taking enteric-coated aspirin were recruited, and the elderly and middle-aged groups did not differ significantly in sex, history of smoking, history of alcohol consumption, body mass index, or accompanying diseases. In the elderly and middle-aged groups, the gastric Lanza scores were 2.0 (2.0, 3.0) and 2.0 (1.0, 3.0; $P = 0.192$), the numbers of patients with small-intestinal mucosal injuries (at least one erosion and/or ulcer) were 30 (88.2%) and 15 (44.1%; $P < 0.001$), the numbers of patients with more severe small-intestinal mucosal injuries (larger erosion and/or ulcer) were 11 (32.4%) and 3 (8.8%; $P = 0.033$), the numbers of patients with ileal erosion were 22 (64.7%) and 8 (23.5%; $P = 0.001$), and the durations of aspirin use were 30.0 (12.0, 120.0) and 10.5 (2.0–48.0) months ($P = 0.007$), respectively. **Conclusions.** The rate of small-intestinal mucosal injury was significantly higher in elderly than in middle-aged patients taking enteric-coated aspirin, especially the rate of ileal erosion. MCCE enables the monitoring of aspirin-related gastric and small-intestinal mucosal injury in elderly patients, which can guide treatment decision making.

1. Introduction

Aspirin inhibits platelet activation and thrombogenesis and is commonly used by patients with cardiovascular diseases [1, 2]. However, it also injures the gastrointestinal mucosa by exerting local and systemic effects, leading to erosion, ulceration, and bleeding [3, 4]. Furthermore, aspirin significantly increases the risks of gastric injury, ulceration, and serious bleeding, particularly in elderly individuals [5]. The introduction of capsule endoscopy (CE) and double-balloon enteroscopy has increased the rate of detection of aspirin-related small-intestinal mucosal injury [6–9]. The recent development of magnetically controlled capsule endoscopy (MCCE) combining examination of the upper gastrointesti-

nal tract and small intestine can detect more diagnostic yield than esophagogastroduodenoscopy alone in patients with recurrent or refractory iron deficiency anemia [10], correctly predict safe discharge for patients with acute upper gastrointestinal bleeding [11], and also enable simultaneous screening for aspirin-related gastric and small-intestinal mucosal injuries [12]. Therefore, we investigated aspirin-related gastric and small-intestinal mucosal injury in elderly patients by MCCE.

2. Materials and Methods

2.1. Ethics. The study was approved by the local Ethics Board of Beijing Anzhen Hospital, Capital Medical University.

2.2. Subject Selection. Patients taking enteric-coated aspirin who were aged 45–75 years and attended Beijing Anzhen Hospital, Capital Medical University, from September 2017 to July 2019 were enrolled. The inclusion criterion was >1 month enteric-coated aspirin use. The exclusion criteria were dysphagia, known or suspected digestive tract obstruction, fistula, stenosis, or history of gastrointestinal surgery; presence of a cardiac pacemaker or metal implant; pregnancy or mental illness; positive C13 breath test result; severe heart, lung, liver, or renal dysfunction; and a history of using drugs affecting the study within 1 month before the examination, including (a) antibiotics, (b) probiotics, (c) drugs inhibiting the secretion of gastric acid, (d) cytokines, immunosuppressants, and cytotoxic agents, (e) hormones, and (f) other types of nonsteroidal anti-inflammatory drugs (NSAIDs).

2.3. MCCE. The MCCE system was produced by Shanghai Ankon Medical Technologies Co. Ltd. (Shanghai, China) and Ankon Technologies Co. Ltd. (Wuhan, China). The capsule contains a permanent magnet that can be guided manually by a magnet robot. The procedures for data recording and downloading are similar to those for other types of capsule.

2.4. Preparation for MCCE. The subjects ate a low-residue diet for 3 days before the examination and fasted from 7 p.m. on the night before the examination. Bowel preparation involved the consumption of four boxes of polyethylene glycol electrolyte powder (PGE; Staidson Beijing Biopharmaceutical Co., Ltd.) with 3.0 L clear water on the night before the examination and on the morning of the examination. Gastric preparation involved the consumption of simethicone powder (5 g with 100 mL clear water 40 min before swallowing the capsule; Sichuan Jewelland Pharmaceutical Co., Ltd.), drinking of 300 mL clear water 30 min before swallowing the capsule, and drinking of 500 mL clear water immediately before swallowing the capsule [12].

2.5. MCCE Control Protocol. Each subject lay down on the console and swallowed the capsule. When the capsule entered the stomach, the operator controlled its position to visualize the stomach. After the capsule had entered the duodenum, the subject was permitted to leave the console and return home while wearing the check suit. The subjects returned the check suits, from which the data were exported to a computer workstation, and the images were analyzed by two experienced physicians using esNavi software [12].

2.6. Data Collection. Lanza scores for gastric mucosal injury are as follows: 0, no visible lesion; 1, mucosal erythema only; 2, 1–2 erosions; 3, 3–10 erosions; and 4, >10 erosions and/or ulcers [13]. Small-intestinal injury includes erosion and/or ulceration [14]. The controlled gastric examination time extended from the time at which the capsule entered the stomach to that at which it entered the duodenum. The small-intestinal transit time extended from the time at which the capsule entered the duodenum to that at which it entered the cecum [12].

2.7. Study Groups. The patients taking enteric-coated aspirin were divided into the elderly group (age \geq 60 years) and the middle-aged group (45 years \leq age < 60 years).

2.8. Statistical Analyses. Categorical data were compared using the chi-squared test or the Fisher exact test and presented as numbers (percentages). Normally distributed continuous data were compared using independent-sample *t*-tests and presented as means \pm standard deviations (SDs). Nonnormally distributed continuous data were compared using the Mann-Whitney *U*-test and presented as medians with interquartile ranges (IQRs). *P* values < 0.05 were considered to indicate statistical significance. Statistical analysis was performed using SPSS software (ver. 22.0; IBM Corp., Armonk, NY).

3. Results

Sixty-eight patients (34 elderly, 34 middle aged) were enrolled in this study. The two groups showed no significant difference in sex; body mass index (BMI); gastric controlled examination time; small-intestinal transit time; or history of digestive ulcer, hypertension, diabetes mellitus, coronary artery disease, atrial fibrillation, cerebral infarction, or hyperlipemia (Table 1).

The results for the elderly and middle-aged groups were as follows: gastric Lanza score, 2.0 (2.0, 3.0) and 2.0 (1.0, 3.0; $P = 0.192$); gastric larger erosion and/or ulcer, 7 (20.5%) and 6 (17.6%) cases ($P = 1.000$); small-intestinal mucosal injury (at least one erosion and/or ulcer), 30 (88.2%) and 15 (44.1%) cases ($P < 0.001$); small-intestinal mucosal injury (larger erosion and/or ulcer), 11 (32.4%) and 3 (8.8%) cases ($P = 0.033$); duration of aspirin use, 30.0 (12.0, 120.0) and 10.5 (2.0–48.0) months ($P = 0.007$); positive result of fecal occult blood test, 8.8% and 5.9% ($P = 1.000$); haemoglobin level, 140.7 \pm 12.2 g/L and 142.2 \pm 10.7 g/L ($P = 0.385$); and urea level, 5.5 \pm 1.4 mmol/L and 5.0 \pm 1.4 mmol/L ($P = 0.236$), respectively. To further study the effect of the duration of aspirin on the small-intestinal mucosal injury, patients from the elderly group were divided into short period (\leq 12 months, 10 cases) and long period (>12 months, 24 cases), and the incidences of small-intestinal mucosal injuries (erosion and/or ulcer) were 50.0% and 79.2% ($P = 0.089$). In the middle-aged group, the incidences were 23.8% and 61.5% ($P = 0.028$).

The incidence of ileal erosion in the elderly group was significantly higher than that in the middle-aged group (64.7% versus 23.5%, $P = 0.001$). There was no difference in the incidences of duodenal erosion (22.5% versus 41.2%, $P = 0.225$), duodenal ulcer (2.9% versus 8.8%, $P = 0.614$), jejunal erosion (44.1% versus 29.4%, $P = 0.314$), jejunal ulcer (11.8% versus 2.9%, $P = 0.356$), and ileal ulcer (11.8% versus 5.9%, $P = 0.673$) between the two groups. The numbers of gastric Lanza scores between the elderly and middle-aged groups were as follows: score of 1–7 and 14; score of 2–15 and 10; score of 3–9 and 4; and score of 4–3 and 6, respectively ($P = 0.286$).

TABLE 1: Demographic and clinical characteristics of patients taking enteric-coated aspirin.

Item	Elderly group <i>n</i> = 34	Middle-aged group <i>n</i> = 34	<i>P</i> value (chi-squared test, Fisher's exact test, independent bk?>samples <i>t</i> -test, or Mann-Whitney's <i>U</i> -test)
Age (mean ± SD, years)	65.5 ± 4.7	51.1 ± 5.4	<i>P</i> < 0.001
Male/female (<i>n</i>)	22/12	27/7	<i>P</i> = 0.280
BMI (mean ± SD, kg/m ²)	25.5 ± 2.7	25.8 ± 3.2	<i>P</i> = 0.711
Aspirin using period (median (IQR), month)	30.0 (12.0, 120.0)	10.5 (2.0, 48.0)	<i>P</i> = 0.007
Gastric Lanza score (median (IQR))	2.0 (2.0, 3.0)	2.0 (1.0, 3.0)	<i>P</i> = 0.192
Gastric larger erosions and/or ulcer (<i>n</i> (%))	7 (20.5)	6 (17.6)	<i>P</i> = 1.000
Gastric controlled examination time (mean ± SD, min)	40.1 ± 7.4	42.4 ± 6.9	<i>P</i> = 0.208
Small-intestinal mucosal injury (at least one erosion and/or ulcer, <i>n</i> (%))	30 (88.2)	15 (44.1)	<i>P</i> < 0.001
Small-intestinal mucosal injury (larger erosions and/or ulcer, <i>n</i> (%))	11 (32.4)	3 (8.8)	<i>P</i> = 0.033
Small intestinal transit time (mean ± SD, min)	314.5 ± 122.2	281.2 ± 86.5	<i>P</i> = 0.199
Digestive ulcer history (<i>n</i> (%))	3 (8.8)	5 (14.7)	<i>P</i> = 0.709
Hypertension (<i>n</i> (%))	23 (67.6)	21 (61.8)	<i>P</i> = 0.800
Diabetes mellitus (<i>n</i> (%))	14 (41.2)	9 (26.5)	<i>P</i> = 0.305
Coronary artery disease (<i>n</i> (%))	17 (50.0)	12 (35.3)	<i>P</i> = 0.327
Atrial fibrillation (<i>n</i> (%))	1 (2.9)	1 (2.9)	<i>P</i> = 1.000
Cerebral infarction (<i>n</i> (%))	3 (8.8)	2 (5.9)	<i>P</i> = 1.000
Hyperlipemia (<i>n</i> (%))	11 (32.4)	13 (38.)	<i>P</i> = 0.800
Positive FOBT (<i>n</i> (%))	3 (8.8%)	2 (5.9%)	<i>P</i> = 1.000
Haemoglobin (mean ± SD, g/L)	140.7 ± 12.2	142.2 ± 10.7	<i>P</i> = 0.385
Urea (mean ± SD, mmol/L)	5.5 ± 1.4	5.0 ± 1.4	<i>P</i> = 0.236

SD, standard deviation; IQR, interquartile range; BMI, body mass index; FOBT: fecal occult blood test.

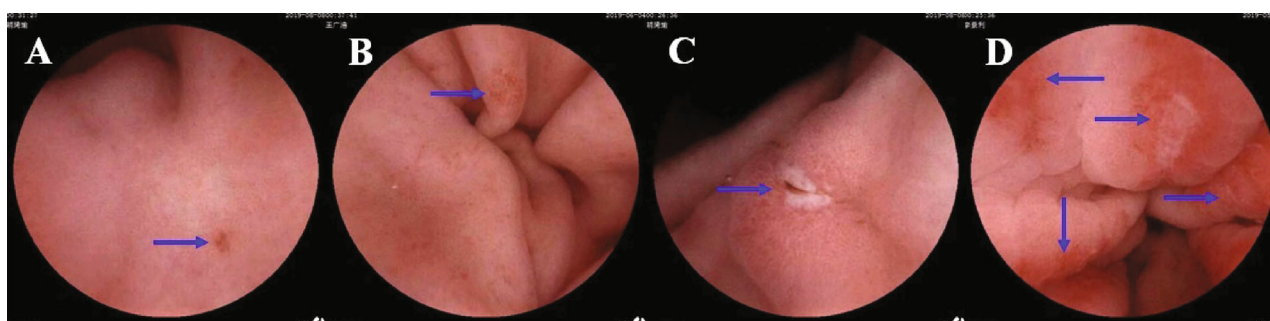

FIGURE 1: Magnetically controlled capsule endoscopic images of aspirin-related gastric mucosal injuries. Blue arrows, injuries. (a) Gastric antrum erosion. (b) Gastric antrum erosion. (c) Gastric antrum ulcer. (d) Gastric antrum ulcer and larger erosions.

Magnetically controlled capsule endoscopic images of enteric-coated aspirin-related gastric and small-intestinal mucosal injuries are presented in Figures 1 and 2.

4. Discussion

Aspirin injures the mucosa of the digestive tract by inducing local and systemic actions that result in ulceration and bleed-

ing. The incidence of gastroduodenal mucosal lesions is reportedly 48.4–63.1% versus 10.7–31.7% for gastroduodenal ulcers and 57.6% for small-intestinal mucosal lesions [3, 7]. The gastric mucosa of aging individuals and experimental animals show structural and functional abnormalities [5, 13, 14]. The gastric mucosa of elderly persons have impaired defenses, increased susceptibility to injury by a variety of noxious agents (e.g., aspirin, other NSAIDs, and ethanol),

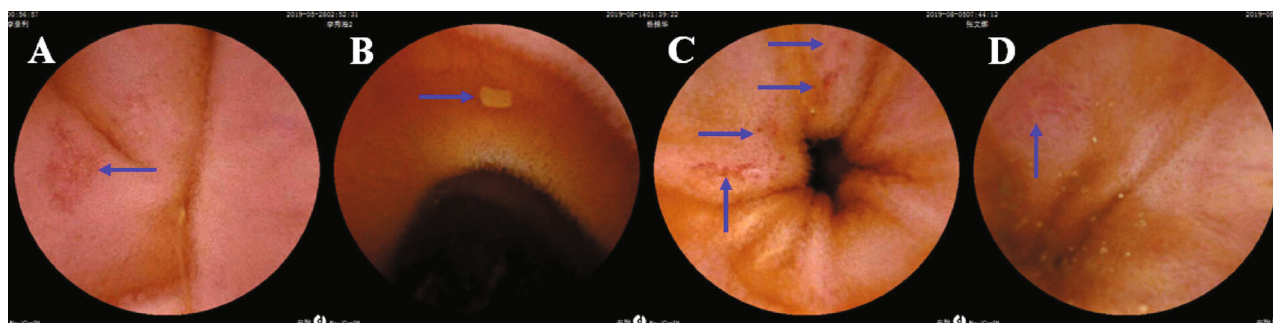

FIGURE 2: Magnetically controlled capsule endoscopic images of aspirin-related small-intestinal mucosal injuries. Blue arrows, injuries. (a) Jejunal erosion. (b) Jejunal ulcer. (c) Larger ileal erosions. (d) Ileal ulcer.

impaired angiogenesis, and delayed healing of erosions and ulcers. The mechanisms underlying these abnormalities include reduced mucosal blood flow causing hypoxia, deficiency of nerve growth factors in gastric endothelial cells, increased expression of phosphatase and tensin homolog, and reduced expression of vascular endothelial growth factor and survivin. MCCE is a new technique that enables examination of the stomach and small intestine simultaneously; it is noninvasive, comfortable, and safe; it does not require anesthesia; and it carries no risk of cross-infection [12, 15, 16]. Therefore, we investigated aspirin-related gastric and small-intestinal mucosal injuries in elderly Chinese patients by MCCE.

Among the elderly patients taking enteric-coated aspirin, 88.2% had at least one small-intestinal mucosal injury and 32.4% had larger erosions and/or ulcers. These rates were significantly higher than those of middle-aged patients, possibly due to longer durations of aspirin use by the elderly patients. The injury rates were not associated with patients' sex, BMI, histories of digestive ulcer, or accompanying diseases.

The mechanism of aspirin-related small-intestinal mucosal injury is unclear. Aspirin may reduce prostaglandin synthesis by inhibiting the activity of cyclooxygenase-1, which reduces mucous blood flow and synthesis and increases mucosal permeability, which may lead to injury of the small-intestinal mucosa. Aspirin may also destroy the integrity of intercellular junctions, increasing epithelial permeability, and injure the small-intestinal mucosa by damaging mitochondria. Aspirin may also accelerate gut mucosal invasion by bacteria by destroying the mucous layer, leading to the translocation of flora, inflammatory reaction, and injury to the small-intestinal mucosa [17–20]. In addition, older adults have altered gut microbiota compositions, which may play a key role in age-related inflammation and disease [21, 22].

The consumption of yogurt containing *Lactobacillus gasseri* twice daily for 6 weeks or *Lactobacillus casei* for 3 months was found to effectively treat aspirin-related small-bowel injury [23, 24]. In clinical practice, we have prescribed the probiotics (lactic acid bacteria capsules) for 2 months and found which probiotics can ameliorate aspirin-related small-intestinal mucosal injury in several patients, as determined by MCCE. And we are continuing a randomized controlled study of probiotics on these patients with small-intestinal mucosal injury.

The gastric Lanza score was slightly, but not significantly, higher in the elderly group than in the middle-aged group. This result may be due to the exclusion of patients taking other NSAIDs, antiplatelets, anticoagulants (e.g., warfarin), or glucocorticoids, as well as those with *Helicobacter pylori* infection, from this study.

This study has several limitations. All of the subjects were from a single center, resulting in potential selection bias, and the sample was relatively small. We plan to increase the sample size and conduct multicenter prospective studies.

The rate of small-intestinal mucosal injury was significantly higher in elderly than in middle-aged patients taking enteric-coated aspirin, especially the rate of ileal erosion. MCCE enables the monitoring of aspirin-related gastric and small-intestinal mucosal injuries in elderly patients and can guide clinical decision making.

Data Availability

Relevant raw data from this study are available upon request. Please contact the corresponding author.

Conflicts of Interest

The authors declare no competing interest.

Authors' Contributions

Feng Gao was responsible for drafting the manuscript and interpreting the data. Feng Gao and Xue Chen were responsible for data collection and analysis. Jie Zhang was responsible for the study design and revision of the manuscript.

Acknowledgments

We thank all of the subjects for their participation in this study. This work was supported by the Digestive Medical Coordinated Development Center of Beijing Hospitals Authority, project no. XXT15.

References

- [1] Chinese Expert Recommendation on Prevention of Gastrointestinal Injury Related to Antithrombotic Therapy Group, "The Chinese expert recommendation on prevention of

- gastrointestinal injury related to antithrombotic therapy,” *Zhonghua Nei Ke Za Zhi*, vol. 55, no. 7, pp. 564–567, 2016.
- [2] S. Yasuda, K. Nakao, K. Nishimura et al., “The current status of cardiovascular medicine in Japan—analysis of a large number of health records from a nationwide claim-based database, JROAD-DPC,” *Circulation Journal*, vol. 80, no. 11, pp. 2327–2335, 2016.
- [3] J. Iwamoto, Y. Saito, A. Honda, and Y. Matsuzaki, “Clinical features of gastroduodenal injury associated with long-term low-dose aspirin therapy,” *World Journal of Gastroenterology*, vol. 19, no. 11, pp. 1673–1682, 2013.
- [4] H. Hiraishi, T. Shimada, and A. Terano, “Involvement of oxidative stress in the pathogenesis of NSAID-induced gastric mucosal damage,” *Journal of Gastroenterology*, vol. 35, no. 7, pp. 567–569, 2000.
- [5] A. S. Tarnawski and A. Ahluwalia, “Increased susceptibility of aging gastric mucosa to injury and delayed healing: clinical implications,” *World Journal of Gastroenterology*, vol. 24, no. 42, pp. 4721–4727, 2018.
- [6] H. Endo, K. Hosono, M. Inamori et al., “Incidence of small bowel injury induced by low-dose aspirin: a crossover study using capsule endoscopy in healthy volunteers,” *Digestion*, vol. 79, no. 1, pp. 44–51, 2009.
- [7] H. Endo, E. Sakai, L. Taniguchi et al., “Risk factors for small-bowel mucosal breaks in chronic low-dose aspirin users: data from a prospective multicenter capsule endoscopy registry,” *Gastrointestinal Endoscopy*, vol. 80, no. 5, pp. 826–834, 2014.
- [8] W. C. Chen, K. H. Lin, Y. T. Huang et al., “The risk of lower gastrointestinal bleeding in low-dose aspirin users,” *Alimentary Pharmacology & Therapeutics*, vol. 45, no. 12, pp. 1542–1550, 2017.
- [9] H. Endo, T. Kato, E. Sakai et al., “Is a fecal occult blood test a useful tool for judging whether to perform capsule endoscopy in low-dose aspirin users with negative colonoscopy and esophagogastroduodenoscopy?,” *Journal of Gastroenterology*, vol. 52, no. 2, article 1212, pp. 194–202, 2017.
- [10] H.-L. Ching, M. F. Hale, M. Kurien et al., “Diagnostic yield of magnetically assisted capsule endoscopy versus gastroscopy in recurrent and refractory iron deficiency anemia,” *Endoscopy*, vol. 51, no. 5, pp. 409–418, 2019.
- [11] H. L. Ching, M. F. Hale, R. Sidhu, S. Beg, K. Rangunath, and M. E. McAlindon, “Magnetically assisted capsule endoscopy in suspected acute upper GI bleeding versus esophagogastroduodenoscopy in detecting focal lesions,” *Gastrointestinal Endoscopy*, vol. 90, no. 3, pp. 430–439, 2019.
- [12] X. Chen, F. Gao, and J. Zhang, “Screening for gastric and small intestinal mucosal injury with magnetically controlled capsule endoscopy in asymptomatic patients taking enteric-coated aspirin,” *Gastroenterology Research and Practice*, vol. 2018, Article ID 2524698, 6 pages, 2018.
- [13] A. Ahluwalia, M. K. Jones, N. Hoa, E. Zhu, T. Brzozowski, and A. S. Tarnawski, “Reduced NGF in gastric endothelial cells is one of the main causes of impaired angiogenesis in aging gastric mucosa,” *Cellular and Molecular Gastroenterology and Hepatology*, vol. 6, no. 2, pp. 199–213, 2018.
- [14] A. S. Tarnawski, A. Ahluwalia, and M. K. Jones, “Angiogenesis in gastric mucosa: an important component of gastric erosion and ulcer healing and its impairment in aging,” *Journal of Gastroenterology and Hepatology*, vol. 29, Supplement 4, pp. 112–123, 2014.
- [15] W.-B. Zou, X.-H. Hou, L. Xin et al., “Magnetic-controlled capsule endoscopy vs. gastroscopy for gastric diseases: a two-center self-controlled comparative trial,” *Endoscopy*, vol. 47, no. 6, pp. 525–528, 2015.
- [16] Z. Liao, X. Hou, E. Q. Lin-Hu et al., “Accuracy of magnetically controlled capsule endoscopy, compared with conventional gastroscopy, in detection of gastric diseases,” *Clinical Gastroenterology and Hepatology*, vol. 14, no. 9, pp. 1266–1273.e1, 2016.
- [17] H. Endo, E. Sakai, T. Kato et al., “Small bowel injury in low-dose aspirin users,” *Journal of Gastroenterology*, vol. 50, no. 4, pp. 378–386, 2015.
- [18] K. Takeuchi and H. Satoh, “NSAID-induced small intestinal damage—roles of various pathogenic factors,” *Digestion*, vol. 91, no. 3, article 000374106, pp. 218–232, 2015.
- [19] K. Otani, T. Tanigawa, T. Watanabe et al., “Microbiota plays a key role in non-steroidal anti-inflammatory drug-induced small intestinal damage,” *Digestion*, vol. 95, no. 1, pp. 22–28, 2017.
- [20] T. Watanabe, T. Tanigawa, Y. Nadatani et al., “Mitochondrial disorders in NSAIDs-induced small bowel injury,” *Journal of Clinical Biochemistry and Nutrition*, vol. 48, no. 2, pp. 117–121, 2011.
- [21] P. W. O’Toole and I. B. Jeffery, “Gut microbiota and aging,” *Science*, vol. 350, no. 6265, pp. 1214–1215, 2015.
- [22] T. W. Buford, “(Dis)trust your gut: the gut microbiome in age-related inflammation, health, and disease,” *Microbiome*, vol. 5, no. 1, p. 80, 2017.
- [23] T. Suzuki, A. Masui, J. Nakamura et al., “Yogurt containing *Lactobacillus gasseri* mitigates aspirin-induced small bowel injuries: a prospective, randomized, double-blind, placebo-controlled trial,” *Digestion*, vol. 95, no. 1, article 000452361, pp. 49–54, 2017.
- [24] H. Endo, T. Higurashi, K. Hosono et al., “Efficacy of *Lactobacillus casei* treatment on small bowel injury in chronic low-dose aspirin users: a pilot randomized controlled study,” *Journal of Gastroenterology*, vol. 46, no. 7, article 410, pp. 894–905, 2011.



Hindawi

Submit your manuscripts at www.hindawi.com

