

## Review Article

# Selective Inguinal Lymphadenectomy in the Treatment of Invasive Squamous Cell Carcinoma of the Vulva

**Christopher P. DeSimone, Jeffrey Elder, and John R. van Nagell Jr.**

*Division of Gynecologic Oncology, Department of Obstetrics and Gynecology, The University of Kentucky Chandler Medical Center-Markey Cancer Center, 800 Rose Street, Lexington, KY 40536-0293, USA*

Correspondence should be addressed to Christopher P. DeSimone, cpdesi00@uky.edu

Received 6 January 2011; Accepted 5 April 2011

Academic Editor: E. W. Martin

Copyright © 2011 Christopher P. DeSimone et al. This is an open access article distributed under the Creative Commons Attribution License, which permits unrestricted use, distribution, and reproduction in any medium, provided the original work is properly cited.

En bloc radical vulvectomy with bilateral inguino-femoral lymphadenectomy has now been replaced by radical wide excision and selective inguinal lymphadenectomy based on the stage and location of invasive vulvar cancer. Early stage lateral cancers can be effectively treated by radical wide excision and ipsilateral superficial inguinal lymphadenectomy. Lymph node mapping using perilesional injection of radiocolloid and blue dye may identify sentinel lymph nodes which can be removed, thereby avoiding the morbidity of full inguinal lymphadenectomy in selected patients with early stage disease.

## 1. Introduction

Although squamous cell carcinoma of the vulva is not common, it is occurring with increasing frequency in younger women, particularly in those exposed to human papilloma virus (HPV). With efforts at education, many patients are presenting with early stage disease which is amenable to surgery. This year, there will be approximately 3500 new cases of vulvar cancer in the United States, representing 5% of all gynecologic cancers [1]. The surgical management of this disease has evolved from en bloc resection of the entire vulva with bilateral superficial and deep inguino-femoral lymphadenectomy to a more conservative approach involving radical wide excision of the primary lesion and specific types of inguinal lymphadenectomy based on the stage and anatomic location of disease.

## 2. Anatomic Pathways of Spread and Staging

The lymphatic drainage of the vulva has been studied extensively and described in numerous publications [2, 3]. Generally, lateralizing lesions (>1 cm beyond the midline) drain to the ipsilateral superficial inguinal lymph nodes, whereas midline lesions can drain to either side (Figure 1). It is extremely rare for lateralizing vulvar cancers to spread to

the contralateral inguinal lymph nodes if there is no evidence of ipsilateral lymph node metastases. Likewise, it is unusual for the deep inguinal nodes (below the cribriform fascia) to be involved in the absence of superficial inguinal lymph node spread. The current International Federation of Gynecology and Obstetrics Staging System for vulvar cancer is now based on surgical findings as illustrated in Table 1 and reflects the extent and location of inguinal lymph node metastases.

## 3. Surgery of the Primary Vulvar Lesion

The Basset-Way operation which was the standard of care in the operative management of patients with vulvar cancer included the en bloc resection of the primary lesion and surrounding vulvar skin as well as the skin over both groins (Figure 2(a)) [4]. Although this procedure was curative in the majority of cases, the wound defect was significant and incisional breakdown and lymphedema of both lower extremities were common. Currently, the surgical treatment of vulvar cancer involves radical wide excision of the primary lesion and inguinal lymphadenectomy through separate groin incisions (Figure 2(b)) [5]. Heaps and colleagues [6] reported that local control of vulvar cancers could be achieved in 100% of cases provided that a 1 cm margin of normal skin was included in the surgical specimen. These

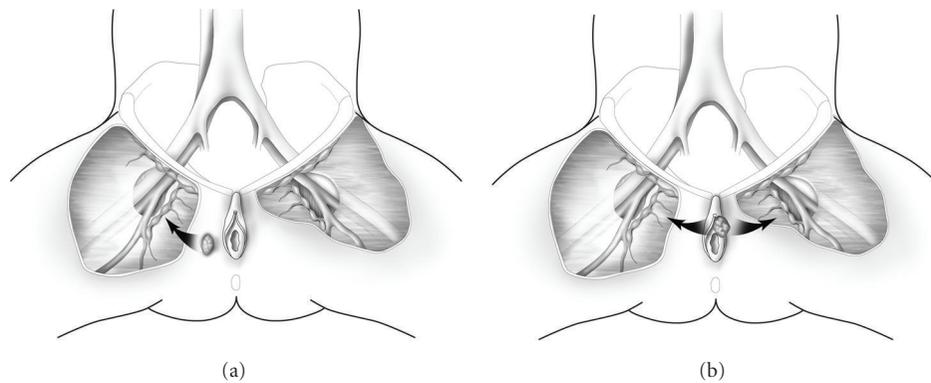

FIGURE 1: Lateral vulvar lesions >1 cm from the midline (a) spread initially to the ipsilateral superficial inguinal lymph nodes, whereas midline lesions can spread to both groins (b).

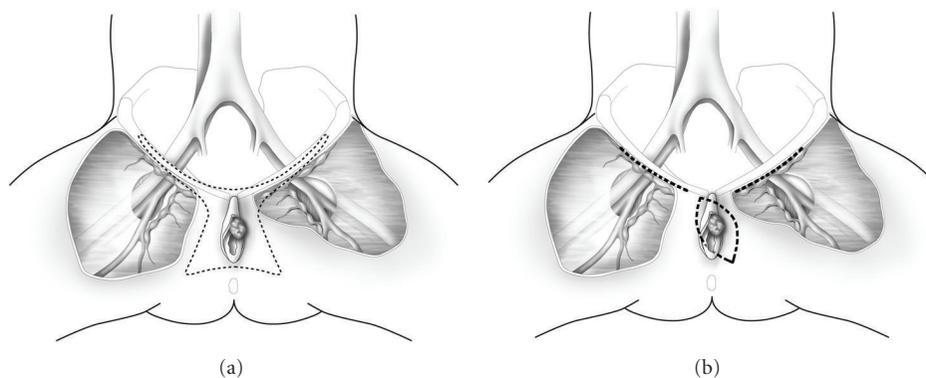

FIGURE 2: The Bassett-Way operation includes en bloc radical resection of the primary lesion and surrounding vulvar skin as well as the skin over both groins (a). Radical wide excision of the vulvar cancer includes a margin of at least 1 cm of normal skin around the entire lesion. Inguinal lymphadenectomy is performed through separate groin incisions (b).

observations were confirmed by De Hullu and coworkers [7] who reported that there was no local recurrence of T<sub>1</sub> or T<sub>2</sub> vulvar cancers when a margin of at least 8 mm normal skin was excised with the primary lesion. In contrast, patients with a margin of <8 mm had a local recurrence rate of 22%. At present, it is recommended that a margin of at least 1 cm of normal skin around the circumference of the primary vulvar lesion be included in the surgical specimen and that the underlying subcutaneous tissue be removed to the level of the perineal fascia. Inguinal lymphadenectomy is then performed through separate incisions.

#### 4. Sentinel Lymphadenectomy

Sentinel lymph node excision is now being recommended in selected patients with early stage squamous cell carcinoma as a means to avoid the operative morbidity associated with inguinofemoral lymphadenectomy [8–10]. It is estimated that only 25–30% of patients with early stage vulvar cancer have lymph node metastases, and complete inguinofemoral lymphadenectomy is associated with postoperative wound complications and lower extremity edema in 30–40% of patients [11]. Sentinel lymph node mapping using radio-labelled ultrafiltered sulfur colloid was initially reported as

a method to identify regional lymph node metastases in breast cancer [12, 13] and cutaneous melanoma [4] and has now been evaluated in patients with early stage vulvar cancer. Specifically, 1–2 mCi of radiocolloid is injected intradermally around the lesion (Figure 3), and a hand held gamma detection device is used to identify the sentinel lymph node(s). Recently, lymphoscintigraphy has been combined with intraoperative perilesional injection of isosulfan blue as a method to identify sentinel nodes in the inguinal area. Localization of the sentinel node(s) is usually apparent 5–15 minutes after injection of blue dye and 30 minutes after injection of radiocolloid. Selman and colleagues [14] performed a systematic review of the accuracy of sentinel lymph node detection in identifying inguinal lymph node metastases in vulvar cancer and reported that the combination of 99 mTc radiocolloid and isosulfan blue dye successfully detected sentinel lymph nodes in 97% of cases. It also had a negative predictive value (NPV) of 99.1%. Further analysis has indicated that sentinel lymph node mapping is most accurate in patients with early stage lateral vulvar cancers [15].

A persisting concern about sentinel lymph node mapping in vulvar cancer is the frequency of groin recurrences in patients with negative sentinel lymph nodes. In a multi-institutional observational study, Van Der Zee and coworkers

TABLE 1: FIGO staging of invasive cancer of the vulva.

|           |   |
|-----------|---|
| Stage I   | Tumor confined to the vulva   |
| IA        | Lesions $\leq 2$ cm in size confined to the vulva or perineum and with stromal invasion $\leq 1.0$ mm*, no nodal metastasis   |
| IB        | Lesions $> 2$ cm in size confined to the vulva or perineum with stromal invasion greater than 1.0 mm*, no nodal metastasis  |
| Stage II  | Tumor of any size with extension to adjacent perineal structures (1/3 lower urethra, 1/3 lower vagina, anus), no nodal metastasis   |
| Stage III | Tumor of any size with or without extension to adjacent perineal structures (1/3 lower urethra, 1/3 lower vagina, anus) with positive inguinofemoral lymph nodes                              |
| IIIA      | With 1 lymph node metastasis ( $\geq 5$ mm),  |
| IIIB      | (i) With 2 or more lymph node metastases ( $\geq 5$ mm),<br>(ii) 3 or more lymph node metastases ( $< 5$ mm)  |
| IIIC      | With positive nodes with extracapsular spread   |
| Stage IV  | Tumor invades other regional (2/3 upper urethra, 2/3 upper vagina) or distant structures  |
| IVA       | Tumor invades any of the following:<br>(i) Upper urethra and/or vaginal mucosa, bladder mucosa, rectal mucosa, or fixed to pelvic bone,<br>(ii) Fixed or ulcerated inguinofemoral lymph nodes |
| IVB       | Any distant metastasis including pelvic lymph nodes   |

\*The depth of invasion is defined as the measurement of the tumor from the epithelial-stromal junction of the adjacent most superficial dermal papilla to the deepest point of invasion.

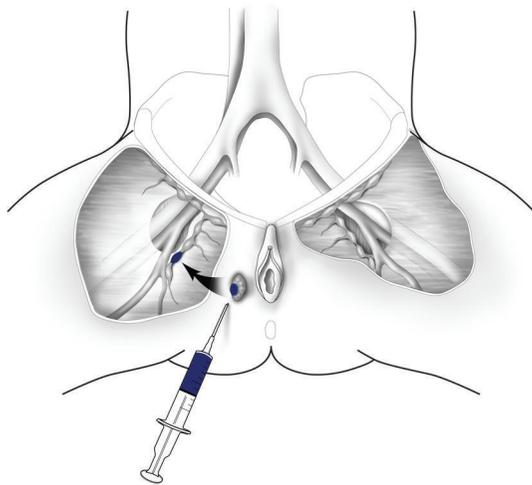

FIGURE 3: Sentinel lymph node mapping. Sentinel lymph nodes are localized by perilesional injection of  $99\text{mTc}$  radiocolloid and isosulfan blue dye.

[10] performed the sentinel node procedure in 623 groins of 403 assessable patients. Two hundred fifty-nine patients with unifocal vulvar cancers  $< 4$  cm diameter and negative sentinel nodes were followed without additional therapy for a median of 35 months. Six groin recurrences (2.3%) were observed, and the 3-year survival of these patients was 97%. Importantly, both short-term morbidity and long-term morbidity

of patients having sentinel node excision were significantly reduced when compared to that of women undergoing complete inguinofemoral lymphadenectomy. These authors concluded that sentinel node dissection, performed by a quality-controlled multidisciplinary team, should be offered to selected patients with early stage vulvar cancer as a means to avoid the postoperative morbidity associated with inguinofemoral lymphadenectomy.

There is a definite learning curve in the performance and interpretation of lymph node mapping, and it is recommended that a multidisciplinary group within each institution perform sentinel node mapping in at least 10–20 cases before it becomes an accepted procedure [10, 16]. If sentinel lymph nodes cannot be identified by mapping or if there is uncertainty concerning interpretation of findings, a superficial inguinal lymphadenectomy should be performed.

Patients with a positive sentinel node should undergo a full inguinofemoral lymphadenectomy followed by postoperative radiation therapy to the involved groin and pelvis. However, if the sentinel lymph nodes identified by mapping are histologically negative after review by an experienced multidisciplinary team, no further treatment is indicated.

It should be emphasized that optimal candidates for sentinel lymph node mapping are patients who have lateral  $T_1$  or  $T_2$  unifocal vulvar cancers  $< 4$  cm diameter with nonpalpable groin nodes [10]. This procedure is less accurate in patients with midline vulvar lesions or those with advanced stage disease and clinically palpable inguinal nodes [17].

## 5. Superficial Inguinal Lymphadenectomy

Many surgeons concerned about the accuracy of sentinel lymph mapping have elected to perform superficial inguinal lymphadenectomy as the treatment of choice in patients with early stage vulvar cancer, believing that the superficial inguinal nodes are themselves “sentinel nodes.” Specifically, all inguinal lymph nodes above the cribriform fascia are removed en bloc (Figure 4). Approximately 8–10 lymph nodes are excised, and the saphenous vein is preserved in order to decrease the frequency of postoperative lower extremity lymphedema [18, 19]. Berman and coworkers [20] reported the outcomes of 50 patients with  $T_1$  vulvar cancers  $< 1$  cm diameter with stromal invasion  $> 5$  mm who underwent radical wide excision and superficial inguinal lymphadenectomy. Women with positive superficial inguinal nodes underwent deep inguinal lymphadenectomy and radiation, whereas patients with negative superficial inguinal nodes received no further treatment. There were no isolated groin recurrences noted during a follow-up period of 36 months. Importantly, only 1 patient died of recurrent cancer, and wound complications were observed in only 12% of patients. These authors concluded that radical wide excision of the primary lesion and superficial inguinal lymphadenectomy was the treatment of choice for most women with early stage vulvar cancer and no evidence of enlarged inguinal lymph nodes on clinical examination. A persisting concern of this approach has been a significant but low incidence of groin recurrence in patients with negative superficial inguinal lymph nodes at the time of

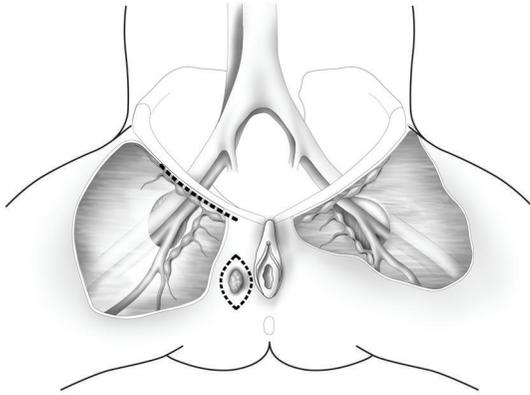

FIGURE 4: Radical wide excision and ipsilateral superficial inguinal lymphadenectomy is performed for lateral T<sub>1</sub> or T<sub>2</sub> vulvar cancers. All lymph nodes above the cribriform fascia are removed and the saphenous vein is preserved.

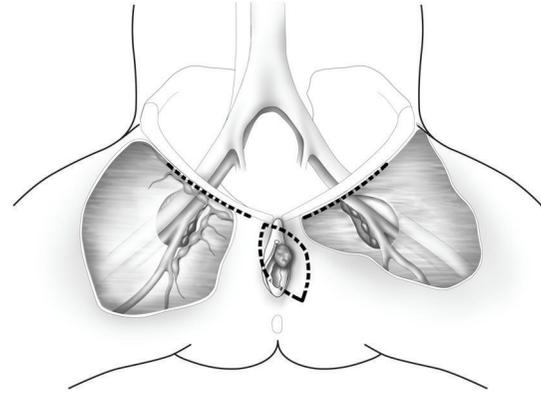

FIGURE 5: Radical wide excision and bilateral inguinofemoral lymphadenectomy is performed for midline vulvar cancers. This illustration depicts the right superficial inguinal lymph nodes and the left deep femoral lymph nodes which are seen along the medial aspect of the fossa ovalis.

lymphadenectomy. Two investigators have reported a 4–7% incidence of subsequent ipsilateral groin failure after negative primary superficial groin dissection [21, 22]. This is worrisome since the majority of patients with groin recurrence died of their disease. However, these studies were retrospective and in one series [21] the anatomic location of the primary vulvar lesion was not reported. In the most recent investigation [22], vulvar cancers that recurred in the groin after negative superficial inguinal lymphadenectomy were central periclitoral lesions and the number of lymph nodes removed was small (~3 per groin). Therefore, these authors recommend superficial inguinal lymphadenectomy as the initial surgical approach in patients with lateral Stage I or Stage II vulvar cancers provided that an adequate number of superficial inguinal lymph nodes (8–10) are removed [22]. Currently, superficial inguinal lymphadenectomy should be considered only in patients with lateral T<sub>1</sub> and T<sub>2</sub> vulvar cancers having >1 mm stromal invasion and no clinical evidence of enlarged groin nodes.

## 6. Deep Inguinal Lymphadenectomy

Anatomic studies have indicated that some superficial inguinal nodes may be located within the interstices of the cribriform fascia and could be missed by purely superficial inguinal lymphadenectomy [23]. Therefore, some surgeons choose to perform deep inguinal lymphadenectomy routinely at the time of superficial inguinal lymphadenectomy. The deep femoral lymph nodes are always located within the opening of the fossa ovalis medial to the femoral vein, and no lymph nodes are distal to the lower margin of the fossa ovalis or lateral to the femoral vein (Figure 5). For this reason, incision of the deep fascia of the adductor canal and dissection of the femoral vessels, sometimes performed as part of this procedure, are unnecessary. This is important since deep fascial incision and stripping of the femoral vessels is associated with postoperative wound breakdown, lymphocyst formation, and lower extremity edema in up to 40% of cases [11, 24].

At one time, patients with positive superficial or deep inguinal nodes were treated by pelvic lymphadenectomy. However, a prospective trial conducted by the Gynecologic Oncology Group showed that patients with inguinal lymph node metastasis at the time of groin dissection who were treated by postoperative inguinal and pelvic radiation had a significant survival advantage when compared to similar patients treated by pelvic lymphadenectomy [25]. Patients in the radiation therapy arm received 45–50 Gy to the involved groin and pelvis, whereas patients randomized to pelvic lymphadenectomy underwent a standard extraperitoneal excision of the obturator, external iliac, internal iliac, and common iliac lymph nodes. This trial showed a statistically significant survival advantage to patients in the radiation therapy arm (68% versus 54% observed survival) on interim analysis [26]. Therefore, most vulvar cancer patients with positive superficial or deep inguinal lymph node metastases at the time of inguinal lymphadenectomy are treated now by postoperative radiation to the involved groin and pelvis.

## 7. Unilateral versus Bilateral Inguinal Lymphadenectomy

Anatomic studies have confirmed that efferent lymphatics from the lateral vulva drain initially to the ipsilateral superficial inguinal lymph nodes [2, 27]. Likewise, lateral vulvar cancers (>1 cm beyond the midline) do not spread to the contralateral inguinal lymph nodes without first involving the ipsilateral inguinal nodes [27, 28]. These anatomic observations have led to clinical trials evaluating the efficacy of radical wide excision and ipsilateral inguinal lymphadenectomy in the treatment of lateral vulvar cancers. DeSimone and coworkers [29], for example, treated 122 patients with lateral T<sub>1</sub> or T<sub>2</sub> vulvar cancers by radical vulvectomy ( $N = 60$ ) or radical wide excision ( $N = 62$ ) and bilateral inguinal lymphadenectomy. Twenty-six patients (21%) had ipsilateral inguinal lymph node metastases, but

there were no cases of spread to the contralateral inguinal lymph nodes. Patients with positive inguinal nodes were treated by postoperative radiation therapy to the involved groin and pelvis. All patients in the study were followed periodically by clinical examinations 10–195 months (mean 59 months) after treatment. Eighteen patients (15%) developed recurrent vulvar cancer—13 to the ipsilateral vulvar skin, 2 to the ipsilateral groin, and 3 to the lung. There were no recurrences to the contralateral vulvar skin or groin. Likewise, there was no difference in the local recurrence rate of patients treated by radical vulvectomy versus those treated by radical wide excision. The 5-year disease-free survival was 98% for patients with T<sub>1</sub> lesions and 93% for patients with T<sub>2</sub> lesions. These authors concluded that women with lateral T<sub>1</sub> and T<sub>2</sub> vulvar cancers could be treated effectively by radical wide excision and ipsilateral inguinal lymphadenectomy.

There is still some controversy concerning the performance of routine contralateral inguino-femoral lymphadenectomy in patients with lateral vulvar cancers and positive ipsilateral inguinal nodes. Isolated reports have indicated that contralateral inguinal lymph node metastases can occur in these patients. However, the frequency of contralateral spread in these patients is extremely low, and the risk of contralateral inguinal lymphadenectomy may outweigh its benefits, particularly if only a small number of ipsilateral nodes are positive.

All vulvar cancers located within 1 cm of midline structures (clitoris, vagina, or anus) have the potential to spread to both groins, and should be treated by radical wide excision and bilateral inguino-femoral lymphadenectomy.

## 8. Summary

The Bassett-Way operation, which emphasized en bloc resection of the vulva and both groins, has been replaced by radical wide excision and selective inguinal lymphadenectomy through separate groin incisions. The specific type of inguinal lymphadenectomy indicated depends on the stage and location of each cancer. Early stage lateral vulvar cancers can be treated safely by radical wide excision and ipsilateral superficial inguinal lymphadenectomy, whereas central vulvar cancers require bilateral inguinal lymphadenectomy. Deep inguinal lymphadenectomy, which involves surgical removal of the deep femoral nodes, is indicated in patients with centrally located early stage vulvar cancers, advanced stage vulvar cancers, and in patients with positive superficial inguinal lymph nodes. The deep femoral lymph nodes are always located medial to the femoral vein and can be removed without incising the deep fascia or dissecting the femoral vessels. Sentinel lymph node mapping should be offered to select patients with early stage lateral vulvar cancers as a means to avoid the postoperative morbidity associated with full inguino-femoral lymphadenectomy.

## References

- [1] A. Jemal, R. Siegel, E. Ward, Y. Hao, J. Xu, and M. J. Thun, "Cancer statistics, 2009," *CA: Cancer Journal for Clinicians*, vol. 59, no. 4, pp. 225–249, 2009.
- [2] A. A. Plentl and E. A. Friedman, *Lymphatic System of the Female Genitalia: The Morphologic Basis of Oncologic Diagnosis and Therapy*, Saunders, Philadelphia, Pa, USA, 1971.
- [3] D. C. Figge, H. K. Tamimi, and B. E. Greer, "Lymphatic spread in carcinoma of the vulva," *American Journal of Obstetrics and Gynecology*, vol. 152, no. 4, pp. 387–394, 1985.
- [4] S. Way, "Carcinoma of the vulva," *American Journal of Obstetrics and Gynecology*, vol. 79, pp. 692–697, 1960.
- [5] N. F. Hacker, R. S. Leuchter, J. S. Berek, T. W. Castaldo, and L. D. Lagasse, "Radical vulvectomy and bilateral inguinal lymphadenectomy through separate groin incisions," *Obstetrics and Gynecology*, vol. 58, no. 5, pp. 574–579, 1981.
- [6] J. M. Heaps, Y. S. Fu, F. J. Montz, N. F. Hacker, and J. S. Berek, "Surgical-pathologic variables predictive of local recurrence in squamous cell carcinoma of the vulva," *Gynecologic Oncology*, vol. 38, no. 3, pp. 309–314, 1990.
- [7] J. A. De Hullu, H. Hollema, S. Lolkema et al., "Vulvar carcinoma: the price of less radical surgery," *Cancer*, vol. 95, no. 11, pp. 2331–2338, 2002.
- [8] J. A. De Hullu, H. Hollema, D. A. Piers et al., "Sentinel lymph node procedure is highly accurate squamous cell carcinoma of the vulva," *Journal of Clinical Oncology*, vol. 18, no. 15, pp. 2811–2816, 2000.
- [9] R. G. Moore, K. Robison, A. K. Brown et al., "Isolated sentinel lymph node dissection with conservative management in patients with squamous cell carcinoma of the vulva: a prospective trial," *Gynecologic Oncology*, vol. 109, no. 1, pp. 65–70, 2008.
- [10] A. G. J. Van Der Zee, M. H. Oonk, J. A. De Hullu et al., "Sentinel node dissection is safe in the treatment of early-stage vulvar cancer," *Journal of Clinical Oncology*, vol. 26, no. 6, pp. 884–889, 2008.
- [11] K. N. Gaarenstroom, G. G. Kenter, J. B. Trimpos et al., "Post-operative complications after vulvectomy and inguino-femoral lymphadenectomy using separate groin incisions," *International Journal of Gynecological Cancer*, vol. 13, no. 4, pp. 522–527, 2003.
- [12] T. Kim, A. E. Giuliano, and G. H. Lyman, "Lymphatic mapping and sentinel lymph node biopsy in early-stage breast carcinoma: a metaanalysis," *Cancer*, vol. 106, no. 1, pp. 4–16, 2006.
- [13] R. E. Mansel, L. Fallowfield, M. Kissin et al., "Randomized multicenter trial of sentinel node biopsy versus standard axillary treatment in operable breast cancer: the ALMANAC trial," *Journal of the National Cancer Institute*, vol. 98, no. 9, pp. 599–609, 2006.
- [14] T. J. Selman, D. M. Luesley, N. Acheson, K. S. Khan, and C. H. Mann, "A systematic review of the accuracy of diagnostic tests for inguinal lymph node status in vulvar cancer," *Gynecologic Oncology*, vol. 99, no. 1, pp. 206–214, 2005.
- [15] C. Louis-Sylvestre, E. Evangelista, F. Leonard, E. Itti, M. Meignan, and B. J. Paniel, "Sentinel node localization should be interpreted with caution in midline vulvar cancer," *Gynecologic Oncology*, vol. 97, no. 1, pp. 151–154, 2005.
- [16] C. F. Levenback, "How safe is sentinel lymph node biopsy in patients with vulvar cancer?" *Journal of Clinical Oncology*, vol. 26, no. 6, pp. 828–829, 2008.
- [17] M. Frumovitz, P. T. Ramirez, G. Tortolero-Luna et al., "Characteristics of recurrence in patients who underwent lymphatic mapping for vulvar cancer," *Gynecologic Oncology*, vol. 92, no. 1, pp. 205–210, 2004.
- [18] S. C. Plaxe, P. S. Braly, and P. R. Dottino, "A simplified approach to superficial inguinal dissection with sparing of the saphenous vein in patients with carcinoma of the vulva,"

- Surgery Gynecology and Obstetrics*, vol. 176, no. 3, pp. 295–296, 1993.
- [19] S. H. Zhang, A. K. Sood, J. I. Sorosky, B. Anderson, and R. E. Buller, “Preservation of the saphenous vein during inguinal lymphadenectomy decreases morbidity in patients with carcinoma of the vulva,” *Cancer*, vol. 89, no. 7, pp. 1520–1525, 2000.
- [20] M. L. Berman, J. T. Soper, W. T. Creasman, G. T. Olt, and P. J. SiSaia, “Conservative surgical management of superficially invasive stage I vulvar carcinoma,” *Gynecologic Oncology*, vol. 35, no. 3, pp. 352–357, 1989.
- [21] M. E. Gordinier, A. Malpica, T. W. Burke et al., “Groin recurrence in patients with vulvar cancer with negative nodes on superficial inguinal lymphadenectomy,” *Gynecologic Oncology*, vol. 90, no. 3, pp. 625–628, 2003.
- [22] T. O. Kirby, R. P. Rocconi, T. M. Numnum et al., “Outcomes of stage I/II vulvar cancer patients after negative superficial inguinal lymphadenectomy,” *Gynecologic Oncology*, vol. 98, no. 2, pp. 309–312, 2005.
- [23] C. N. Hudson, H. Shulver, and D. C. Lowe, “The surgery of ‘inguino-femoral’ lymph nodes: is it adequate or excessive?” *International Journal of Gynecological Cancer*, vol. 14, no. 5, pp. 841–845, 2004.
- [24] N. Gould, S. Kamelle, T. Tillmanns et al., “Predictors of complications after inguinal lymphadenectomy,” *Gynecologic Oncology*, vol. 82, no. 2, pp. 329–332, 2001.
- [25] F. B. Stehman, B. N. Bundy, G. Thomas et al., “Groin dissection versus groin radiation in carcinoma of the vulva: a Gynecologic Oncology Group study,” *International Journal of Radiation Oncology Biology Physics*, vol. 24, no. 2, pp. 389–396, 1992.
- [26] C. Kunos, F. Simpkins, H. Gibbons, C. Tian, and H. Homesley, “Radiation therapy compared with pelvic node resection for node-positive vulvar cancer: a randomized controlled trial,” *Obstetrics and Gynecology*, vol. 114, no. 3, pp. 537–546, 2009.
- [27] H. D. Homesley, B. N. Bundy, A. Sedlis et al., “Assessment of current International Federation of Gynecology and Obstetrics staging of vulvar carcinoma relative to prognostic factors for survival (A Gynecologic Oncology Group Study),” *American Journal of Obstetrics and Gynecology*, vol. 164, no. 4, pp. 997–1004, 1991.
- [28] S. J. Andrews, B. T. Williams, P. D. DePriest et al., “Therapeutic implications of lymph nodal spread in lateral T<sub>1</sub> and T<sub>2</sub> squamous cell carcinoma of the vulva,” *Gynecologic Oncology*, vol. 55, no. 1, pp. 41–46, 1994.
- [29] C. P. DeSimone, J. S. Van Ness, A. L. Cooper et al., “The treatment of lateral T<sub>1</sub> and T<sub>2</sub> squamous cell carcinomas of the vulva confined to the labium majus or minus,” *Gynecologic Oncology*, vol. 104, no. 2, pp. 390–395, 2007.



**Hindawi**  
Submit your manuscripts at  
<http://www.hindawi.com>

