

## Review Article

# Atypical Ductal Hyperplasia at the Margin of Lumpectomy Performed for Early Stage Breast Cancer: Is there Enough Evidence to Formulate Guidelines?

Jennifer L. Baker,<sup>1</sup> Farnaz Hasteh,<sup>2</sup> and Sarah L. Blair<sup>3</sup>

<sup>1</sup>Division of General Surgery, Department of Surgery, UCSD Medical Center, University of California, San Diego, CA 92103, USA

<sup>2</sup>Division of Surgical Pathology and Cytopathology, Department of Pathology, UCSD Medical Center, University of California, San Diego, CA 92093, USA

<sup>3</sup>Division of Surgical Oncology and Breast Surgery, Department of Surgery, UCSD Moores Cancer Center, University of California, San Diego, CA 92093, USA

Correspondence should be addressed to Sarah L. Blair, slblair@ucsd.edu

Received 10 August 2012; Accepted 29 October 2012

Academic Editor: Sheldon Marc Feldman

Copyright © 2012 Jennifer L. Baker et al. This is an open access article distributed under the Creative Commons Attribution License, which permits unrestricted use, distribution, and reproduction in any medium, provided the original work is properly cited.

**Background.** Negative margins are associated with a reduced risk of ipsilateral breast tumor recurrence (IBTR) in women with early stage breast cancer treated with breast conserving surgery (BCS). Not infrequently, atypical ductal hyperplasia (ADH) is reported as involving the margin of a BCS specimen, and there is no consensus among surgeons or pathologists on how to approach this diagnosis resulting in varied reexcision practices among breast surgeons. The purpose of this paper is to establish a reasonable approach to guide the treatment of ADH involving the margin after BCS for early stage breast cancer. **Methods.** the published literature was reviewed using the PubMed site from the US National Library of Medicine. **Conclusions.** ADH at the margin of a BCS specimen performed for early stage breast cancer is a controversial pathological diagnosis subject to large interobserver variability. There is not enough data evaluating this diagnosis to change current practice patterns; however, it is reasonable to consider reexcision for ADH involving a surgical margin, especially if it coexists with low grade DCIS. Further studies with longer followup and closer attention to ADH at the margin are needed to formulate treatment guidelines.

## 1. Introduction

Breast conserving surgery (BCS) is a widely accepted treatment option for early-stage breast cancer based on several prospective, randomized trials that demonstrate equivalent survival after BCS compared to that after mastectomy [1–7]. The recent 20-year followup of the NSABP B-06 trial recognizes an increased risk of ipsilateral breast tumor recurrence (IBTR) after BCS; however, this risk is decreased with the addition of whole breast irradiation and obtaining negative margins [1]. While the validation of BCS requires that a negative margin be obtained, there is still no consensus definition of what constitutes an adequate negative margin width resulting in marked variation in BCS reexcision practices among surgeons [8–10]. While all agree it is not appropriate to have tumor cells involving the inked

margin, there is no compelling or consistent evidence to indicate how widely free a margin should be [11–15]. Accordingly, margin width alone may not be sufficient to prove adequacy of excision and qualitative and quantitative pathologic characteristics of the cells within the margins may be important to consider [16]. One of those factors is proliferative lesions and in particular atypical ductal hyperplasia (ADH) at the margin of BCS specimens [17]. Interestingly, despite the high volume of studies investigating the question of adequate margin width, there is a paucity of studies that address the pathological characteristics of the cells within the margin. Not surprisingly, in the setting of no evidence-based guidelines, neither pathologists nor surgeons know what to do with the diagnosis of ADH involving a margin of a BCS specimen performed for early-stage breast cancer [18–20]. The purpose of this paper is to address

the significance of a diagnosis of ADH at the margin and evaluate if there is evidence to guide the surgical decision for reexcision.

## 2. Methods

We searched the PubMed database for studies evaluating atypical ductal hyperplasia published in English with no date range qualification. We searched Medical Subject Headings (MESH), titles, and abstracts for the terms atypical ductal hyperplasia (ADH), breast conserving therapy (BCS), ADH at margin, proliferative lesion of the breast, ipsilateral breast tumor recurrence (IBTR). All major studies evaluating margin status and IBTR after BCS were evaluated for purposeful attention to ADH at the margin.

## 3. Results

**3.1. Atypical Ductal Hyperplasia: A Histopathologic Prospective.** Atypical ductal hyperplasia (ADH) is an atypical proliferative lesion that falls in between the continuum from normal hyperplasia to low grade ductal carcinoma in situ (LG-DCIS). There is currently no general agreement on quantitative versus morphologic criteria to separate ADH from DCIS. However, some define ADH as the cells with morphologic characteristics of LG-DCIS (i.e., a cribriform or micropapillary proliferation of uniform cells with low-grade nuclei) with partial involvement of the terminal duct lobular unit (TDLU) or involvement in less than 2 separate duct spaces or less than 2 mm in aggregate diameter [17, 24–26]. This is a purely quantitative and not a biologic distinction [27, 28], and as such it can be a subjective diagnosis in practice. A recent review acknowledged differentiation between ADH and LG DCIS is one of the most challenging areas in diagnostic pathology [28]. Consequently, the diagnosis has proven vulnerable to a large interobserver variability even between highly trained breast pathologists in optimal conditions as demonstrated in multiple studies [18, 21–23]. Table 1 demonstrates the differing rates of agreement between pathologists observed in 3 well-known studies that investigated concordance rates among pathologists interpreting proliferative lesions. Rosai [21] and Jain et al. [23] found complete agreement amongst pathologists deciphering ADH from DCIS only 0% and 32% of the time, respectively. Schnitt et al. [22] found slightly improved agreement after diagnostic criteria for proliferative lesions was provided to the pathologists prior to slide interpretation, but still only found all pathologists agreed <60% of the time when diagnosing a lesion as DCIS versus ADH. A recent study by Ghofrani et al. [18] is consistent with this phenomenon. They sent a single diagram depicting a partially involved duct adjacent to unequivocal DCIS to 230 pathologists known for their expertise in breast pathology and asked them to interpret the diagrammatic representation. When looking at the exact same lesion, 56.5% of the pathologists considered it ADH and 43.5% interpreted it as DCIS.

**3.2. Significance of ADH.** It is well established in the literature and in practice that the diagnosis of ADH on core needle biopsy (CNB) necessitates a subsequent excisional biopsy [19]. This recommendation is based on the difficult pathologic distinction between ADH and LG DCIS especially in settings of small tissue samples, and also the fact that ADH on CNB is associated with a high degree of upstaging to *in situ* and invasive cancer on subsequent excisions at published rates varying between 24 and 45% [29]. Historically, ADH was considered only a risk factor of subsequent cancer conferring a 4-5x increased risk of invasive carcinoma in either breast [30]; however, recent studies have challenged this and provided some genetic and molecular evidence that ADH is a precursor to a low grade cancer [27, 31]. When ADH is diagnosed in the setting of a known DCIS or invasive, some pathologists report it as a distinct lesion from ADH diagnosed independent of a neoplastic lesion. In a study by Lennington et al. [32] that investigated patterns of DCIS, the authors found that ADH associated with DCIS located at the periphery of the lesion; thus, indicating that when ADH is at the margin of a BCS specimen, it likely represents the most peripheral extent of the neoplastic lesion. Goldstein agrees with this concept when he describes a foci of ADH identified near the margin of an excision specimen for DCIS or invasive carcinoma represents partial involvement of lobules by intraluminal neoplastic cells and is the farthest tentacular extension of low-grade intraductal carcinoma [17].

**3.3. ADH at the Margin of a BCS Specimen for Early Stage Breast Cancer: Current Trends among Surgeons and Pathologists.** Nizre et al. [19] conducted an important survey capturing the current management of breast borderline lesions. The survey was sent to members of the American Society of Breast Surgeons (ASBS). Responses from 477 surgeons were received and analyzed. Importantly, 337 of the respondents dedicated more than 50% of their practice to breast surgery and 50% were from academic, cancer center, or dedicated breast centers. When asked about how to manage a diagnosis of ADH within 1 mm of a BCS specimen, 61% favored no further surgery while 30% recommended selective reexcision. Interestingly, the amount of training affected response tendencies towards no further surgery. For example, among surgeons practicing at a cancer center, 80% would recommend no further surgery, 20% would recommend selective reexcision, and 0% recommended routine reexcision when ADH involved the margin. This is compared to private practice where 54% would recommend no further surgery, 40% would selectively reexcise, and 5% would routinely reexcise. This difference between groups was found to be statistically significant and the same significant trend favoring not to reexcise was seen amongst surgeons participating in weekly tumor boards and those trained in surgical oncology. Another questionnaire study involving 200 breast surgeons in the United Kingdom showed less variation in surgeon practices with 91% of respondents favoring no further surgery if there was ADH at the margin of excision, but both invasive and *in situ* disease were 10 mm clear of the margin [20].

TABLE 1: Interobserver variability among pathologists in cases of borderline ductal proliferative lesions.

Investigator	no. of pathologists/no. of slides reviewed	Concordance rates (%)
Rosai [21]	6/24	5/5 agreed 0%
		4/5 agreed 20%
		3/5 agreed 50%
Schnitt et al. [22]*	5/10	6/6 agreed 58%
		5/6 agreed 71%
		4/6 agreed 92%
Jain et al. [23]	9/81	9/9 agreed 32%
		8/9 agreed 52%
		7/9 agreed 63%

\*Standardized criteria and formal education differentiating proliferative lesions provided to pathologist prior to reviewing slides.

TABLE 2: Atypical ductal hyperplasia (ADH) and ipsilateral breast tumor recurrence (IBTR).

Investigator	no. BCS specimens	no. lumpectomy + for ADH	IBTR ADH (+) no. (%)	IBTR in ADH (-) no. (%)	Median Followup (years)
Goldstein et al. [33]	94	54	3/54 (5.6)'	0/36 (0)''	6.5
Fowble et al. [34]	460	99†	1/99 (1.0)	17/329 (5.2)	4.8
Greene et al. [35]	155*	87	0/87 (0%)**	1/68 (1.5)**	2.2

'ADH (+) at margin more recurrence than ADH (-) at margin  $P < 0.01$ .

''Represents lesions negative for both ADH and COL.

†ADH involved somewhere in specimen, not specifically involving margin.

\*Lumpectomy performed for ADH, no malignancy in original specimen.

\*\*denotes malignancy development and not recurrence as initial lumpectomy was negative for malignancy.

There is a large practice variation amongst American pathologists as well as demonstrated in the study conducted by Ghofrani et al. [18], which was described earlier in our paper. In addition to classifying the proliferative lesion adjacent to DCIS as ADH or DCIS, the pathologists were also asked what to do with the lesion if it involved the margin of a BCS specimen. Regardless of whether the responders diagnosed the lesion as ADH or DCIS, the final impact on management was that 50.4% would recommend to reexcise based on the lesion being present at the margin while 47% would not reexcise. Of those that considered the lesion ADH, 37.7% recommended reexcision while only 28% of those who considered the lesion DCIS recommended to reexcise.

**3.4. Studies Evaluating ADH at the Margin of BCS Specimens.** There is a paucity of studies evaluating ADH at BCS margins. Only two studies were found in the literature that directly addressed the issue and they came to disagreeing conclusions. One study reported compelling evidence for reexcision if ADH involved the margin. It was a retrospective review at a single institution (Mt Sinai Medical Center, New York) that spanned 6 years (2000–2006) and sought to determine the rate of residual disease when reexcision was performed for ADH involving the margin of lumpectomies performed for ADH or early stage breast cancer [36]. They identified 44 lumpectomy specimens performed for ADH or early stage breast cancer where ADH involved the margin (at or within 1 mm). 27 of the 44 cases underwent reexcision

and of the 27 that underwent reexcision and 26% had either DCIS or invasive disease. They included the diagnosis of the original lumpectomy to evaluate the rates of residual disease based on lumpectomy for ADH versus DCIS versus invasive disease. There were 7 lumpectomies for DCIS reexcised for ADH involving the margin and of those, 2 reexcision specimens had residual ADH (28.6%) and 4 had residual DCIS (57%). There were 2 lumpectomies for invasive disease reexcised for ADH involving the margin and both specimens had residual ADH, but no DCIS or invasive disease identified on reexcision specimens. Despite the small study sample, they concluded that ADH at the margin of a lumpectomy specimen is associated with a high rate of residual ADH or cancer, and they recommend reexcision in all patients with ADH involving the margin.

A different study by Goldstein et al. [33] investigated whether ADH involving the margin of a BCS specimen predicted IBTR. He retrospectively reviewed the slides of 94 patients treated with local excision followed by radiation with particular attention to the presence of ADH at the margins on the slides of final excision specimen. At a median followup of 78 months, true recurrence (defined as recurring in the same area as the original lumpectomy) developed in 6 patients. DCIS and ADH within .2 cm of the margin was associated with recurrence, but there was no association with recurrence when ADH appeared alone. Importantly, all 6 true recurrences occurred in cases where either ADH alone, DCIS + ADH, or DCIS + cancerization of the lobules (COL) was involving the margins of the initial specimen.

One limitation in this study is the short followup time which could be too short to detect recurrences in the specimens with only ADH at the margin as the interval to development of breast cancer in an ADH lesion is 8.2 years [31].

Greene et al. [35] performed an important study evaluating ADH at the margin of lumpectomies performed solely for ADH (none of lumpectomies evaluated were positive for malignancy). They identified 87 lumpectomies with margins positive for ADH. Of those with positive margins, none went on to develop a malignancy. A significant limitation of this study is a short followup of 26 months, and none of the lumpectomies with an initial diagnosis of malignancy were included in the study.

Some clinicians have used a study performed by Fowble et al. [34] to support no reexcision for ADH at the margin [20]. The Fowble study evaluated the influence of proliferative lesions in the background benign breast tissue of BCS specimens performed for stage I and II breast cancer. In their study, they retrospectively reviewed the pathology slides of 460 BCS specimens and found that 99 out of 460 specimens contained background atypical ductal hyperplasia. The authors did not demonstrate an increased risk of IBTR with median followup 5.6 years in the specimens with ADH compared to those specimens without ADH. Unfortunately, this study did not specify where the ADH was located in the specimen and did not identify which specimens had ADH involving the margin. Rather, they just confirmed the presence of ADH anywhere in the specimen, and thus, it is not possible to make assumptions about recurrence rates in those specimens where the ADH did involve the margin. Although the study did not find IBTR occurring at a significantly higher rate compared to the non-ADH population, there were 3 IBTR observed in the ADH population. It would be important to know if these specimens contained ADH at the margin compared to the cases where IBTR did not occur. Table 2 summarizes the findings from the aforementioned studies.

## 4. Conclusion

In conclusion, there is not enough evidence to direct reexcision when ADH is diagnosed at the margin of a BCS specimen for early stage breast cancer. The work of our paper did reveal that ADH at the margin of a BCS specimen is a controversial pathological diagnosis subject to large interobserver variability, and when this diagnosis is made in the setting of a known cancer, it may actually represent the peripheral extension of a neoplastic lesion. However, if ADH represents low grade DCIS, recent data supports that especially in ER positive tumors, when adjusting for hormonal and radiation adjuvant treatment, the significance associated with margin status and increased IBTR is less clinically likely. Further studies with longer followup and closer attention to ADH at the margin will be needed to answer this question directly. In the meantime, it is reasonable to consider reexcision of ADH at the surgical margin especially in the face of low grade DCIS, but further data is needed to provide more definitive recommendations.

## Conflict of Interests

There are no conflicts of interest to disclose.

## References

- [1] B. Fisher, S. Anderson, J. Bryant et al., "Twenty-year follow-up of a randomized trial comparing total mastectomy, lumpectomy, and lumpectomy plus irradiation for the treatment of invasive breast cancer," *The New England Journal of Medicine*, vol. 347, no. 16, pp. 1233–1241, 2002.
- [2] N. Simone, T. Dan, J. Shih, S. Smith et al., "Twenty-five year results of the National Cancer Institute randomized breast conservation trial," *Breast Cancer Research and Treatment*, vol. 132, pp. 197–203, 2012.
- [3] M. M. Poggi, D. N. Danforth, L. C. Sciuto et al., "Eighteen-year results in the treatment of early breast carcinoma with mastectomy versus breast conservation therapy: the National Cancer Institute randomized trial," *Cancer*, vol. 98, no. 4, pp. 697–702, 2003.
- [4] Early Breast Cancer Trialists' Collaborative Group (EBCTCG), "Effects of radiotherapy and of differences in the extent of surgery for early breast cancer on local recurrence and 15-year survival: an overview of the randomised trials," *The Lancet*, vol. 366, pp. 2087–2106, 2005.
- [5] R. Arriagada, M. G. Lê, F. Rochard, and G. Contesso, "Conservative treatment versus mastectomy in early breast cancer: patterns of failure with 15 years of follow-up data," *Journal of Clinical Oncology*, vol. 14, no. 5, pp. 1558–1564, 1996.
- [6] U. Veronesi, N. Cascinelli, L. Mariani et al., "Twenty-year follow-up of a randomized study comparing breast-conserving surgery with radical mastectomy for early breast cancer," *The New England Journal of Medicine*, vol. 347, no. 16, pp. 1227–1232, 2002.
- [7] A. Litiere, G. Werutsky, I. Fentiman, and E. Rutgers, "Breast conserving therapy versus mastectomy for stage I-II breast cancer: 20 year follow-up of the EORTC 10801 phase 3 randomised trial," *The Lancet Oncology*, vol. 13, no. 4, pp. 412–419, 2012.
- [8] A. Taghian, M. Mohiuddin, R. Jaggi, S. Goldberg, E. Ceilley, and S. Powell, "Current perceptions regarding surgical margin status after breast-conserving therapy: results of a survey," *Annals of Surgery*, vol. 241, no. 4, pp. 629–639, 2005.
- [9] M. Azu, P. Abrahamse, S. J. Katz, R. Jaggi, and M. Morrow, "What is an adequate margin for breast-conserving surgery? Surgeon attitudes and correlates," *Annals of Surgical Oncology*, vol. 17, no. 2, pp. 558–563, 2010.
- [10] S. L. Blair, K. Thompson, J. Rococco, V. Malcarne, P. D. Beitsch, and D. W. Ollila, "Attaining negative margins in breast-conservation operations: is there a consensus among breast surgeons?" *Journal of the American College of Surgeons*, vol. 209, no. 5, pp. 608–613, 2009.
- [11] S. E. Singletary, "Surgical margins in patients with early-stage breast cancer treated with breast conservation therapy," *American Journal of Surgery*, vol. 184, no. 5, pp. 383–393, 2002.
- [12] M. F. Dillon, A. D. K. Hill, C. M. Quinn, E. W. McDermott, and N. O'Higgins, "A pathologic assessment of adequate margin status in breast-conserving therapy," *Annals of Surgical Oncology*, vol. 13, no. 3, pp. 333–339, 2006.
- [13] A. Luini, J. Rososchansky, G. Gatti et al., "The surgical margin status after breast-conserving surgery: discussion of an open

- issue," *Breast Cancer Research and Treatment*, vol. 113, no. 2, pp. 397–402, 2009.
- [14] M. Morrow, J. Harris, and S. Schnitt, "Surgical margins in lumpectomy for breast cancer—bigger is not better," *The New England Journal of Medicine*, vol. 367, no. 1, pp. 79–82, 2012.
  - [15] A. Demirci, G. Broadwater, M. Lawrence et al., "Breast conservation therapy: the influence of molecular subtype and margins," *International Journal of Radiation Oncology*, vol. 83, no. 3, pp. 814–820, 2012.
  - [16] F. A. Vicini, N. S. Goldstein, H. Pass, and L. L. Kestin, "Use of pathologic factors to assist in establishing adequacy of excision before radiotherapy in patients treated with breast-conserving therapy," *International Journal of Radiation Oncology Biology Physics*, vol. 60, no. 1, pp. 86–94, 2004.
  - [17] S. N. Goldstein, "Controversies in pathology in early-stage breast cancer," *Seminars in Radiation Oncology*, vol. 21, no. 1, pp. 20–25, 2011.
  - [18] M. Ghofrani, B. Tapia, and F. A. Tavassoli, "Discrepancies in the diagnosis of intraductal proliferative lesions of the breast and its management implications: results of a multinational survey," *Virchows Archiv*, vol. 449, no. 6, pp. 609–616, 2006.
  - [19] E. Nizre, S. Schneebaum, J. Klausner, and T. Menes, "Current Management practice of breast borderline lesions- need for further research and guidelines," *American Journal of Surgery*, vol. 203, pp. 721–725, 2012.
  - [20] O. E. Young, K. Valassiadou, and M. Dixon, "A review of current practices in breast conservation surgery in the UK," *Annals of the Royal College of Surgeons of England*, vol. 89, no. 2, pp. 118–123, 2007.
  - [21] J. Rosai, "Borderline epithelial lesions of the breast," *American Journal of Surgical Pathology*, vol. 15, no. 3, pp. 209–221, 1991.
  - [22] S. J. Schnitt, J. L. Connolly, F. A. Tavassoli et al., "Interobserver reproducibility in the diagnosis of ductal proliferative breast lesions using standardized criteria," *American Journal of Surgical Pathology*, vol. 16, no. 12, pp. 1133–1143, 1992.
  - [23] R. K. Jain, R. Mehta, R. Dimitrov et al., "Atypical ductal hyperplasia: interobserver and intraobserver variability," *Modern Pathology*, vol. 24, no. 7, pp. 917–923, 2011.
  - [24] F. A. Tavassoli and H. J. Norris, "A comparison of the results of long-term follow-up for atypical intraductal hyperplasia and intraductal hyperplasia of the breast," *Cancer*, vol. 65, no. 3, pp. 518–529, 1990.
  - [25] D. L. Page and L. W. Rogers, "Combined histologic and cytologic criteria for the diagnosis of mammary atypical ductal hyperplasia," *Human Pathology*, vol. 23, no. 10, pp. 1095–1097, 1992.
  - [26] S. R. Lakhani, I. O. Ellis, S. J. Schnitt, P. H. Tan, and M. J. Van de Vijver, *WHO Classification of Tumours of the Breast*, 4th edition, 2012.
  - [27] T. M. A. Abdel-Fatah, D. G. Powe, Z. Hodi, J. S. Reis-Filho, A. H. S. Lee, and I. O. Ellis, "Morphologic and molecular evolutionary pathways of low nuclear grade invasive breast cancers and their putative precursor lesions: further evidence to support the concept of low nuclear grade breast neoplasia family," *American Journal of Surgical Pathology*, vol. 32, no. 4, pp. 513–523, 2008.
  - [28] S. Masood and M. Rosa, "Borderline breast lesions: diagnostic challenges and clinical implications," *Advances in Anatomic Pathology*, vol. 18, no. 3, pp. 190–198, 2011.
  - [29] P. R. Eby, J. E. Ochsner, W. B. DeMartini, K. H. Allison, S. Peacock, and C. D. Lehman, "Frequency and upgrade rates of atypical ductal hyperplasia diagnosed at stereotactic vacuum-assisted breast biopsy: 9—versus II-gauge," *American Journal of Roentgenology*, vol. 192, no. 1, pp. 229–234, 2009.
  - [30] L. Costarelli, D. Compagna, M. Mauri et al., "Intraductal proliferative lesions of the breast—terminology and biology matter: premalignant lesion or preinvasive cancer," *International Journal of Surgical Oncology*, vol. 2012, Article ID 501904, 9 pages, 2012.
  - [31] D. L. Page, W. D. Dupont, L. W. Rogers, and M. S. Rados, "Atypical hyperplastic lesions of the female breast. A long-term follow-up study," *Cancer*, vol. 55, no. 11, pp. 2698–2708, 1985.
  - [32] W. J. Lennington, R. Jensen, L. Dalton, and D. Page, "Ductal carcinoma in situ of the breast. Heterogeneity of individual lesions," *Cancer*, vol. 73, no. 1, pp. 118–124, 1994.
  - [33] N. S. Goldstein, M. Lacerna, and F. Vicini, "Cancerization of lobules and atypical ductal hyperplasia adjacent to ductal carcinoma in situ of the breast: significance for breast-conserving therapy," *American Journal of Clinical Pathology*, vol. 110, no. 3, pp. 357–367, 1998.
  - [34] B. Fowble, A. L. Hanlon, A. Patchefsky et al., "The presence of proliferative breast disease with atypia does not significantly influence outcome in early-stage invasive breast cancer treated with conservative surgery and radiation," *International Journal of Radiation Oncology Biology Physics*, vol. 42, no. 1, pp. 105–115, 1998.
  - [35] T. Greene, P. I. Tartter, S. R. Smith, and A. Estabrook, "The significance of surgical margins for patients with atypical ductal hyperplasia," *American Journal of Surgery*, vol. 192, no. 4, pp. 499–501, 2006.
  - [36] S. Arora, T. S. Menes, C. Moung, C. Nagi, I. Bleiweiss, and S. Jaffer, "Atypical ductal hyperplasia at margin of breast biopsy—is re-excision indicated?" *Annals of Surgical Oncology*, vol. 15, no. 3, pp. 843–847, 2008.



**The Scientific  
World Journal**

Hindawi Publishing Corporation  
<http://www.hindawi.com>  
Volume 2014



**Gastroenterology  
Research and Practice**

Hindawi Publishing Corporation  
<http://www.hindawi.com>  
Volume 2014



**MEDIATORS  
of  
INFLAMMATION**

Hindawi Publishing Corporation  
<http://www.hindawi.com>  
Volume 2014



**Journal of  
Diabetes Research**

Hindawi Publishing Corporation  
<http://www.hindawi.com>  
Volume 2014



**Disease Markers**

Hindawi Publishing Corporation  
<http://www.hindawi.com>  
Volume 2014



**Journal of  
Immunology Research**

Hindawi Publishing Corporation  
<http://www.hindawi.com>  
Volume 2014



**PPAR Research**

Hindawi Publishing Corporation  
<http://www.hindawi.com>  
Volume 2014



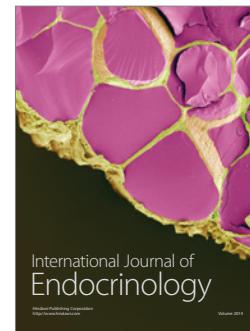

**International Journal of  
Endocrinology**

Hindawi Publishing Corporation  
<http://www.hindawi.com>  
Volume 2014



**BioMed  
Research International**

Hindawi Publishing Corporation  
<http://www.hindawi.com>  
Volume 2014



**Journal of  
Ophthalmology**

Hindawi Publishing Corporation  
<http://www.hindawi.com>  
Volume 2014



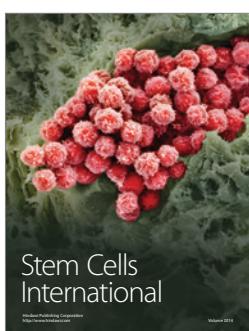

**Stem Cells  
International**

Hindawi Publishing Corporation  
<http://www.hindawi.com>  
Volume 2014



**eCAM**  
Evidence-Based  
Complementary and  
Alternative Medicine

Hindawi Publishing Corporation  
<http://www.hindawi.com>  
Volume 2014



**Journal of  
Obesity**

Hindawi Publishing Corporation  
<http://www.hindawi.com>  
Volume 2014



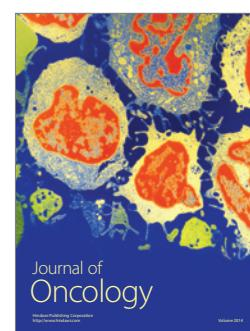

**Journal of  
Oncology**

Hindawi Publishing Corporation  
<http://www.hindawi.com>  
Volume 2014



**Computational and  
Mathematical Methods  
in Medicine**

Hindawi Publishing Corporation  
<http://www.hindawi.com>  
Volume 2014



**Behavioural  
Neurology**

Hindawi Publishing Corporation  
<http://www.hindawi.com>  
Volume 2014



**Parkinson's  
Disease**

Hindawi Publishing Corporation  
<http://www.hindawi.com>  
Volume 2014



**AIDS  
Research and Treatment**

Hindawi Publishing Corporation  
<http://www.hindawi.com>  
Volume 2014



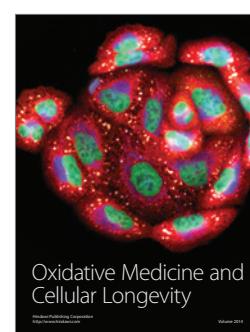

**Oxidative Medicine and  
Cellular Longevity**

Hindawi Publishing Corporation  
<http://www.hindawi.com>  
Volume 2014