

Research Article

Prognostic Implications of ALDH1 and Notch1 in Different Subtypes of Oral Cancer

Silas Antonio Juvencio de Freitas Filho  ¹, Cláudia Malheiros Coutinho-Camillo  ²,
Katia Klug Oliveira  ², Bárbara Beltrame Bettim,² Clóvis Antônio Lopes Pinto  ³,
Luiz Paulo Kowalski  ⁴, and Denise Tostes Oliveira  ¹

¹Department of Surgery, Stomatology, Pathology and Radiology (Area of Pathology), Bauru School of Dentistry, University of São Paulo, Bauru, São Paulo, Brazil

²International Research Center, A.C.Camargo Cancer Center, São Paulo, Brazil

³Department of Pathology, A.C.Camargo Cancer Center, São Paulo, Brazil

⁴Department of Head and Neck Surgery and Otorhinolaryngology, A.C.Camargo Cancer Center, São Paulo, Brazil

Correspondence should be addressed to Denise Tostes Oliveira; denisetostes@usp.br

Received 3 December 2020; Revised 27 January 2021; Accepted 3 February 2021; Published 13 February 2021

Academic Editor: Prasanna Kumar Santhekadur

Copyright © 2021 Silas Antonio Juvencio de Freitas Filho et al. This is an open access article distributed under the Creative Commons Attribution License, which permits unrestricted use, distribution, and reproduction in any medium, provided the original work is properly cited.

Background. The present study aimed to investigate the clinical significance and prognostic value of the immunoeexpression of cancer stem cell markers, ALDH1 and Notch1, in subtypes of oral squamous cell carcinoma. **Materials and Methods.** The expression of ALDH1 and Notch1 in 63 patients with well and poorly differentiated oral squamous cell carcinomas and their subtypes, verrucous carcinoma and basaloid squamous cell carcinoma, was evaluated by immunohistochemistry. The semi-quantitative analysis of the ALDH1 and Notch immunoeexpression levels, based on the capture of 10 microscopic fields, at 400X magnification, at the invasive tumor front was performed and associated with clinicopathological variables using the chi-square test or Fisher's exact test. The overall and disease-free survival rates were estimated according to the Kaplan-Meier method and the curves were compared using the log-rank test. The independent effects of variables were calculated using Cox's proportional hazards regression model. **Results.** Strong ALDH1 and Notch1 expression was observed in 16 (25.4%) and 27 (42.9%) oral squamous cell carcinomas including their subtypes, respectively. Most tumors with strong immunoeexpression of ALDH1 were basaloid squamous cell carcinoma (56.3%). Statistically significant associations were observed between the strong immunoeexpression of Notch1 in poorly differentiated oral squamous cell carcinoma with perineural infiltration ($p = 0.011$) and lymph node involvement (pN+) ($p = 0.034$). The strong immunoeexpression of ALDH1 was a prognostic factor associated with worse overall survival ($p = 0.040$) for patients with oral cancer. **Conclusion.** The strong immunoeexpression of Notch1 can contribute to identification of patients with poorly differentiated oral squamous cell carcinoma, who have perineural infiltration or lymph node metastasis. In addition, the strong immunoeexpression of ALDH1 may help to identify a worse prognosis in patients with oral squamous cell carcinoma and their subtypes.

1. Background

Cancer stem cells (CSCs), a subpopulation of cells with the capacity for maintaining tumor self-renewal, promoting recurrence and metastasis, have been identified through the expression of several cellular markers such as ALDH1 and Notch1 [1, 2]. Investigations to explore the use of CSC as

therapeutic targets or prognostic indicators for patients, and their identification through biomarkers, have become the focus of several studies, including in head and neck squamous cell carcinoma [1, 3–5].

The ALDH1, an isoform 1 of the enzyme aldehyde dehydrogenase, is responsible for the oxidation of the aldehyde to carboxylic acid and performs the hydrolysis of

esters, plays an antioxidant role, and serves as a binding protein for other molecules [6]. Its participation in the conversion of retinol to retinoic acid promotes the transcription of genes that participate in cell differentiation, apoptosis, or even tumor growth [6, 7].

Particularly in oral cancer, the clinical significance and prognostic value of ALDH1 immunoreexpression by tumor cells have revealed a significant association with lymph node metastasis, histopathological tumor classification, local recurrence, and tumor location and with worse prognosis for patients with this malignancy [8–15]. However, many other investigations have failed to find significant association of the expression of ALDH1 with clinicopathological characteristics or with the prognosis of patients with oral cancer [4, 16].

The Notch1, a protein of the Notch signaling pathway, plays a fundamental role in several cellular processes such as proliferation and angiogenesis and in the epithelial-mesenchymal transition process, and its expression is well established in oral squamous cell carcinoma (OSCC) [17, 18]. Immunohistochemical analyses of Notch1 in OSCCs showed that its positivity in tumor cells was significantly associated with advanced clinical staging, lymph node metastasis, histopathological tumor classification, tumor invasion, and locoregional recurrence [18–24]. However, relative to the prognosis of patients with oral cancer, only one study showed that Notch1 immunoreexpression was associated with worse overall survival [18].

Despite the various studies involving CSC markers such as ALDH1 and Notch1 in OSCC, the immunoreexpression levels of these biomarkers specifically in subtypes of oral cancer with distinct clinical and prognostic behaviors such as verrucous carcinoma and basaloid squamous cell carcinoma are scarce in the scientific literature. Therefore, the aim the present study was to investigate the clinical value and prognostic implications of ALDH1 and Notch1 immunoreexpression in subtypes of OSCC.

2. Materials and Methods

2.1. Patients and Tumor Samples. This study was based on the analysis of 63 surgical specimens from patients with primary OSCC treated at the Department of Head and Neck Surgery and Otorhinolaryngology of the A.C. Camargo Cancer Center, São Paulo, Brazil (1970–2013). The inclusion criteria were (1) patients with the diagnosis of well or poorly differentiated OSCC or basaloid squamous cell carcinoma (BSCC) or verrucous carcinoma, located in the oral cavity, confirmed by histopathological analysis; (2) patients initially submitted to surgical treatment, with or without adjuvant radiotherapy and/or chemotherapy; (3) patients with complete clinical follow-up; and (4) availability of paraffin blocks with representative fragments of the respective tumors for immunohistochemistry analyses.

The histopathological classification of the OSCCs was determined after microscopic analysis in H&E stained sections, according to the present criteria of the World Health Organization [25]. Demographic and clinical data (gender, age, smoking, drinking, tumor location, TNM

stage-UICC/2004, treatment, and follow-up) were collected from the medical records of the A.C. Camargo Cancer Center. Pathological data related to angiolymphatic invasion, perineural infiltration, muscular infiltration, bone infiltration, and lymph node status (pN) were obtained from anatomopathological reports.

This study was approved by the Research Ethics Committee of the Bauru School of Dentistry, University of São Paulo (CAAE #97404918.0.0000.5417).

2.2. Immunohistochemistry. The immunohistochemistry technique of the present study followed the protocol of the International Research Center of the A.C. Camargo Cancer Center. Briefly, the 3 μ m tissue sections were dewaxed and dehydrated. For the ALDH1 antibody, antigen retrieval was performed with citrate solution (10 mM, pH = 6.0) and for Notch1 antibody, the EDTA solution (10 mM, pH = 8.0) was used, both at 110°C, in a pressurized chamber for 15 minutes. The endogenous peroxidase and nonspecific protein activity were blocked with 3% aqueous hydrogen peroxide and Protein Block Serum-Free (Dako, Carpinteria, CA, USA), respectively, followed by incubation with the primary antibodies in a humid chamber (4°C-18 hours): anti-ALDH1 antibody (clone 44, BD Biosciences, San Jose, CA, USA, 1 : 500) and anti-Notch1 antibody (clone D1E11, Cell Signaling Technology, Beverly, MA, USA, 1 : 200). After revelation with adequate chromogenic substrate reaction of 3,3'-diaminobenzidine tetrahydrochloride (DAB, Dako, Carpinteria, CA, USA), the sections were stained with Harris Hematoxylin.

2.3. Immunohistochemistry Evaluation. In order to evaluate the immunoreexpression of ALDH1 and Notch1, a total of ten microscopic fields at the invasive tumor front were captured sequentially, with a high-resolution digital camera (Axiocam MRc, Zeiss, Jena, Germany) coupled to the binocular optical microscope (Axioskop 2 Plus, Zeiss, Jena, Germany) with a 40x objective.

The immunoreexpression levels of ALDH1 and Notch1 were evaluated by two pathologists, previously calibrated according to the semi-quantitative score system [26]. The score for each microscopic field consisted of the sum of the immunostaining intensity values: 0 (negative), 1 (weak), 2 (moderate), 3 (strong), or 4 (very strong); with the percentage of positive neoplastic cells: 0 (negative), 1 (<25%), 2 (25–50%), 3 (50–75%), or 4 (>75%). The tumors were finally classified as follows: 0 (score 0): absent immunopositivity staining; 1 (scores from 1 to 5): weak immunopositivity staining; 2 (scores from 6 to 8): strong immunopositivity staining.

2.4. Statistical Analysis. The association of the immunoreexpression of ALDH1 and Notch1 with clinicopathological variables was analyzed using the chi-square (χ^2) or Fisher's exact test. The probabilities of overall and disease-free survivals, in five years, were estimated using the Kaplan–Meier method and compared by the log-rank test. The relative risk and independent effects of the significant

pathological variables were evaluated using the univariate Cox proportional hazards model. For these statistical tests, tumors with negative and weak immunorexpression of ALDH1 or Notch1 were grouped, obtaining two groups: negative/weak immunopositivity staining and strong immunopositivity staining. For survival analysis, we dichotomized the well-differentiated OSCCs and verrucous carcinomas into a group of well-differentiated oral tumors, and the poorly differentiated OSCCs and BSCCs into a group of poorly differentiated oral tumors. For all statistical analyses, p values lower than 0.05 were considered statistically significant. Statistical analysis was performed using SPSS software-version 25.0 (SPSS Inc., Chicago, IL, USA).

3. Results

3.1. Patients and Tumor Samples. The majority of patients were male (68.3%), with a mean age of 60 years, smokers (84.2%), alcoholics (78.9%), with tumors located on the tongue or floor of the mouth (46.0%). In addition, most tumors were classified as T advanced clinical stage (58.8%), the clinical lymph node involvement was observed in 29 patients (46.0%), and ipsilateral cervical lymph node resection was performed in 31 patients (49.2%).

Of the 63 tumors, 20 were classified as well-differentiated OSCCs, 17 as poorly differentiated OSCCs, seven as verrucous carcinomas, and 19 as BSCCs. Angiolymphatic invasion was found in 21.3% of the tumors, and the majority were BSCC (53.8%). Perineural infiltration, muscle infiltration, and bone infiltration were observed in 40.0%, in 63.6%, and in 22.6% of the OSCCs, respectively. Histopathological lymph node metastasis (pN+) was detected in 53.2% of oral cancer patients. Locoregional recurrences occurred in 47.6% of those patients with OSCCs.

3.2. Immunorexpression for ALDH1 and Notch1. The ALDH1 was expressed mainly in the cytoplasm of neoplastic epithelial cells, while Notch1 exhibited cytoplasmic and/or membranous immunorexpression in OSCCs (Figure 1).

Table 1 shows that strong immunohistochemical expression for ALDH1 was observed in 16 of the 63 tumors (25.4%) with significant difference among the subtypes of oral cancer ($p=0.021$), and the majority were BSCCs (56.3%). In addition, strong immunorexpression for Notch1 was observed in 27 of the 63 tumors (42.9%), the majority of which were well-differentiated OSCCs (40.7%).

Statistical analysis showed that there was no significant association between the expression of ALDH1 and the clinicopathological variables of patients with subtypes of OSCCs (Table 2).

Immunorexpression of Notch1 in poorly differentiated OSCCs was significantly associated with perineural infiltration ($p=0.011$) and with pN+ ($p=0.034$), as described in Table 3.

No association of ALDH1 and Notch1 with clinicopathological variables was found in the verrucous carcinomas due to the reduced number of tumor samples ($n=7$). All verrucous carcinomas showed negative/weak ALDH1

immunorexpression, and strong Notch1 immunopositivity was observed in three tumors (42.9%).

3.3. Survival Analysis. The clinicopathological variables that showed statistically significant differences in the overall survival of patients were location of the primary tumor, T stage, N stage, histopathological tumor classification, radiotherapy, pN, and ALDH1 immunorexpression. Relative to disease-free survival, the clinicopathological variables with a statistically significant difference were N stage, tumor histopathological classification, radiotherapy, and pN. These results are described in Table 4.

Figure 2 shows the comparison between the overall survival rate curves considering ALDH1 immunorexpression ($p=0.040$) of the 63 patients with oral cancer. The patients with strong ALDH1 immunorexpression at the invasive tumor front had a lower overall survival in five years, compared with patients with negative/weak immunorexpression of this protein.

The univariate Cox proportional regression analysis revealed that patients with poorly differentiated oral tumors (poorly differentiated OSCCs and BSCCs) and with strong immunorexpression of ALDH1 had a higher risk of death (OR = 4.546, $p=0.002$; OR = 2.176, $p=0.047$, respectively). However, ALDH1 immunorexpression has failed to maintain its prognostic role in Cox's multivariate overall survival analysis ($p>0.05$). In addition, as regards disease-free survival, the main variables indicating a worse prognosis for patients with oral cancer were poorly differentiated oral tumors ($p=0.007$) and pN+ ($p=0.032$). These results are shown in Table 5.

4. Discussion

The identification and quantification of CSCs have contributed to a better understanding of the biological behavior of different types of cancer, including oral cancer. To improve the understanding of the clinical and biological behavior of oral cancer and its subtypes, such as verrucous carcinoma and BSCC, aiming at the validation of CSC markers as prognostic indicators, the present investigation was carried out.

Previous studies regarding the immunorexpression of CSC markers, ALDH1 and Notch1, have investigated the associations with clinicopathological variables and/or with the prognosis of patients with oral cancer according to the immunostaining pattern of expression. However, there is still no consensus and many results have shown wide variation in the influence of these markers on the prognosis of patients with oral cancer. In addition, these studies concentrated on the analysis of these markers in conventional OSCCs. This study added contributions to the knowledge of immunorexpression and the prognostic value of CSC markers in the histological subtypes of OSCC, particularly the verrucous carcinoma and the BSCC.

In the present study, strong immunorexpression of ALDH1 was observed in only 16 of the 63 (25.4%) tumors, reinforcing the results obtained in other studies [4, 14, 16].

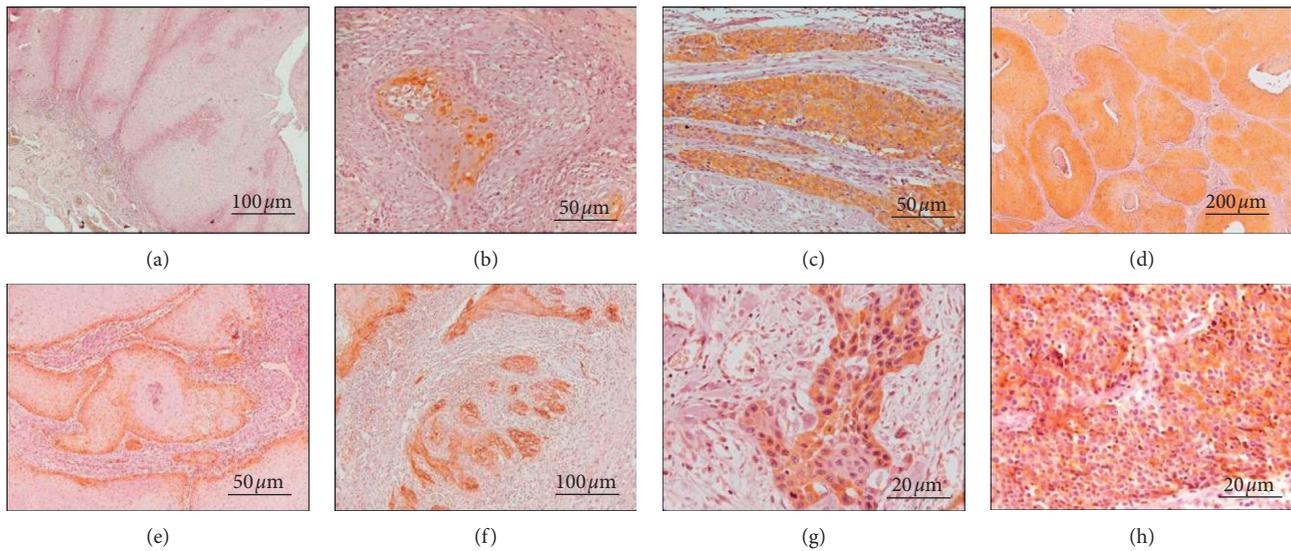

FIGURE 1: Immunohistochemistry for ALDH1 (a-d) and Notch1 (e-h) in subtypes of oral squamous cell carcinomas. The ALDH1 showed negative immunorexpression in the verrucous carcinoma (a) and the strong cytoplasmic immunorexpression of ALDH1 was observed in well-differentiated (b), in poorly differentiated (c), and in basaloid (d) oral squamous cell carcinomas. The membranous immunopositivity of Notch1 is illustrated in peripheral cells of the verrucous carcinoma (e) and the Notch1 cytoplasmic expression can be observed in well-differentiated (f), in poorly differentiated (g), and in basaloid (h) squamous cell carcinomas (immunohistochemistry: anti-ALDH1-a = 100x, b-c = 200x, d = 50x; anti-Notch1-e = 200x, f = 100x, g-h = 400x).

TABLE 1: Distribution of the frequency of ALDH1 and Notch1 immunorexpression in the 63 patients with subtypes of oral cancer.

Antibodies and immunorexpression	Subtypes of oral cancer				Total N (%)	p
	WDOSCC N (%)	PDOSCC N (%)	VC N (%)	BSCC N (%)		
ALDH1						
Negative/weak	18 (38.3)	12 (25.5)	7 (14.9)	10 (21.3)	47 (100)	0.021
Strong	2 (12.4)	5 (31.3)	0 (0)	9 (56.3)	16 (100)	
Notch1						
Negative/weak	9 (25.0)	10 (27.8)	4 (11.1)	13 (36.1)	36 (100)	0.555
Strong	11 (40.7)	7 (26.0)	3 (11.1)	6 (22.2)	27 (100)	

WDOSCC, well-differentiated oral squamous cell carcinoma; PDOSCC, poorly differentiated squamous cell carcinoma; VC, verrucous carcinoma; BSCC, basaloid squamous cell carcinoma; N, number of tumors. Analysis by chi-square test. $p < 0.05$ was considered statistically significant.

However, other research data have shown that strong immunorexpression of ALDH1 has been found in over 50% of neoplastic cells in oral cancer [9, 11, 13, 15]. Strong immunorexpression of Notch1 was observed in 27 of the 63 oral tumors (42.9%), a result that corroborated the findings of Upadhyay et al. [22]. However, the majority of studies have shown that over 50% of OSCCs expressed moderate or strong positivity for Notch1 [18–21, 23, 24, 27]. The difference in results probably occurred due to the different methods used for evaluating the immunorexpression.

We observed a statistically significant association between ALDH1 immunorexpression and the histologic grade of tumors ($p = 0.021$), revealing that most tumors with strong immunorexpression of this marker were classified as BSCCs (56.3%). Other studies have also found a statistically significant association between the strong immunorexpression of ALDH1 and the histologic grade, showing that this marking pattern occurs mainly in moderately or poorly

differentiated OSCCs [8, 14, 15]. Our results reinforce the hypothesis that a higher density of CSCs in oral cancer is closely associated with a lower degree of cell differentiation, as also seen by Michifuri et al. and Tamatani et al. [8, 14].

The statistical comparison between four subtypes of oral cancer relative to the immunorexpression of Notch1 showed no significant difference ($p = 0.555$; Table 1), a result supported by several other studies [18, 20, 23, 28], whereas Gan et al. and Ravindran and Devaraj observed a statistically significant difference when comparing the immunorexpression of Notch1 in OSCCs with different degrees of cell differentiation [24, 27]. The results of these studies, including ours, are controversial and need to be confirmed in further studies for better understanding of the role of this protein in tumor biology.

There was no association between the immunorexpression of ALDH1 and the clinicopathological variables of patients with different histopathological subtypes of OSCCs,

TABLE 2: Association between clinicopathological variables and ALDH1 immunoeexpression in patients with subtypes of oral cancer.

Variable	ALDH1 immunoeexpression in subtypes of oral cancer								
	WDOSCC			PDOSCC			BSCC		
	(-) N (%)	(+) N (%)	<i>p</i>	(-) N (%)	(+) N (%)	<i>p</i>	(-) N (%)	(+) N (%)	<i>p</i>
Gender									
Male	9 (50.0)	2 (100)	0.479	9 (75.0)	5 (100)	0.515	9 (90.0)	7 (77.3)	0.582
Female	9 (50.0)	0		3 (25.0)	0		1 (10.0)	2 (22.2)	
Age									
≤60 years	8 (44.4)	2 (100)	0.474	7 (58.3)	4 (80.0)	0.600	4 (40.0)	2 (22.2)	0.628
>60 years	10 (55.8)	0		5 (41.7)	1 (20.0)		6 (60.0)	7 (77.8)	
Tobacco*									
Yes	6 (75.0)	2 (100)	1.000	6 (85.7)	5 (100)	1.000	6 (85.7)	6 (100)	1.000
No	2 (25.0)	0		1 (14.3)	0		1 (14.3)	0	
Alcohol*									
Yes	5 (55.6)	2 (100)	0.491	6 (100)	5 (100)	NC	4 (66.7)	5 (83.3)	1.000
No	4 (44.4)	0		0	0		2 (33.8)	1 (16.7)	
T stage									
T1-T2	10 (55.6)	1 (50.0)	1.000	1 (8.3)	1 (20.0)	0.515	4 (40.0)	2 (22.2)	0.628
T3-T4	8 (44.4)	1 (50.0)		11 (91.7)	4 (80.0)		6 (60.0)	7 (77.8)	
N stage									
N0	14 (77.8)	2 (100)	1.000	4 (33.3)	1 (20.0)	1.000	4 (44.4)	1 (11.1)	0.294
N+	4 (22.2)	0		8 (66.7)	4 (80.0)		5 (55.6)	8 (88.9)	
Radiotherapy									
Yes	4 (22.2)	2 (100)	0.079	10 (83.3)	4 (80.0)	1.000	6 (60.0)	8 (88.9)	0.303
No	14 (77.8)	0		2 (16.7)	1 (20.0)		4 (40.0)	1 (11.1)	
Recurrence									
Yes	7 (38.9)	0	0.521	5 (41.7)	3 (60.0)	0.620	7 (70.0)	6 (66.7)	1.000
No	11 (61.1)	2 (100)		7 (58.3)	2 (40.0)		3 (30.0)	3 (33.3)	
Angiolymphatic invasion*									
Yes	3 (17.6)	0	1.000	2 (18.2)	1 (20.0)	1.000	3 (30.0)	4 (44.4)	0.650
No	14 (82.5)	2 (100)		9 (81.8)	4 (80.0)		7 (70.0)	5 (55.6)	
Perineural infiltration*									
Yes	8 (47.1)	1 (50.0)	1.000	8 (72.7)	2 (40.0)	0.299	4 (44.4)	1 (11.1)	0.294
No	9 (52.9)	1 (50.0)		3 (27.3)	3 (60.0)		5 (55.6)	8 (88.9)	
Lymph node (pN)*									
Yes	3 (25.0)	0	1.000	8 (66.7)	3 (75.0)	1.000	5 (62.5)	6 (66.7)	1.000
No	9 (75.0)	2 (100.0)		4 (33.3)	1 (25.0)		3 (37.5)	3 (33.3)	

WDOSCC, well-differentiated oral squamous cell carcinoma; PDOSCC, poorly differentiated squamous cell carcinoma; BSCC, basaloid squamous cell carcinoma; N, number of tumors; NC, not calculated. Analysis by chi-square test or Fischer's exact test. $p < 0.05$ was considered statistically significant.

*Excluded patients without records.

a result very similar to that obtained by de Moraes et al. and Wu et al. [4, 10]. However, many studies with this marker have shown significant associations, mainly between the strong immunoeexpression of ALDH1 and lymph node metastasis [8, 11, 13, 14] and with the advanced clinical stage [13, 15] of patients with oral cancer.

For Notch1, statistically significant associations were observed between its strong immunohistochemical expression in neoplastic cells and perineural infiltration ($p = 0.011$) and with lymph node metastasis ($p = 0.034$) of patients with poorly differentiated OSCCs (Table 3). Some authors have described an association of the strong immunoeexpression of Notch1 with advanced clinical stage and/or with lymph node metastasis in patients with oral cancer [18–24]. Ravindran and Devaraj observed a statistically significant association of weak or negative immunoeexpression of Notch1 with

advanced clinical stage and with lymph node metastasis of patients with oral cancer, suggesting that the absence of immunoeexpression of this marker could be related to the processes of invasion and metastasis [27].

The analysis of survival probabilities for the 63 patients with oral cancer in 5 years showed a lower probability of overall survival, with a significant difference, for patients with strong immunoeexpression of ALDH1 ($p = 0.040$; Table 4 and Figure 2). In addition, the univariate analysis using the Cox model showed that patients with oral cancer and strong ALDH1 immunoeexpression had a 2.176 times higher relative risk of death when compared with patients with negative or weak immunoeexpression of this marker ($p = 0.047$; Table 5). Our results contrast with others in which ALDH1 immunoeexpression had no prognostic value in the overall survival of patients with oral cancer

TABLE 3: Association between clinicopathological variables and Notch1 immunoeexpression in patients with subtypes of oral cancer.

Variable	Notch1 immunoeexpression in subtypes of oral cancer								
	WDOSCC			PDOSCC			BSCC		
	(-) N (%)	(+) N (%)	<i>p</i>	(-) N (%)	(+) N (%)	<i>p</i>	(-) N (%)	(+) N (%)	<i>p</i>
Gender									
Male	7 (77.8)	4 (36.4)	0.092	7 (70.0)	7 (100)	0.228	11 (84.6)	5 (83.3)	1.000
Female	2 (22.2)	7 (63.6)		3 (30.0)	0		2 (15.4)	1 (16.7)	
Age									
≤60 years	5 (55.6)	4 (36.4)	1.000	7 (70.0)	4 (57.1)	0.644	4 (30.8)	2 (33.3)	1.000
>60 years	4 (44.4)	7 (63.3)		3 (30.0)	3 (42.9)		9 (69.2)	4 (66.7)	
Tobacco*									
Yes	2 (100)	6 (75.0)	1.000	7 (87.5)	4 (100)	1.000	8 (88.9)	4 (100)	1.000
No	0	2 (25.0)		1 (12.5)	0		1 (11.1)	0	
Alcohol*									
Yes	3 (100)	4 (50.0)	0.236	7 (100)	4 (100)	NC	7 (87.5)	2 (50.0)	0.236
No	0	4 (50.0)		—	—		1 (12.5)	2 (50.0)	
T stage									
T1-T2	6 (66.7)	5 (45.5)	0.406	2 (20.0)	0	0.485	5 (38.5)	1 (16.7)	0.605
T3-T4	3 (33.3)	6 (54.5)		8 (80.0)	7 (100)		8 (61.5)	5 (83.3)	
N stage									
N0	8 (88.9)	8 (72.7)	0.591	4 (40.0)	1 (14.3)	0.338	2 (16.7)	3 (50.0)	0.268
N+	1 (11.1)	3 (27.3)		6 (60.0)	6 (85.7)		10 (83.3)	3 (50.0)	
Radiotherapy									
Yes	3 (33.3)	3 (27.3)	1.000	8 (80.0)	6 (85.7)	1.000	10 (76.9)	4 (66.7)	1.000
No	6 (66.7)	8 (72.7)		2 (20.0)	1 (14.3)		3 (23.1)	2 (33.3)	
Recurrence									
Yes	5 (55.6)	2 (18.2)	0.160	4 (40.0)	4 (57.1)	0.637	10 (76.9)	3 (50.0)	0.320
No	4 (44.4)	9 (81.8)		6 (60.0)	3 (42.9)		3 (23.1)	3 (50.0)	
Angiolymphatic invasion*									
Yes	1 (12.5)	2 (18.2)	1.000	1 (11.1)	2 (28.6)	0.550	5 (38.5)	2 (33.3)	1.000
No	7 (87.5)	9 (81.8)		8 (88.9)	5 (71.4)		8 (61.5)	4 (66.7)	
Perineural infiltration*									
Yes	5 (62.5)	4 (36.4)	0.370	3 (33.3)	7 (100)	0.011	4 (33.3)	1 (16.7)	0.615
No	3 (37.5)	7 (63.6)		6 (66.7)	0		8 (66.7)	5 (83.3)	
Lymph node (pN)*									
Yes	1 (20.0)	2 (22.2)	1.000	4 (44.4)	7 (100)	0.034	8 (66.7)	3 (60.0)	1.000
No	4 (80.0)	7 (77.8)		5 (55.6)	0		4 (33.3)	2 (40.0)	

WDOSCC, well-differentiated oral squamous cell carcinoma; PDOSCC, poorly differentiated squamous cell carcinoma; BSCC, basaloid squamous cell carcinoma; N, number of tumors; NC, not calculated. Analysis by chi-square test or Fischer's exact test. $p < 0.05$ was considered statistically significant.

*Excluded patients without records.

[10, 13, 16]. However, Wang et al. demonstrated an association of the strong ALDH1 immunoeexpression with worse overall survival, which was an independent prognostic factor for patients with oral cancer [15]. Contrary to the results of Tamatani et al. [14], our study found no significant association between the ALDH1 immunoeexpression and disease-free survival in patients with oral cancer.

In the present study, we observed that the immunoeexpression of Notch1 did not influence the prognosis of patients with oral cancer (Table 4), a result similar to those obtained by Joo et al. and Ravindran and Devaraj [19, 27]. Contrasting with these results, Wang et al. found that positivity for Notch1 indicated lower overall survival and was an independent prognostic factor for patients

with oral cancer, but in the cited study only five tumor regions were selected for immunohistochemistry analysis [18].

Our study showed that CSC markers, ALDH1 and Notch1, were infrequently found in verrucous carcinoma, a result that could be justified by the indolent behavior of this tumor, whereas the strong immunopositivity of ALDH1 in poorly differentiated oral tumors, especially in the BSCCs, may indicate a higher degree of aggressiveness in the clinical behavior of these subtypes of oral cancer. Moreover, strong immunoeexpression of Notch1 was useful in cases of some clinicopathological variables of patients with poorly differentiated OSCCs, once again revealing their participation in oral neoplasms according to the pattern of tumor cell differentiation.

TABLE 4: Overall survival (OS) and disease-free survival (DFS) rates in 5 years of 63 patients with subtypes of oral cancer according to the clinicopathological variables, and ALDH1 and Notch1 immunoeexpression.

Variable		Overall survival		Disease-free survival	
		5 years (%)	<i>p</i>	5 years (%)	<i>p</i>
Tobacco	No	66.7	0.407	83.3	0.228
	Yes	46.6		48.9	
Alcohol	No	75.0	0.298	62.5	0.901
	Yes	49.9		60.4	
Tumor site	Tongue/floor of mouth	40.6	0.024	54.1	0.716
	Palate	85.7		57.1	
	Retromolar/gingiva	40.6		49.2	
	Others	0		76.2	
T stage	T1-T2	75.5	0.005	65.2	0.276
	T3-T4	39.2		50.5	
N stage	N0	72.4	0.001	73.5	0.005
	N+	31.5		34.9	
Histologic grade	WDOSCC + VC	78.1	0.001	79.6	0.004
	PDOSCC + BSCC	34.7		37.6	
Radiotherapy	No	70.7	0.028	75.1	0.037
	Yes	39.6		42.0	
Perineural invasion	No	55.9	0.471	54.6	0.844
	Yes	44.9		55.3	
Lymph node (pN)	No	59.1	0.045	70.1	0.024
	Yes	32.6		34.7	
ALDH1	Negative/weak	61.7	0.040	59.6	0.458
	Strong	31.3		46.2	
Notch1	Negative/weak	49.9	0.810	48.0	0.110
	Strong	55.6		68.3	

WDOSCC, well-differentiated oral squamous cell carcinoma; VC, verrucous carcinoma; PDOSCC, poorly differentiated squamous cell carcinoma; BSCC, basaloid squamous cell carcinoma. *p* value obtained by log-rank test. *p* < 0.05 was considered statistically significant. The values highlighted in bold show that they were statistically significant.

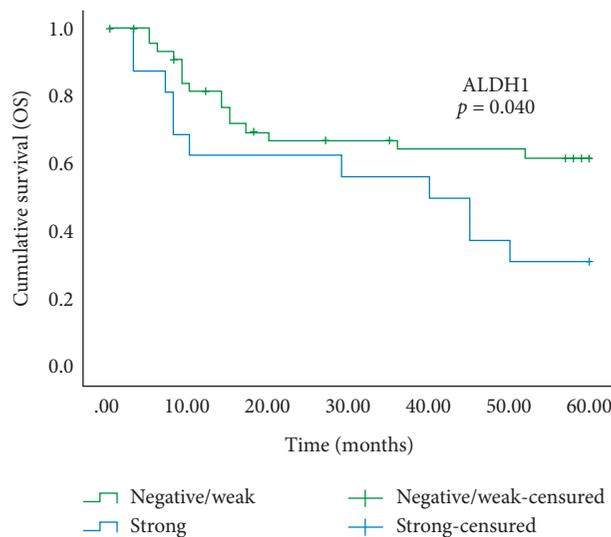

FIGURE 2: Overall survival (OS) analysis curves in patients with subtypes of oral cancer showing statistically significant differences between negative/weak (green line) and strong (blue line) ALDH1 immunoeexpression. The *p* value was determined by log-rank test. *p* < 0.05 was considered statistically significant.

The univariate Cox proportional regression analysis showed that patients with poorly differentiated oral tumors have a significantly higher relative risk of death and risk of locoregional recurrence when compared with patients with

well-differentiated oral tumors (Table 5). Regarding BSCC, previous studies have shown that its clinical behavior and the rates of overall and disease-free survival are similar to those of poorly differentiated OSCC, and the same treatment

TABLE 5: Univariate analysis for overall survival and disease-free survival in 63 patients with subtypes of oral cancer.

Variable	Overall survival			Disease-free survival		
	HR	CI (95%)	<i>p</i>	HR	CI (95%)	<i>p</i>
Histologic grade WDOSCC + VC(0) PDOSCC + BSCC(1)	4.546	[1.717; 12.036]	0.002	3.908	[1.446; 10.562]	0.007
Lymph node (pN) No (0) Yes (1)	2.250	[0.989; 5.115]	0.053	2.892	[1.094; 7.645]	0.032
ALDH1 Negative/weak (0) Strong(1)	2.176	[1.009; 4.696]	0.047	—	—	—

WDOSCC, well-differentiated oral squamous cell carcinoma; VC, verrucous carcinoma; PDOSCC, poorly differentiated squamous cell carcinoma; BSCC, basaloid squamous cell carcinoma; HR, hazard ratio; CI, confidence interval; *p* value obtained by Cox test. *p* < 0.05 was considered statistically significant. The values highlighted in bold show that they were statistically significant.

protocols can be applied [29–31]. Probably the factor that had the most influence on the prognosis of patients with oral cancer, which was also observed in this study, is lymph node metastasis (pN+) [15, 18, 32]. The present study showed a significantly increased risk for locoregional recurrence (Table 5).

5. Conclusion

In summary, strong immunoreexpression of Notch1 can contribute to the identification of patients with poorly differentiated OSCCs who have perineural infiltration and lymph node metastasis. Moreover, strong immunoreexpression of ALDH1 may help to predict a worse prognosis in the overall survival of patients with oral cancer.

Data Availability

The data used to support the findings of this study are included within the article.

Conflicts of Interest

The authors declare that there are no conflicts of interest.

Acknowledgments

This study was supported by the Conselho Nacional de Desenvolvimento Científico e Tecnológico, Brasil (CNPq) (#155359/2016–9), and the Coordenação de Aperfeiçoamento de Pessoal de Nível Superior–Brasil (CAPES)–Finance Code (#001).

References

- [1] S. S. Patel, K. A. Shah, M. J. Shah, K. C. Kothari, and R. M. Rawal, “Cancer stem cells and stemness markers in oral squamous cell carcinomas,” *Asian Pacific Journal of Cancer Prevention*, vol. 15, no. 20, pp. 8549–8556, 2014.
- [2] S. Mohanta, G. Siddappa, S. G. Valiyaveedan et al., “Cancer stem cell markers in patterning differentiation and in prognosis of oral squamous cell carcinoma,” *Tumour Biology*, vol. 39, no. 6, p. 1010428317703656, 2017.
- [3] R. Baillie, S. T. Tan, and T. Itinteang, “Cancer stem cells in oral cavity squamous cell carcinoma: a review,” *Frontiers in Oncology*, vol. 7, p. 112, 2017.
- [4] F. P. P. de Moraes, S. V. Lourenço, R. C. F. Ianez et al., “Expression of stem cell markers in oral cavity and oropharynx squamous cell carcinoma,” *Oral Surgery, Oral Medicine, Oral Pathology and Oral Radiology*, vol. 123, no. 1, pp. 113–122, 2017.
- [5] Z. Fan, M. Li, X. Chen et al., “Prognostic value of cancer stem cell markers in head and neck squamous cell carcinoma: a meta-analysis,” *Scientific Reports*, vol. 7, p. 43008, 2017.
- [6] P. Marcato, C. A. Dean, C. A. Giacomantonio, and P. W. K. Lee, “Aldehyde dehydrogenase: its role as a cancer stem cell marker comes down to the specific isoform,” *Cell Cycle*, vol. 10, no. 9, pp. 1378–1384, 2011.
- [7] E. Kaminagakura, A. Caris, C. Coutinho-Camillo, F. A. Soares, A. Takahama-Júnior, and L. P. Kowalski, “Protein expression of CYP1A1, CYP1B1, ALDH1A1, and ALDH2 in young patients with oral squamous cell carcinoma,” *International Journal of Oral and Maxillofacial Surgery*, vol. 45, no. 6, pp. 706–712, 2016.
- [8] Y. Michifuri, Y. Hirohashi, T. Torigoe et al., “High expression of ALDH1 and SOX2 diffuse staining pattern of oral squamous cell carcinomas correlates to lymph node metastasis,” *Pathology International*, vol. 62, no. 10, pp. 684–689, 2012.
- [9] N. Ota, J. Ohno, K. Seno, K. Taniguchi, and S. Ozeki, “In vitro and in vivo expression of aldehyde dehydrogenase 1 in oral squamous cell carcinoma,” *International Journal of Oncology*, vol. 44, no. 2, pp. 435–442, 2014.
- [10] T. F. Wu, Y. C. Li, S. R. Ma, Bing-Liu, W. F. Zhang, and Z. J. Sun, “Expression and associations of TRAF1, BMI-1, ALDH1, and Lin28B in oral squamous cell carcinoma,” *Tumour Biology*, vol. 39, no. 4, 2017.
- [11] N. Zidar, E. Boštjančič, M. Malgaj, N. Gale, T. Dovšak, and V. Didanovič, “The role of epithelial-mesenchymal transition in squamous cell carcinoma of the oral cavity,” *Virchows Archiv*, vol. 472, no. 2, pp. 237–245, 2018.
- [12] R. C. Ortiz, N. M. Lopes, N. G. Amôr et al., “CD44 and ALDH1 immunoreexpression as prognostic indicators of invasion and metastasis in oral squamous cell carcinoma,” *Journal of Oral Pathology & Medicine*, vol. 47, no. 8, pp. 740–747, 2018.
- [13] C. Götz, O. Bissinger, C. Nobis, K. D. Wolff, E. Drecoll, and A. Kolk, “ALDH1 as a prognostic marker for lymph node

- metastasis in OSCC,” *Biomedical Reports*, vol. 9, no. 4, pp. 284–290, 2018.
- [14] T. Tamatani, N. Takamaru, G. Ohe, K. Akita, T. Nakagawa, and Y. Miyamoto, “Expression of CD44, CD44v9, ABCG2, CD24, Bmi-1 and ALDH1 in stage I and II oral squamous cell carcinoma and their association with clinicopathological factors,” *Oncology Letters*, vol. 16, no. 1, pp. 1133–1140, 2018.
- [15] Y. Wang, X. Wang, Y. Zhang et al., “Vasculogenic mimicry and expression of ALDH1, Beclin1, and p16 correlate with metastasis and prognosis in oral squamous cell carcinoma,” *International Journal of Clinical and Experimental Pathology*, vol. 11, no. 3, pp. 1599–1609, 2018.
- [16] C.-F. Huang, X.-R. Xu, T.-F. Wu, Z.-J. Sun, and W.-F. Zhang, “Correlation of ALDH1, CD44, OCT4 and SOX2 in tongue squamous cell carcinoma and their association with disease progression and prognosis,” *Journal of Oral Pathology & Medicine*, vol. 43, no. 7, pp. 492–498, 2014.
- [17] Y. Li, J. Ma, X. Qian et al., “Regulation of EMT by Notch signaling pathway in tumor progression,” *Current Cancer Drug Targets*, vol. 13, no. 9, pp. 957–962, 2013.
- [18] S. Wang, H. Fan, J. Xu, and E. Zhao, “Prognostic implication of NOTCH1 in early stage oral squamous cell cancer with occult metastases,” *Clinical Oral Investigations*, vol. 22, no. 3, pp. 1131–1138, 2018.
- [19] Y.-H. Joo, C.-K. Jung, M.-S. Kim, and D.-I. Sun, “Relationship between vascular endothelial growth factor and Notch1 expression and lymphatic metastasis in tongue cancer,” *Otolaryngology-Head and Neck Surgery*, vol. 140, no. 4, pp. 512–518, 2009.
- [20] T.-H. Zhang, H.-C. Liu, L.-J. Zhu et al., “Activation of Notch signaling in human tongue carcinoma,” *Journal of Oral Pathology & Medicine*, vol. 40, no. 1, pp. 37–45, 2011.
- [21] R. Yoshida, M. Nagata, H. Nakayama et al., “The pathological significance of Notch1 in oral squamous cell carcinoma,” *Laboratory Investigation*, vol. 93, no. 10, pp. 1068–1081, 2013.
- [22] P. Upadhyay, S. Nair, E. Kaur et al., “Notch pathway activation is essential for maintenance of stem-like cells in early tongue cancer,” *Oncotarget*, vol. 7, no. 31, pp. 50437–50449, 2016.
- [23] T. Zhang, L. Liang, X. Liu et al., “TGF β 1-Smad3-Jagged1-Notch1-Slug signaling pathway takes part in tumorigenesis and progress of tongue squamous cell carcinoma,” *Journal of Oral Pathology & Medicine*, vol. 45, no. 7, pp. 486–493, 2016.
- [24] R.-H. Gan, H. Wei, J. Xie et al., “Notch1 regulates tongue cancer cells proliferation, apoptosis and invasion,” *Cell Cycle*, vol. 17, no. 2, pp. 216–224, 2018.
- [25] P. Sloan, N. Gale, K. Hunter et al., “Malignant surface epithelial tumours: squamous cell carcinoma,” in *WHO Classification of Tumours of the Head and Neck*, A. K. El-Naggar, J. K. C. Chan, J. R. Grandis, T. Takata, P. J. Slootweg et al., Eds., pp. 105–132, IARC Press, Lyon, France, 4 edition, 2017.
- [26] A. Assao, S. Nonogaki, J. R. P. Lauris et al., “Podoplanin, ezrin, and Rho-A proteins may have joint participation in tumor invasion of lip cancer,” *Clinical Oral Investigations*, vol. 21, no. 5, pp. 1647–1657, 2017.
- [27] G. Ravindran and H. Devaraj, “Aberrant expression of β -catenin and its association with Δ Np63, Notch-1, and clinicopathological factors in oral squamous cell carcinoma,” *Clinical Oral Investigations*, vol. 16, no. 4, pp. 1275–1288, 2012.
- [28] K. Sakamoto, T. Fujii, H. Kawachi et al., “Reduction of NOTCH1 expression pertains to maturation abnormalities of keratinocytes in squamous neoplasms,” *Laboratory Investigation*, vol. 92, no. 5, pp. 688–702, 2012.
- [29] F. C. G. Sampaio-Góes, D. T. Oliveira, R. G. Dorta et al., “Expression of PCNA, p53, Bax, and Bcl-X in oral poorly differentiated and basaloid squamous cell carcinoma: relationships with prognosis,” *Head & Neck*, vol. 27, no. 11, pp. 982–989, 2005.
- [30] V. A. Fritsch and E. J. Lentsch, “Basaloid squamous cell carcinoma of the oropharynx,” *Otolaryngology-Head and Neck Surgery*, vol. 148, no. 4, pp. 611–618, 2013.
- [31] J. A. Hanemann, D. T. Oliveira, S. Nonogaki et al., “Expression of E-cadherin and β -catenin in basaloid and conventional squamous cell carcinoma of the oral cavity: are potential prognostic markers?” *BMC Cancer*, vol. 14, p. 395, 2014.
- [32] A. A. Dos Santos, D. T. Oliveira, M. C. Pereira et al., “Podoplanin and VEGF-C immunorexpression in oral squamous cell carcinomas: prognostic significance,” *Anticancer Research*, vol. 33, no. 9, pp. 3969–3976, 2013.