Hindawi Publishing Corporation Journal of Ophthalmology Volume 2016, Article ID 4292570, 7 pages http://dx.doi.org/10.1155/2016/4292570



Clinical Study

Effects of a New Eyelid Shampoo on Lid Hygiene and Eyelash Length in Patients with Meibomian Gland Dysfunction: A Comparative Open Study

Asuka Kobayashi,¹ Takeshi Ide,^{1,2} Teruki Fukumoto,^{1,3} Emiko Miki,^{1,4} Kazuo Tsubota,² and Ikuko Toda^{1,2}

¹Minamiaoyama Eye Clinic, Renai Aoyama Building 4F, 3-3-11 Kitaaoyama, Minato-ku, Tokyo 107-0061, Japan

Correspondence should be addressed to Ikuko Toda; toda@minamiaoyama.or.jp

Received 23 July 2016; Accepted 2 November 2016

Academic Editor: Vasilios F. Diakonis

Copyright © 2016 Asuka Kobayashi et al. This is an open access article distributed under the Creative Commons Attribution License, which permits unrestricted use, distribution, and reproduction in any medium, provided the original work is properly cited

Purpose. Meibomian gland dysfunction (MGD) can lead to abnormalities in the composition and function of tear film, resulting in dry eye. Eyelid hygiene is a key to management of MGD. We tested a novel eyelid shampoo (Eye Shampoo Long, ESL) for its ability to maintain lid hygiene. This shampoo is nonirritating and can potentially lengthen eyelashes. This study was aimed to evaluate the efficacy of ESL in the treatment of MGD and its effects on eyelash length. Methods. Ten patients with MGD and 10 healthy subjects without MGD applied ESL twice daily for 8 weeks. Patients were examined for lid margin and dry eye before and after the trial. Subjective symptoms were evaluated. Eyelash length was measured at baseline and at the end of the trial. Results. In the MGD group, significant improvements were observed in subjective symptoms obstruction of the meibomian orifice, secretion of meibum, eyelashes contamination, eyelid margin foam, and SPK. Eyelash length became significantly longer. Conclusions. Maintaining eyelid hygiene using ESL improved the eyelid margins and symptoms of dry eye in MGD patients and increased eyelash length. These findings are promising and warrant confirmation in a larger randomized controlled study.

1. Background

Meibomian gland dysfunction (MGD) is a chronic, diffuse abnormality of the meibomian glands. It is commonly characterized by obstruction of the terminal ducts and qualitative and/or quantitative changes in glandular secretions [1]. These can cause changes in tear film, eye irritation, clinically apparent inflammation, and diseases of the ocular surface [2].

MGD can be divided into low-delivery and high-delivery states based on meibomian gland secretions. Obstructive MGD is the most common form of dry eye and is categorized as a low-delivery state [2]. It is also a major cause of evaporative dry eye disease. In this condition, decreased delivery of meibum to the ocular surface causes increased tear

evaporation. The resulting increase in tear film osmolality leads to ocular surface damage [3].

Eyelid hygiene is essential in the management of MGD and plays a fundamental role in decreasing the load of lipolytic bacteria and the amount of potentially toxic lipids on the ocular surface originating from products that cause tear film spoilage (e.g., free fatty acids) [4–8]. Several lid scrubs are commercially available and have been shown to be effective for managing dry eye disease [7–11]. Baby shampoo is one such lid scrub and for many physicians is the treatment of choice for chronic blepharitis. However, even though it is gentle and pH-balanced, ocular surface irritation can still occur when this conventional shampoo contacts the ocular surface.

²Department of Ophthalmology, Keio University School of Medicine, 35 Shinanomachi, Shinjuku-ku, Tokyo 1608582, Japan

³Kikugawa Eye Clinic, 5134 Kamo Kikukawa-shi, Shizuoka, Japan

⁴Miki Eye Clinic, 1-5 Iwata Tsu-shi, Mie, Japan



FIGURE 1: Lid hygiene technique. (a) ESL. (b) Lid cleansing using ESL. ESL: Eye Shampoo Long.

In this study, we investigated a novel eyelid shampoo formulated for lid hygiene regimens. This shampoo is nonirritating and potentially lengthens the eyelashes. The purpose of this study was to evaluate the effects of this newly developed eye-cleansing formulation on MGD and eyelash length.

2. Material and Methods

The study protocol was prospectively reviewed and approved by the Minamiaoyama Eye Clinic Internal Review Board and was conducted according to the tenets of the Declaration of Helsinki. All subjects provided written informed consent to participate after receiving a detailed explanation of the study.

- 2.1. Subjects. Ten patients (2 men, 8 women) with dry eye associated with MGD were enrolled into the study. The patients in the MGD-related dry eye group were diagnosed according to the 2006 guidelines published by Shimazaki [12]. To determine whether the trial shampoo (Eye Shampoo Long [ESL], MediProduct Co., Ltd., Tokyo, Japan) had an effect on eyelash growth, we included 10 healthy subjects (4 men, 6 women) for measurement of eyelash length.
- 2.2. Eyelid Hygiene Product. ESL is a nonirritating, eyecleansing formulation (Figure 1(a)) with a pH of 7.4 and an osmolality of 300 mOsm/L, which is similar to that of normal tear film [13]. The product contains components that are anti-inflammatory (dipotassium glycyrrhizate, cholecal-ciferol [vitamin D3]) and moisturizing (blends of ceramide, Kjellmaniella gyrate extract) and promote hair growth (cholecalciferol [vitamin D3], Panax ginseng root extract,

Kjellmaniella gyrate extract, and amino acids (see Table 1)) [14–18]. The manufacturer confirmed product safety.

All participants used ESL twice a day for 8 weeks according to the prescribed study washing regimen, which entailed pumping the shampoo onto one hand or a piece of cotton and spreading it gently around the eyes. Next, the study participants lightly massaged their eyelids to remove impurities located at the eyelash roots and rinsed their eyes with water (Figure 1(b)). During the study, subjects were asked to continue any eye drops that they were using at enrollment.

2.3. Study Tests and Examinations. Examinations were performed in 10 patients with MGD-associated dry eye and in 10 healthy subjects to check for a possible effect on eyelash growth. The characteristics of the two groups are presented in Table 2. All subjects completed a background survey (Table 3) at the time of enrollment (baseline) and at the end of the 8-week treatment period.

The examinations (Table 4) included tear breakup time, fluorescein staining score, and lipid layer thickness (LipiView, TearScience, Inc., Morrisville, NC, USA). Eyelid margin findings (meibomian gland blockage, eyelash contamination, eyelid margin foam, and decreased meibum secretion) were graded on a 5-point scale ranging from 0 to 4 (Table 5). The change in meibum secretion was evaluated by extruding meibum from the lower eyelid using MGE-100 (TearScience, Inc.). The severity of superficial punctate keratopathy (SPK) was evaluated using a 4-point scale ranging from 0 to 3. The corneal surface was divided into nasal, temporal, and central regions, and SPK was graded in each area. The final SPK score was calculated as the sum of all regional scores. Visual

Journal of Ophthalmology 3

TABLE 1: Composition of Eye Shampoo Long.

INCI code Function 1 Water Base 2 Butylene glycol Moisturizer Content less than 1% Alanine 3 Moisturizer 4 Allantoin Moisturizer 5 Arginine pH adjuster Carbomer Thickener 6 7 Ceramide AP **Emollient** Ceramide EOP 8 **Emollient** Ceramide NP **Emollient** 9 10 Cholecalciferol **Emollient** Cholesterol **Emollient** 11 12 Citric acid pH adjuster Skin-13 Dipotassium glycyrrhizinate conditioning agent Disodium guanylate Moisturizer 14 Disodium inosinate Moisturizer 15 Glutamic acid Moisturizer 16 17 Glycine Moisturizer Histidine HCl Moisturizer 18 19 Isoleucine Moisturizer 20 Kjellmaniellagyrata extract Moisturizer 21 Leucine Moisturizer 22 Lysine HCl Moisturizer Panax ginseng root extract 23 Moisturizer PEG-25 glyceryl isostearate Detergent 24 25 Phenoxyethanol Preservative Moisturizer 26 Phenylalanine Chelating agent 27 Phytic acid Phytosphingosine **Emollient** 28 Proline Moisturizer 29 Sericin Moisturizer 30 Serine Moisturizer 31 Silver oxide Preservative 32 33 Sodium aspartate Moisturizer Sodium chloride Base 34 Sodium lauroyl lactylate Moisturizer 35 36 Sodium polyacrylate Thickener 37 Taurine Moisturizer Moisturizer 38 Threonine Moisturizer 39 Tyrosine Valine Moisturizer 40 41 Xanthan gum Thickener **Emollient** 42 Zea mays (corn) oil

TABLE 2: Demographic characteristics of study participants.

Parameter	MGD patients $(n = 10)$	Controls, eyelash length $(n = 10)$		
Male	2	4		
Female	8	6		
Age (years)	53.8 (32-79)	34.0 (34–54)		

TABLE 3: Questionnaire of eye care habits.

	Yes	No	Occasionally	Hardly ever
Use of contact lens				
Anamnesis of LASIK				
Regular eye washing				
Anamnesis of stye and chalazion	ı			
Use of eye drops				

Table 4: Specialized and nonspecialized tests for meibomian gland dysfunction, dry eye, and eyelash length.

Category	Test		
Symptoms	Original questionnaires*		
Signs			
	Eye lash contamination		
Meibomian function	Meibomian gland blockage		
Weiboiman function	Eyelid margin foam		
	Decreased meibum secretion		
	Tear breakup time		
Ocular surface	Superficial punctate keratopathy		
	Lipid layer thickness		
Eyelash	Length		

^{*}See Table 5 for grading scales.

acuity, intraocular pressure (IOP), and refractive error were measured at each study visit. The longest eyelash on the left eye was identified, pulled, and taped to a piece of paper for measurement.

Dry eye symptoms were evaluated using a questionnaire administered at baseline and after 8 weeks of using ESL. The questionnaire assessed 17 ocular symptoms (Table 6). Responses of "none," "mild," "moderate," and "severe" were scored as 0, 1, 2, and 3, respectively.

2.4. Statistical Analyses. The data are presented as the mean \pm standard deviation. Differences in subjective symptoms and findings at the eyelid margin (meibomian gland blockage, eyelash contamination, lid margin foam, and decreased meibum secretion) were tested for statistical significance using the Mann—Whitney U test. Differences in ocular surface findings (including SPK) and eyelash length were tested for statistical significance using the Wilcoxon signed rank test. Statistical significance was defined as p < .05.

TABLE 5: Grading scales for signs of meibomian gland dysfunction.

Eyelash contamination	
0	Clear
1	Slight contamination
2	Mild
3	Moderate
4	Severe
Meibomian orifice obst	truction
0	Clear liquid
1	Yellowish liquid
2	Opaque and toothpaste-like consistency
3	Thickened white material
4	Not possible
Meibomian gland block	kage
0	None
1	<25% blocked glands
2	25% to <50%
3	50% to <75%
4	75% or more
Lid margin foam	
0	Clear
1	At the canthus
2	Lower or upper
3	Lower and upper
4	Lower and upper or at the canthus

3. Results

- 3.1. Subjective Symptoms. The patients with MGD showed a significant improvement from baseline in subjective symptoms after 8 weeks using ESL. Sensation of dryness, bleary eyes (foreign body sensation), grittiness (foreign body sensation), sore eyes (burning sensation), and heat (burning sensation) improved significantly (p < .05) during this time (Table 7, Figure 2).
- 3.2. Findings at the Eyelid Margin. Patients with MGD showed a significant improvement (p < .05) in meibomian gland blockage, eyelash contamination, and eyelid margin foam, as well as decreased meibum secretion (Table 7, Figures 3–6).
- 3.3. Eyelash Growth. Eyelashes were significantly longer after 8 weeks of using ESL than they were at baseline in the patients with MGD and in the healthy subjects (p < .05; Table 7, Figure 7).
- 3.4. Ocular Surface and Tear Function. SPK significantly improved in the MGD group (p < .05) during the 8-week study period. However, no significant changes were observed in tear breakup time or lipid layer thickness this time (Table 7, Figure 8).

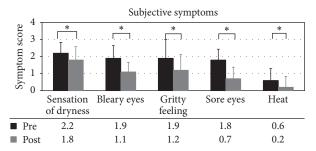

FIGURE 2: Subjective symptom scores for patients with meibomian gland dysfunction.

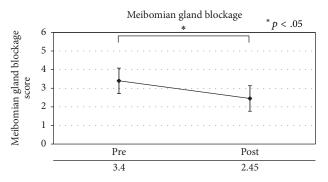

FIGURE 3: Meibomian gland blockage in a patient with meibomian gland dysfunction.

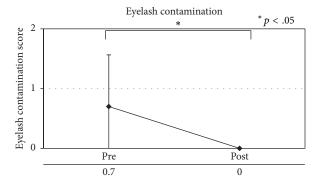

FIGURE 4: Eyelash contamination in patients with meibomian gland dysfunction.

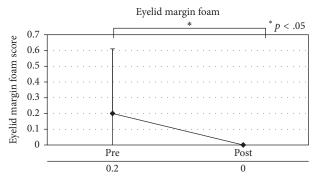

FIGURE 5: Eyelid margin foam in patients with meibomian gland dysfunction.

Table 6: Results of ocular symptoms questionnaire before and after 8 weeks of the study intervention.

0 (none)	1 (mild)	2 (moderate)	3 (severe)
0 (110110)	1 (1111144)	= (1110 delate)	0 (00,010)

- (1) Eye discomfort (vague discomfort in eyes)
- (2) Sensations of dryness
- (3) Bleary eyes (foreign body sensation)
- (4) Grittiness (foreign body sensation)
- (5) Sore eyes (burning sensation)
- (6) Heat (burning sensation)
- (7) Eye discharge (gum in eye)
- (8) Stringy mucus
- (9) Blurriness
- (10) Eye strain
- (11) Eye pain
- (12) Lacrimation (excessive watering of the eye)
- (13) Itchiness
- (14) Red eye
- (15) Heaviness
- (16) Extra sensitivity to light
- (17) Excessive frequent eye blinking (frequent blinks)

Table 7: Comparison of symptoms, meibomian gland function, eyelash length, and ocular surface according to treatment group (we listed the items with p < .05 only).

Group/task		Baseline (mean ± SD)	8 weeks (mean ± SD)	p versus baseline
Subjective symptoms	ijective symptoms			
	Sensation of dryness	2.20 ± 0.63	1.80 ± 0.79	.046
	Bleary eyes (foreign body sensation)	1.90 ± 0.74	1.10 ± 0.57	.011
	Gritty feeling (foreign body sensation)	1.90 ± 1.10	1.20 ± 0.92	.020
	Sore eyes (burning sensation)	1.80 ± 0.63	0.70 ± 0.67	.009
	Heat (burning sensation)	0.60 ± 0.70	0.20 ± 0.63	.046
Meibomian gland function				
	Eyelash contamination	0.70 ± 0.86	0.00 ± 0.00	.004
	Meibomian gland blockage	3.40 ± 0.68	2.45 ± 0.69	.000
	Eyelid margin foam	0.20 ± 0.41	0.00 ± 0.00	.046
	Decreased meibum secretion	1.40 ± 0.82	0.80 ± 0.52	.038
Eyelash length				
MGD patients and healthy subjects	Length	8.13 ± 1.80	8.84 ± 1.86	.020
Ocular surface				
	Superficial punctate keratopathy	2.95 ± 2.25	1.75 ± 1.77	.002

MGD: meibomian gland dysfunction; SD: standard deviation.

4. Discussion

Our results indicate that the condition of the eyelids improved markedly after using ESL for 8 weeks. The objective findings for MGD and the ocular surface improved, subjective dry eye symptoms (e.g., chronic ocular discomfort) lessened, and eyelash length increased.

It was suspected that ESL would not be effective because a mild shampoo is likely to have limited cleansing ability. However, we found improvements in the cleanliness of the eyelashes and meibomian blockage.

5

In general, lid hygiene regimens consist of application of warm compresses and lid massage to clear meibomian gland blockage. Antibiotics and anti-inflammatory agents can also be used to improve the quality of the meibum. Tear substitutes and additional lubricants can help to alleviate the symptoms of dry eye. Topical antibiotic ointments may be used in moderate and severe cases. However, the treatments available

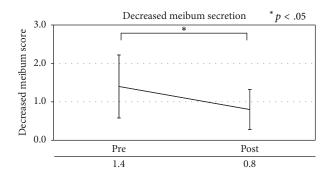

FIGURE 6: Decreased meibum secretion in patients with meibomian gland dysfunction.

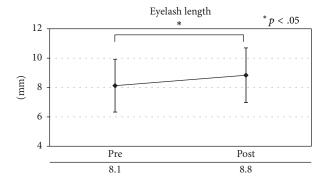

FIGURE 7: Eyelash length.

have somewhat variable effects and must be continued over long periods to achieve a satisfactory reduction of symptoms. As a result, patients often discontinue treatment [6, 7].

The patients in this study were compliant with the lid hygiene regimen partly because of improvements in their MGD symptoms, such as eyelash contamination, and subjective symptoms. ESL is believed to improve compliance because the regimen is less complicated than that required when using conventional baby shampoo regimens; for example, unlike baby shampoo, this product does not need to be diluted. No treatments for MGD that are effective in long-term use have been described in the literature. However, ESL is easy to handle and reduces irritation; therefore patients using it may be more likely to continue their treatment.

The eyelash-lengthening effect of ESL maybe due to its vitamin D and hair growth-promoting components and/or the effects of better hygiene [14, 15]. It is possible that lengthening of the eyelashes occurred once the eyelashes were cleaned by washing and the condition of the eyelash roots improved. Therefore, future studies should compare ESL with other formulations to investigate this effect. The mRNA encoding 25-hydroxylase, the vitamin D activation enzyme, was recently shown to be present in some ocular cells [16]. However, expression of this gene in the meibomian glands of epithelial cells has not been confirmed. It is possible that vitamin D₃ is activated in the meibomian gland epithelium and induces eyelash growth, as has been demonstrated on the scalp [14–16, 19]. Future studies should be performed to determine whether the vitamin D activation enzyme is

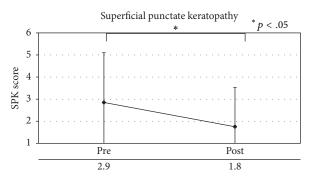

FIGURE 8: Superficial punctate keratopathy in patients with meibomian gland dysfunction.

expressed in the epithelium of the meibomian glands. Lastly, lid massage may have promoted eyelash growth because of the presence of Panax ginseng extract and Kjellmaniella gyrate extract, both of which are known to stimulate hair growth [17, 18].

The effect of ESL on lid hygiene was similar to that of already available commercial products [4]. However, ESL is less irritating and has the additional benefit of lengthening the eyelashes. The lash-lengthening effect of ESL may further improve compliance with the lid hygiene regimen and encourage patients with MGD to wash their eyelids regularly, just as they brush their teeth. ESL can also be used as a makeup remover, so it can reduce MGD caused by residual eye make-up.

In the present study, no adverse events such as redness, discharge, pupillary formation of congestive, and edema were observed and good results were obtained using ESL. Moreover, no participants reported irritation using ESL. Previous report admitted product safety [4]. In addition, participants reported that ESL was easily available and that they felt reduced MGD symptoms and 30% of the subjects continue to use the ESL. These suggest that continued use of ESL could have additional favorable effects on the meibomian gland; however, we have to admit that the sample size is small. Further investigation is warranted [4].

In summary, ESL is the first product in Japan which can take care of eyelashes as well as MGD treatment. ESL effectively improved the signs and symptoms of MGD and lengthened eyelashes, which may encourage patients to continue using the product. Both of these factors would encourage compliance with a lid hygiene regimen.

Abbreviations

MGD: Meibomian gland dysfunction

ESL: Eye Shampoo Long

SPK: Superficial punctate keratopathy

IOP: Intraocular pressure.

Competing Interests

The authors have no commercial or proprietary interest in any concept or product described in this article.

Acknowledgments

The authors thank Mr. Junichi Watanabe for his expert advice on the statistical analyses and Mr. Tomoo Oobayashi for his technical assistance and advice.

References

- [1] K. K. Nichols, G. N. Foulks, A. J. Bron et al., "The International Workshop on meibomian gland dysfunction: executive summary," *Investigative Ophthalmology and Visual Science*, vol. 52, no. 4, pp. 1922–1929, 2011.
- [2] J. D. Nelson, J. Shimazaki, J. M. Benitez-del-Castillo et al., "The International Workshop on meibomian gland dysfunction: report of the definition and classification subcommittee," *Investigative Ophthalmology & Visual Science*, vol. 52, no. 4, pp. 1930–1937, 2011.
- [3] N. Yokoi, F. Mossa, J. M. Tiffany, and A. J. Bron, "Assessment of meibomian gland function in dry eye using meibometry," *Archives of Ophthalmology*, vol. 117, no. 6, pp. 723–729, 1999.
- [4] M. Okura, M. Kawashima, M. Katagiri, T. Shirasawa, and K. Tsubota, "New eye cleansing product improves makeup-related ocular problems," *Journal of Ophthalmology*, vol. 2015, Article ID 831628, 7 pages, 2015.
- [5] F. M. Polack and D. F. Goodman, "Experience with a new detergent lid scrub in the management of chronic blepharitis," *Archives of Ophthalmology*, vol. 106, no. 6, pp. 719–720, 1988.
- [6] J. R. Paugh, L. L. Knapp, J. R. Martinson, and M. M. Hom, "Meibomian therapy in problematic contact lens wear," *Optometry* and Vision Science, vol. 67, no. 11, pp. 803–806, 1990.
- [7] J. M. Romero, S. A. Biser, H. D. Perry et al., "Conservative treatment of meibomian gland dysfunction," *Eye and Contact Lens*, vol. 30, no. 1, pp. 14–19, 2004.
- [8] J. E. Key, "A comparative study of eyelid cleaning regimens in chronic blepharitis," *CLAO Journal*, vol. 22, no. 3, pp. 209–212, 1996.
- [9] R. W. Bowman, J. M. Dougherty, and J. P. McCulley, "Chronic blepharitis and dry eyes," *International Ophthalmology Clinics*, vol. 27, no. 1, pp. 27–35, 1987.
- [10] J. R. Wittpenn, "EyeScrub: simplifying the management of blepharitis," *Journal of Ophthalmic Nursing & Technology*, vol. 14, no. 1, pp. 25–28, 1995.
- [11] E. Goto and J. Shimazaki, "Meibomian gland dysfunction and its treatment," *Atarashii Ganka*, vol. 14, pp. 1613–1621, 1997.
- [12] J. Shimazaki, "Definition and diagnosis of dry eye," *Atarashii Ganka*, vol. 24, pp. 181–184, 2006.
- [13] M. E. Johnson, P. J. Murphy, and M. Boulton, "Effectiveness of sodium hyaluronate eyedrops in the treatment of dry eye," *Graefe's Archive for Clinical and Experimental Ophthalmology*, vol. 244, no. 1, pp. 109–112, 2006.
- [14] V. Vegesna, J. O'Kelly, M. Uskokovic et al., "Vitamin D3 analogs stimulate hair growth in nude mice," *Endocrinology*, vol. 143, no. 11, pp. 4389–4396, 2002.
- [15] K. T. Amor, R. M. Rashid, and P. Mirmirani, "Does D matter? The role of vitamin D in hair disorders and hair follicle cycling," *Dermatology Online Journal*, vol. 16, no. 2, article 3, 2010.
- [16] J. A. Alsalem, D. Patel, R. Susarla et al., "Characterization of vitamin D production by human ocular barrier cells," *Investigative Ophthalmology and Visual Science*, vol. 55, no. 4, pp. 2140–2147, 2014.

- [17] H. Matsuda, M. Yamazaki, Y. Asanuma, and M. Kubo, "Promotion of hair growth by Ginseng Radix on cultured mouse vibrissal hair follicles," *Phytotherapy Research*, vol. 17, no. 7, pp. 797–800, 2003.
- [18] H. Sawako, N. Sakai, K. Takahashi et al., "Efficacy of the hair restorer containing fucoidan from Gagome kombu in women with diffuse hair loss," *Fragrance Journal*, vol. 40, pp. 66–71, 2012.
- [19] H. Soga, Y. Yokoyama, A. Gotou et al., "Changes of the hair property and the scalp condition by the chronic treatment of the scalp massage," *Fragrance Journal*, vol. 40, article 66, 2012.

















Submit your manuscripts at http://www.hindawi.com























